

Arthur Davies

Age : 62 Years

Sex : Male



PID : 262

Apt ID : 2025262

Ref. By : Dr. Emily Thorne

Registered on:

11:13 AM 15 Sep, 26

Reported on:

11:13 AM 15 Sep, 26

LUNG MRI (THORACIC MRI)**Lung MRI - Axial T2 & Diffusion Weighted (DWI) View**

- Axial T2-hyperintense, diffusion-restricted parenchymal mass measuring approx 4.2 x 3.6 cm in the posterior segment of the right lung.
- Tumor exhibits irregular, spiculated margins with peripheral ground-glass halo and visceral pleural abutting.
- Direct bronchial bundling with abrupt termination and subsegmental bronchial cut-off sign.
- Prominent ipsilateral right hilar lymphadenopathy (short axis 1.4 cm), indicative of N1 nodal involvement.
- Contralateral left lung parenchyma, carina, and trachea lumen demonstrate normal patency.
- No pericardial invasion, pleural effusion, or chest wall osseous destruction identified on this sequence.

IMPRESSION

Right lung spiculated parenchymal mass with regional bronchial obstruction and ipsilateral hilar lymphadenopathy, highly suspicious for Non-Small Cell Lung Carcinoma (NSCLC / Invasive Adenocarcinoma), Locally Advanced Phase (Stage IIB/IIIA).

ADVICE

CT-guided core needle biopsy / EBUS-TBNA for histopathological confirmation and biomarker assay (EGFR, ALK, PD-L1); whole-body PET-CT for M-staging.



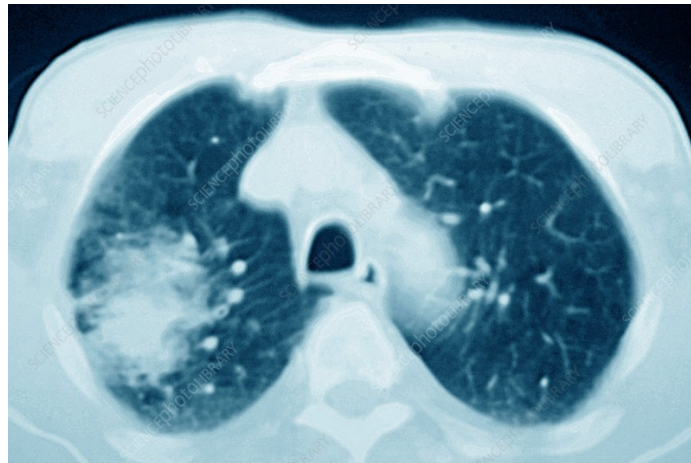

Thanks for Reference

****End of Report****

Radiologic Technologists

(MSC, PGDM)

Generated on : 15 Sep, 2026 11:13 AM

Dr. Payal Shah

(MD, Radiologist)

Dr. Vimal Shah

(MD, Radiologist)

Page 1 of 1