

Yashvi M. Patel

Age : 21 Years

Sex : Female



PID : 293

Apt ID : 2025293

Ref. By : Dr. Hiren Shah

Registered on:

11:12 AM 15 Sep, 26

Reported on:

11:12 AM 15 Sep, 26

X-RAY CHEST

X-Ray Chest - PA View

- Bronchovascular markings are prominent and peribronchially thickened in bilateral lower lung fields.
- No focal lobar consolidation, cavitary lesion, or pneumothorax identified.
- Cardiac silhouette and mediastinal contours are within normal limits for age.
- Bilateral costophrenic and cardiophrenic angles are sharp and clear.
- Visualised osseous thoracic cage and soft tissue structures appear intact.

IMPRESSION

Bilateral prominent bronchovascular markings consistent with acute bronchitis (likely infective or allergic etiology). No acute consolidation.

ADVICE

Clinical correlation with auscultation findings, complete blood count, and symptomatic therapy.



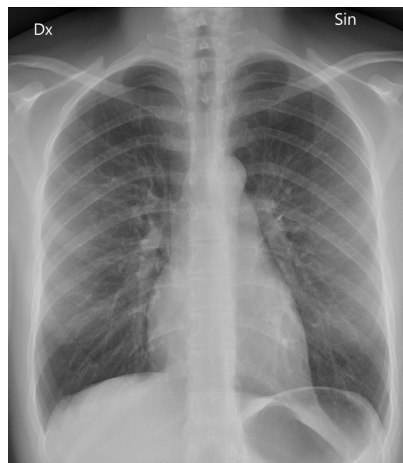

Thanks for Reference

****End of Report****

Radiologic Technologists

(MSC, PGDM)

Generated on : 15 Sep, 2026 11:12 AM

Dr. Payal Shah

(MD, Radiologist)

Dr. Vimal Shah

(MD, Radiologist)

Page 1 of 1