

Arthur Davies

Age : 62 Years

Sex : Male



PID : 301

Apt ID : 2026003

Ref. By : Dr. Emily Thorne

Study Date &amp; Time:

10:00 AM 15 Sep, 2026

Verified Date &amp; Time:

11:28 AM 15 Sep, 2026

## LUNG MRI (THORACIC MRI)

## Lung MRI - Axial T2 &amp; Diffusion Weighted (DWI) View

- Axial T2-hyperintense, diffusion-restricted parenchymal mass measuring approx 4.2 x 3.6 cm in the posterior segment of the right lung.
- Tumor exhibits irregular, spiculated margins with peripheral ground-glass halo and visceral pleural abutting.
- Direct bronchial bundling with abrupt termination and subsegmental bronchial cut-off sign.
- Prominent ipsilateral right hilar lymphadenopathy (short axis 1.4 cm), indicative of N1 nodal involvement.
- Contralateral left lung parenchyma, carina, and trachea lumen demonstrate normal patency.
- No pericardial invasion, pleural effusion, or chest wall osseous destruction identified on this sequence.

|                     |                                                                                    |
|---------------------|------------------------------------------------------------------------------------|
| DISEASE IDENTIFIED: | Primary Bronchogenic Malignancy (Lung Tumor)                                       |
| TUMOR / SUB-TYPE:   | Non-Small Cell Lung Carcinoma (NSCLC) - High suspicion for Invasive Adenocarcinoma |
| STAGE / PHASE:      | Locally Advanced Phase (Clinical Stage T2b N1 M0 - Stage IIB/IIIA)                 |

## IMPRESSION

Right lung spiculated parenchymal mass with regional bronchial obstruction and ipsilateral hilar lymphadenopathy, highly suspicious for Non-Small Cell Lung Carcinoma (NSCLC / Invasive Adenocarcinoma), Locally Advanced Phase (Stage IIB/IIIA).

## ADVICE

CT-guided core needle biopsy / EBUS-TBNA for histopathological confirmation and biomarker assay (EGFR, ALK, PD-L1); whole-body PET-CT for M-staging.



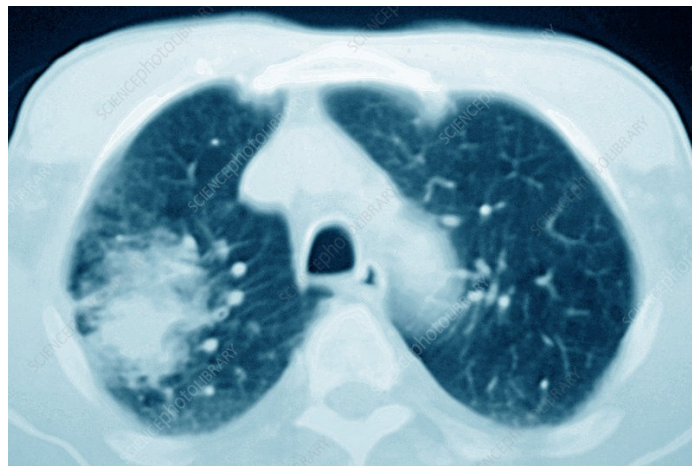

[✓] DIGITALLY VERIFIED &amp; APPROVED BY RADIOLOGIST

STATUS: OFFICIAL RECORD • VERIFIED AT 11:28 AM 15 Sep, 2026

Thanks for Reference

\*\*\*\*End of Report\*\*\*\*

Radiologic Technologists

(MSC, PGDM)

Generated on : 15 Sep, 2026 11:28 AM

Dr. Payal Shah

(MD, Radiologist)

Dr. Vimal Shah

(MD, Radiologist)

Page 1 of 1