

James Wilson

Age : 49 Years

Sex : Male



PID : 419

Apt ID : 2026004

Ref. By : Dr. Marcus Bell

Registered on:

01:15 PM 15 Sep, 26

Reported on:

03:00 PM 15 Sep, 26

KNEE RADIOGRAPH (X-RAY)**Knee X-Ray - Lateral & AP View**

- Articular alignment of the tibiofemoral and patellofemoral joints is anatomical.
- Moderate medial compartment joint space narrowing with marginal osteophytosis along the tibial plateau.
- Subchondral sclerosis visible along the weight-bearing medial articular surfaces.
- No acute fracture, cortical disruption, or suprapatellar joint effusion identified.
- Visualised patella, fibular head, and proximal tibial shaft show normal bone mineralization.

IMPRESSION

Moderate medial compartment degenerative osteoarthritis of the knee (Kellgren-Lawrence Grade II). No acute traumatic fracture.

ADVICE

Orthopedic clinical evaluation, quadriceps strengthening physiotherapy, and weight-bearing guidance.



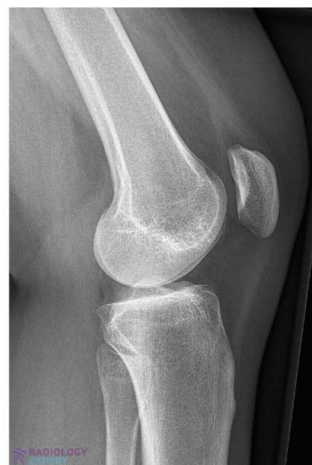

Thanks for Reference

****End of Report****

Radiologic Technologists

(MSC, PGDM)

Generated on : 15 Sep, 2026 11:07 AM

Dr. Payal Shah

(MD, Radiologist)

Dr. Vimal Shah

(MD, Radiologist)

Page 1 of 1