

Eleanor Vance

Age : 54 Years

Sex : Female



PID : 882

Apt ID : 2026001

Ref. By : Dr. Arthur Davies

Registered on:

09:15 AM 15 Sep, 26

Reported on:

11:45 AM 15 Sep, 26

BRAIN MRI WITH CONTRAST
Brain MRI - Axial T1 Post-Contrast & FLAIR

- Heterogeneously enhancing intra-axial mass in the right frontoparietal parenchyma measuring 3.8 x 3.2 cm.
- Perilesional vasogenic edema extending along white matter tracts into the centrum semiovale.
- Compression and local effacement of the frontal horn of the right lateral ventricle.
- Midline structures demonstrate 3mm shift to the left.
- Posterior fossa, cerebellum, and brainstem appear normal.
- Major intracranial arterial flow voids are preserved.

IMPRESSION

Right frontoparietal heterogeneously enhancing intra-axial mass with surrounding vasogenic edema, highly concerning for high-grade glioma (Glioblastoma).

ADVICE

Urgent neurosurgical consultation for stereotactic biopsy vs surgical resection; systemic staging.



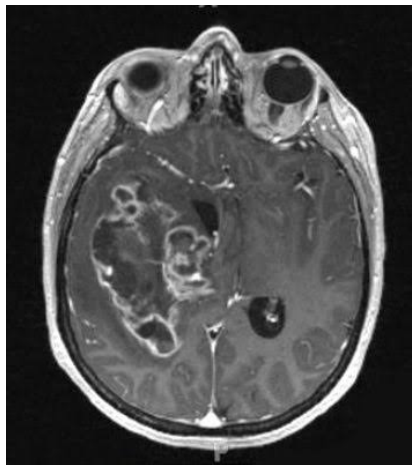

Thanks for Reference

****End of Report****

Radiologic Technologists

(MSC, PGDM)

Generated on : 15 Sep, 2026 10:48 AM

Dr. Payal Shah

(MD, Radiologist)

Dr. Vimal Shah

(MD, Radiologist)

Page 1 of 1