CT Scan
S

R



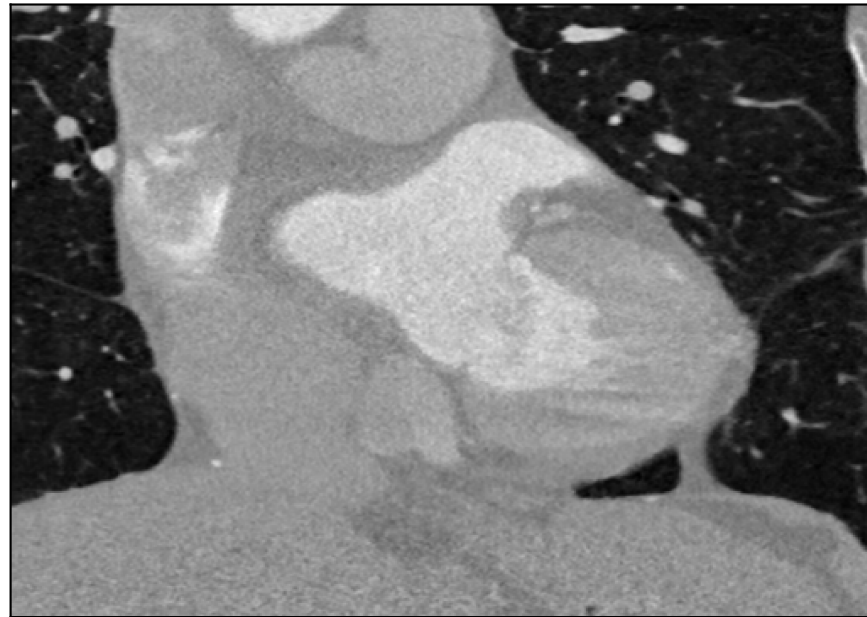

L

I

CT Segmentation Mask

CT Scan + Segmentation Mask



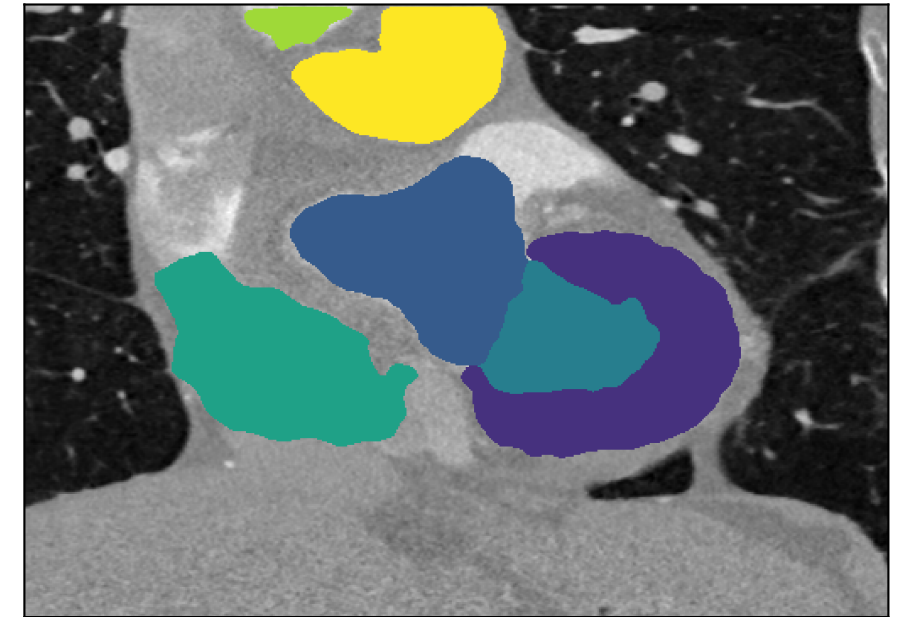

MRI Image
S

R



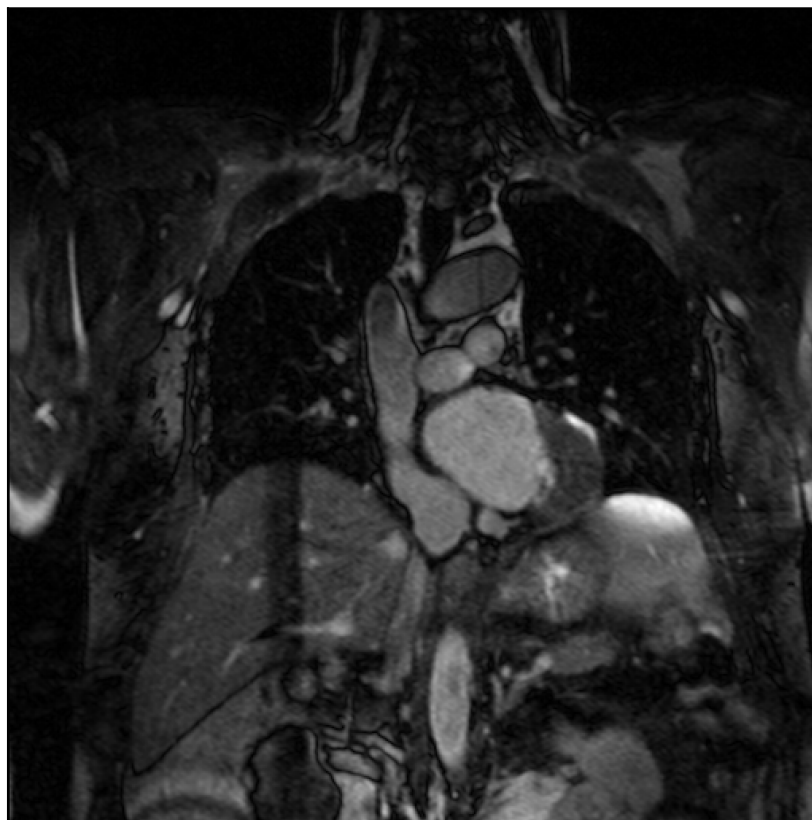

L

I

MRI Segmentation Mask



MRI Scan + Segmentation Mask



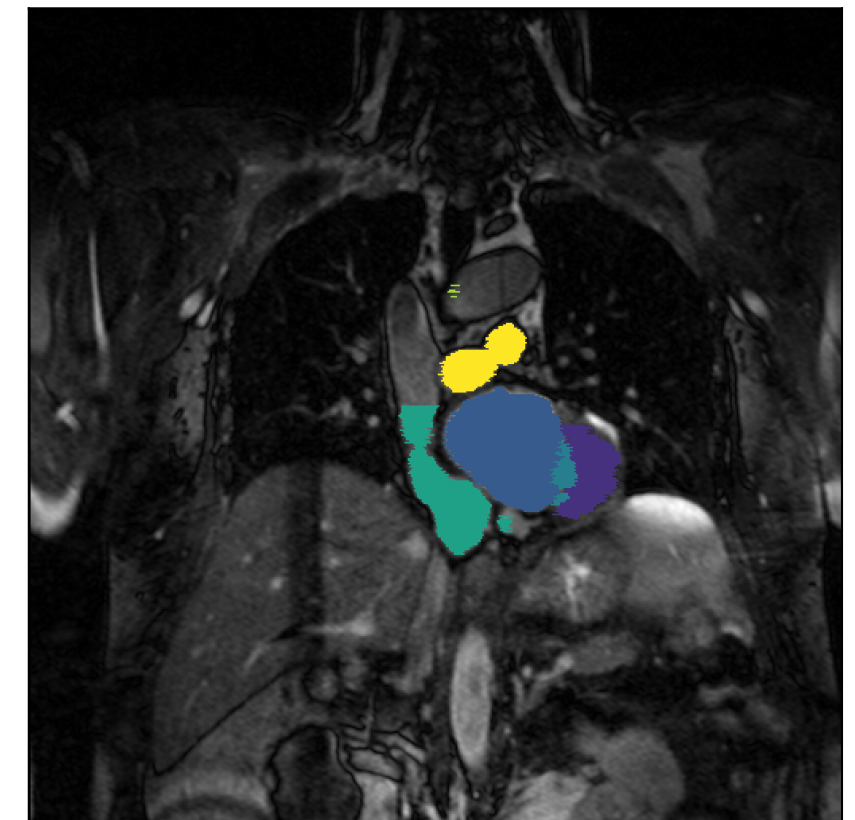

Legend

- Background
- Myocardium of the left ventricle
- Left atrium blood cavity

- Left ventricle blood cavity
- Right atrium blood cavity

- Right ventricle blood cavity
- Ascending aorta