Mariam Zoair

Heart Dissection Lab

Right atrium



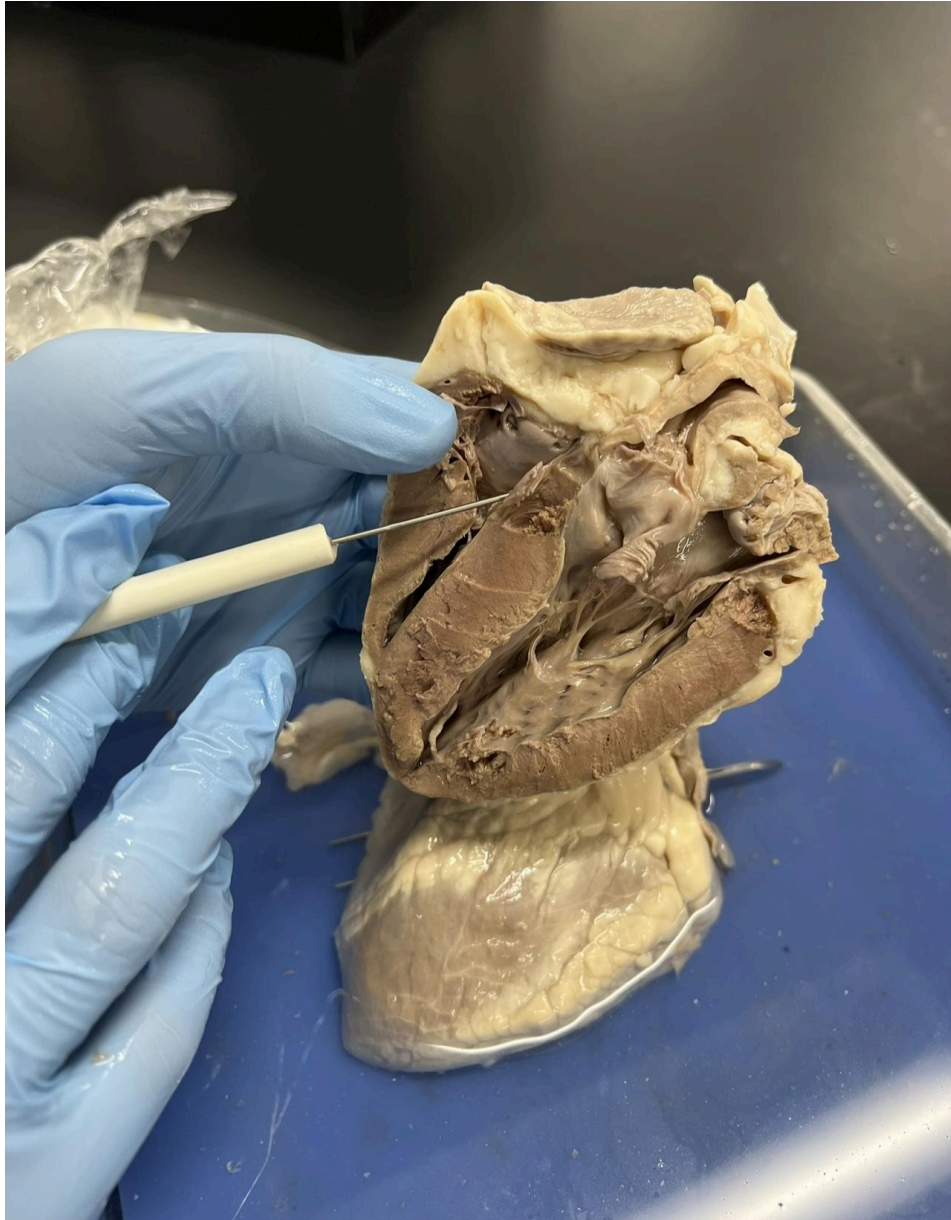

Aorta



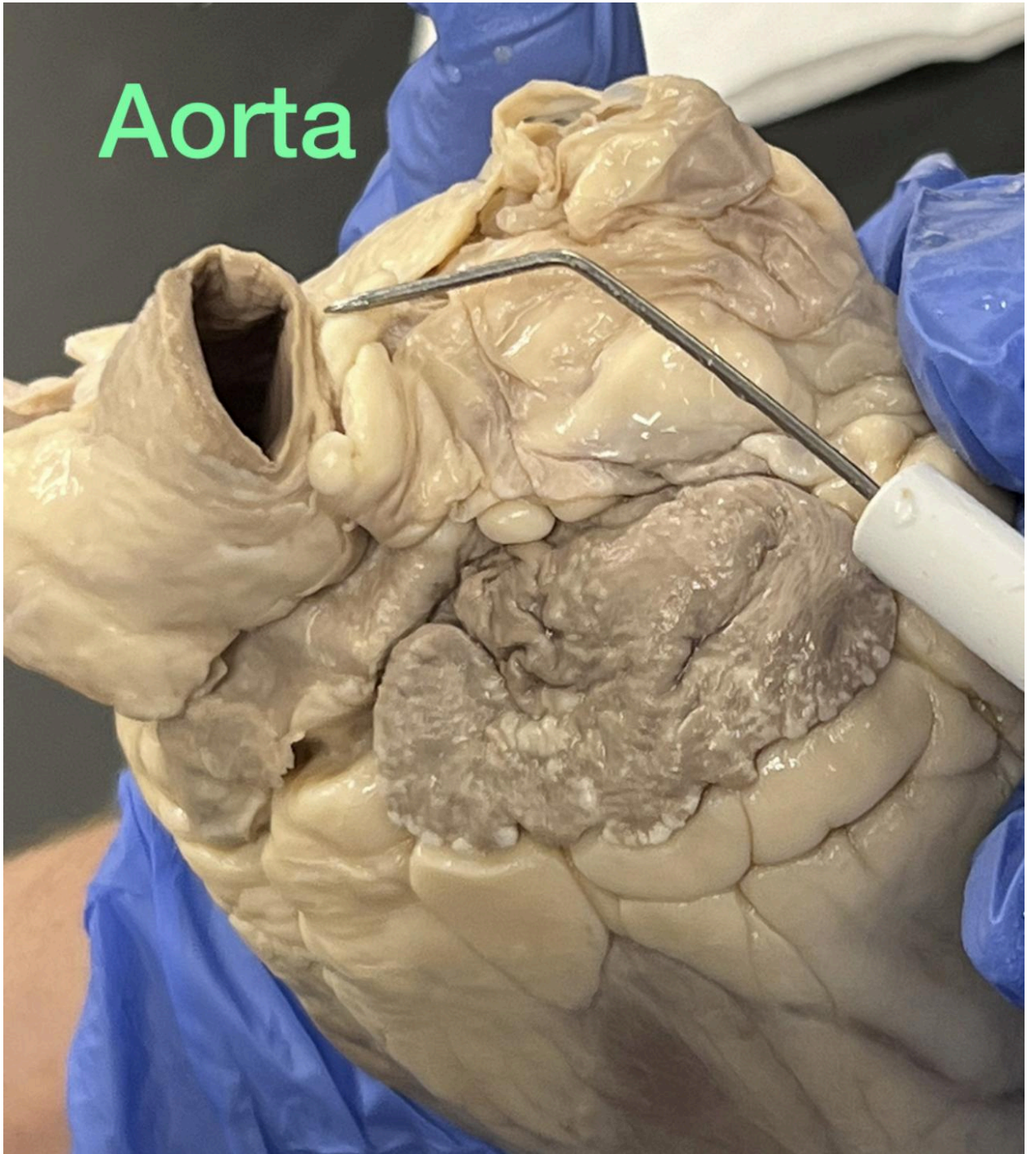

Left atrium



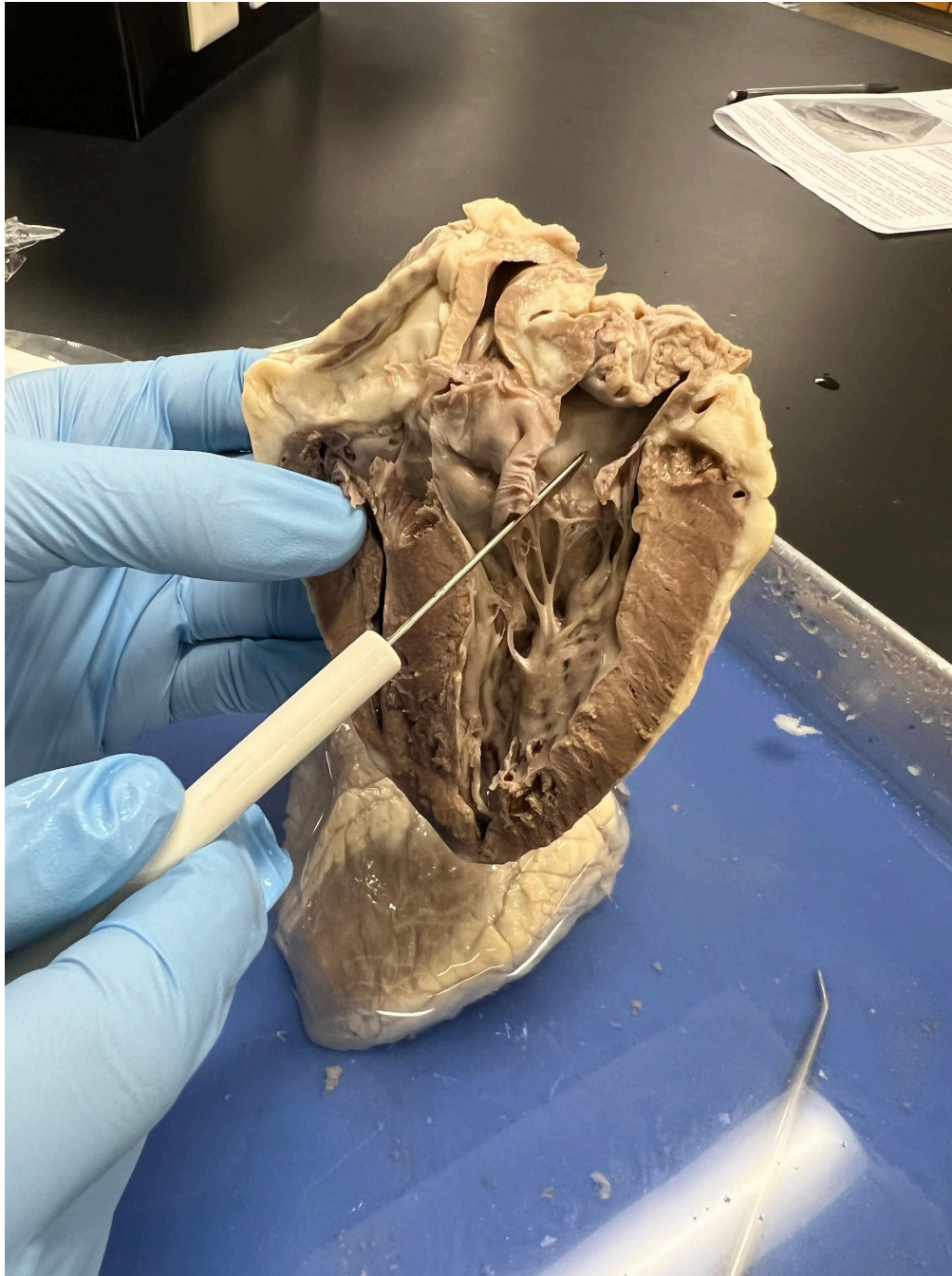

Right auricle



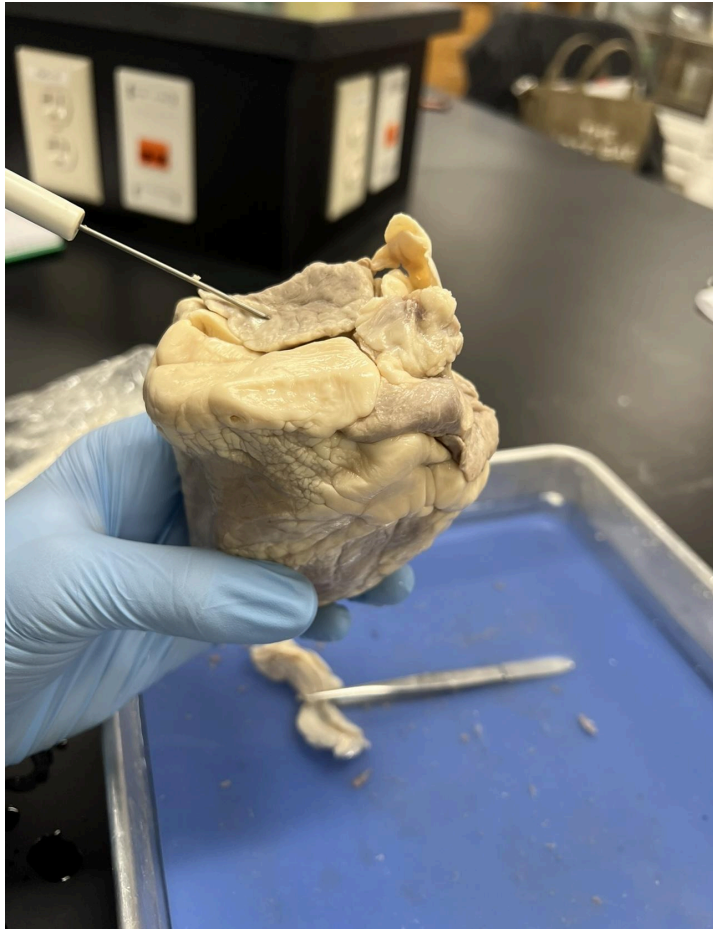

Left auricle



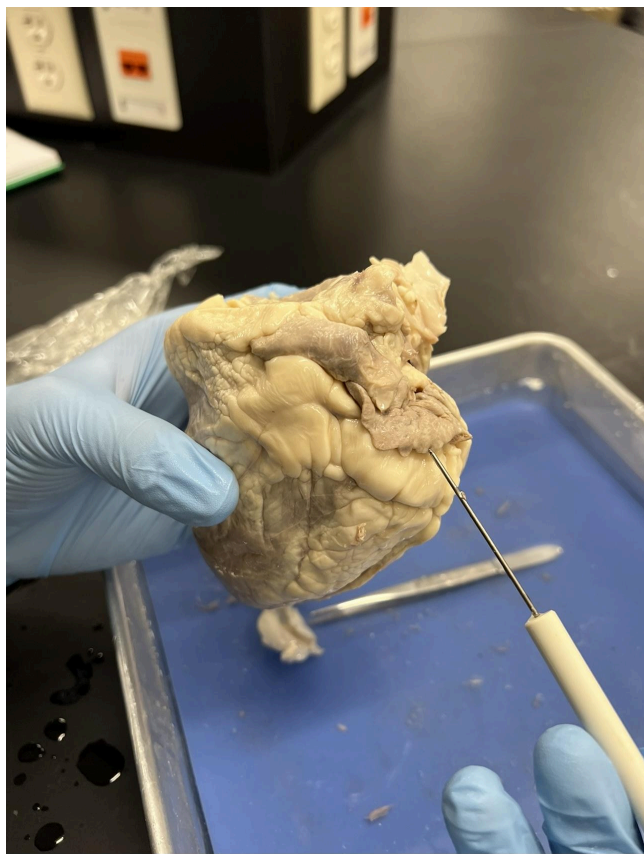

Left ventricle



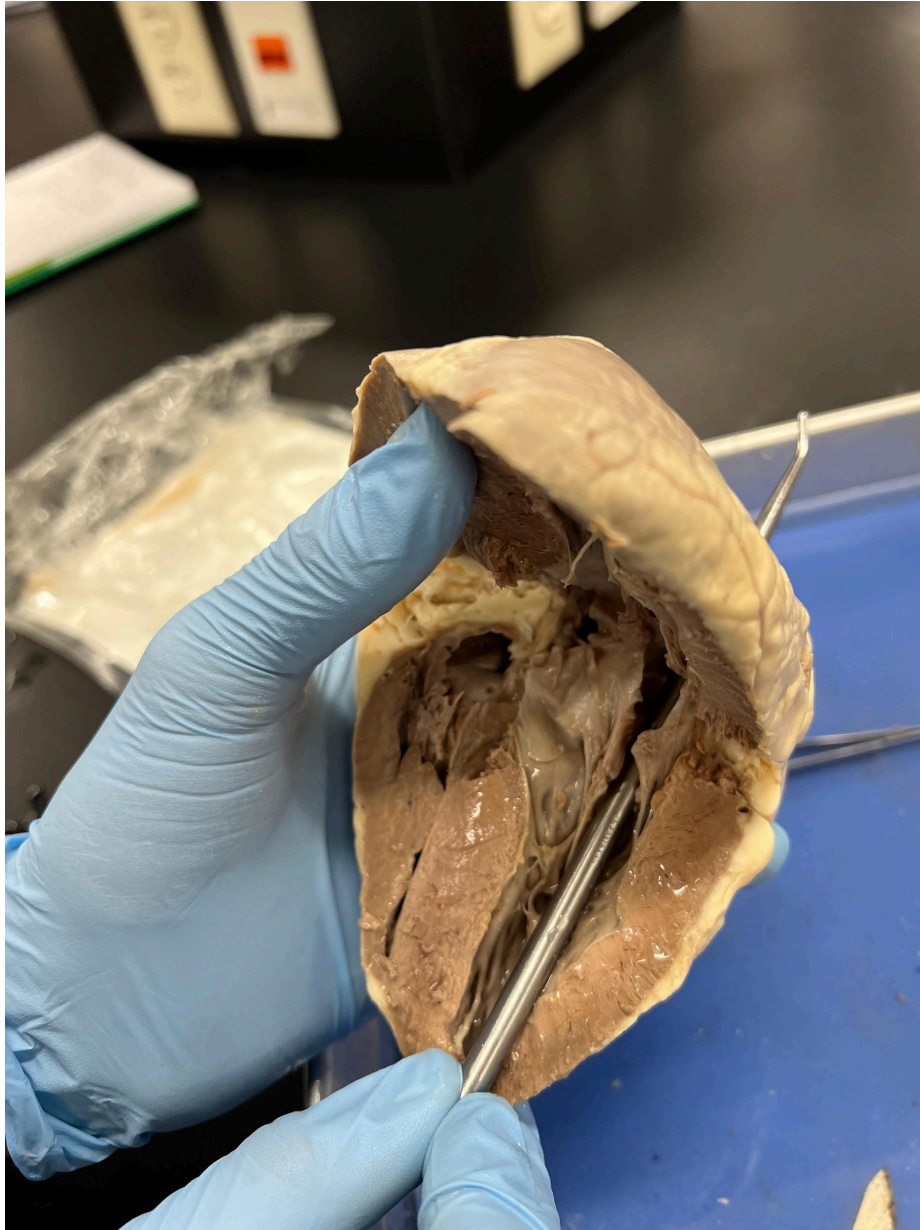

Right ventricle

