Endodontic cases

Case#1

(pulp exposure occurred during crown preparation of lower second premolar)

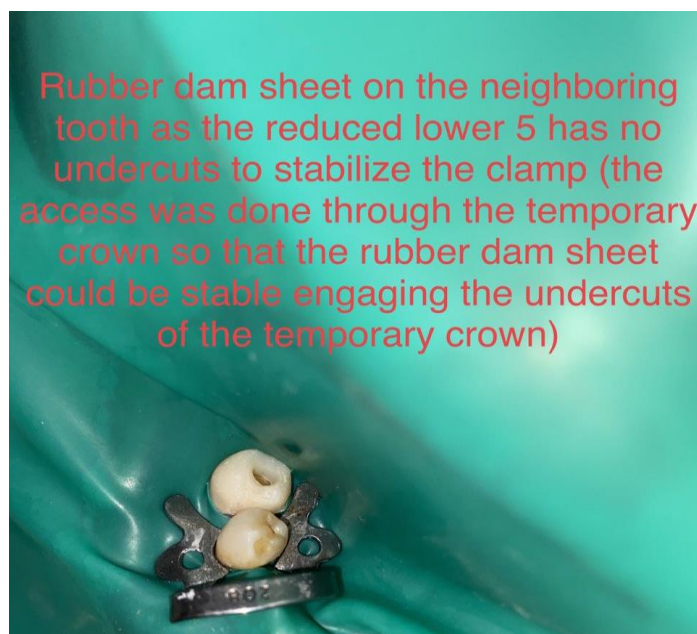

Access cavity done



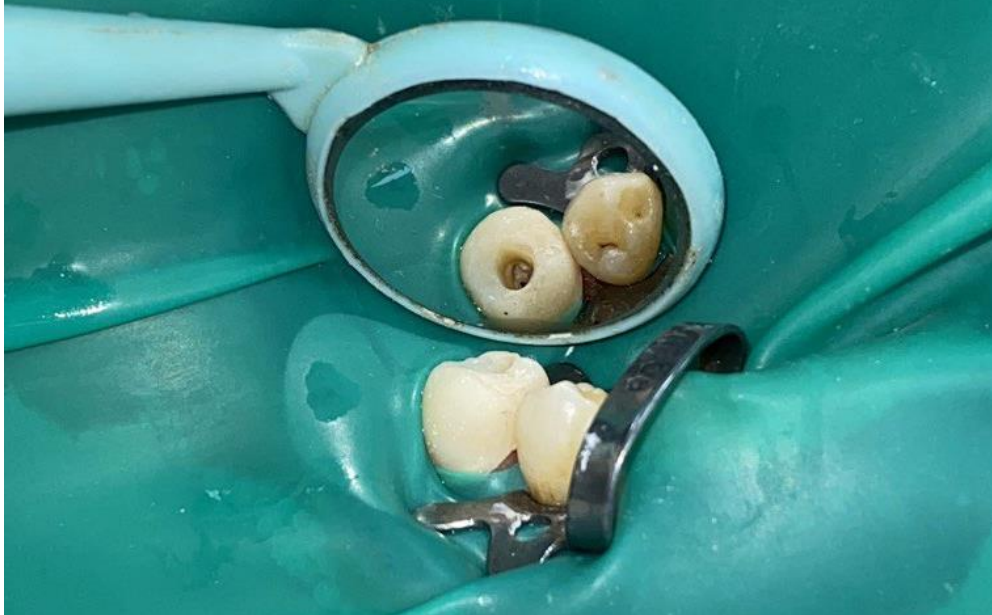

Cleaning and shaping
done

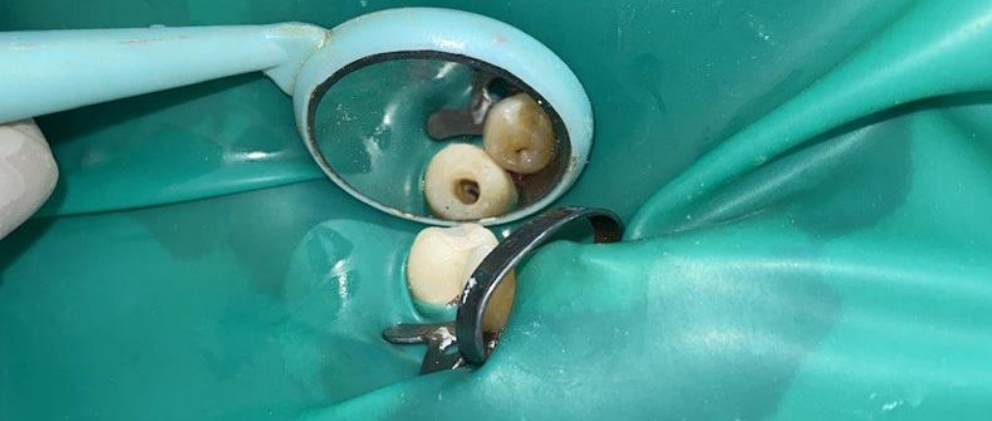

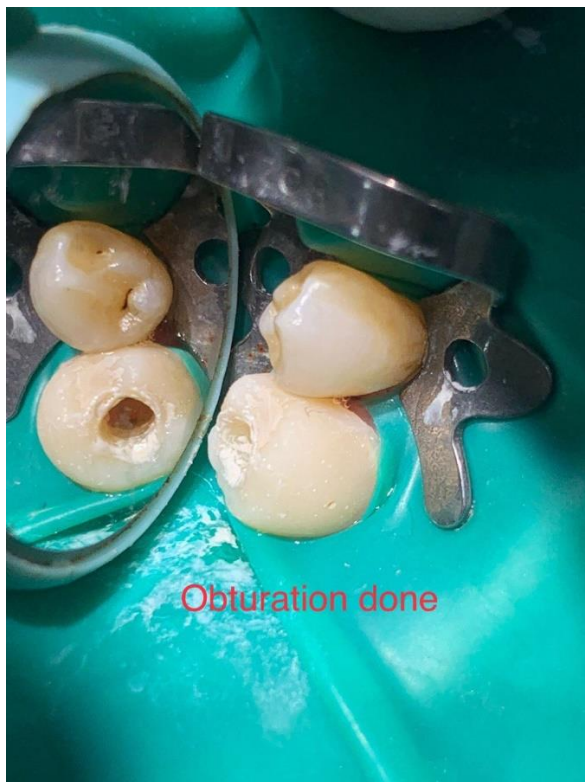

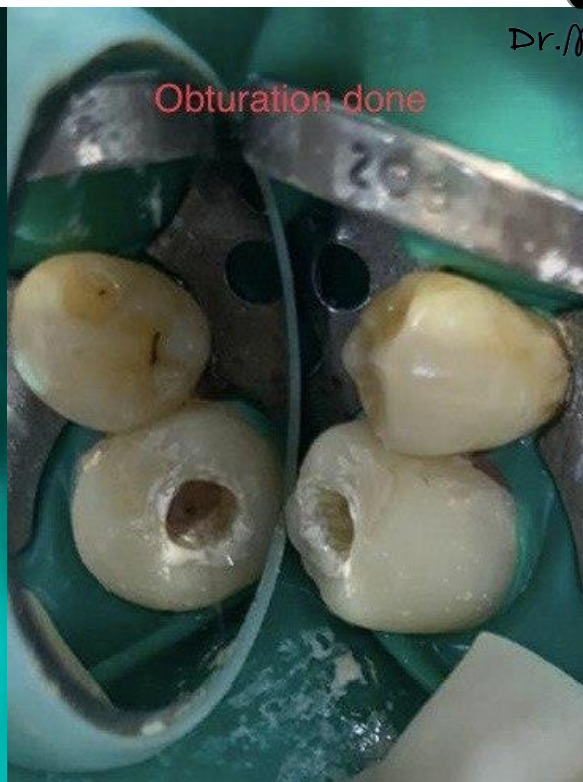

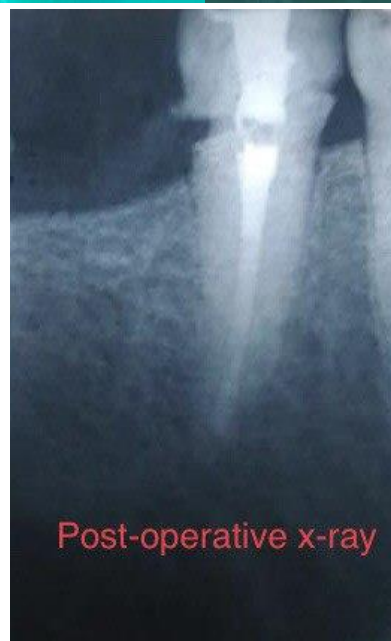

Case#2

(Lower first molar)





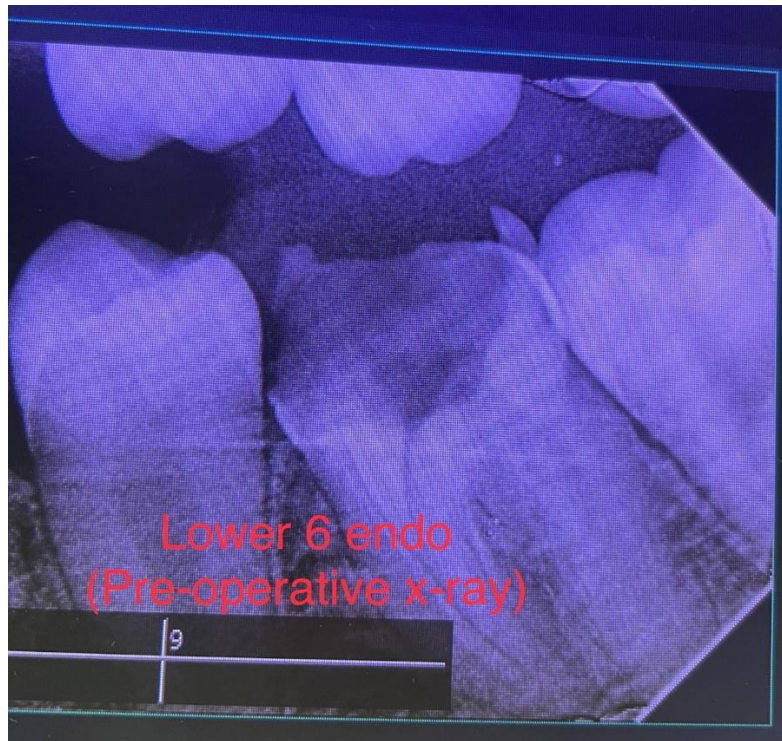

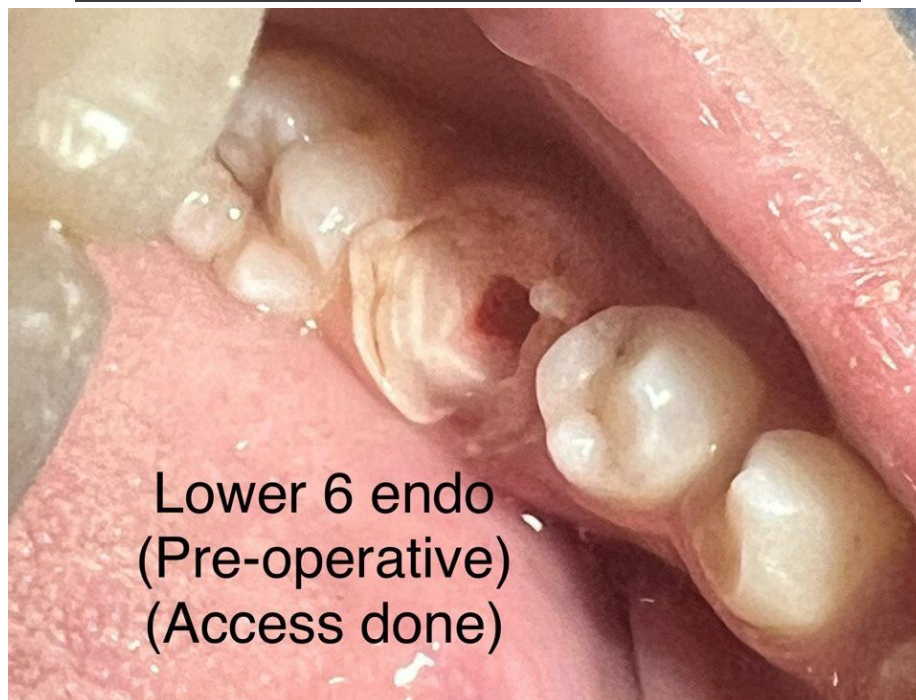

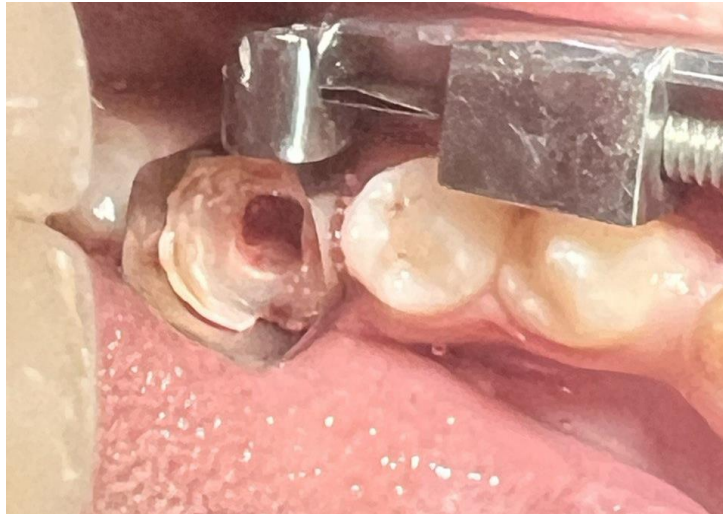

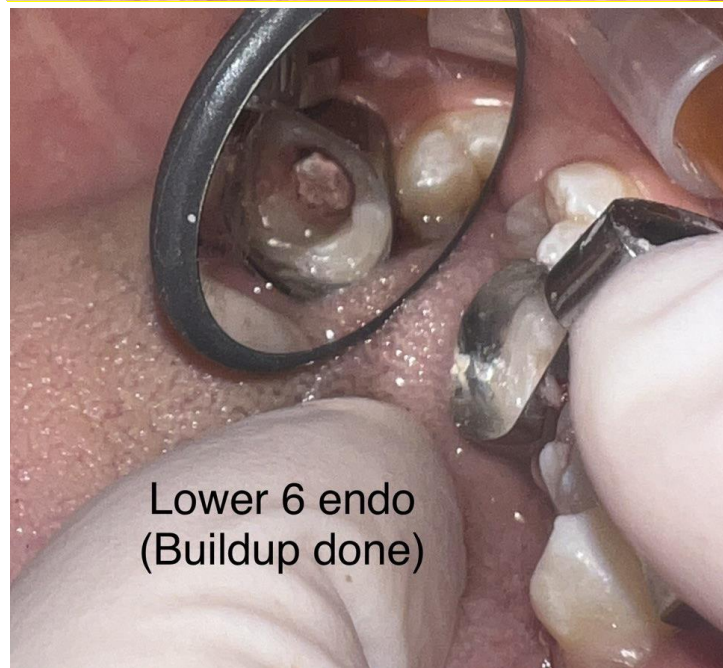

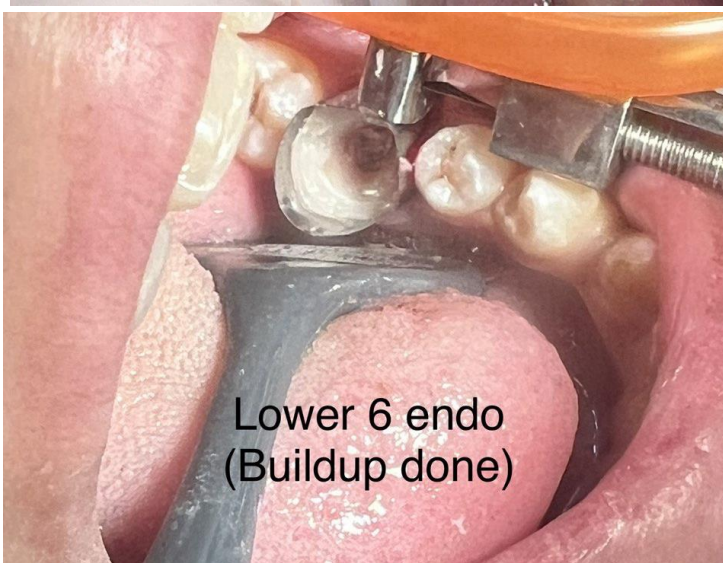

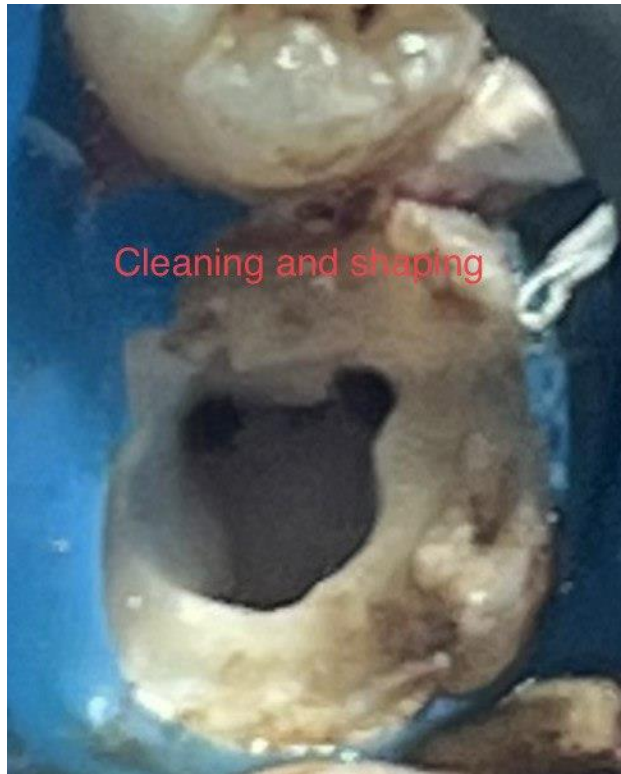

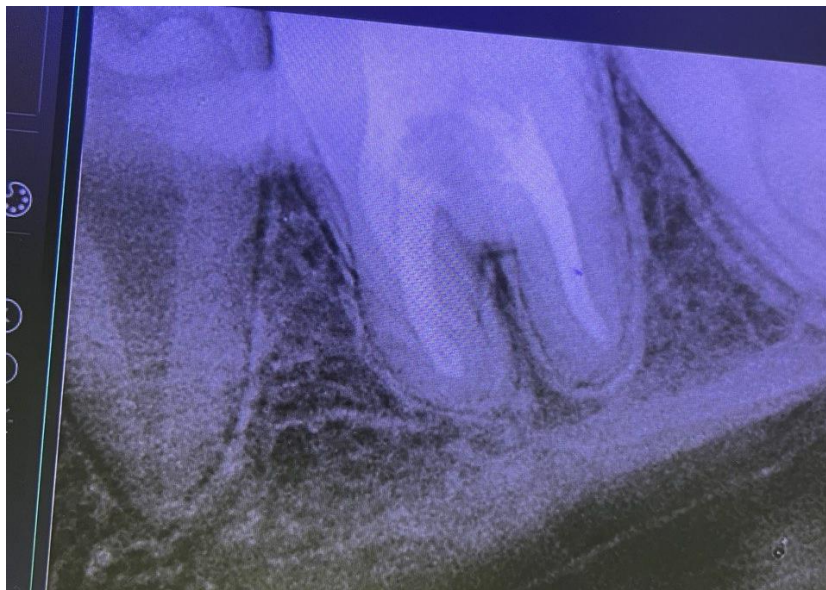

Case#3

(Upper second premolar)





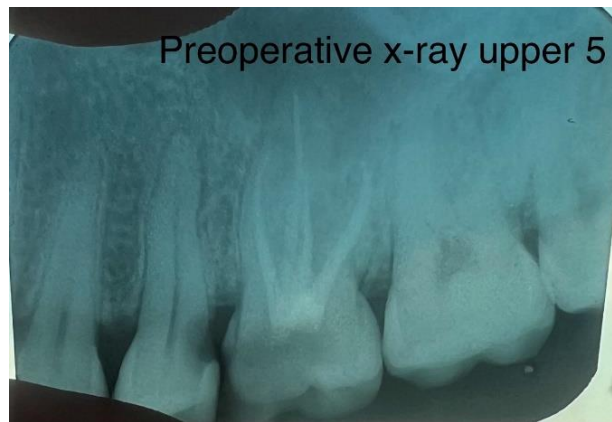

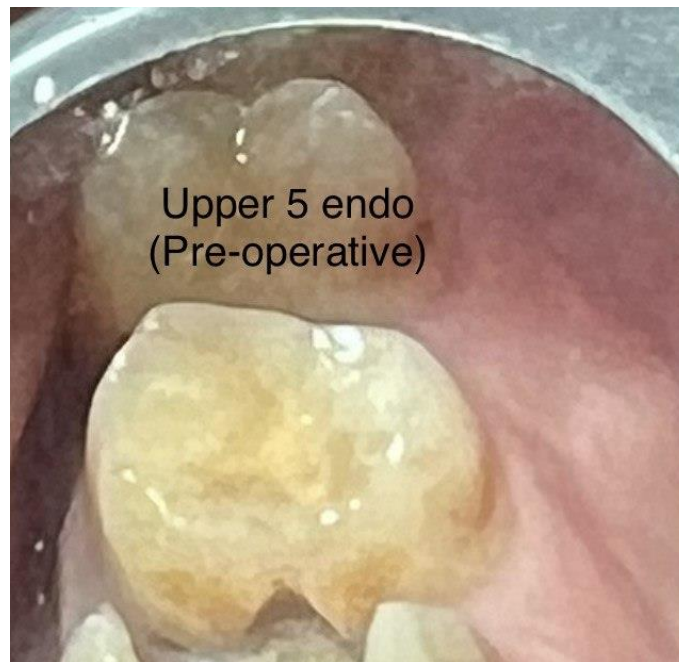

Clearly it is type II canal (according to Vertucci classification)



Case#4

(Upper first molar)



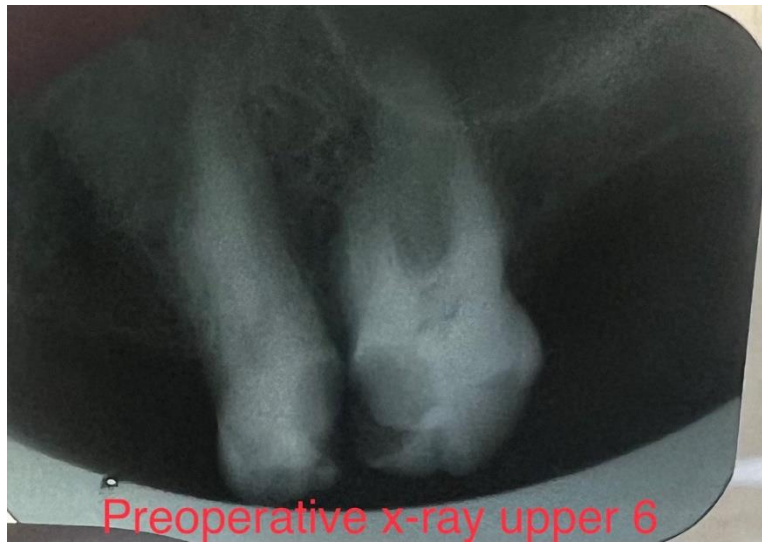

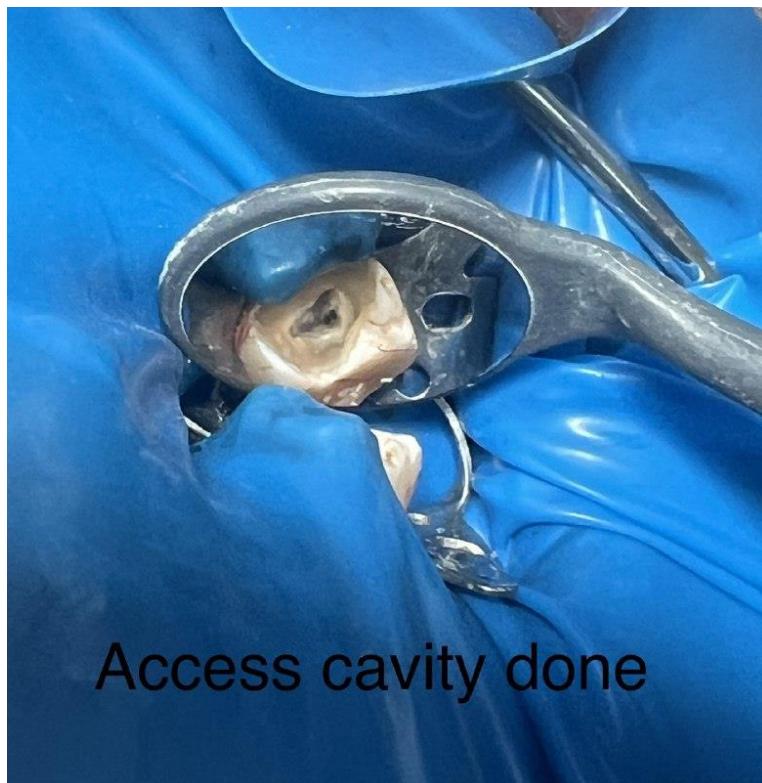

Ongoing case...