

# Endodontic cases

## Case#1

(pulp exposure occurred during crown preparation of lower second premolar)

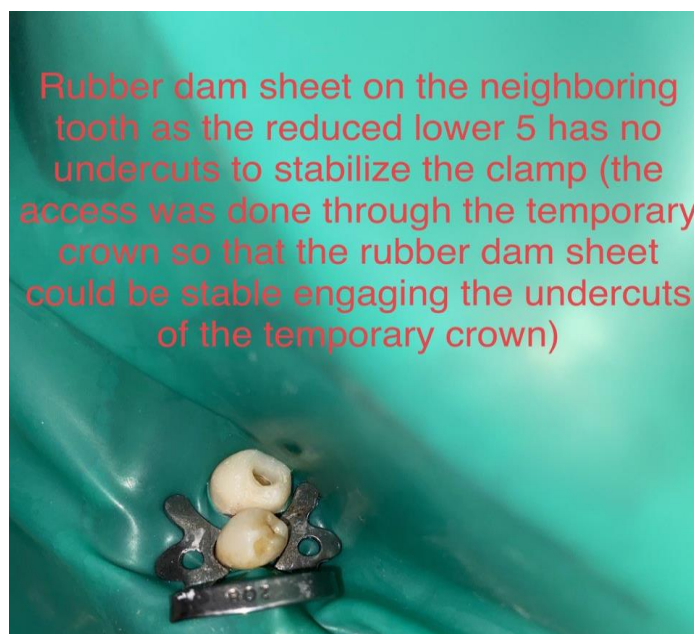

Access cavity done

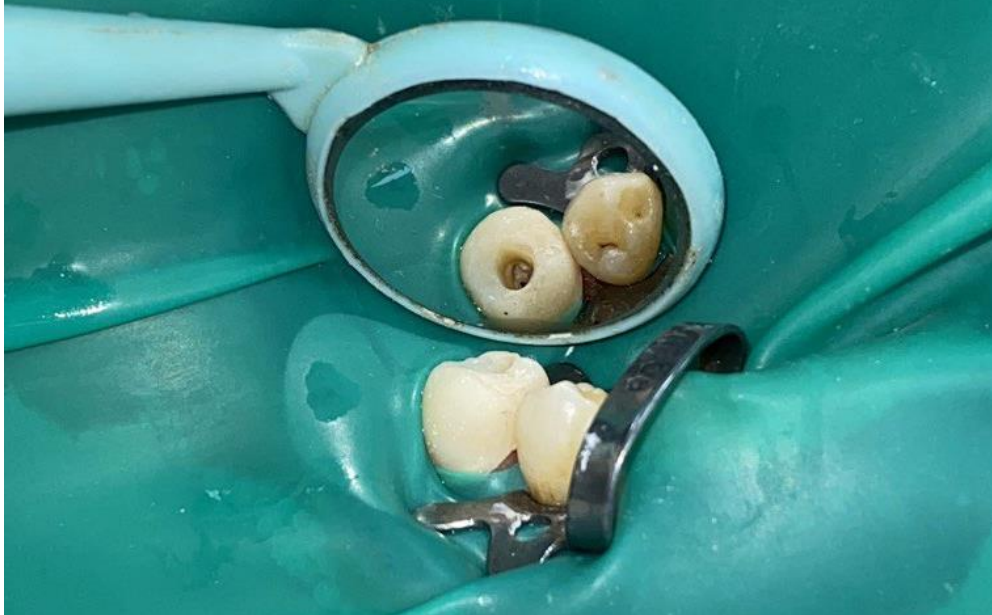

Cleaning and shaping  
done

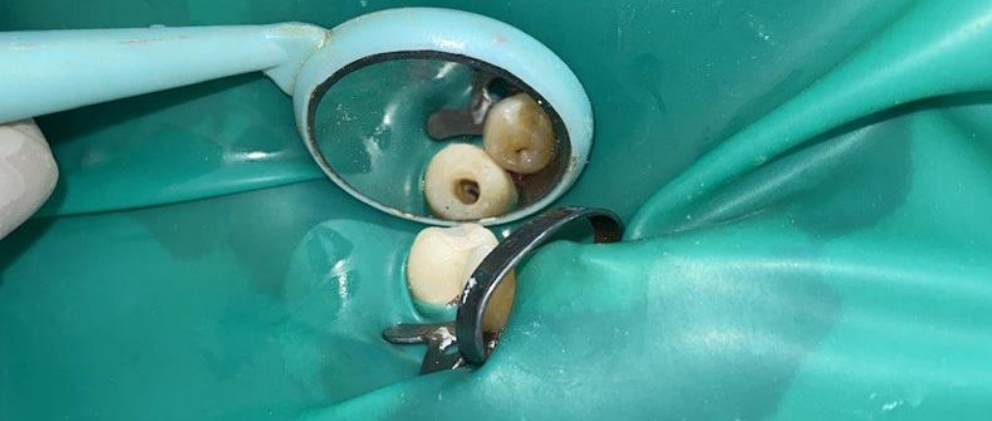

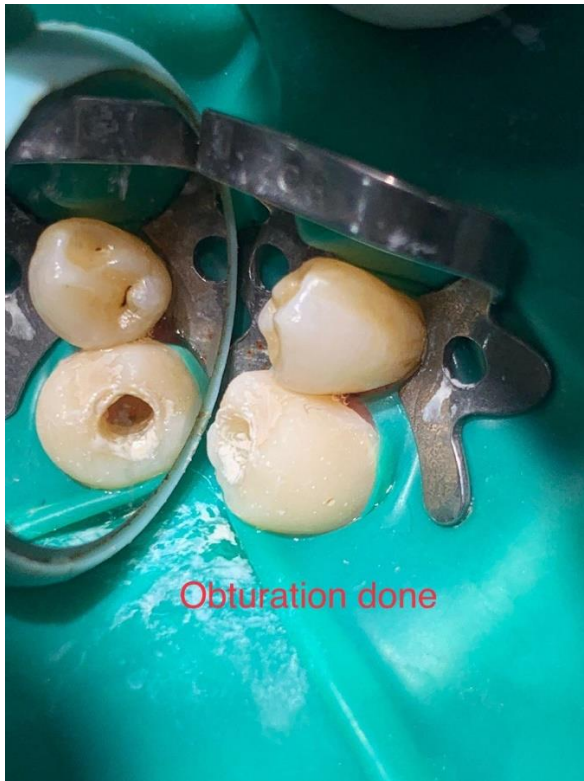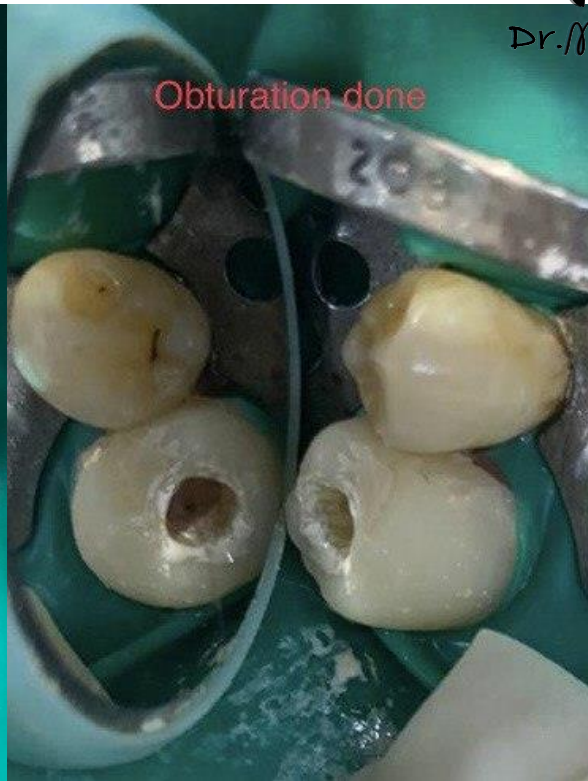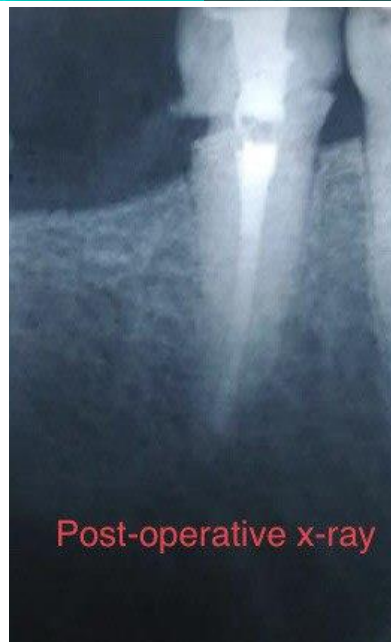



## Case#2

### (Lower first molar)

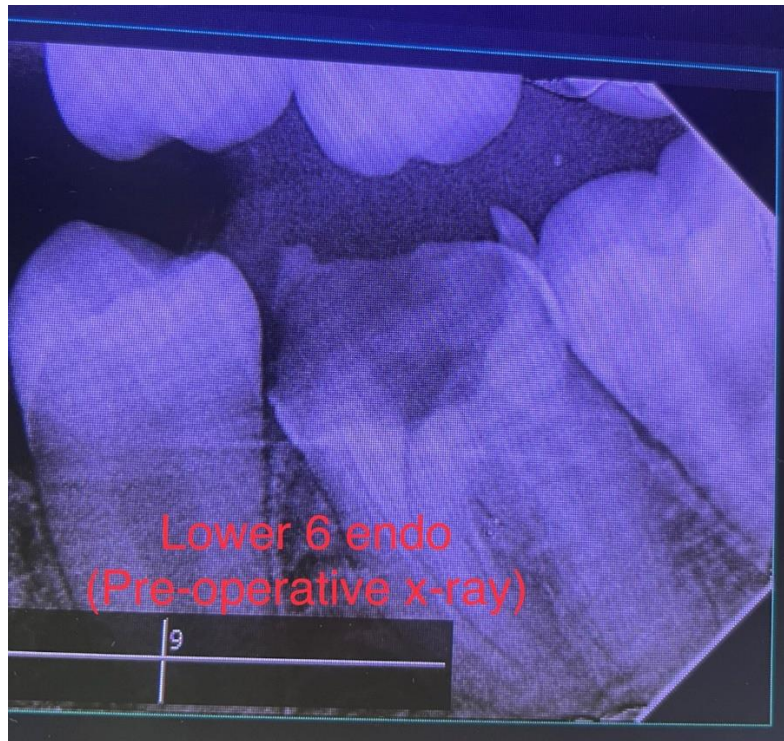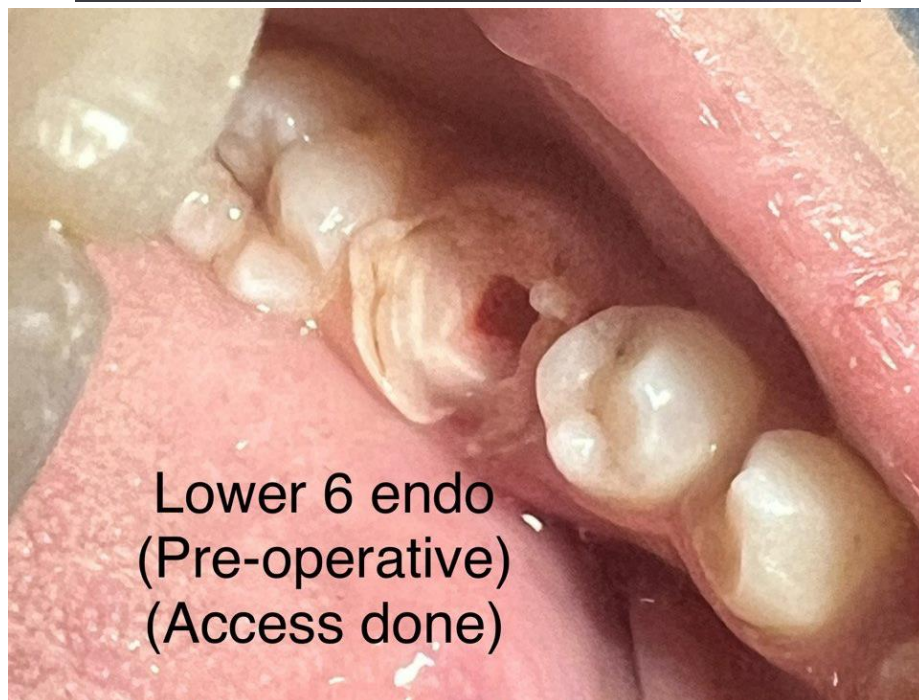

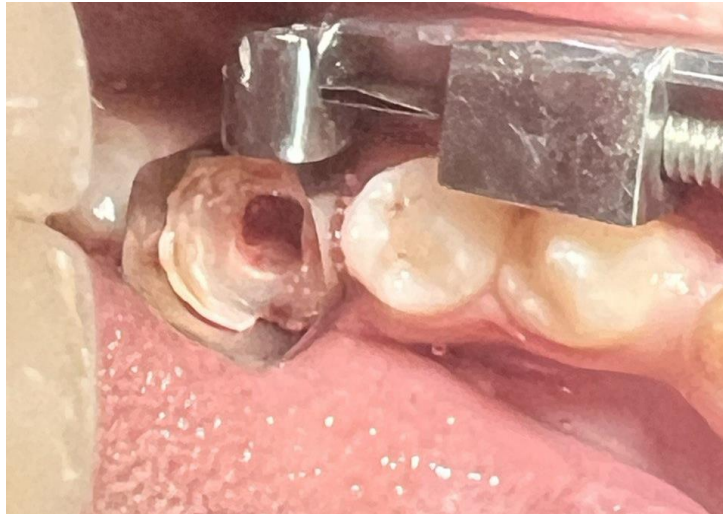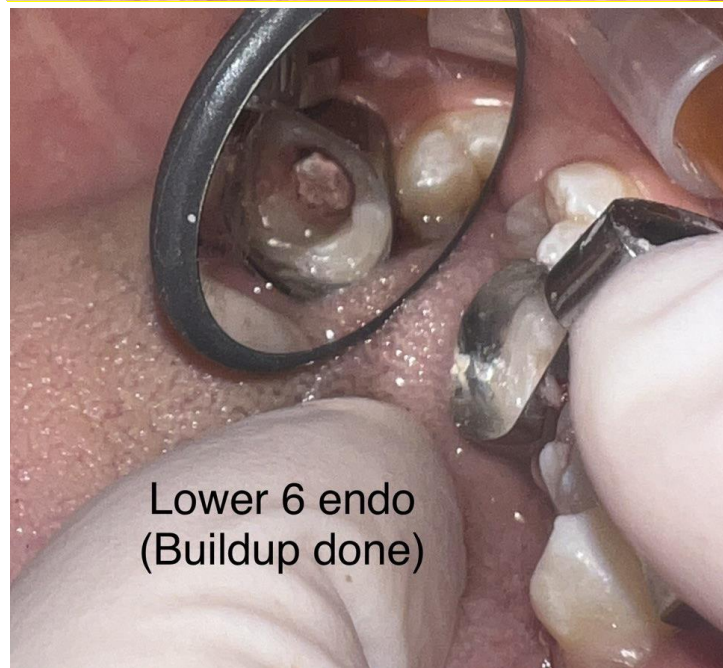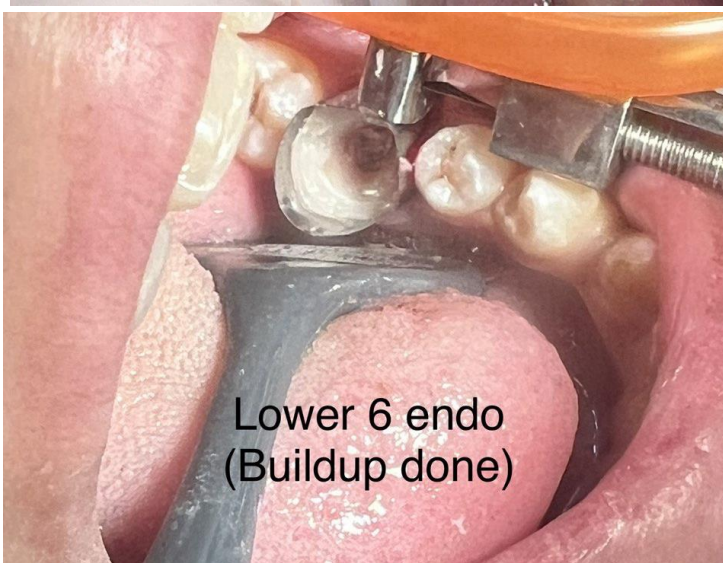



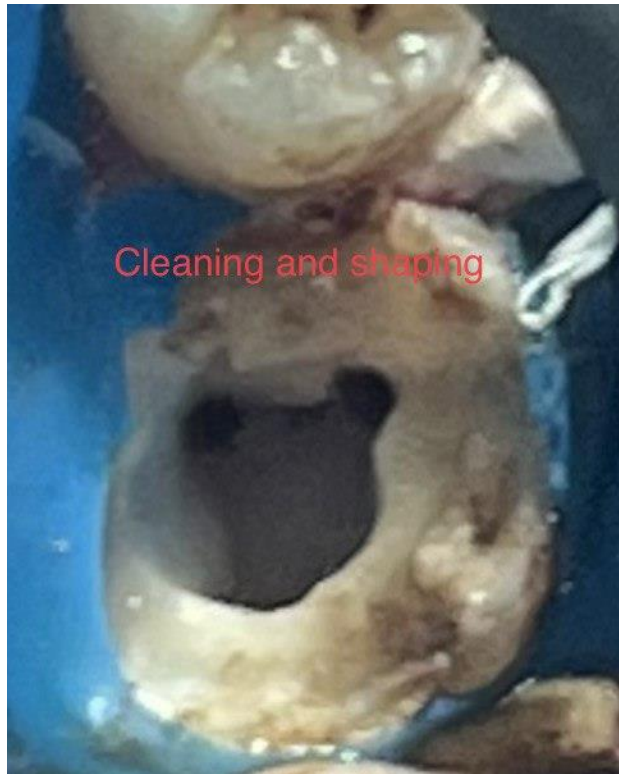

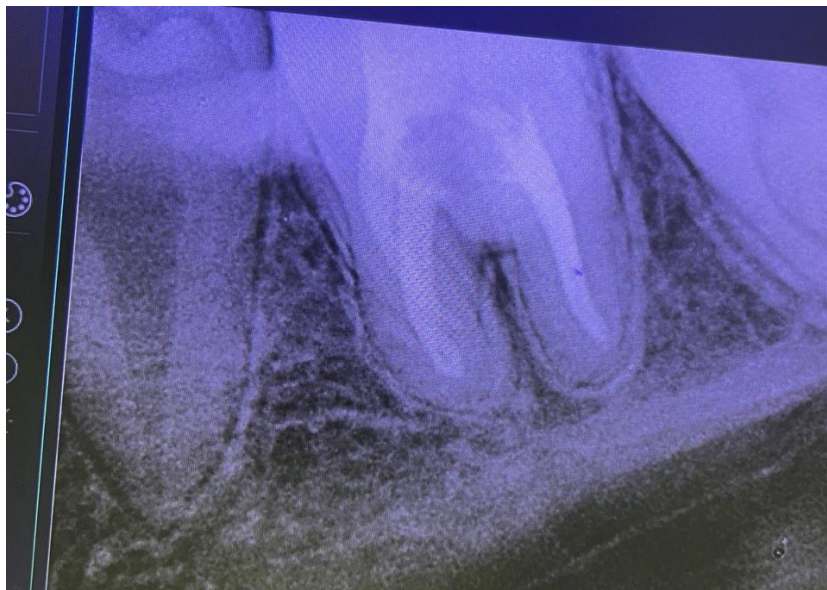

## Case#3

### (Upper second premolar)

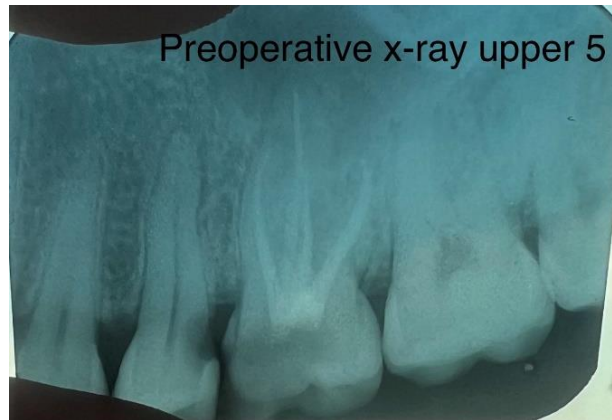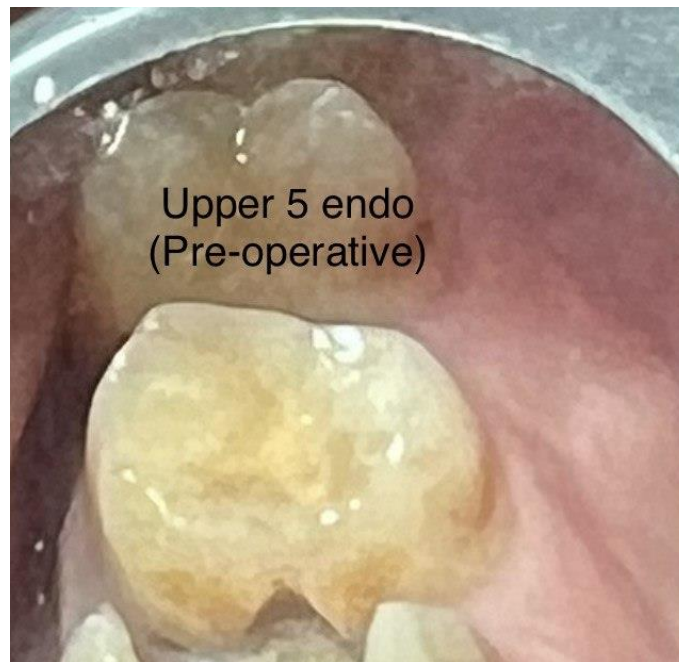



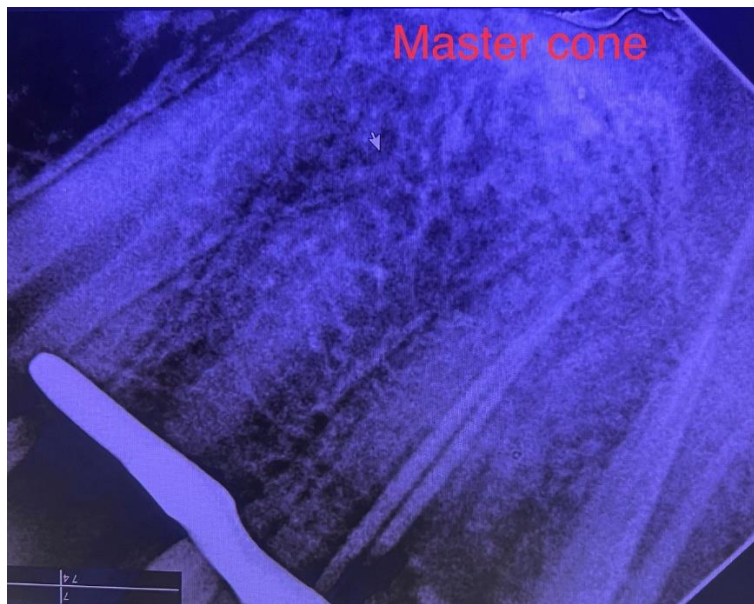

Clearly it is type II canal (according to Vertucci classification)



## Case#4

(Upper first molar)





