

Fixed prosthodontics

Case#1

(Patient complaining of discolored endo-treated upper left central due to trauma in childhood)

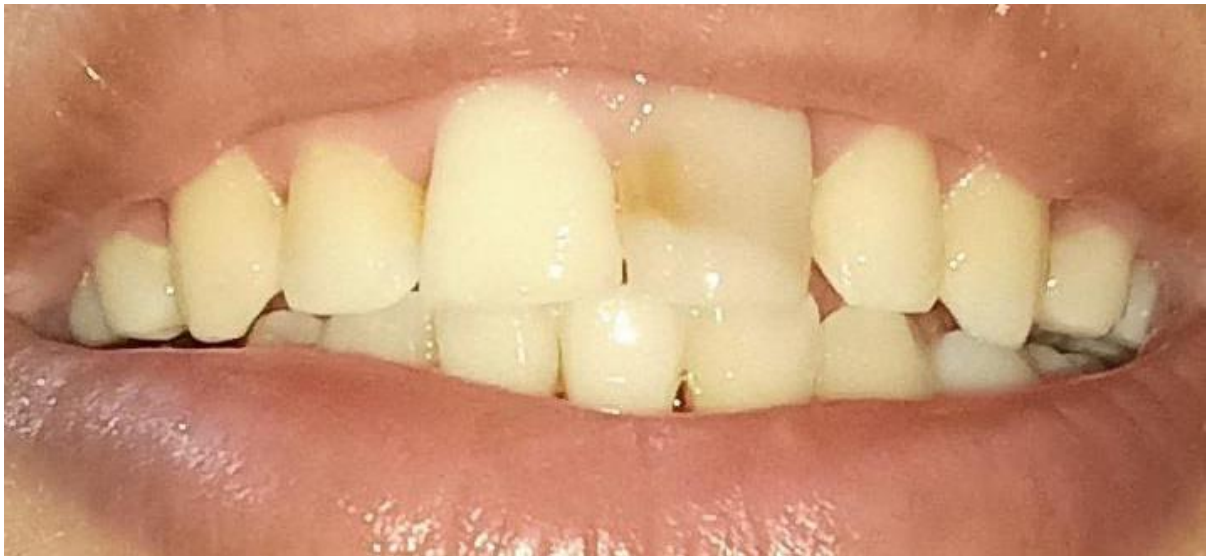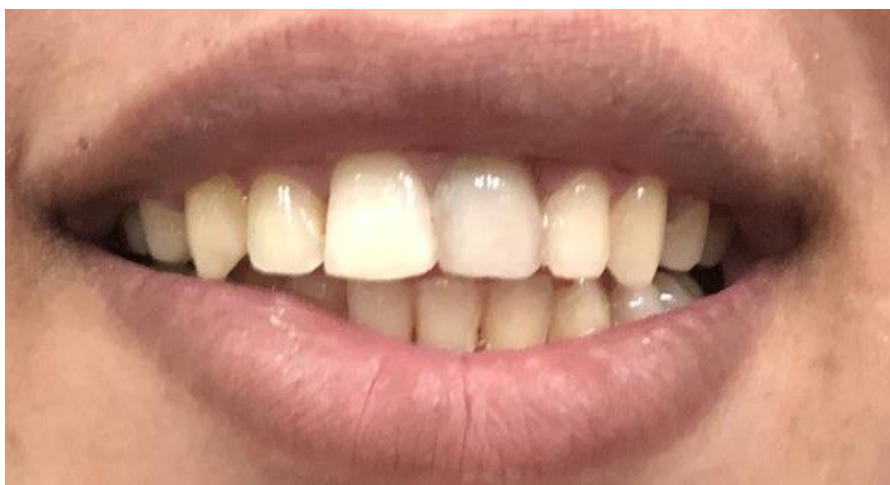

(Customized fiber post inserted followed by core build up)

Preparation

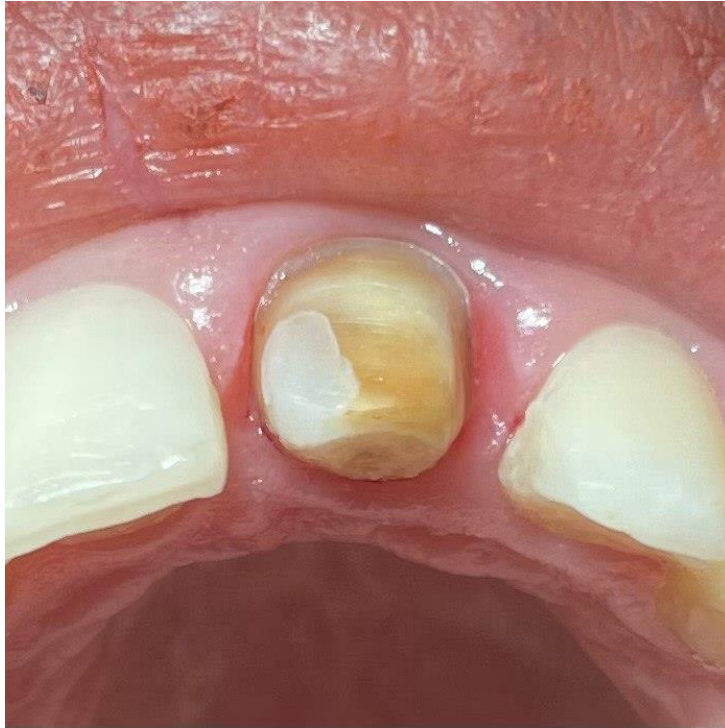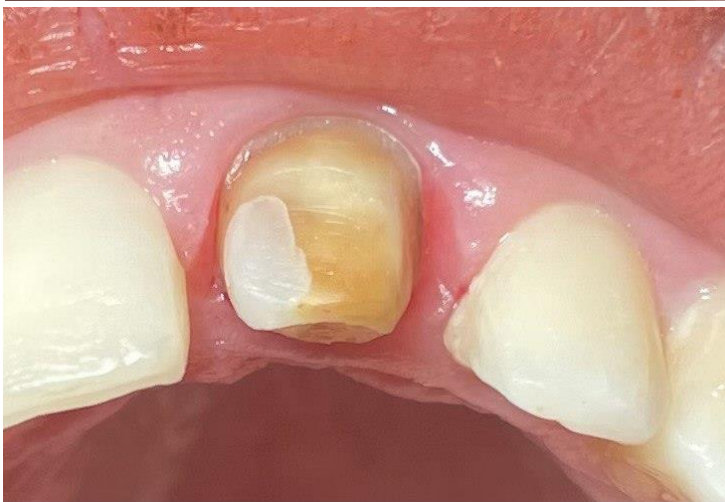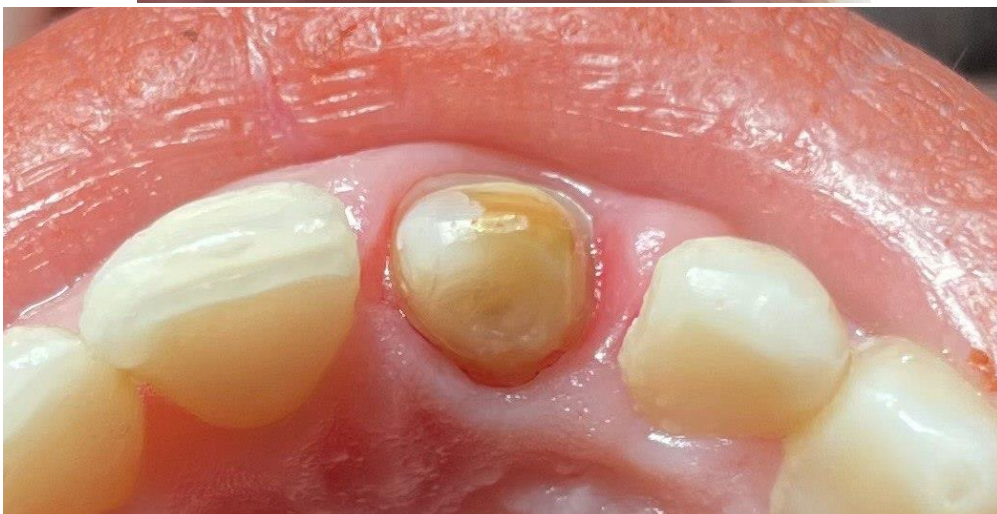

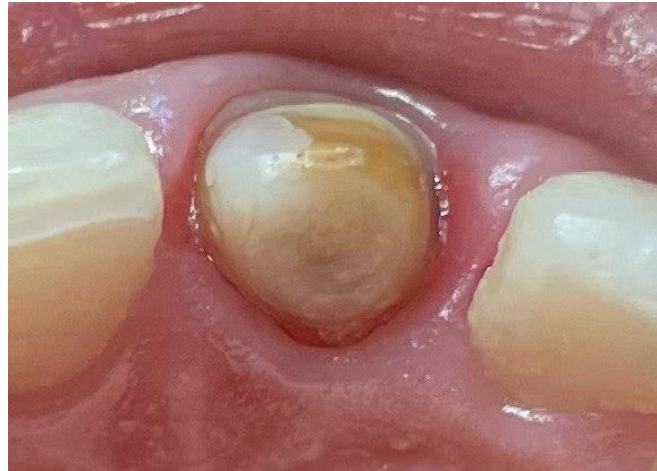

Then an impression is taken and sent to lab

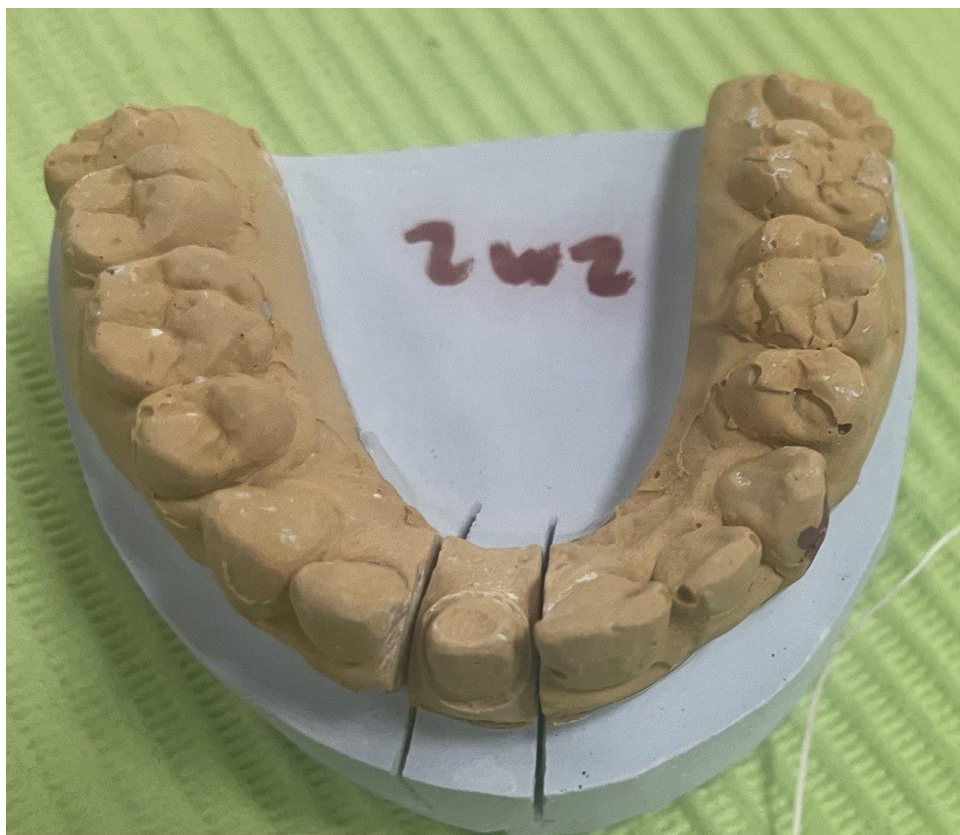

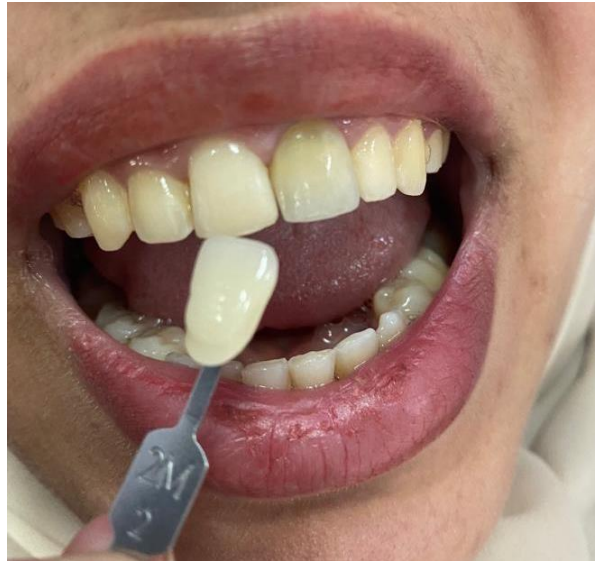

(First try-in)

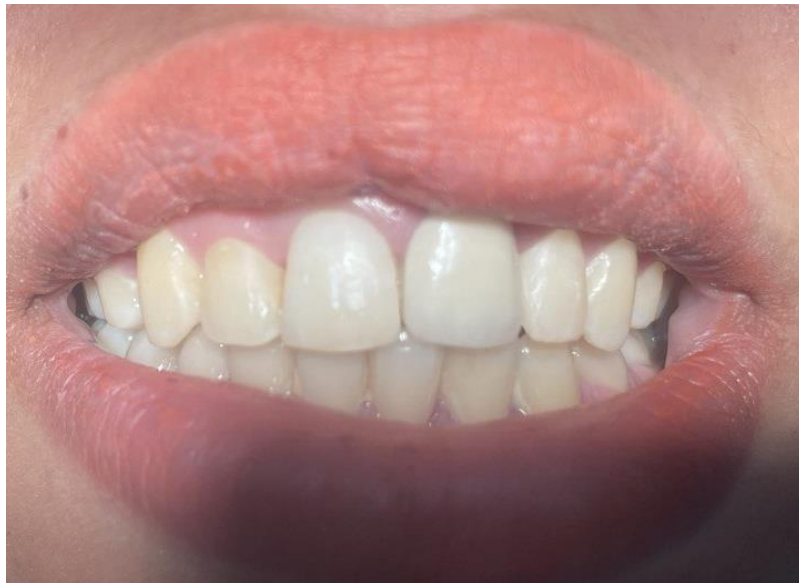

(Second try-in)

Delivery

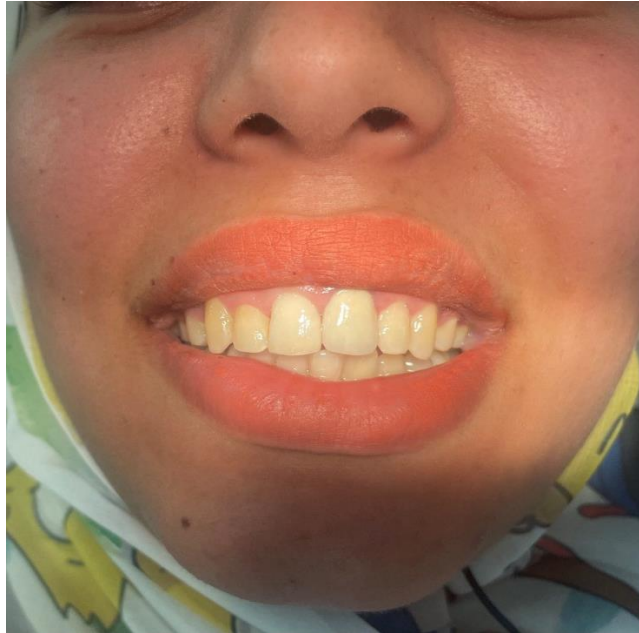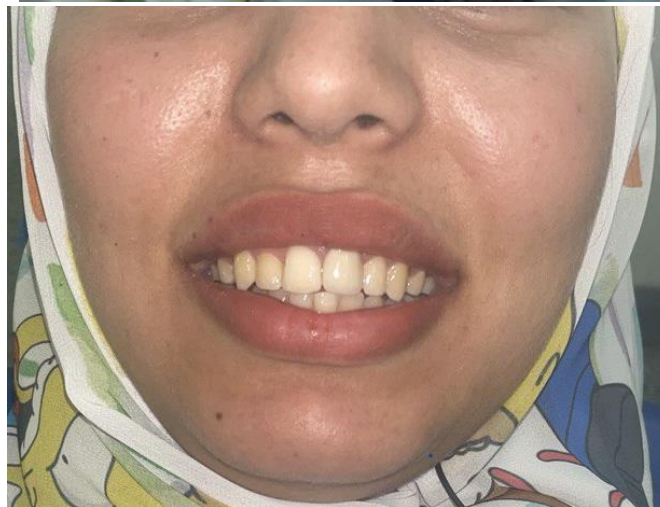

Case#2

(A Zirconia bridge replacing missing upper second premolar)

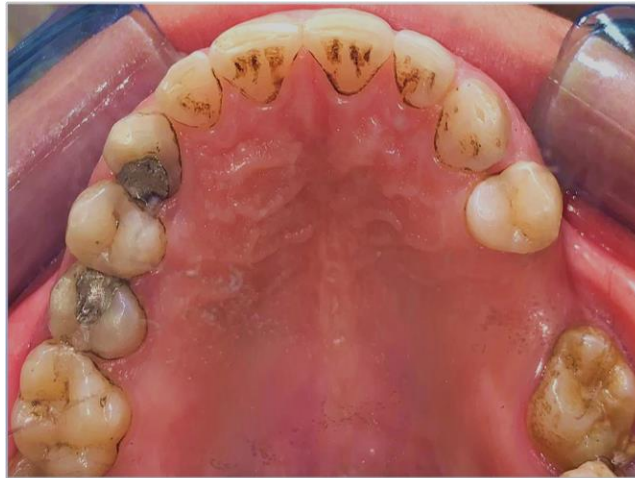

(Preoperative)

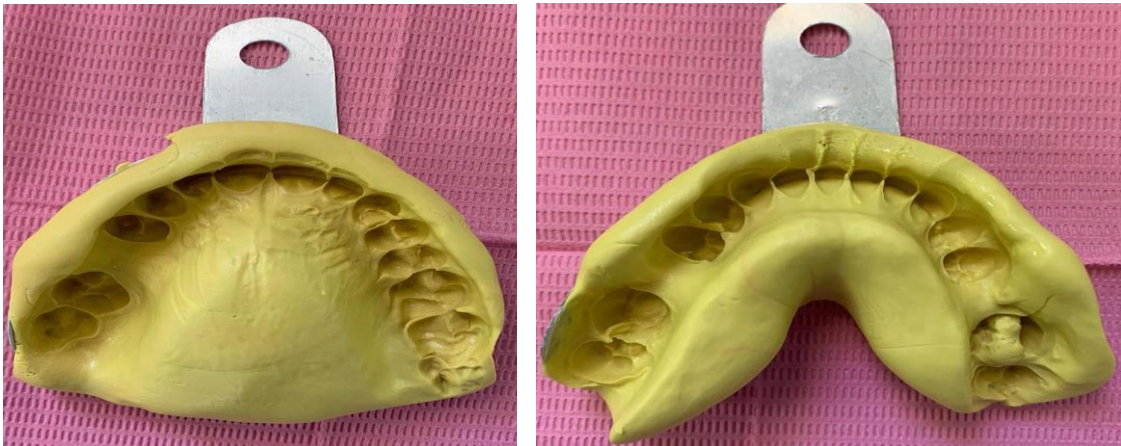

(Primary impression)

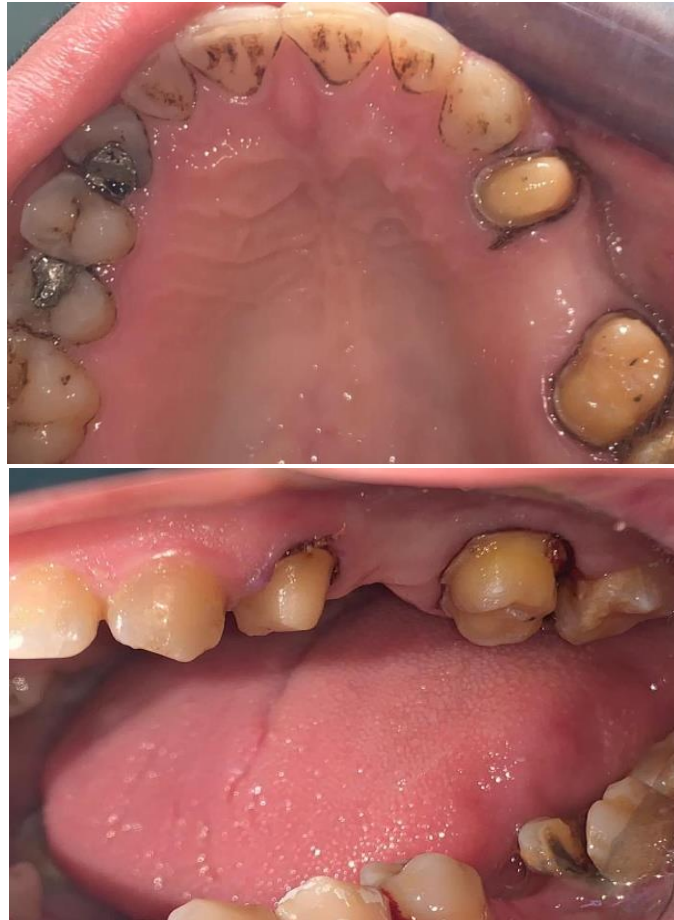

(Abutments preparation)

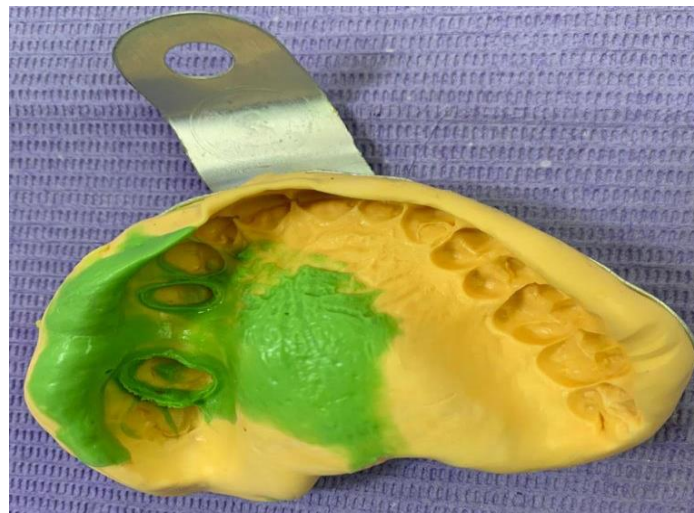

(2ry impression for bridge)

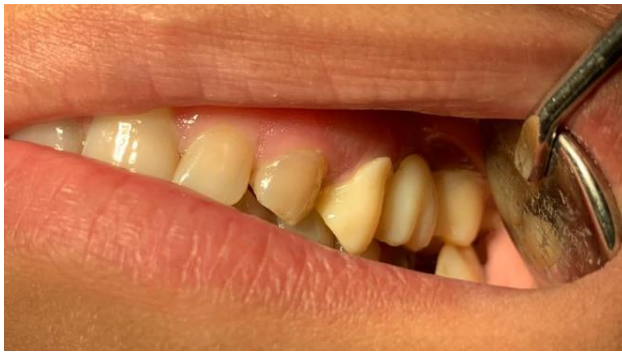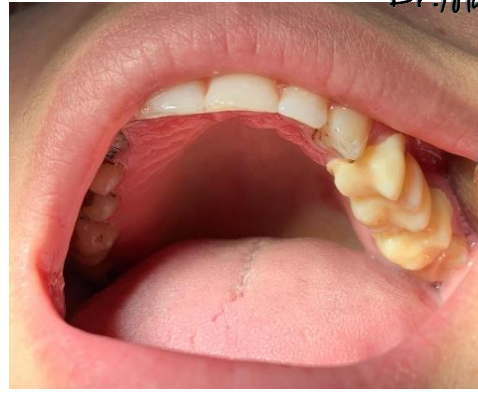

(Temporary bridge)

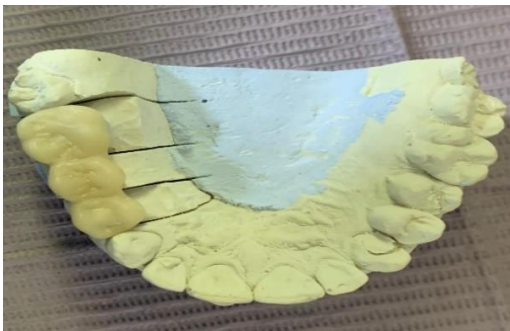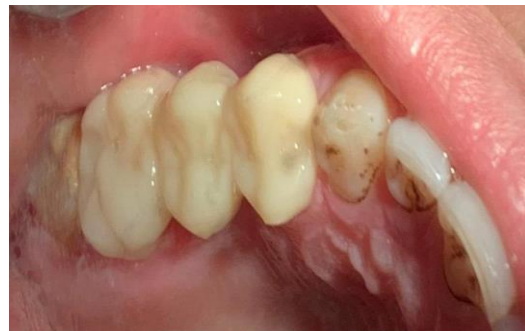

(Try in {PMMA} {used as temporary bridge})

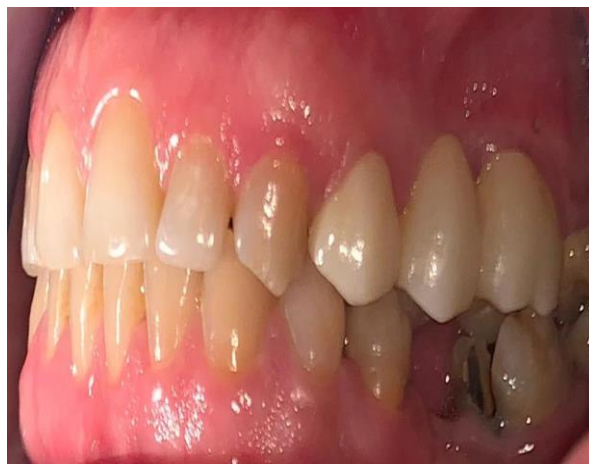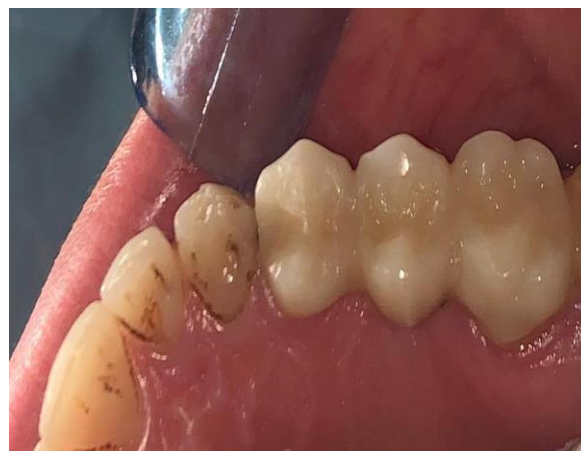

(Delivery of zirconia bridge)

Case#3

(A Zirconia bridge replacing missing lower first molar)

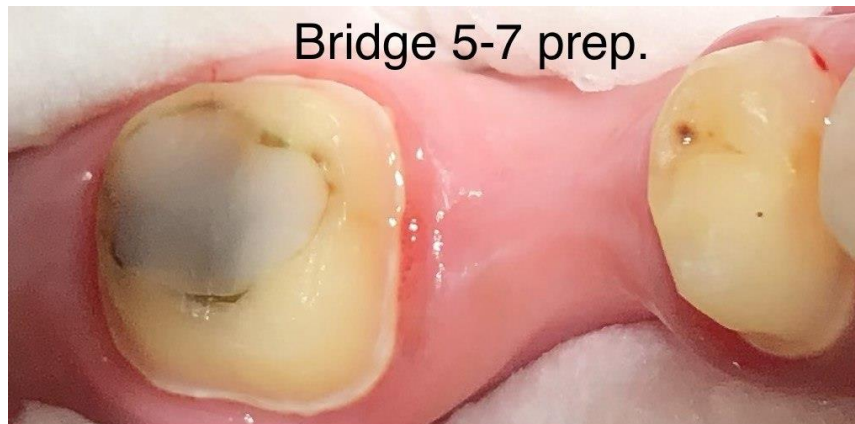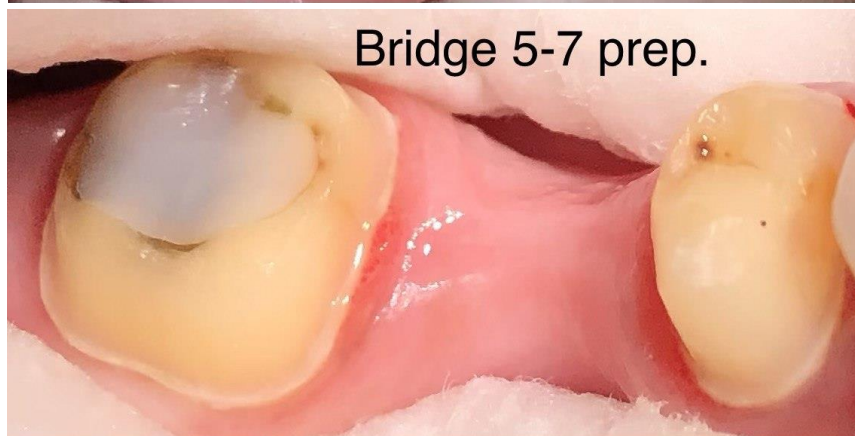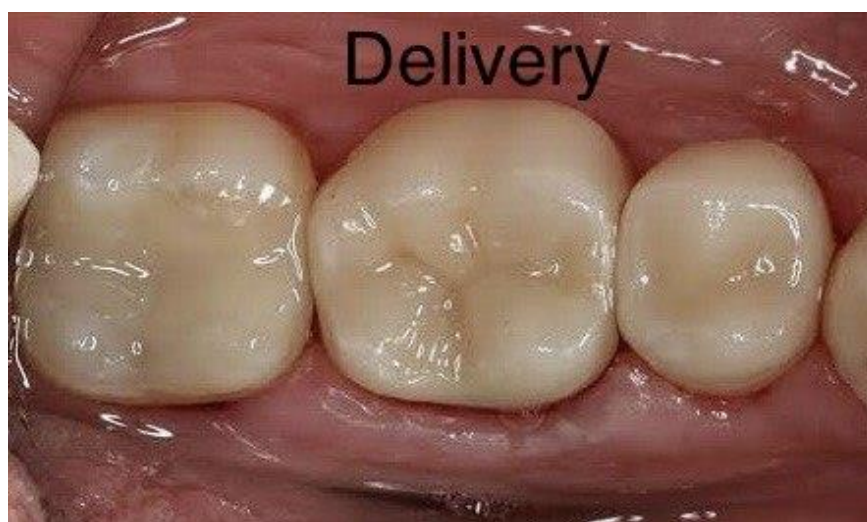

Case#4

(Inlay replacing defective amalgam restoration in lower second molar)

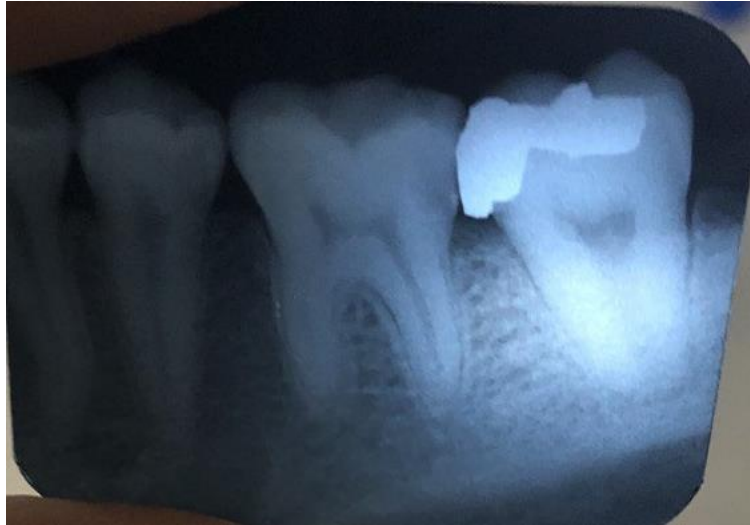

(Preoperative x-ray)

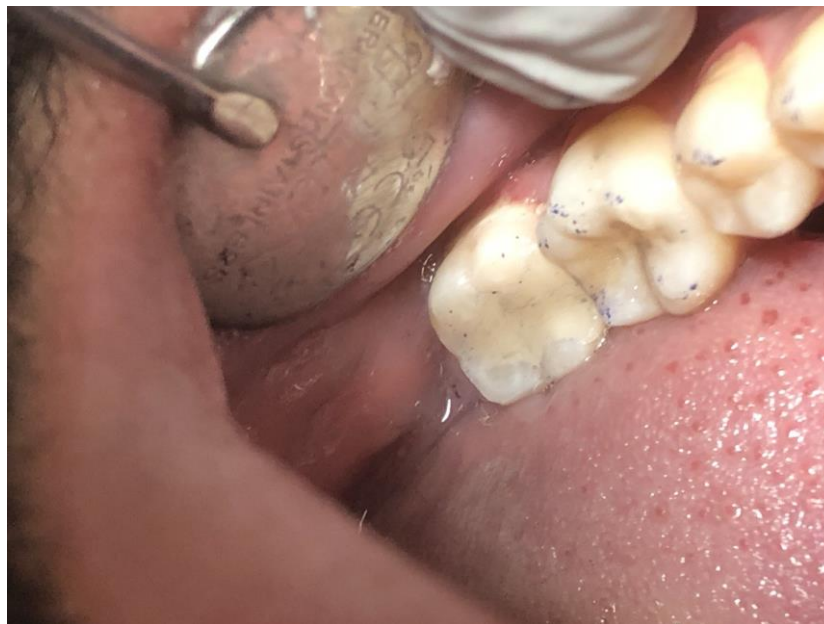

(Postoperative clinical pic of inlay in lower second molar)

Case#5

(PCC in endotreated lower second premolar)

Preparation

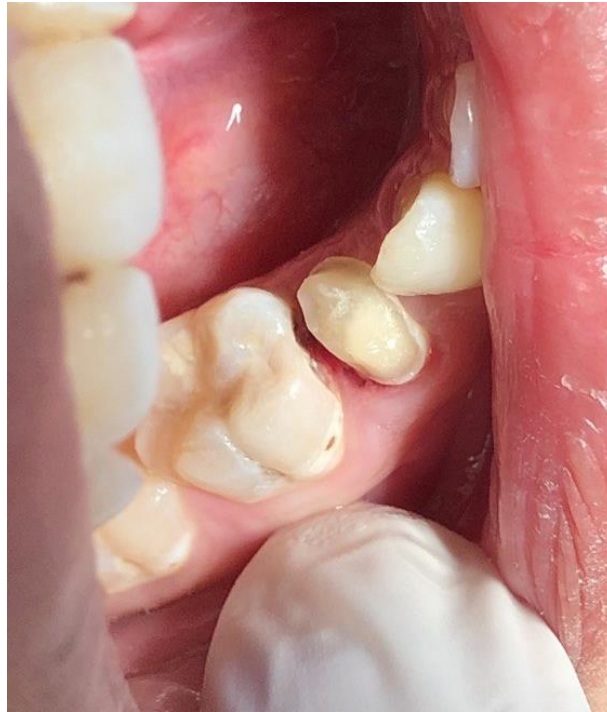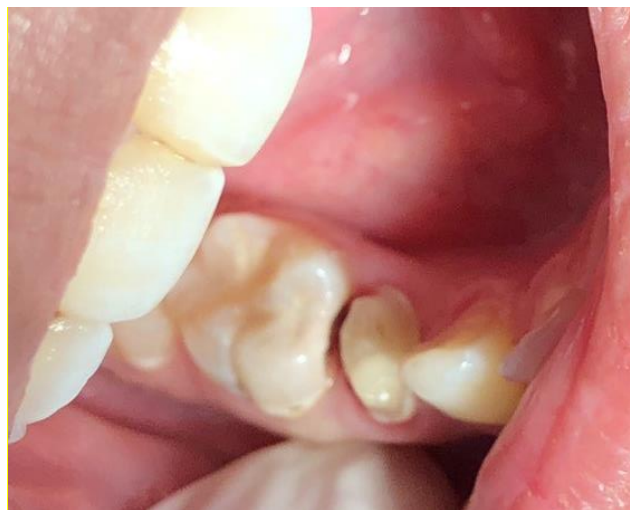

Delivery

