# Implants for lower left first and second molar











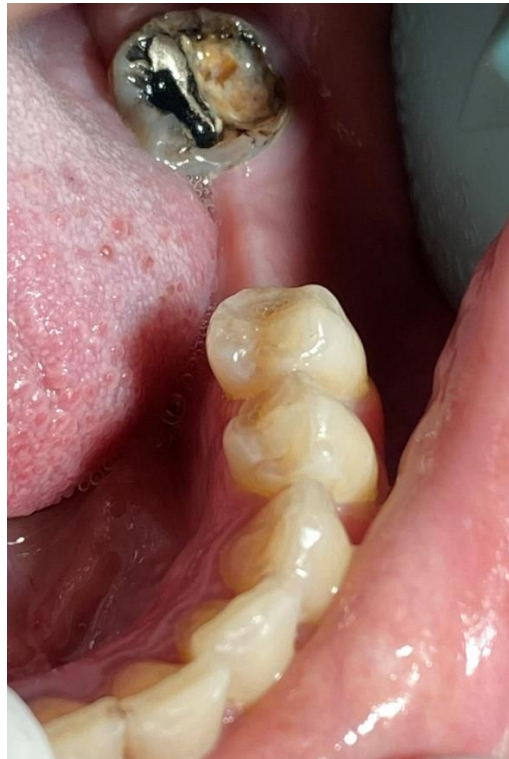

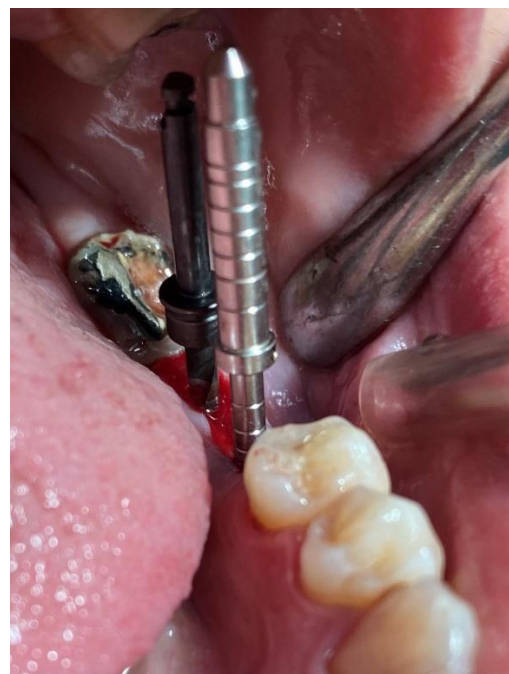

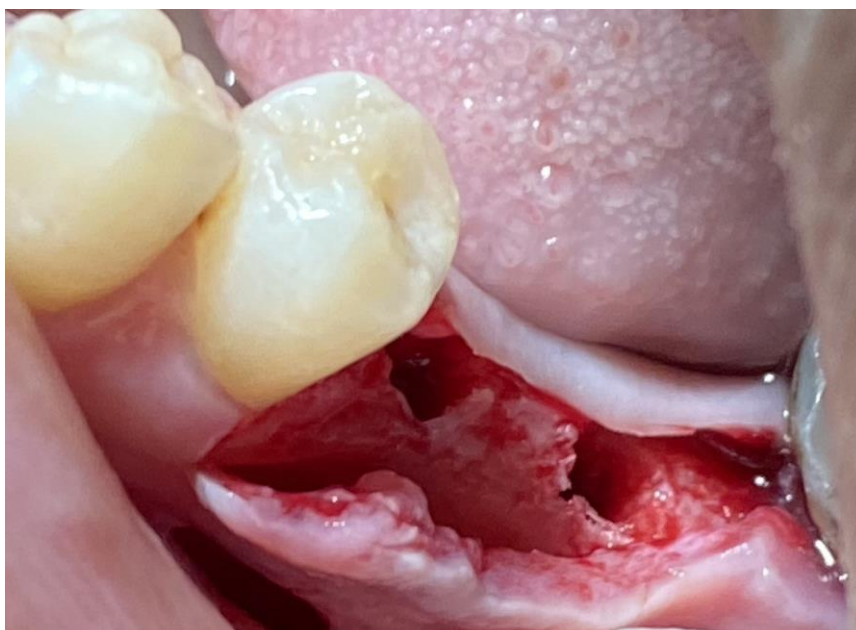

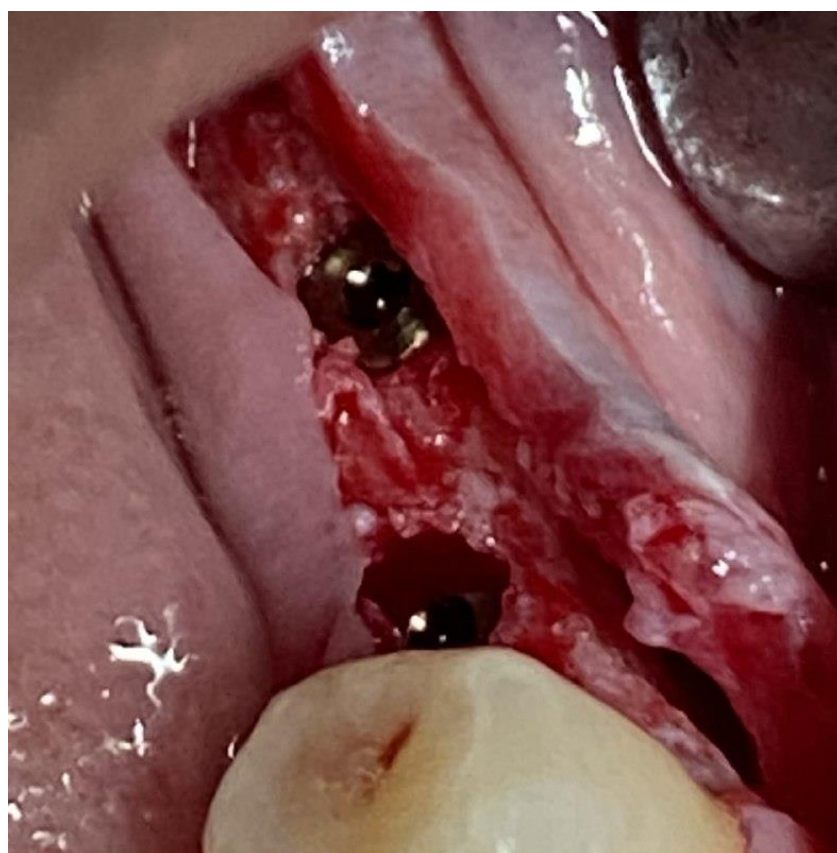

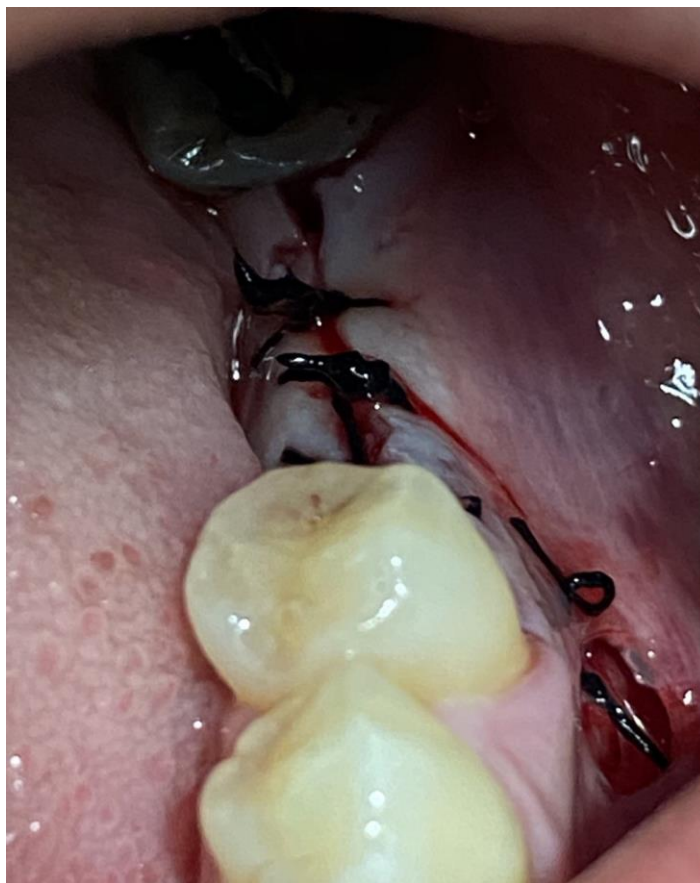

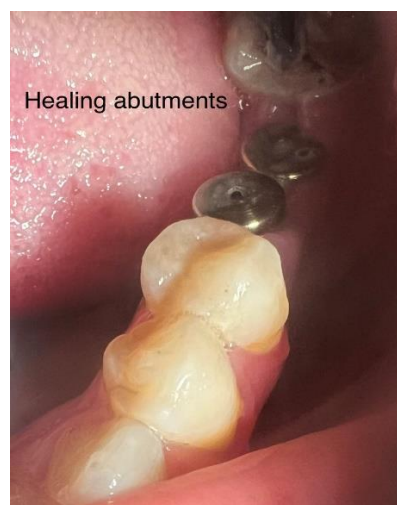

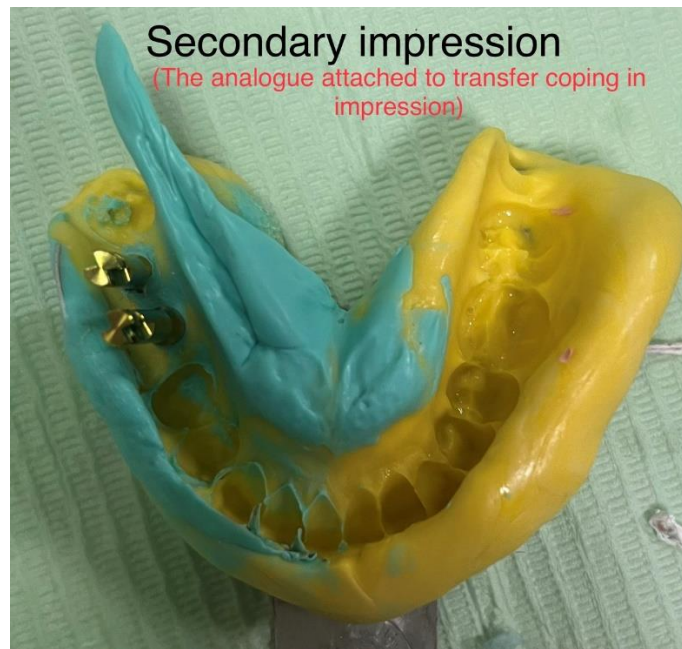

(secondary impression using closed tray technique)

