

# Operative Cases

## Case#1

Palatal Class V

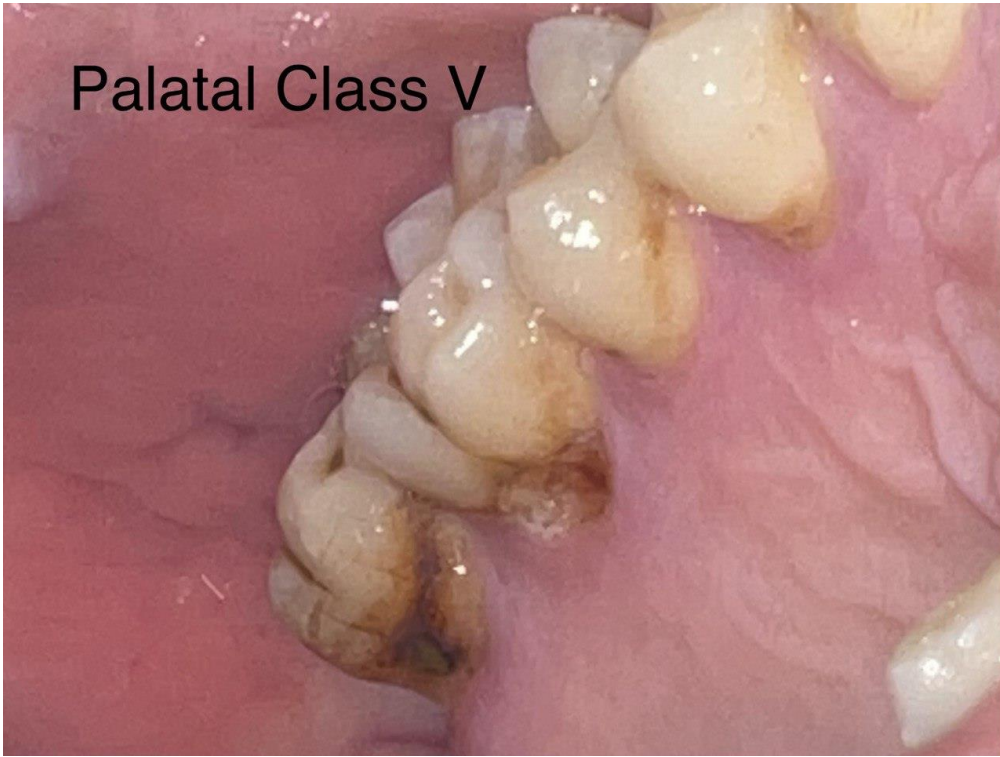

Palatal Class V  
After GI

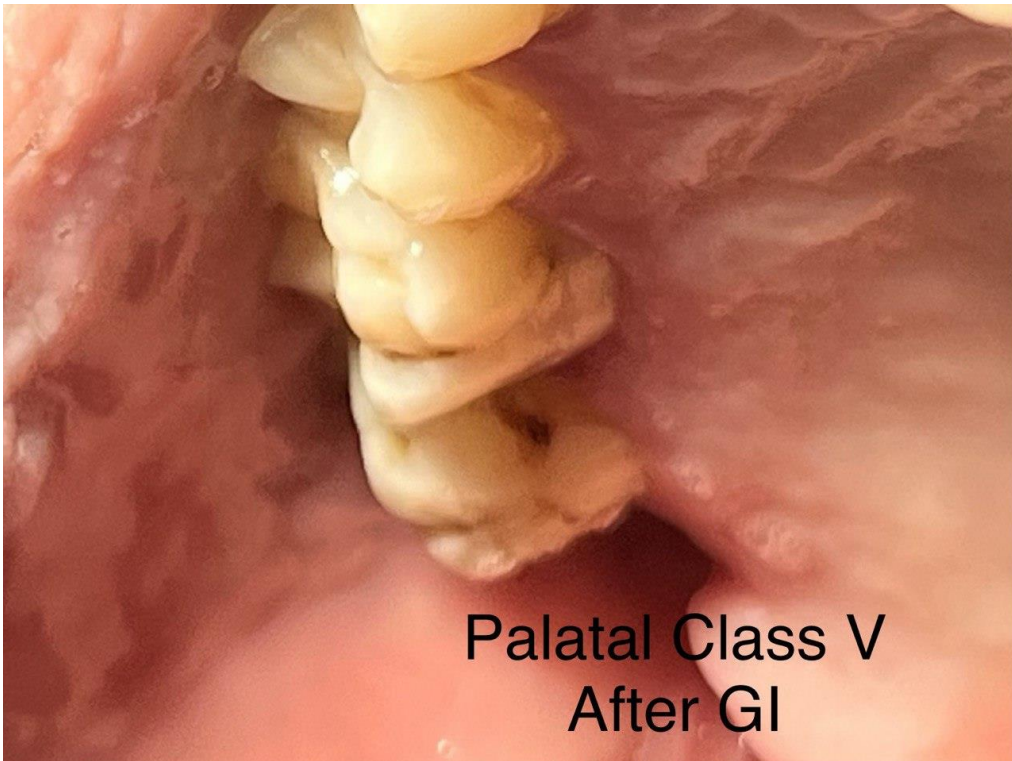

## Case#2

Defective  
restoration upper 4

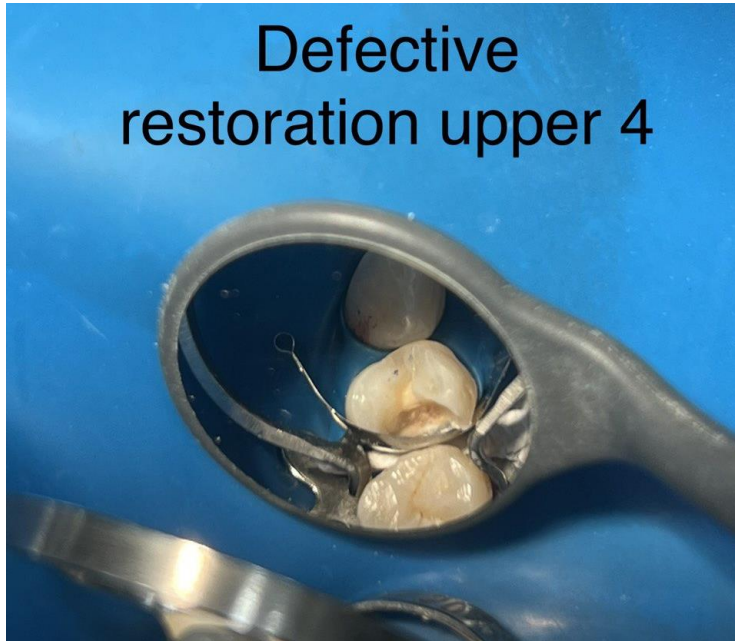

Postoperative upper 4

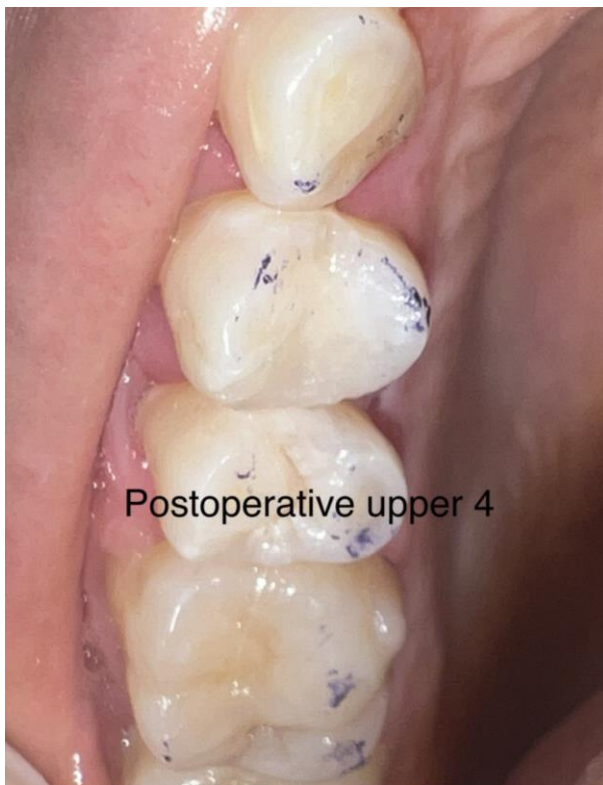

Postoperative upper 4

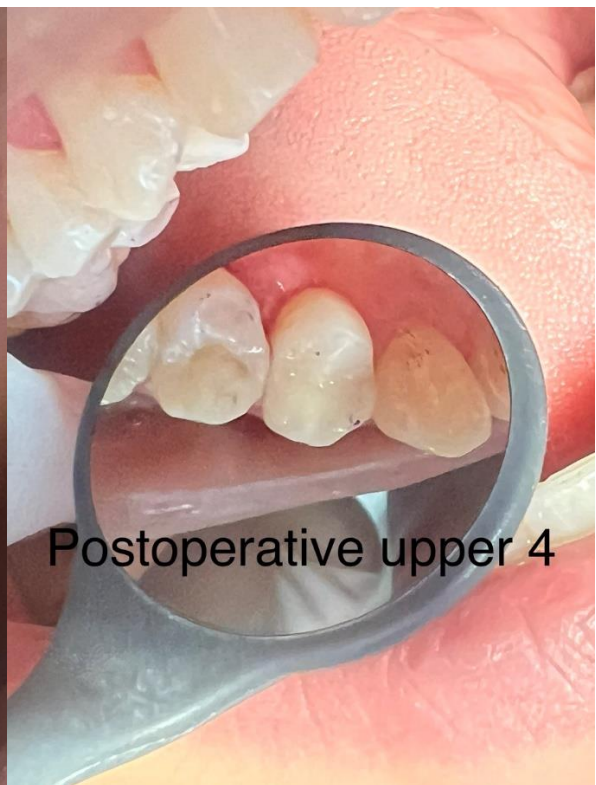



## Case#3

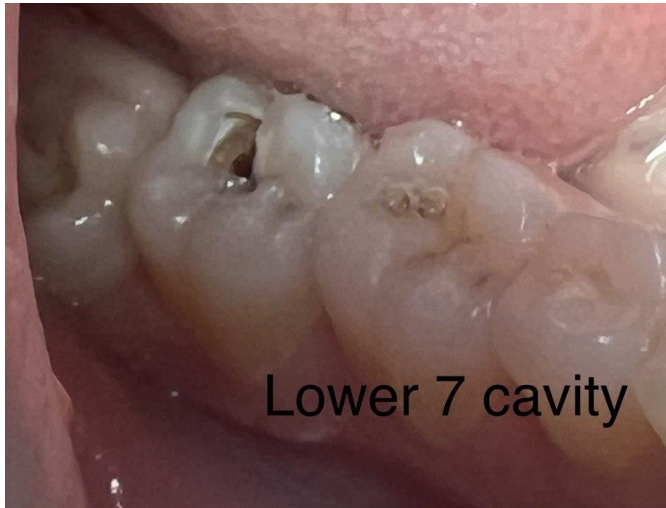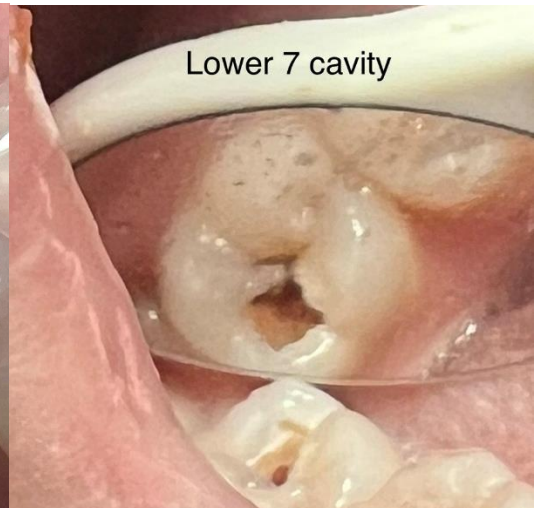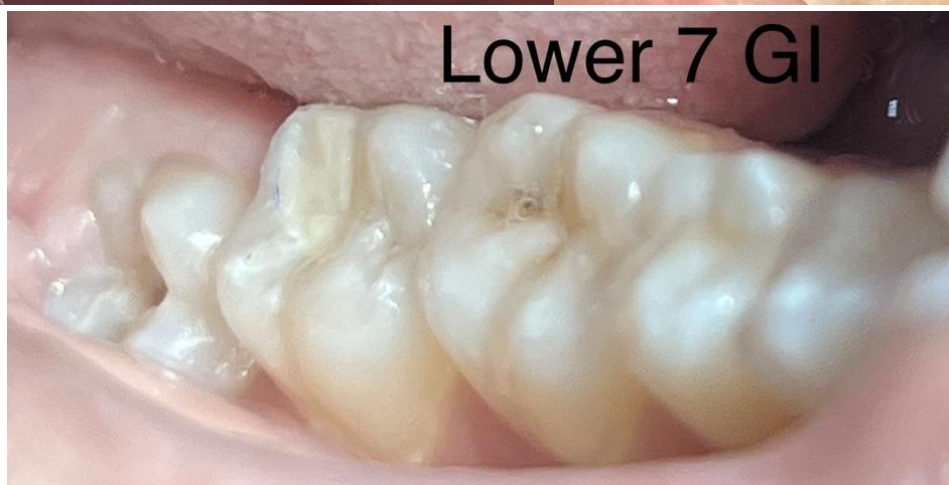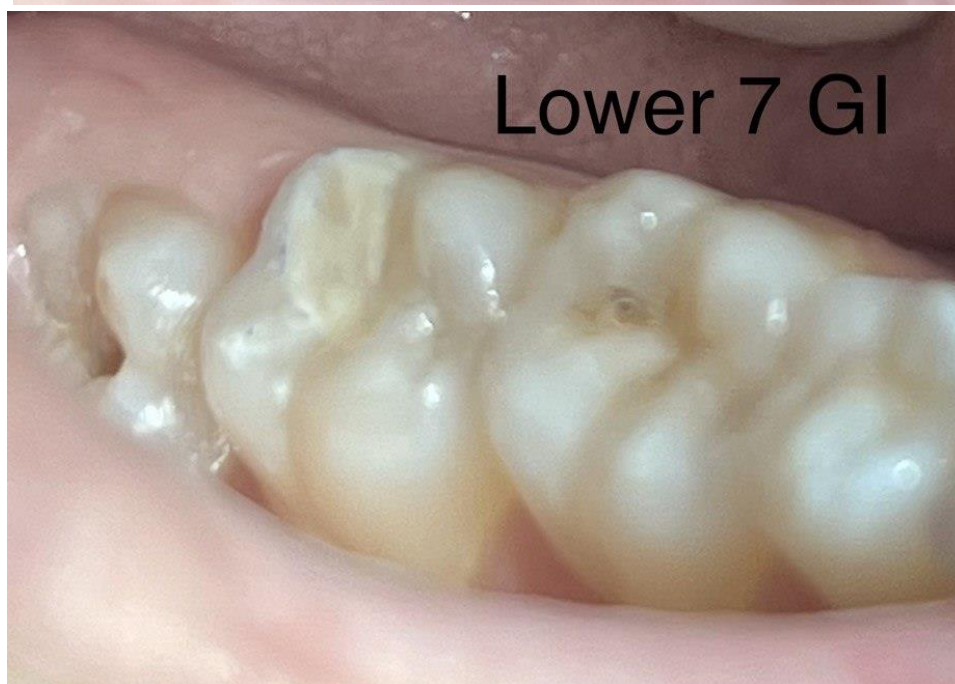

## Case#4

(Distal cavity in lower second premolar restored with composite)

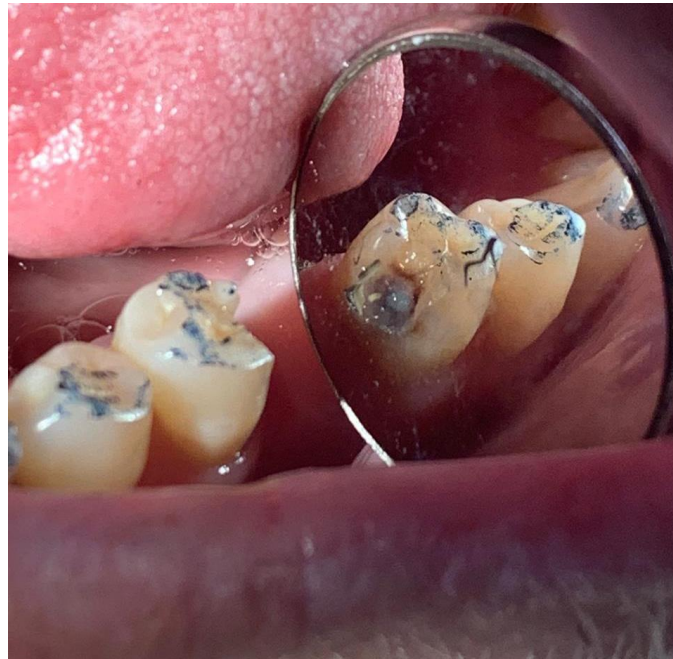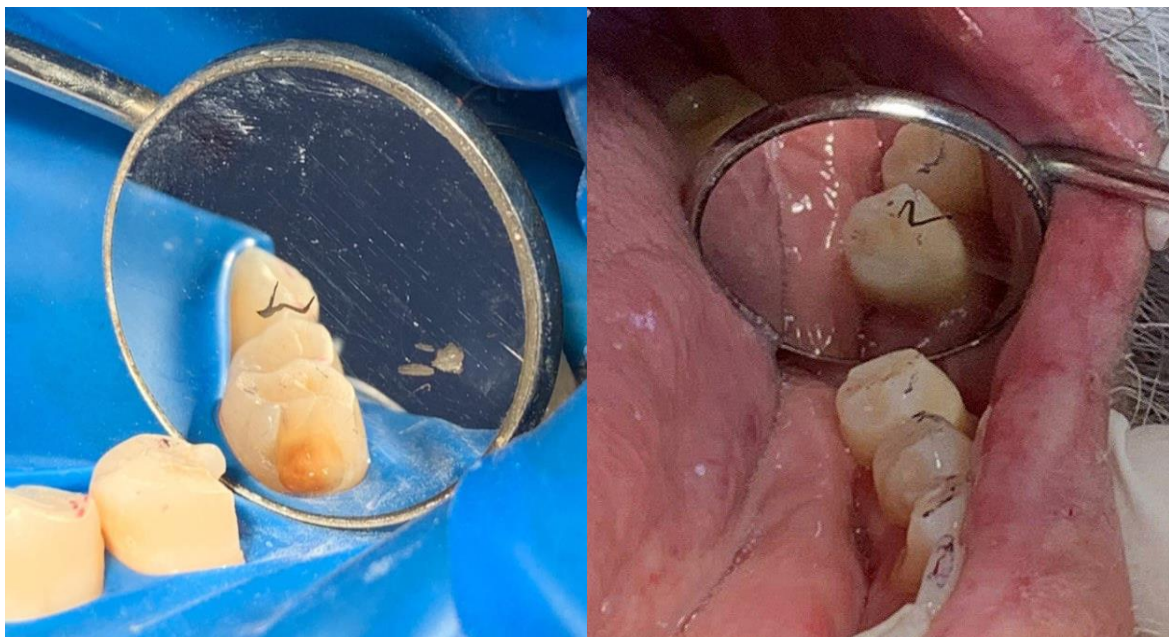



## Case#5

(Class I cavity + buccal bit in lower second molar restored with composite)

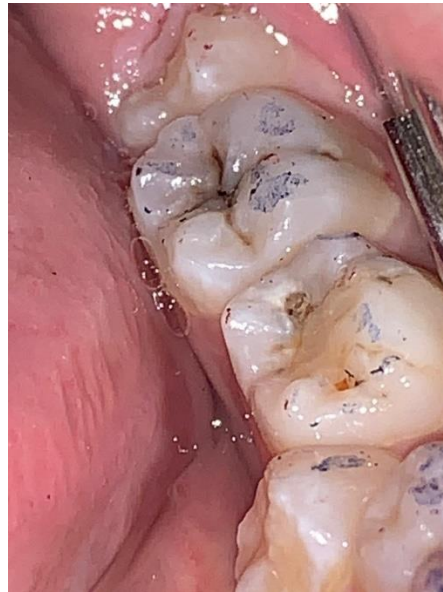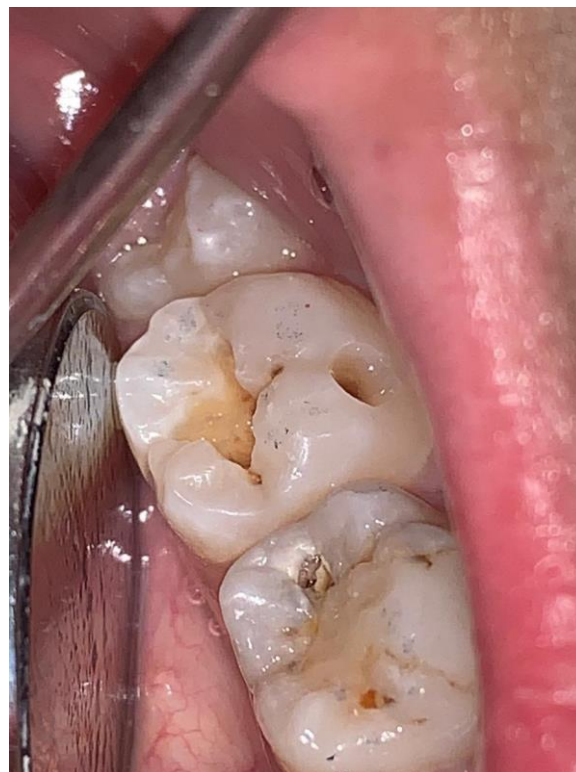

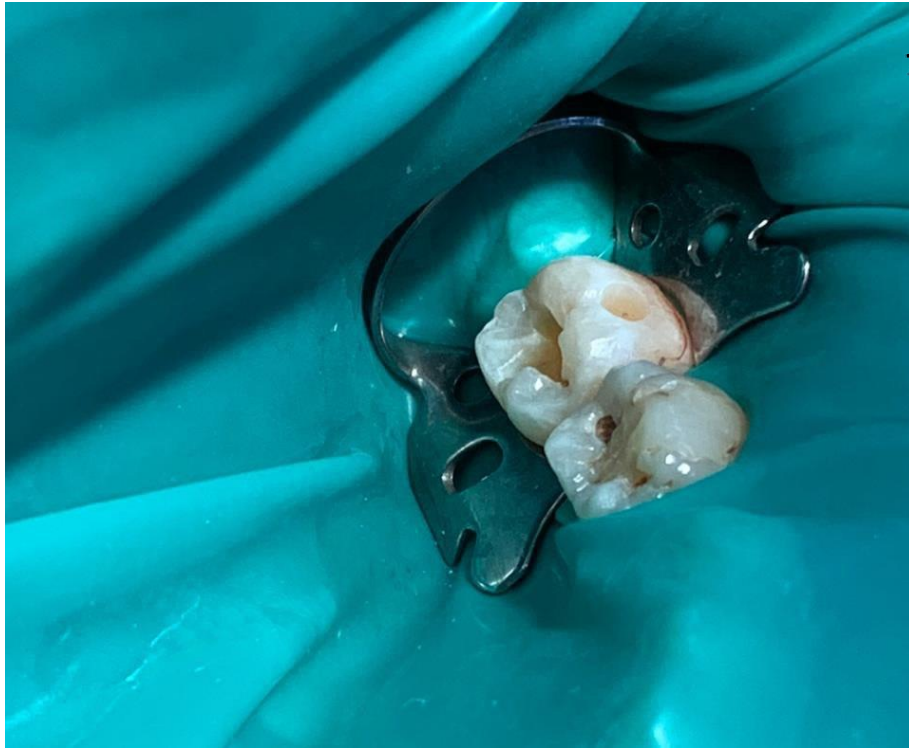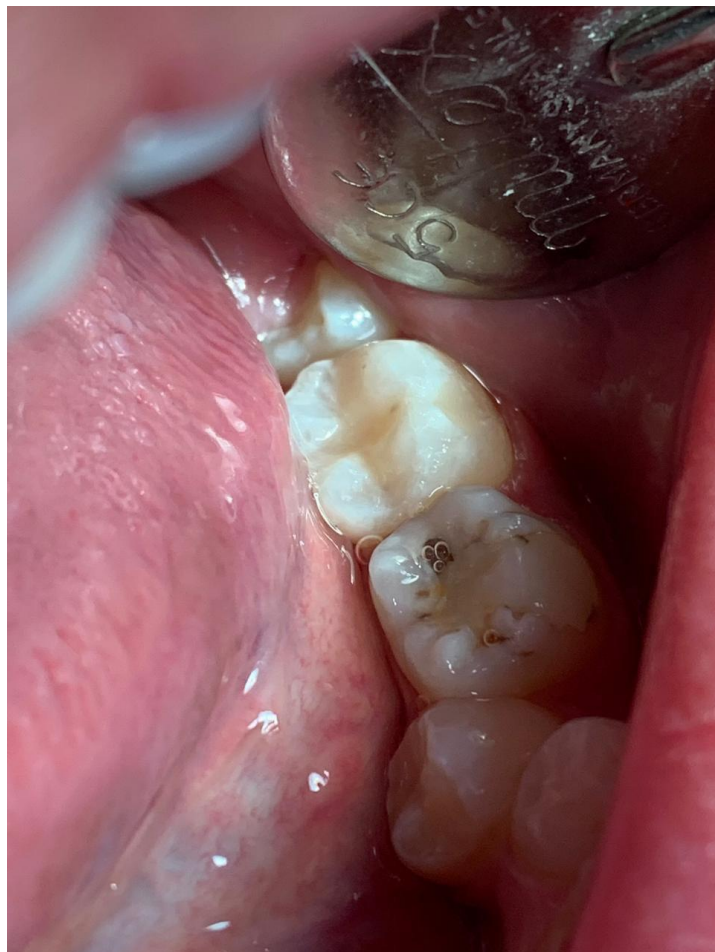

## Case#6

(Distal cavity in lower first molar restored with glass ionomer due to high caries risk patient)





