

Patient: FREITAS, VALDIR DE
Patient ID: 44822

Date of birth: 12/11/1948
Examination date: 24/07/2024

Sex: Male

OU

OD 24/07/2024 at 15:56:00

OS 24/07/2024 at 15:56:47



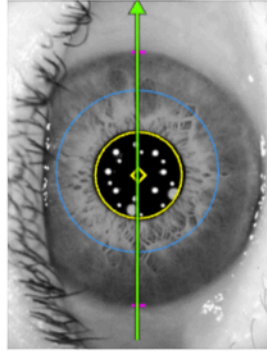

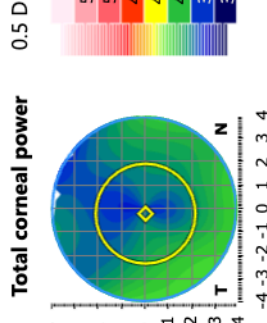

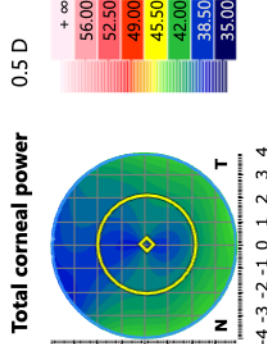

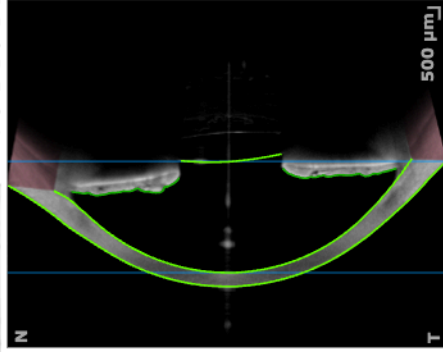

Axial length: 24.87 mm ± 0.001 mm
Eye status: No surgery, Phakic, Vitreous only



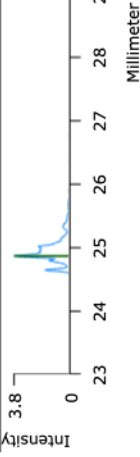

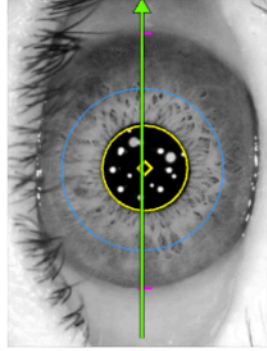

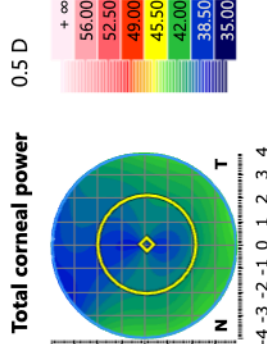

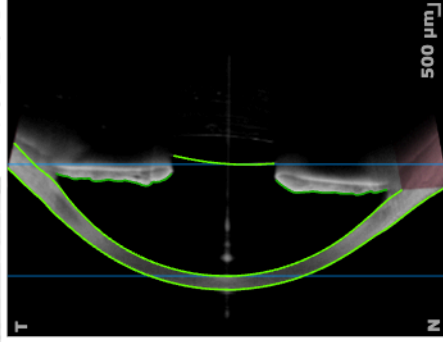

Axial length: 24.98 mm ± 0.002 mm
Eye status: No surgery, Phakic, Vitreous only



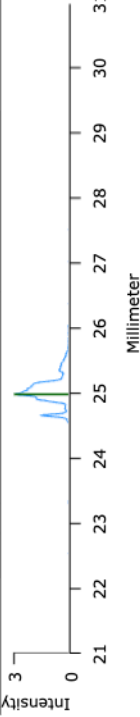

Premium IOL

Anterior axial curvature (simulated)	OD	OS	OD - OS Difference
nk = 1.3375; 3 mm ring	40.16 D	39.85 D	0.31 D

SimK _{mean}	40.16 D	39.85 D	0.31 D
SimK (steep)	40.74 D @ 5°	40.27 D @ 2°	
SimK (flat)	39.60 D @ 95°	39.43 D @ 92°	
Astigmatism (steep)	1.14 D @ 5°	0.84 D @ 2°	0.30 D

Astigmatism (Steep)	nc = 1.376; nah=1.336; 3 mm ring		
Astigm. (total)	1.48 D @ 5°	1.18 D @ 179°	
Astigm. (posterior)	-0.18 D @ 84°	-0.23 D @ 79°	
Δ Ast. (anterior - total)	-0.34 D @ 1°	-0.34 D @ -177°	

Total corneal wavefront

5 mm zone, pupil-centered			
Z ₄ Spherical aberration	0.17 μm	0.14 μm	0.03 μm
RMS HOA	0.47 μm	0.33 μm	0.14 μm

Pachymetry

CCT (vertex)	517 μm	507 μm	10 μm
--------------	--------	--------	-------

Anterior segment

AQD	4.18 mm	4.20 mm	-0.02 mm
CCT + AQD	4.70 mm	4.70 mm	0.00 mm
Lens thickness	n/a	n/a	n/a

Pupil & WTW

Pupil diameter	4.3 mm	4.2 mm	0.1 mm
Pupil center	0.21 mm (@ 197°)	0.13 mm (@ 298°)	
Pupil center x/y	-0.20/-0.06 mm	0.06/-0.12 mm	
WTW	12.39 mm	12.46 mm	

Axial length

Length	24.87±0.00 mm	24.98±0.00 mm	-0.11 mm
--------	---------------	---------------	----------

Notes:

Creation date: 24/07/2024 Operator (report): head

Signature: