Scan File: Gemini_Generated_Image_ajhptxajhptxajhp
)1(.png

General Patient : المريض

Analysis Engine: SmileFix AI v1.0

Radiographic Study



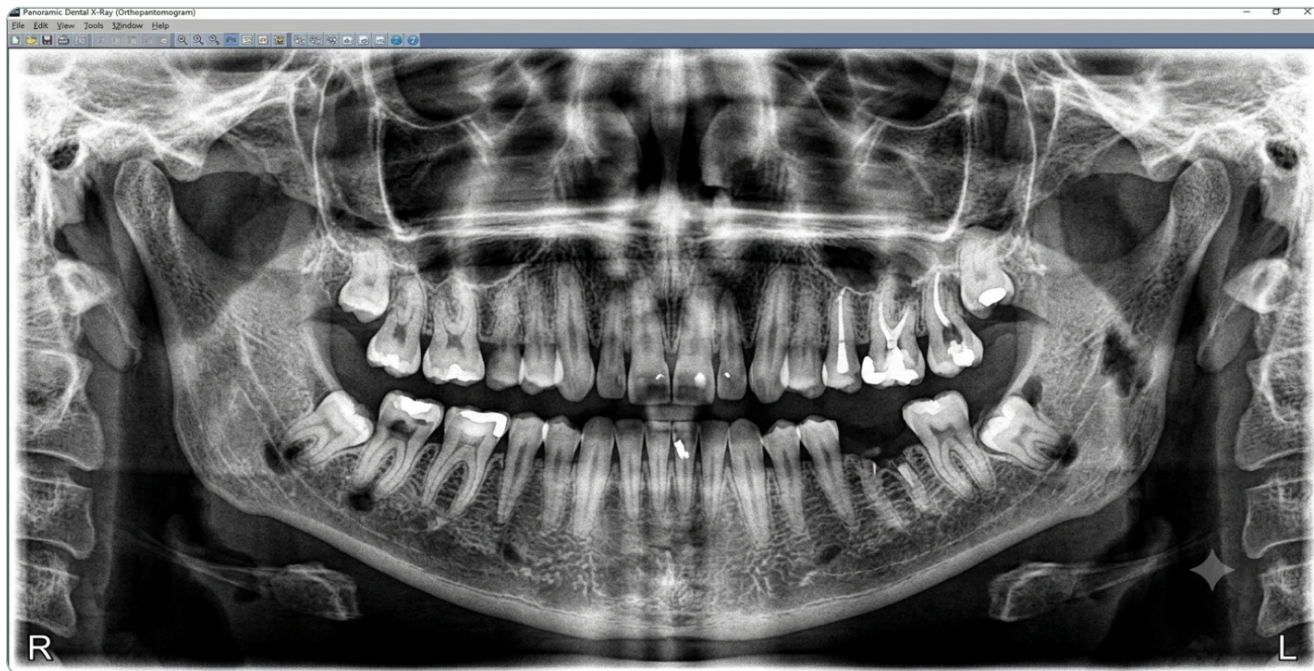

.AI region markers correspond to anatomical findings listed below

Warning 2 Critical 1 :Diagnostic Findings

CRITICAL Tooth #36)Lower Left Molar(

.Periapical radiolucency detected — possible abscess or cyst. Endodontic evaluation recommended

WARNING Tooth #14)Upper Left Premolar(

.Interproximal caries at mesial surface. Early-stage lesion, monitor or restore

WARNING Alveolar Bone)Lower Anterior(

.Mild horizontal bone loss pattern consistent with early periodontal disease

NORMAL Remaining Dentition

.No significant pathology detected. Restorations appear intact