Alt Ekstremite Arka Yüz Oluşumları ve Gluteal Bölge

Uludağ Üniversitesi Anatomi Anabilim Dalı

HAZIRLAYANLAR

Doç. Dr. Senem ÖZDEMİR

Nazan Güner PhD

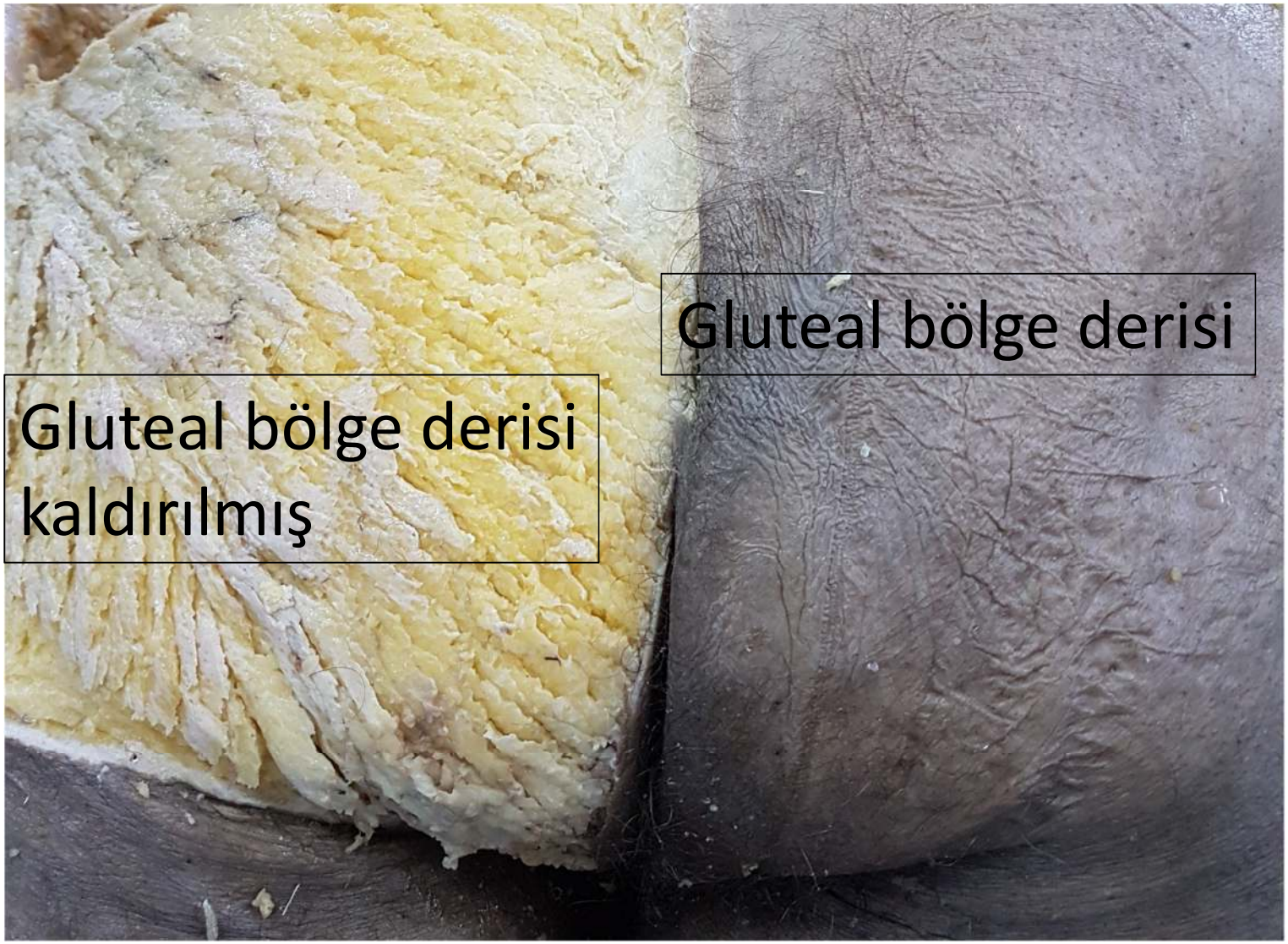
Nilgün Tuncel PhD

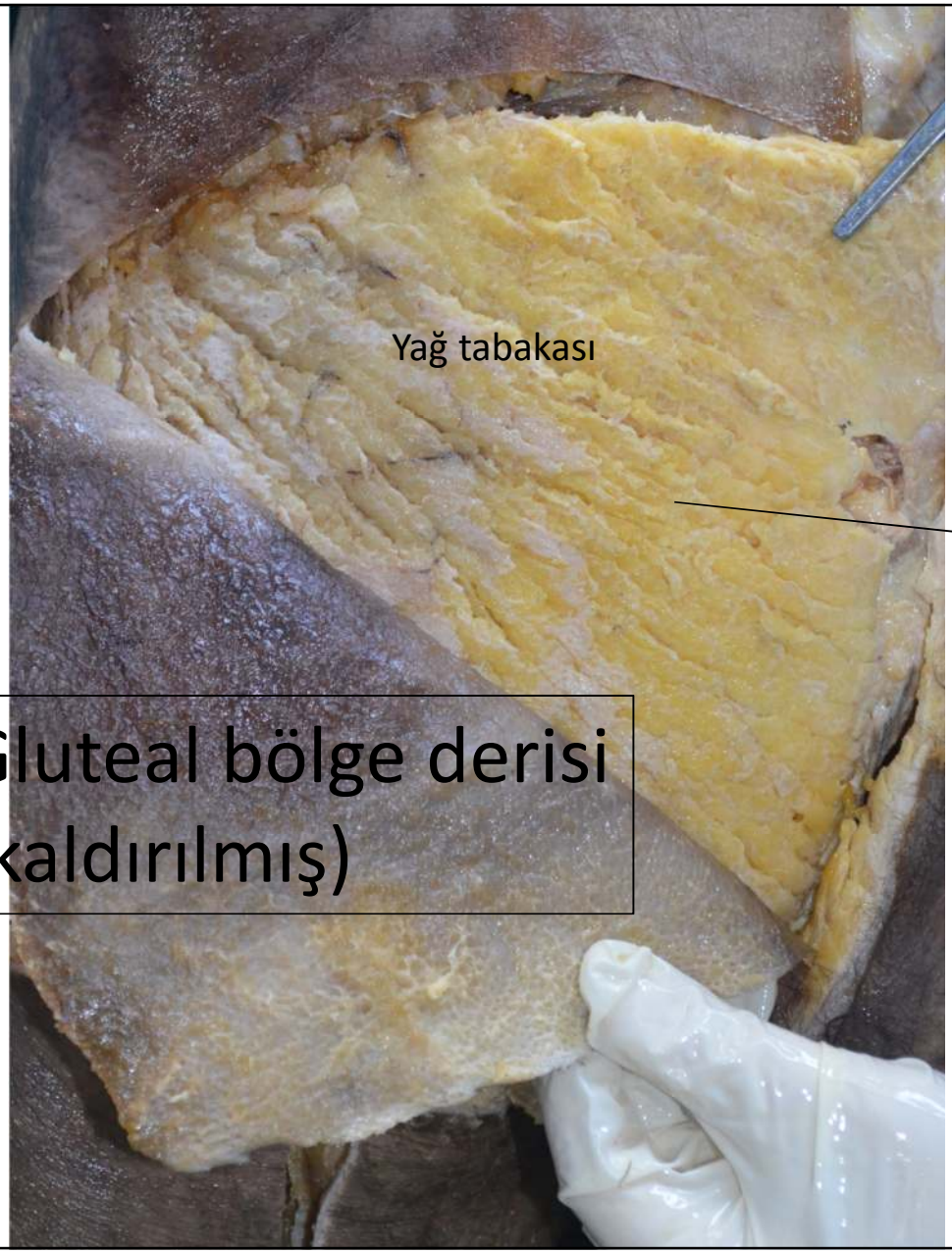
Arş Gör. Meriç Yıldız

Sefa Işıklar PhD

Serdar Babacan PhD

Tüm hakları Uludağ Üniversitesi Tıp Fakültesi Anatomi AD'na aittir. Kopyalanamaz. Çoğaltılamaz


Gluteal bölge derisi
Gluteal bölge derisi kaldırılmış


Yağ tabakası
Fascia superficialis
Gluteal bölge derisi (kaldırılmış)

GLUTEAL BÖLGE KASLARI



GLUTEAL BÖLGE KASLARI

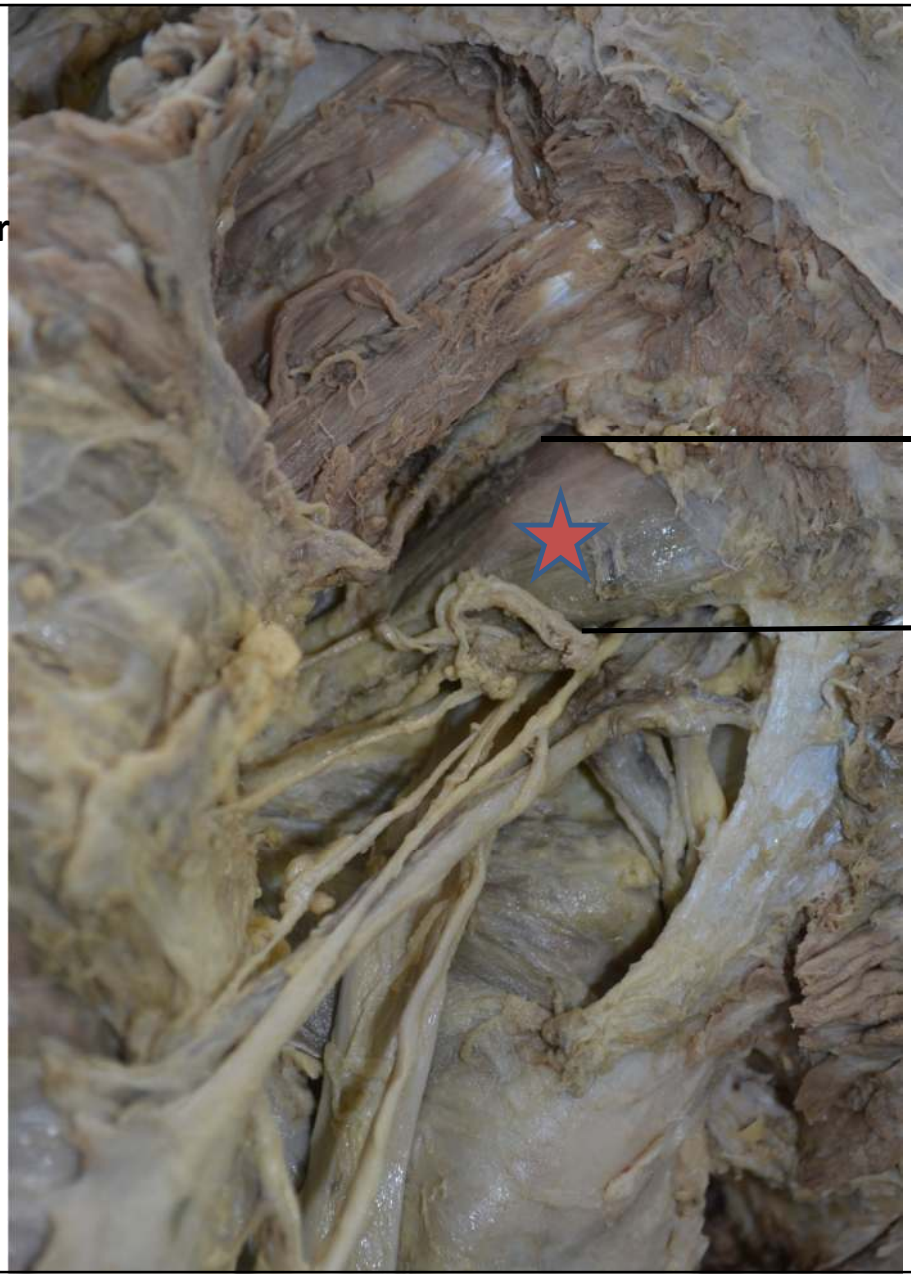


M. gluteus medius *(gluteus maximus kasının altında)*

M. gluteus maximus *(kaldırılmış)*

M. piriformis (armut şeklinde çok net görülen bir kas)

M. piriformis
For. ischiadicum majus'u ikiye böler



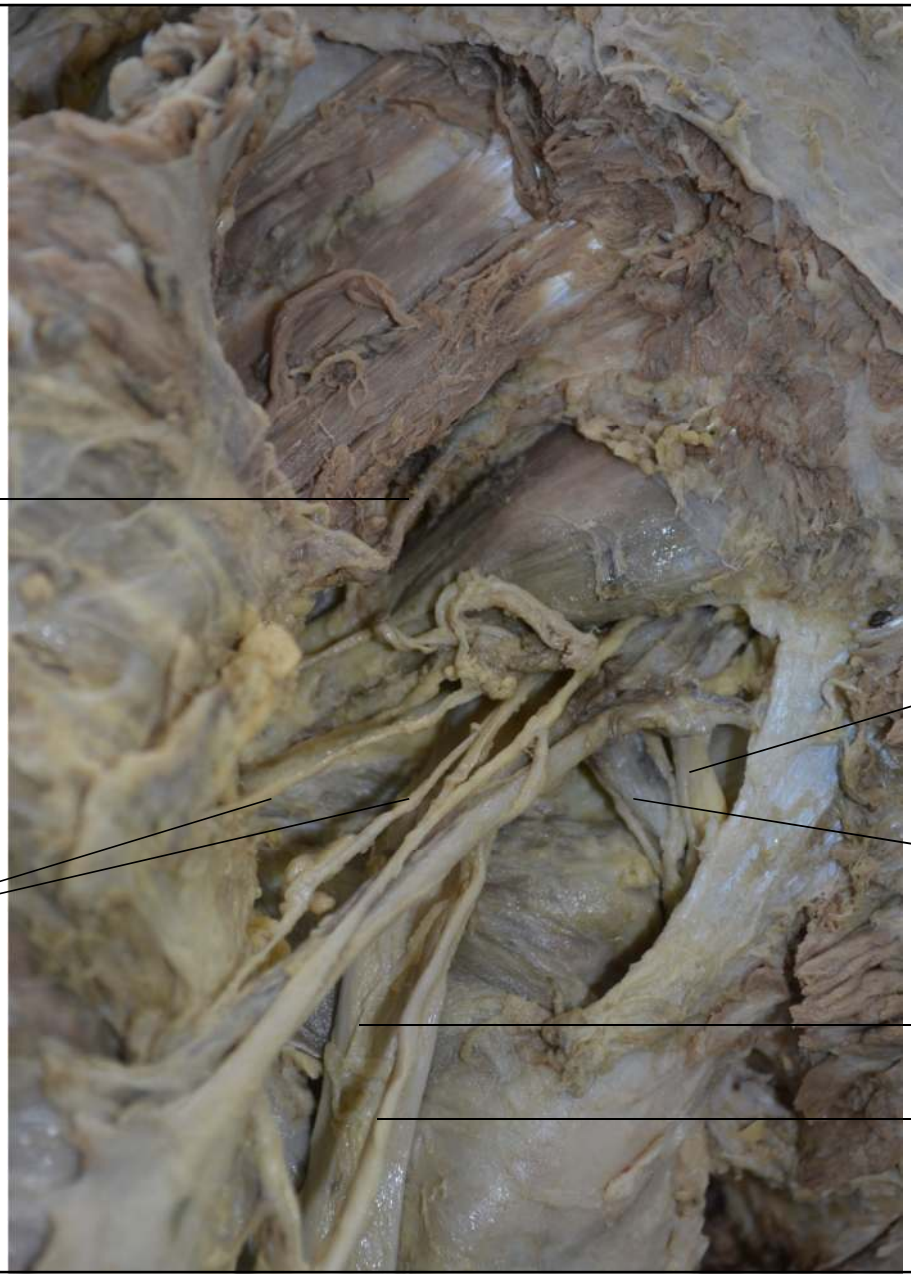
*Foramen **supra**piriforme*

*Foramen **infra**piriforme*

GLUTEAL BÖLGE KASLARI



GLUTEAL BÖLGE DAMAR SİNİR YAPILARI



A. glutea superior

N. gluteus inferior *(m. gluteus maximus'a gidişine dikkat edin)*

N. pudendus

A. pudenda interna

N. ischiadicus

N. cutaneus femoris posterior

N. ISCHIADICUS=
SİYATİK SİNİR

Bu siniri çok çok iyi öğrenin



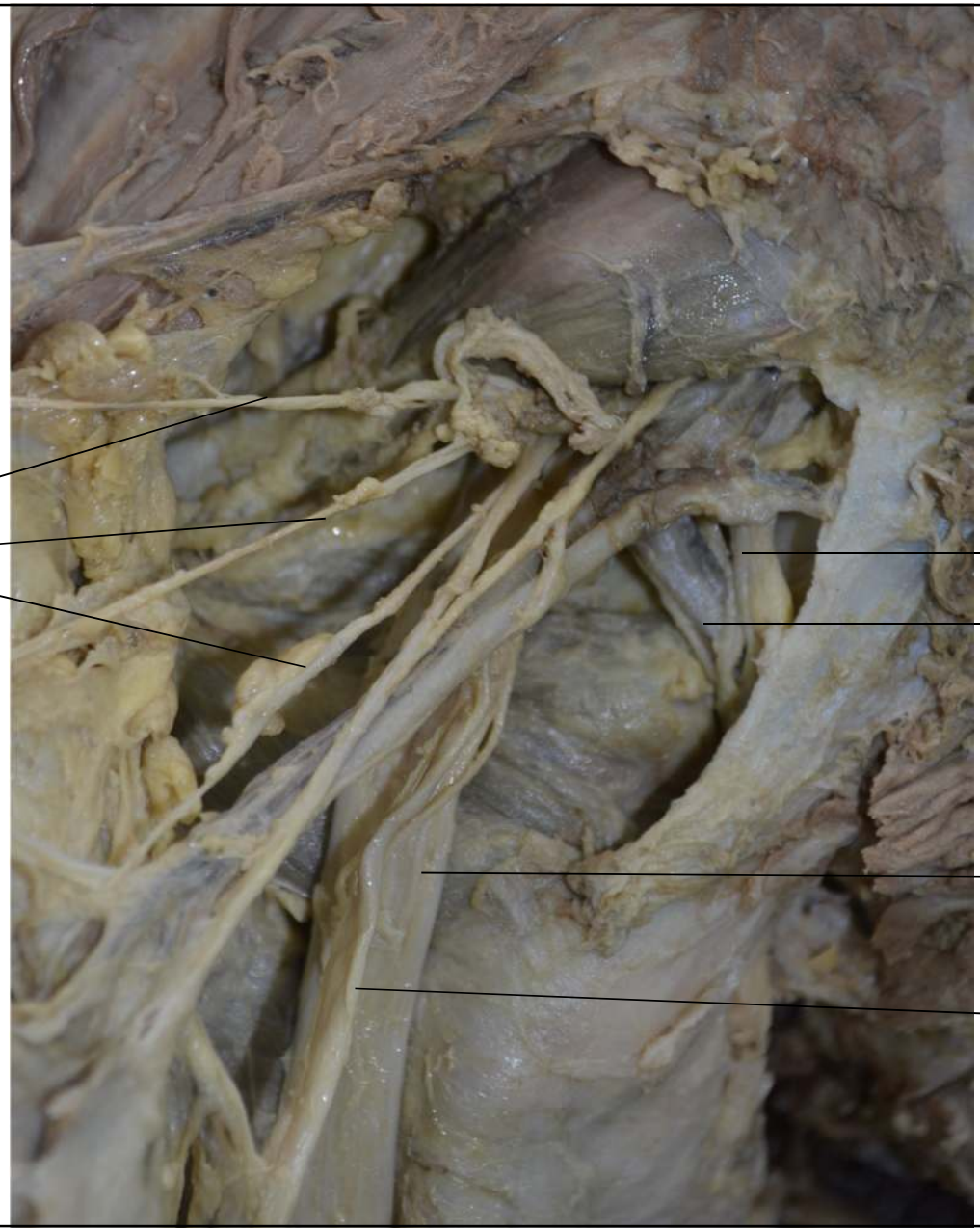
N. ISCHIADICUS



Vucudun en kalın periferik siniri)



GLUTEAL BÖLGE DAMAR SİNİR YAPILARI



GLUTEAL BÖLGE DAMAR SİNİR YAPILARI




A.V. glutea inferior
N. ischiadicus
N. cutaneus femoris posterior


M. piriformis
A.V. glutea inferior

REGIO FEMORALIS POSTERIOR (UYLUK ARKA YÜZ)



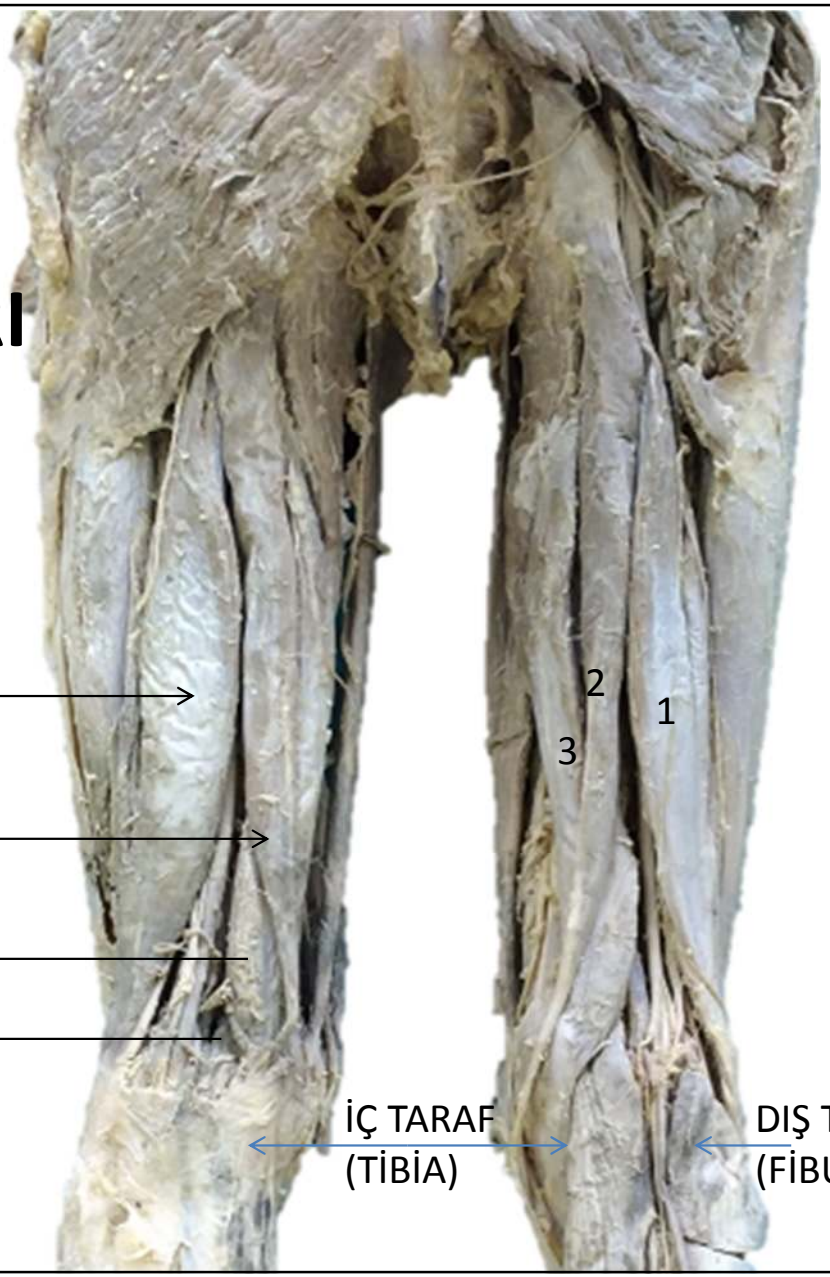
REGIO FEMORALIS POSTERIOR (UYLUK ARKA YÜZ)

Fascia superficialis



UYLUK ARKA YÜZ KASLARI

HAMSTRING KASLARI (çok iyi bilin)



M. biceps femoris (1)

M. Semitendinosus (2)

M. Semimembranosus (3)

Fossa poplitea (diz arkası çukuru)

UYLUK ARKA YÜZ OLUŞUMLARI



M. semimembranosus

M. biceps femoris

M. semitendinosus

N. tibialis

N. fibularis communis

A.V. poplitea



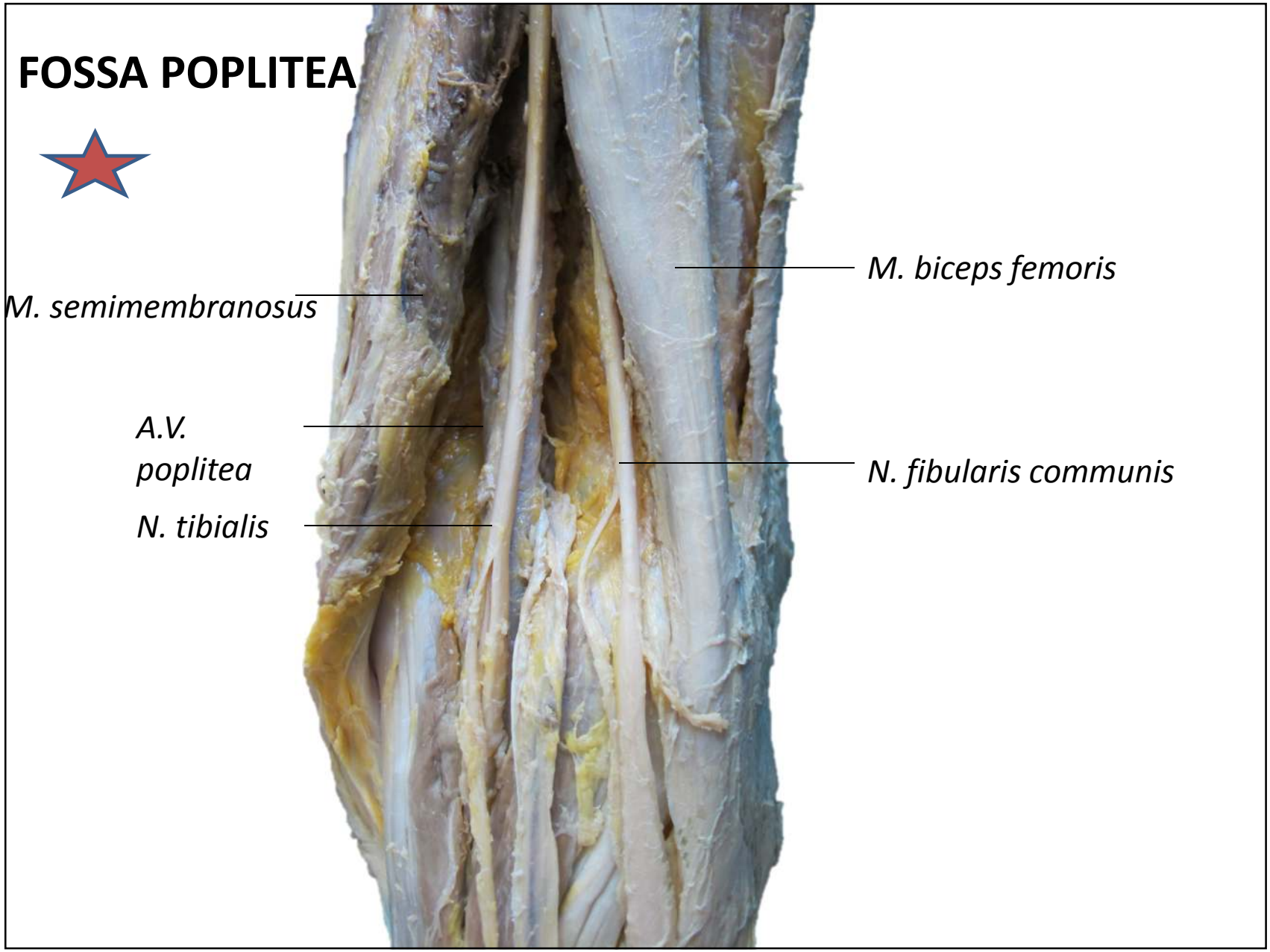
M. semitendinosus

N. ischiadicus

M. biceps femoris

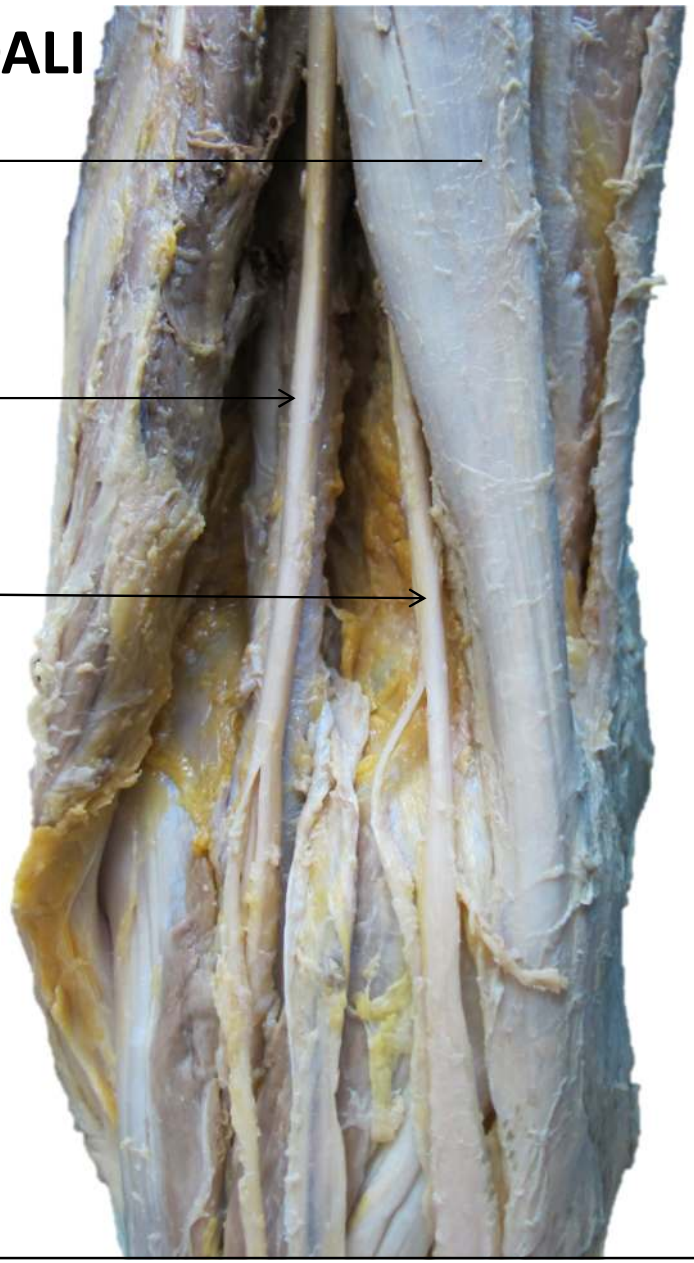
N. cutaneus femoris posterior *(yüzeysel duyu siniri)*

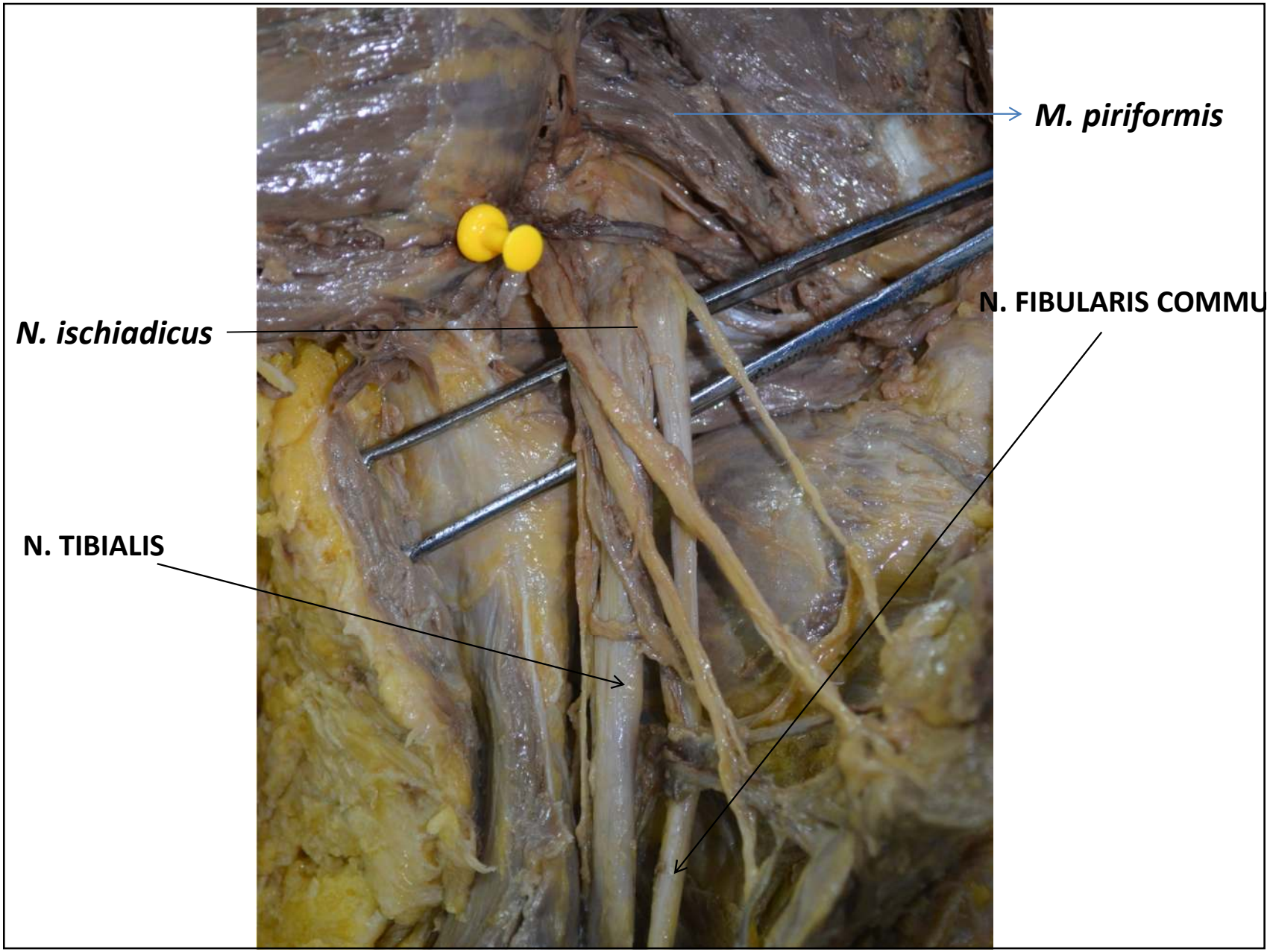
FOSSA POPLITEA

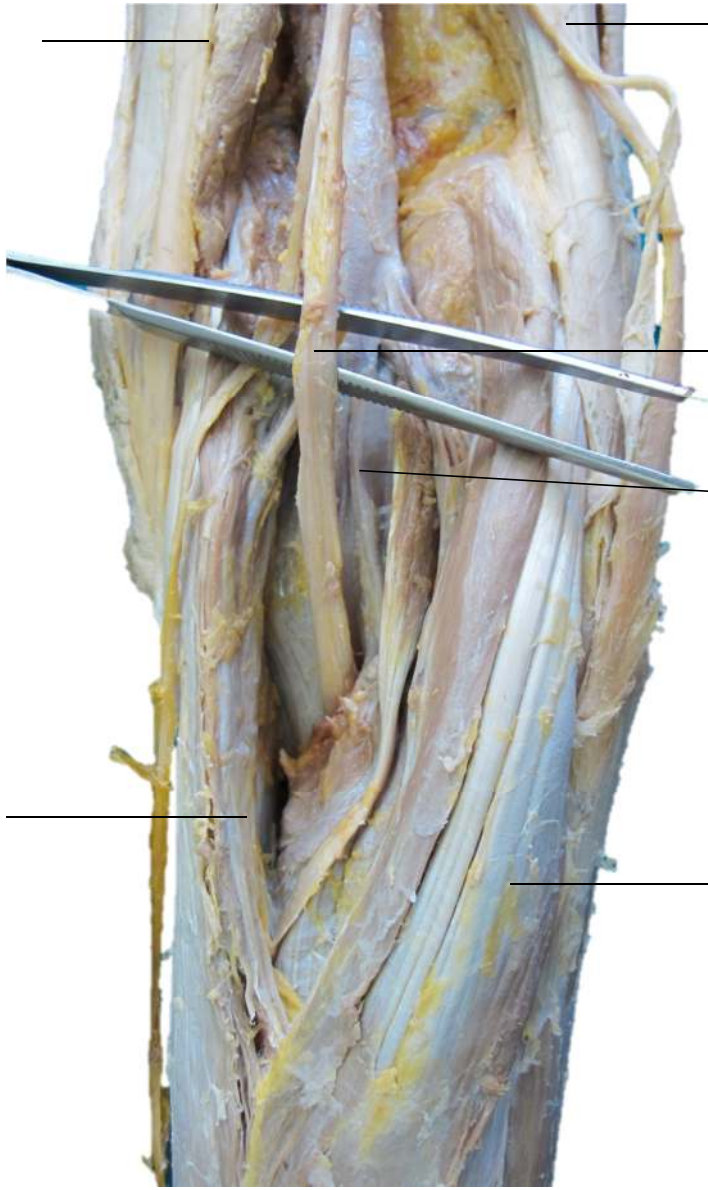


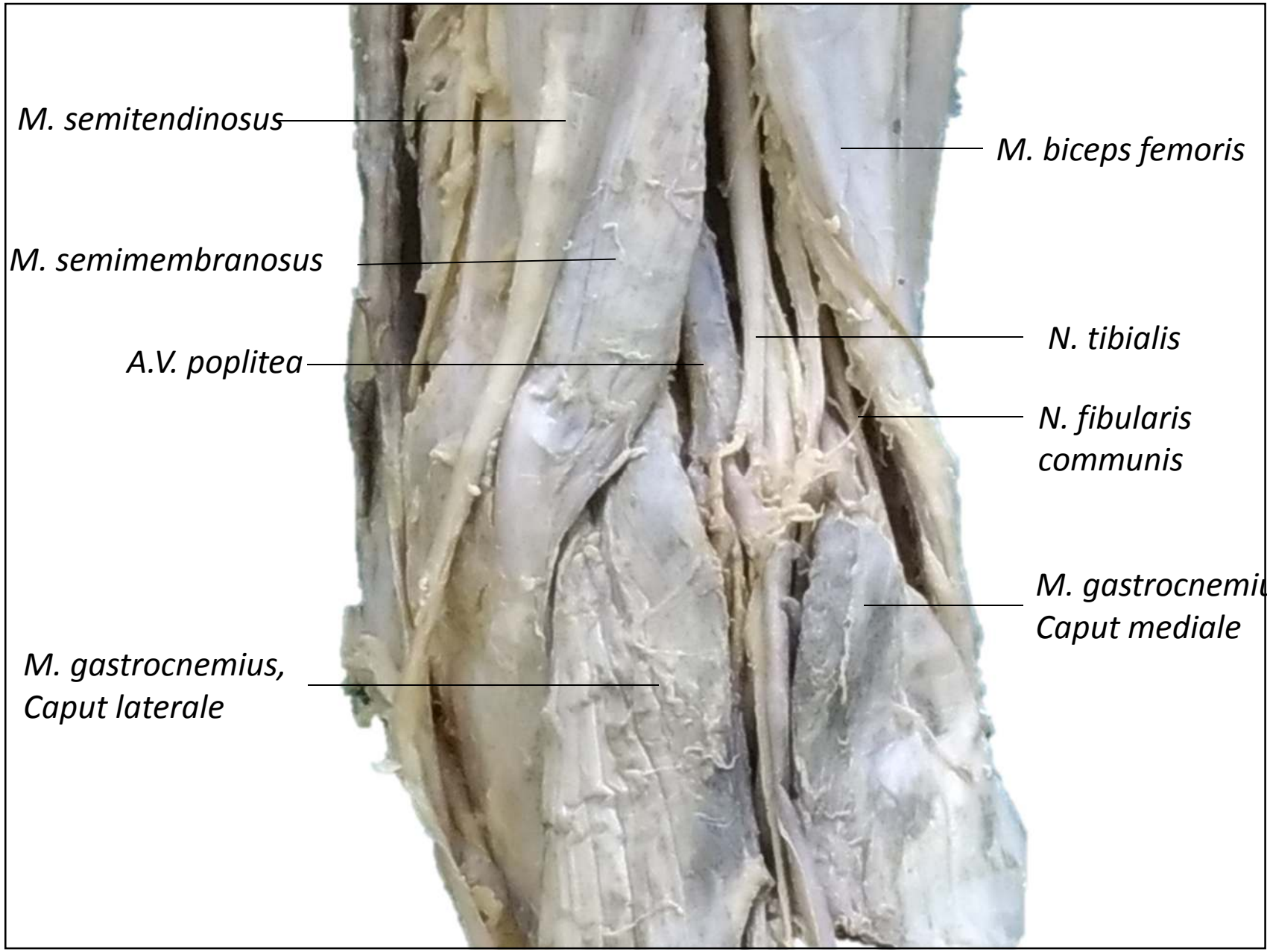
NERVUS ISCHIADICUS'UN İKİ UÇ DALI






M. piriformis
N. FIBULARIS COMMU
N. ischiadicus
N. TIBIALIS


M. semimembranosus
M. biceps femoris
N. tibialis
A. V. poplitea
M. gastrocnemius, Caput laterale
M. gastrocnemius, Caput mediale


M. semitendinosus
M. semimembranosus
A.V. poplitea
M. gastrocnemius,
Caput laterale
M. biceps femoris
N. tibialis
N. fibularis
communis
M. gastrocnemiu
Caput mediale

PES ANSERİN KASLARI
(pes anserinus yapısına katılan kaslar)

REGIO CRURIS POSTERIOR (bacak arka yüz bölgesi)

Sol taraf daha yüzeysel (cilt altı)
Sağ taraf daha derin plan)



REGIO CRURIS POSTERIOR
(bacak arka yüz kasları)



M. triceps surae
(M. gastrocnemius+M. soleus)

Tendo calcaneus

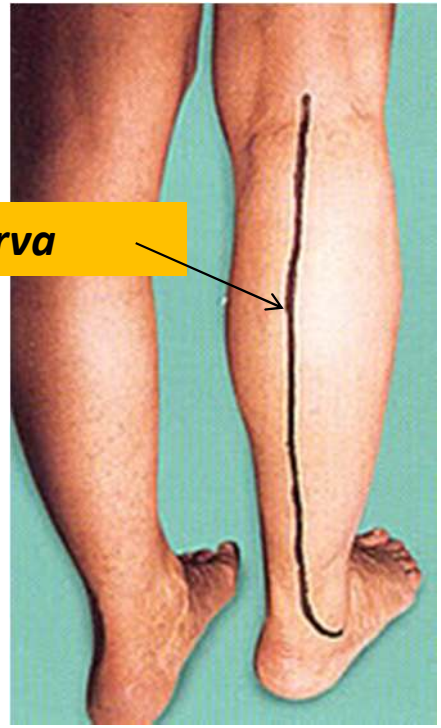
M. gastrocnemius,
Caput mediale

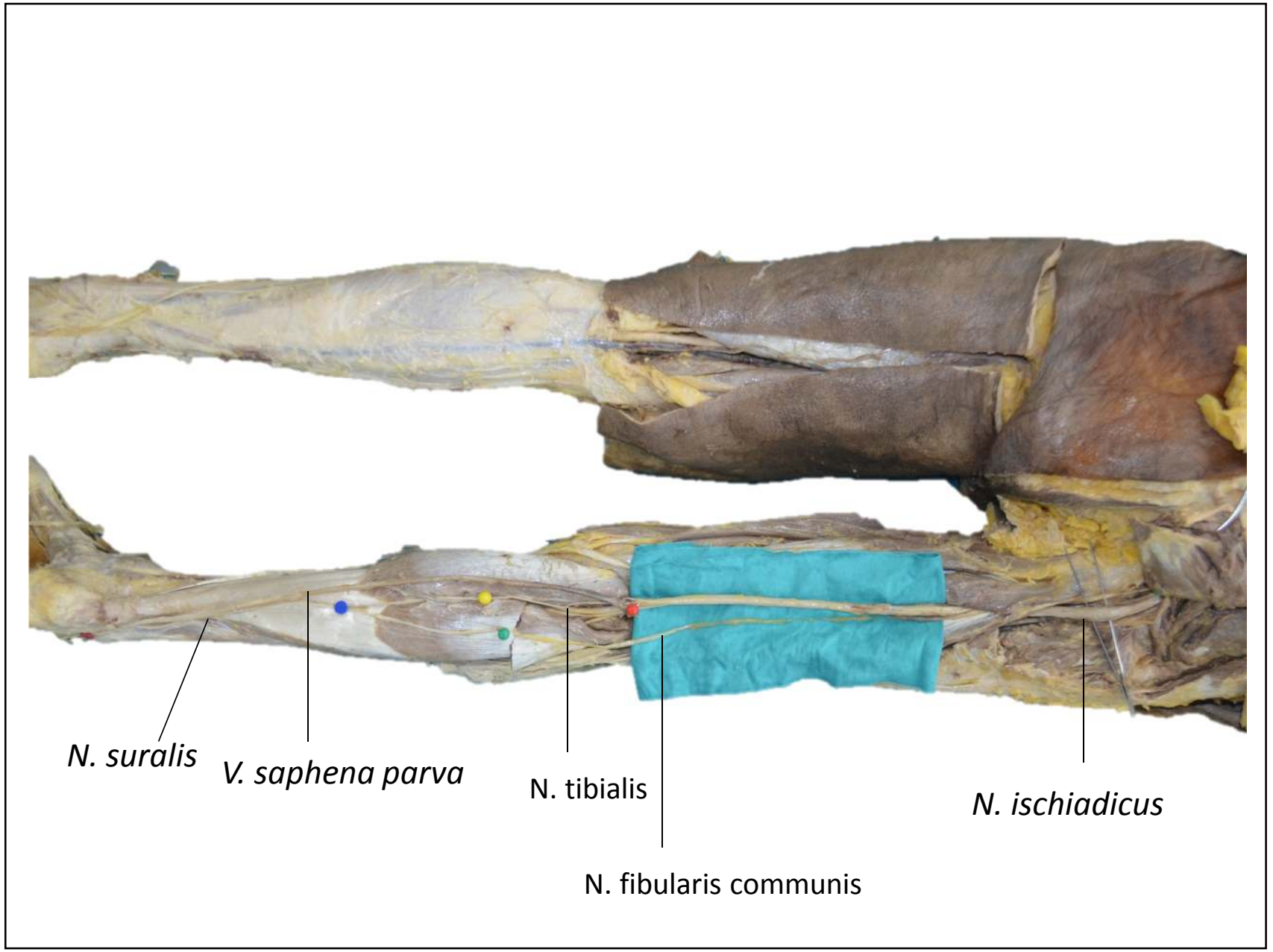
M. gastrocnemius,
Caput laterale

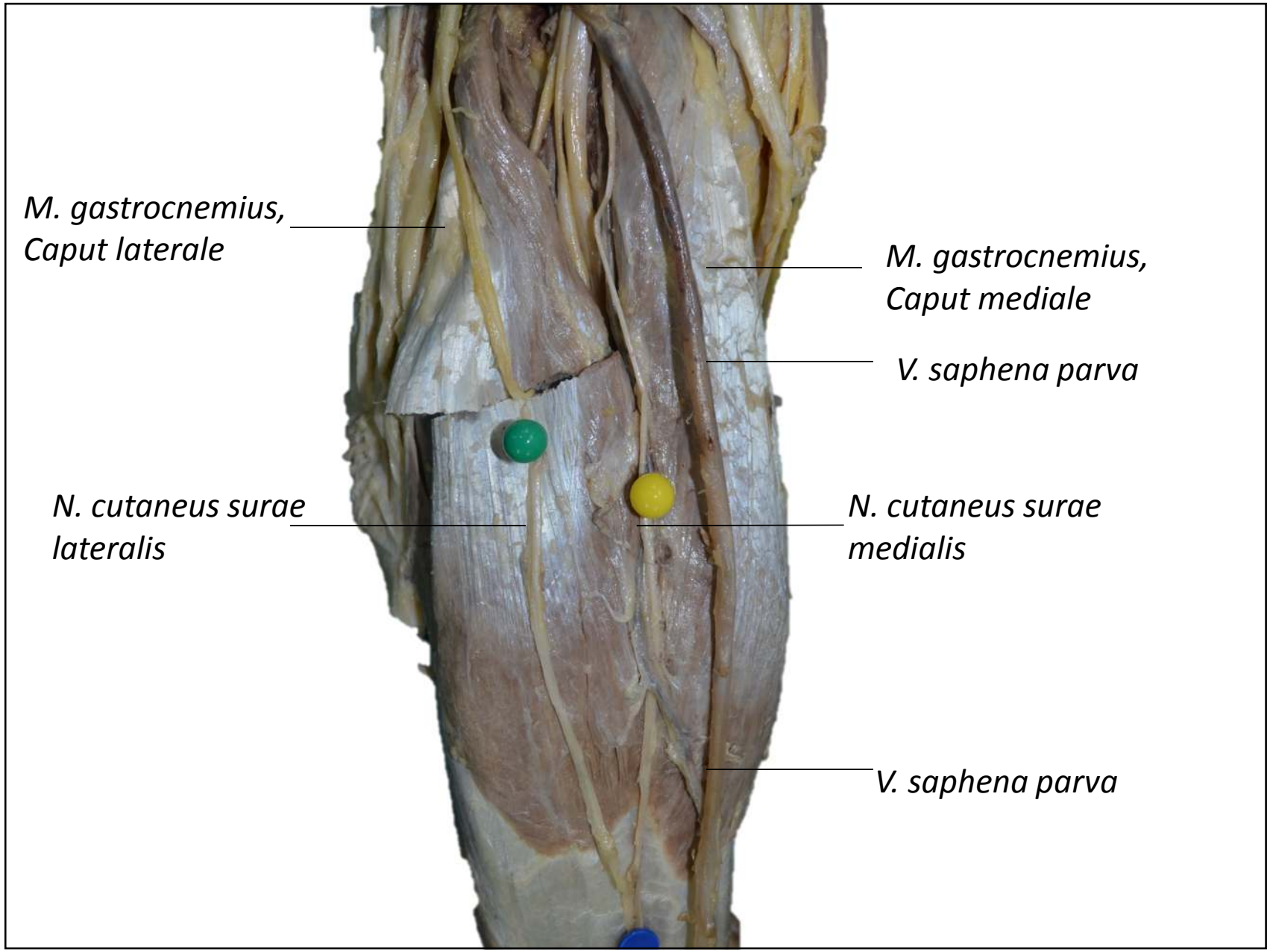
M. soleus

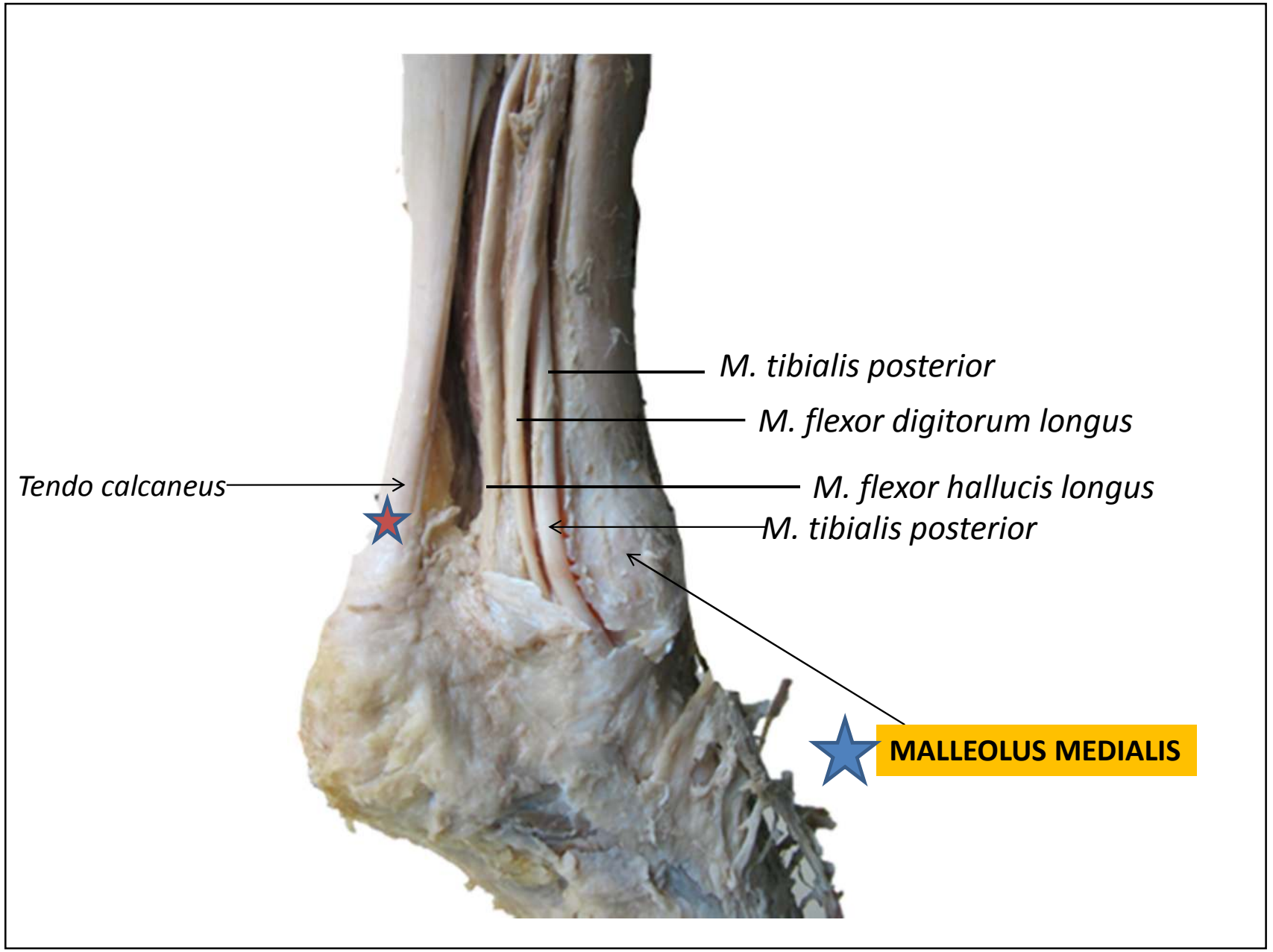
V. saphena parva

(bacak arka yüz yüzeysel toplardamarı
Derinin hemen altında yerleşir)




N. suralis
V. saphena parva
N. tibialis
N. fibularis communis
N. ischiadicus


M. gastrocnemius, Caput laterale
M. gastrocnemius, Caput mediale
V. saphena parva
N. cutaneus surae lateralis
N. cutaneus surae medialis
V. saphena parva


M. tibialis posterior
M. flexor digitorum longus
Tendo calcaneus
M. flexor hallucis longus
M. tibialis posterior
MALLEOLUS MEDIALIS

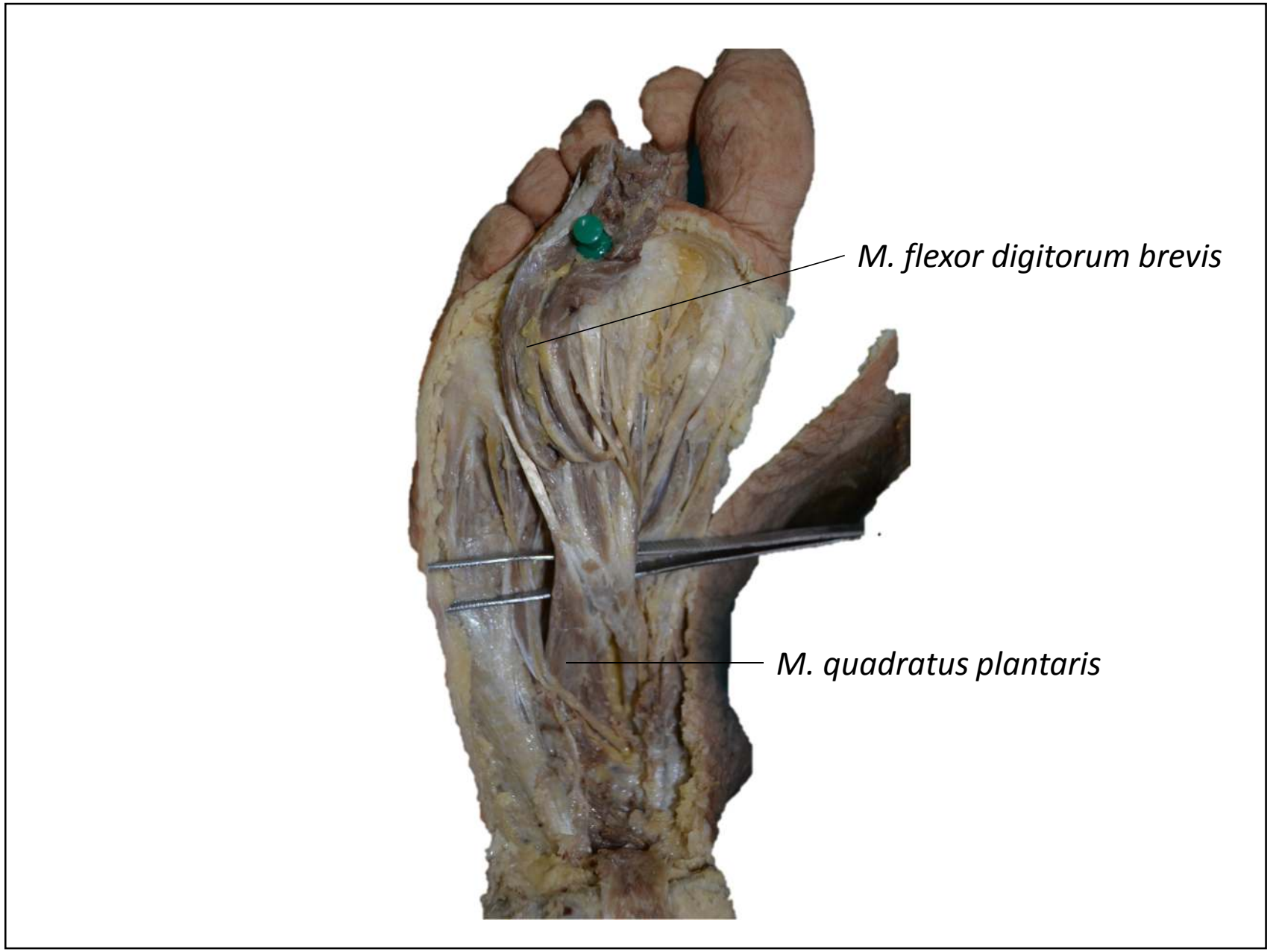
PLANTA PEDIS
(AYAK TABANI)






Aponeurosis plantaris


Mm. lumbricales
M. hallucis longus'un tendonu
M. flexor digitorum brevis


M. flexor digitorum brevis
M. quadratus plantaris



M. quadratus planta



Bölge Kasları

- M. gluteus maximus
- M. gluteus medius
- M. gluteus minimus
- M. tensor fascia lata

- M. piriformis
- M. gemellus superior
- M. gemellus inferior
- M. obturatorius internus
- M. quadratus femoris

- M. biceps femoris
- M. semitendinosus
- M. semimembranosus
- M. triceps surae
- M. plantaris

- M. popliteus
- M. flexor hallucis longus
- M. flexor digitorum longus
- M. tibialis posterior

- M. abductor hallucis
- M. abductor digiti minimi
- M. quadratus planta
- M. lumbricalis
- M. flexor hallucis brevis
- M. adductor hallucis
- M. flexor digiti minimi brevis
- Mm. İnterossei dorsales
- Mm. İnterossei palmares

Bölge Damarları

- A. glutea superior
- A. glutea inferior
- A. pudenda interna
- A. poplitea
- A. tibialis posterior
- V. saphena parva

Bölge Sinirleri

- N. gluteus superior
- N. gluteus inferior
- N. ischiadicus
- N. pudendus
- N. tibialis
- N. suralis
- N. cutaneus femoris posterio

Bölge Oluşumları

- Fossa poplitea
- Foramen suprapiriforme
- Foramen infrapiriforme