# Boyun Arka ve Sırt Bölgesi Anatomisi

*Uludağ Üniversitesi Tıp Fakültesi*
*Anatomi Anabilim Dalı*

**Tüm hakları Uludağ Üniversitesi Tıp Fakültesi Anatomi AD'na aittir. Kopyalanamaz. Çoğaltılamaz**

1

*YÜZ ÜSTÜ YATAR POZİSYON*






3

*Fascia profunda*



4

# SIRT KASLARI

**YÜZEYSEL KAT**

*M. trapezius*

*M. latissimus dorsi*

*Fascia thoracolumbalis*



5

***YÜZ ÜSTÜ YATAR POZİSYON***

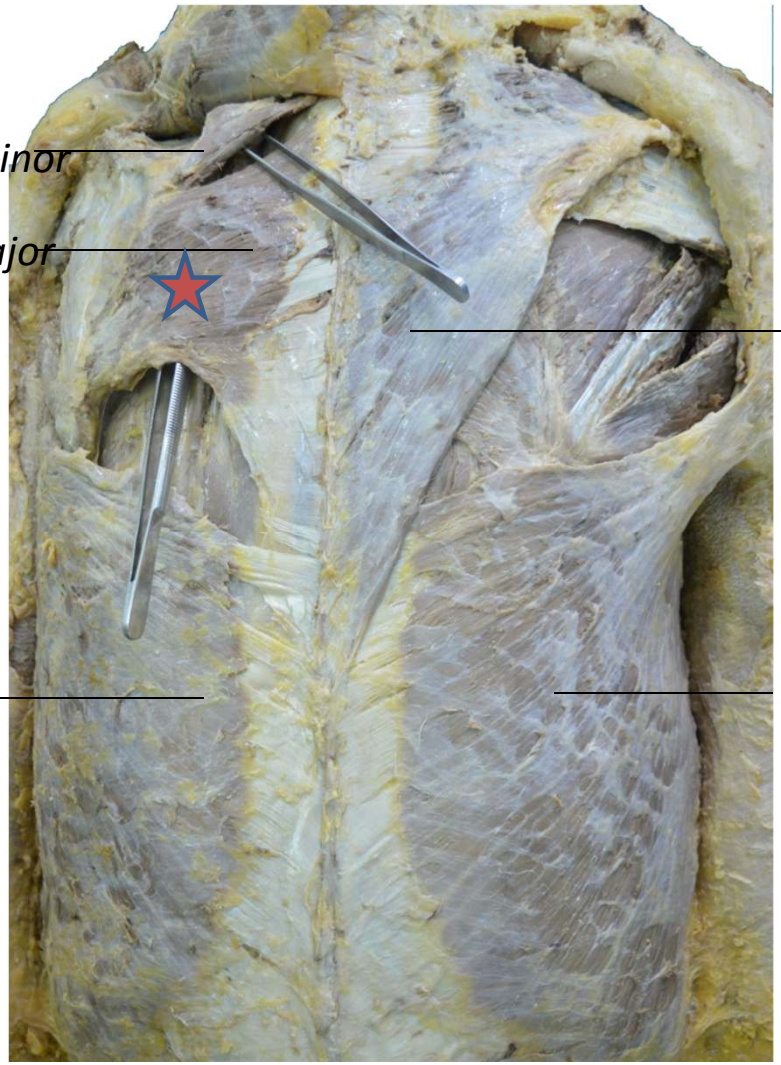


***SOL TARAFTA <u>M. TRAPEZIUS</u> <u>KESİLEREK</u> KALDIRILMIŞ***

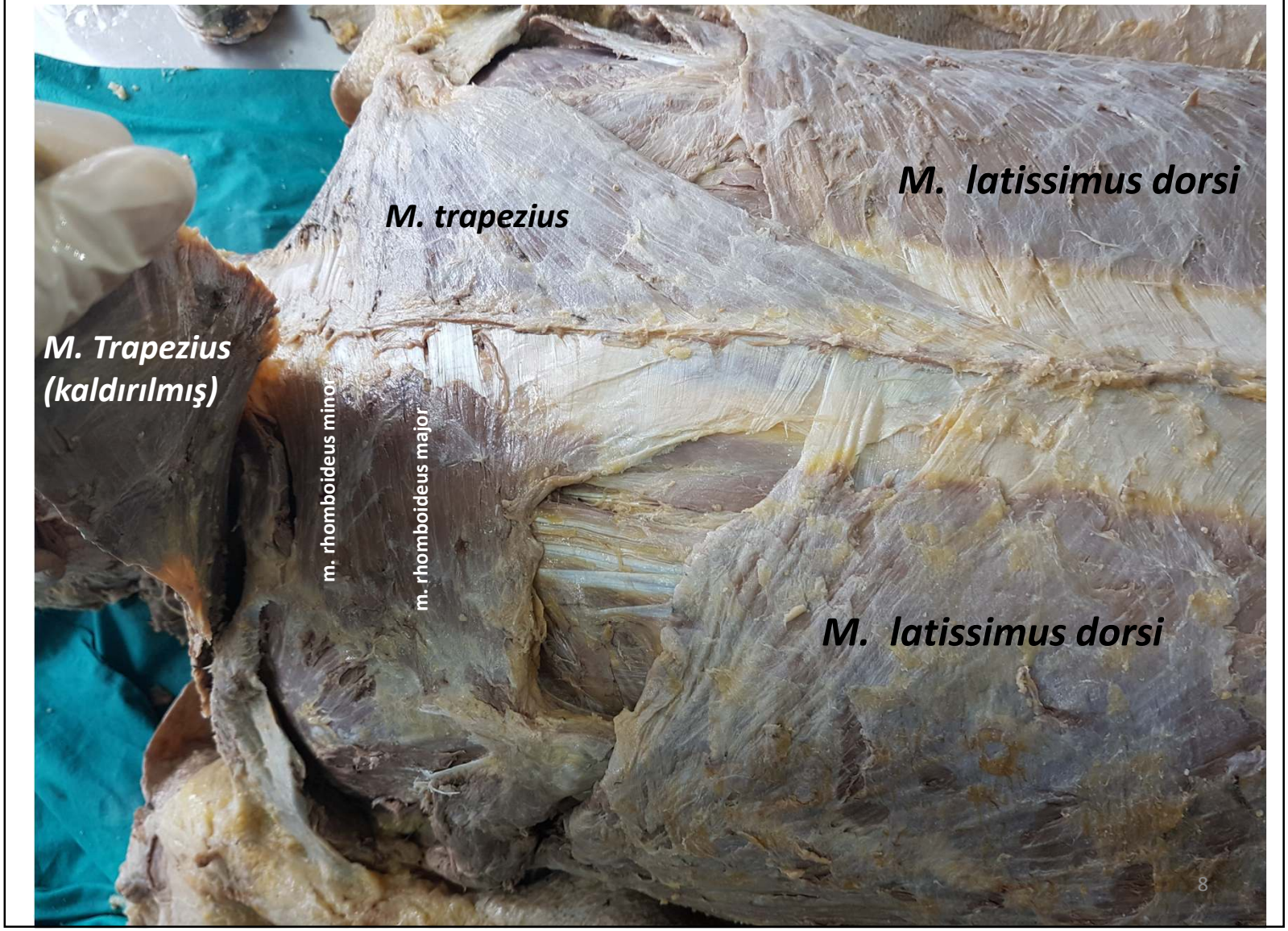
***M. TRAPEZIUS (sağ)***

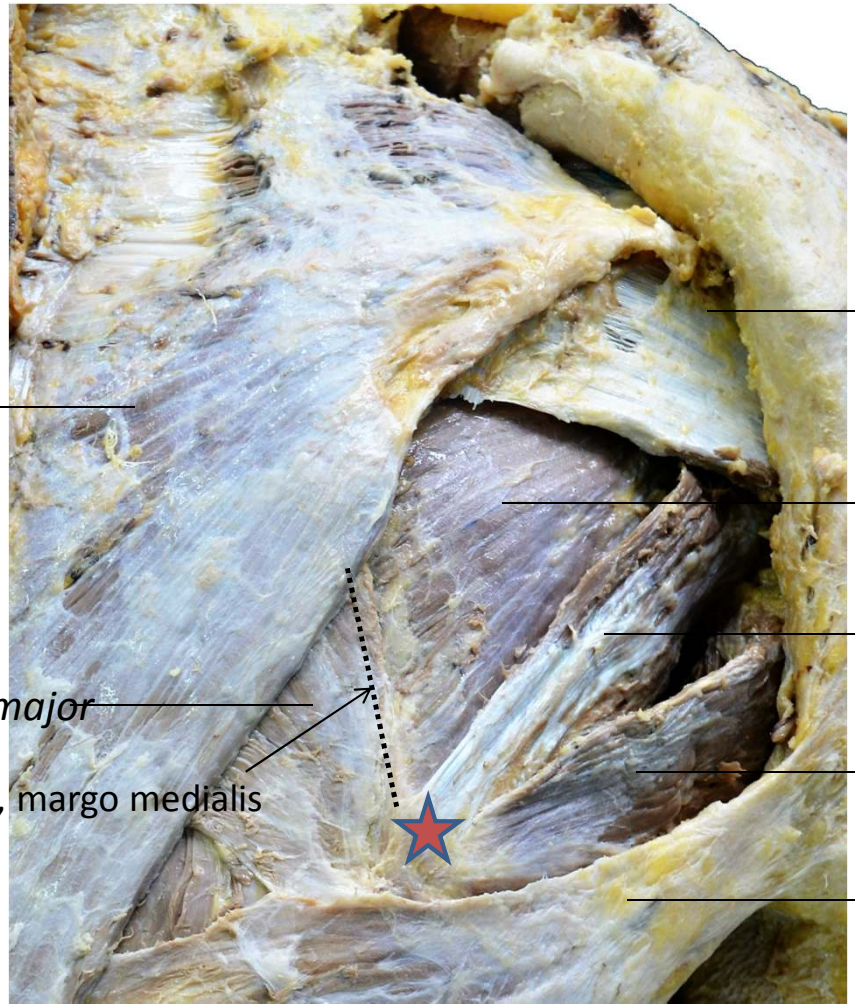
***<u>M. trapezius altında</u> rhomboid kaslar***
***m. rhomboideus major***
***m. rhomboideus minor***

6




**Sol tarafta m. trapezius kaldırılmış**. M. trapezius altında yerleşen rhomboid kaslar izleniyor

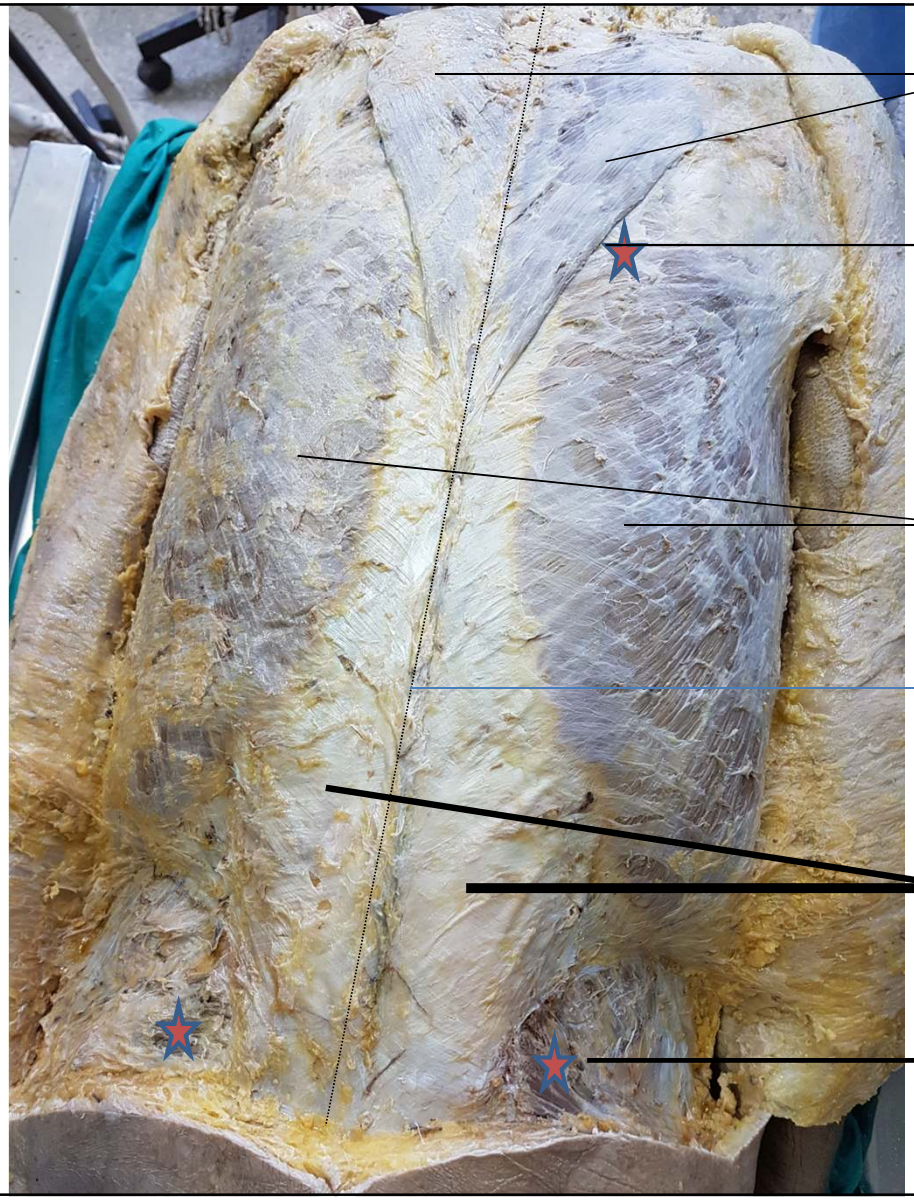

M. latissimus dorsi
M. trapezius
M. Trapezius
(kaldırılmış)
m. rhomboideus minor
m. rhomboideus major
M. latissimus dorsi
8




Angulus inferior scapulae

Scapula oryantasyonu ve bu kemik ile ilişkili diğer kaslara dikkat edin

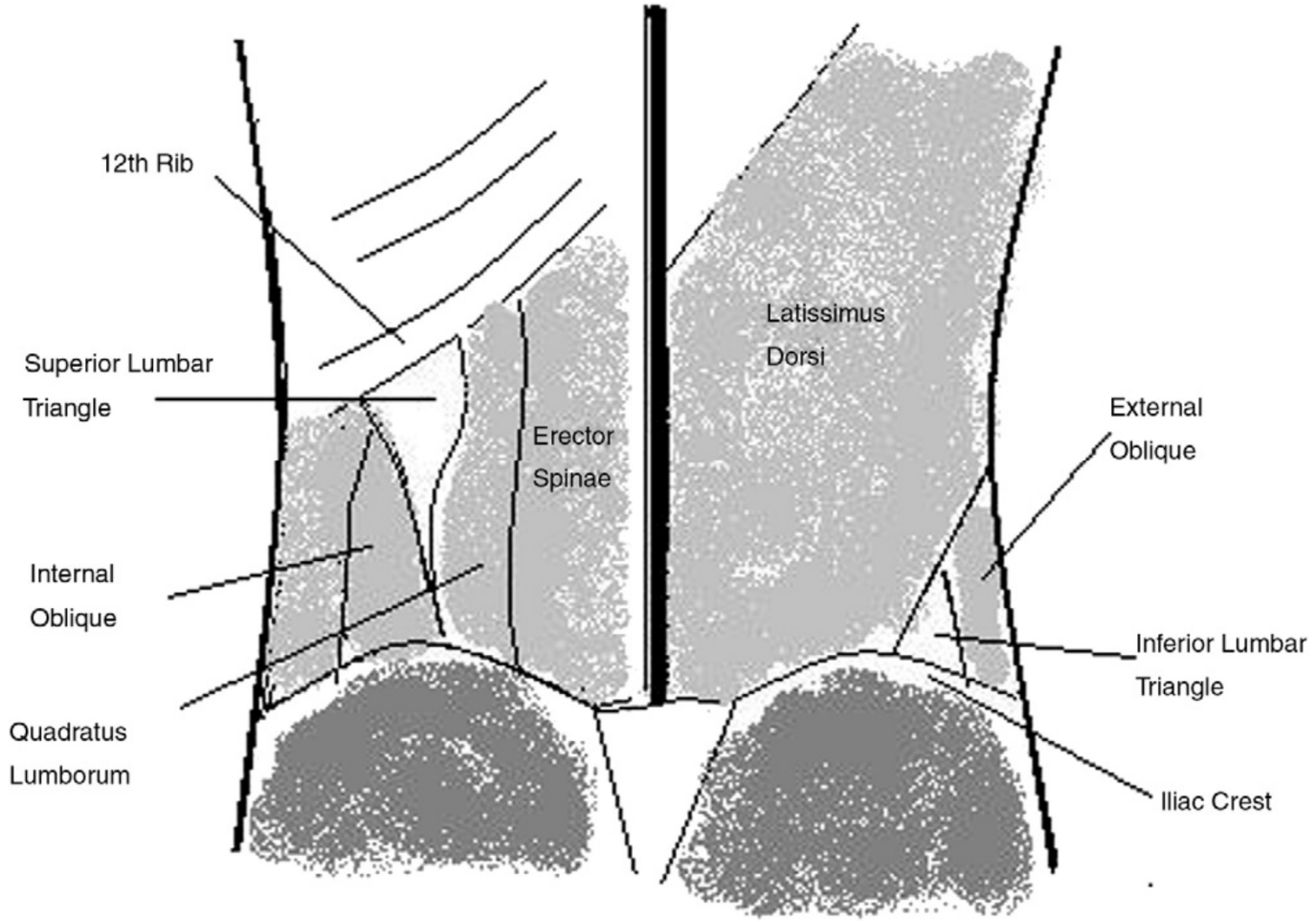
9


m. trapezius
Oskültasyon üçgeni
m. latissimus dorsi
ORTA HAT
Fascia thoracolumbalis
Trigonum lumbale=petit üçgeni
10

Anatomical topography of the inferior lumbar triangle

The superior, or Grynfeltt, triangle

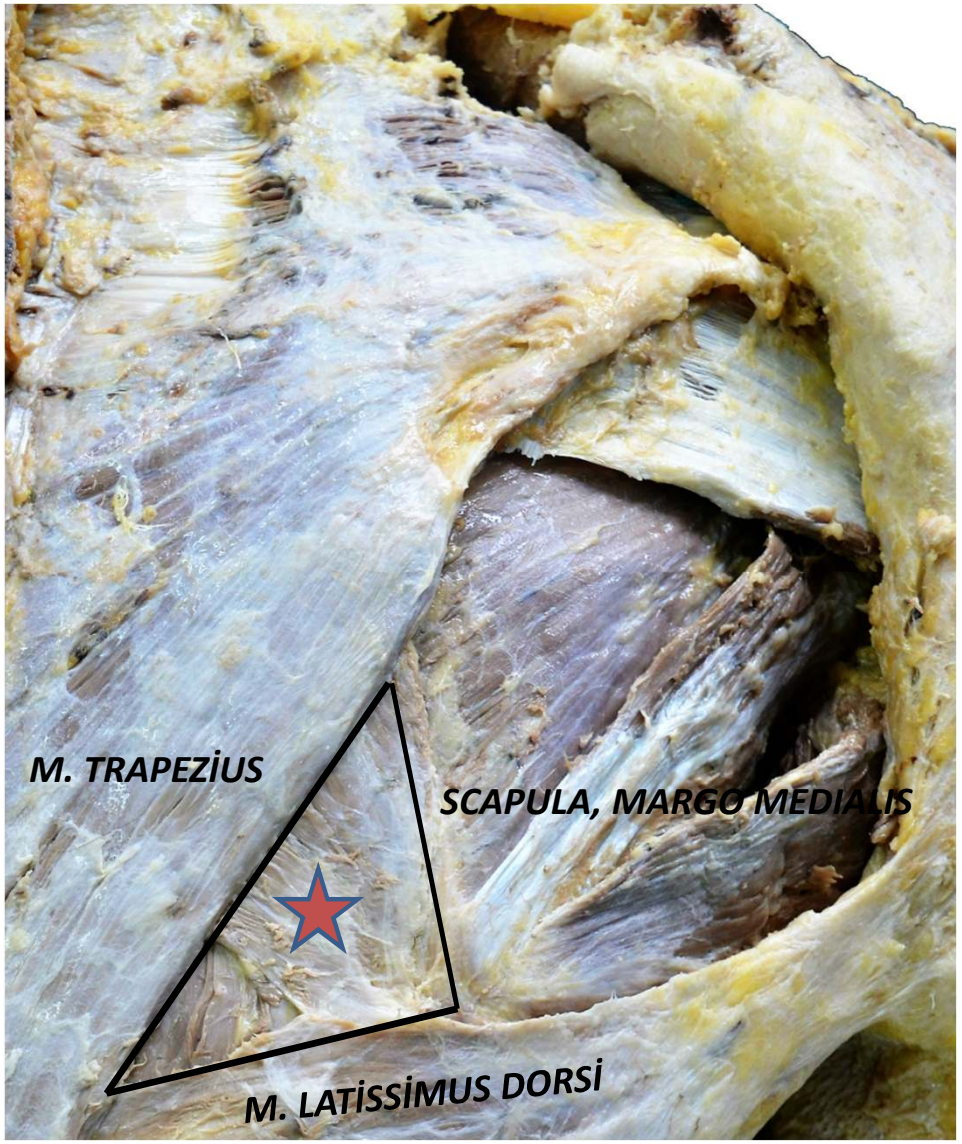
The inferior, or Petit, triangle is smaller than the superior and is positioned apex cephalic




11

**OSKÜLTASYON ÜÇGENİ**
Dışta; scapula'nın medial kenarı, içte; m. trapezius'un dış kenarı ve aşağıda; m. latissimus dorsi'nin üst kenarı ile sınırlanan bu üçgenin tabanında m. rhomboideus major bulunur.






12



*YÜZEYSELDEN DERİNE DOĞRU YAPILAR KALDIRILMIŞ*

M. TRAPEZIUS

M. RHOMBOIDEUS MAJOR

M. SERRATUS POSTERIOR SUPERIOR
(romboid kasların altında)

13

## ORTA VE DERİN TABAKA SIRT KASLARI



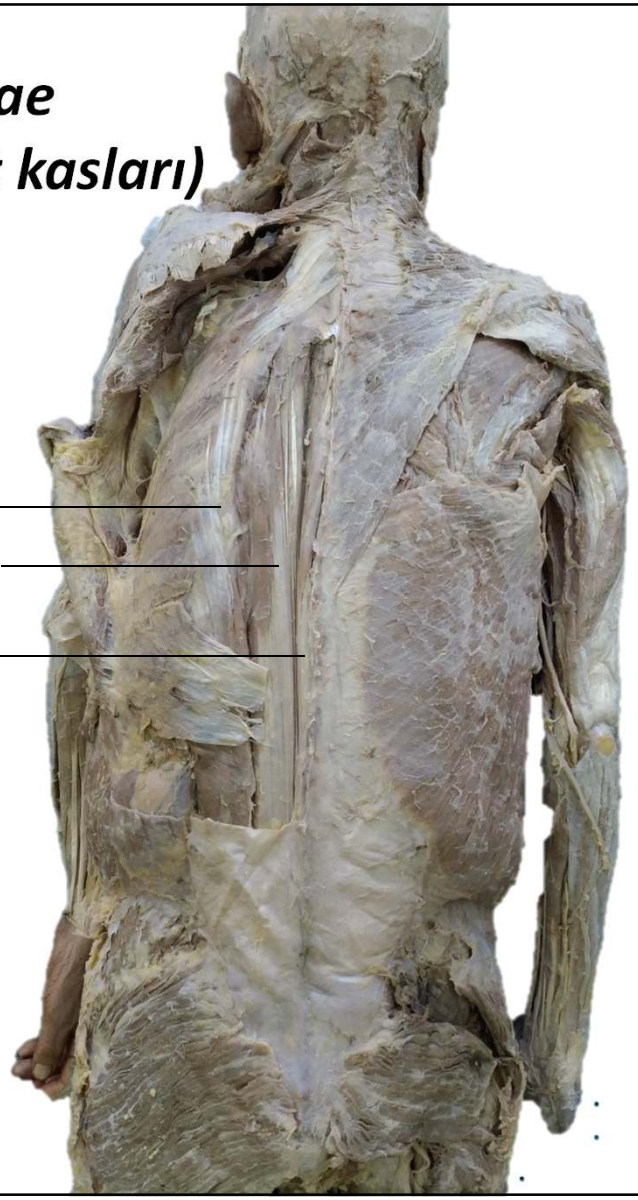
*M. rhomboideus major*

*M. serratus posterior superior*
*(Rhomboid kasların altında yer alır)*

*M. erector spinae*
*( derin grup sırt kasları)*

14

# *M. erector spinae*
# *( derin grup sırt kasları)*



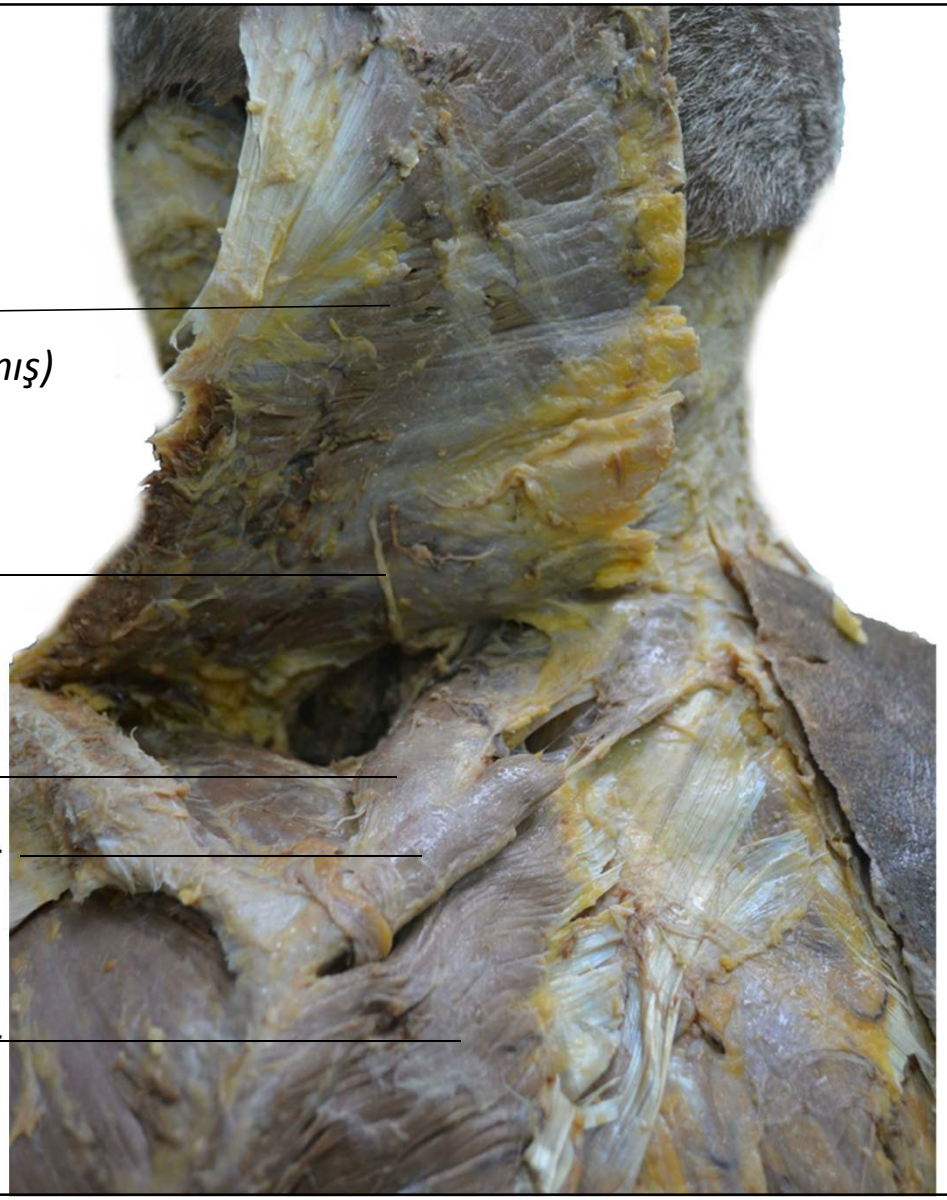

- M. spinalis
- M. longissimus
- M. iliocostalis



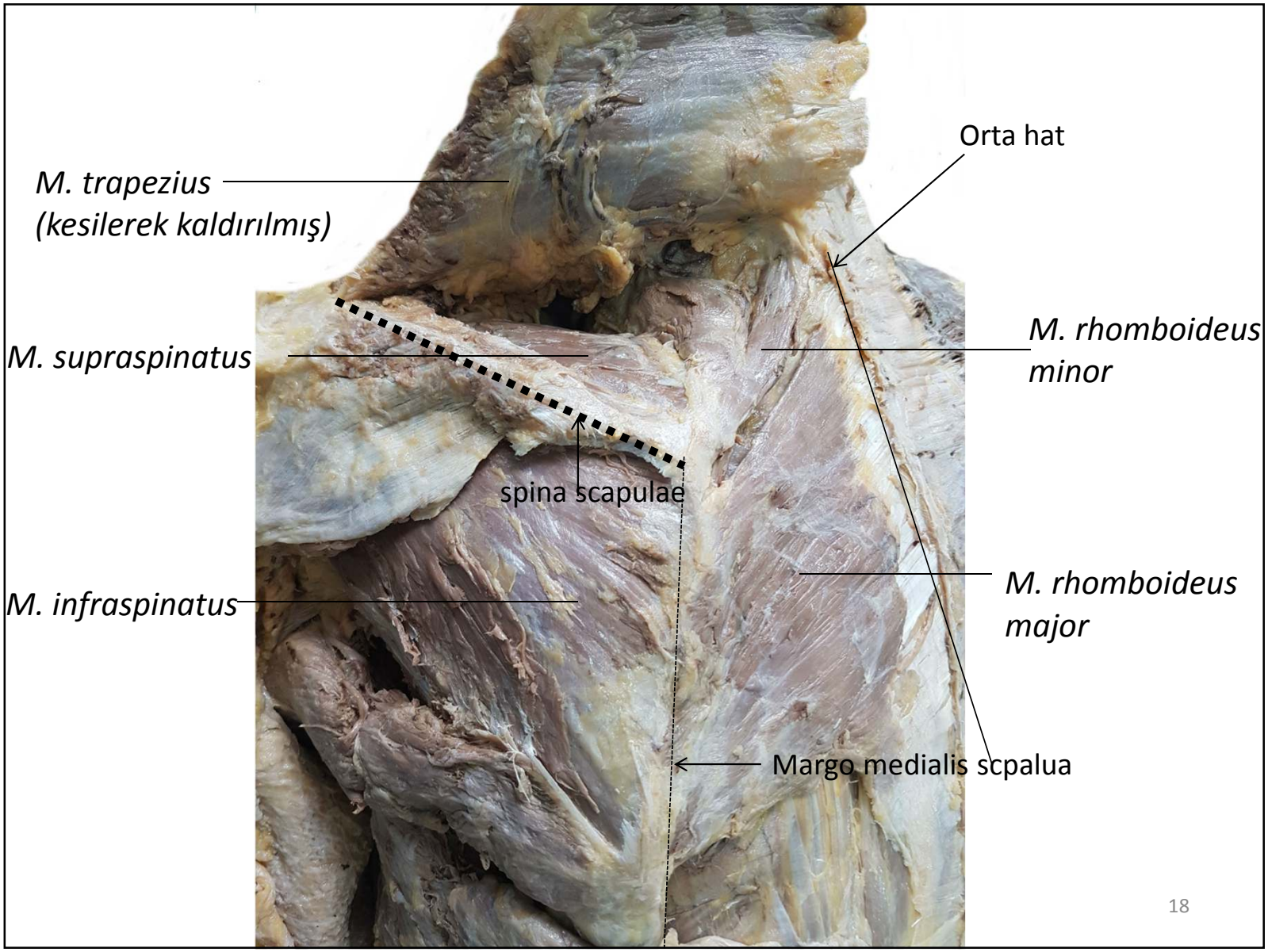
SOL TARAF DERİN PLAN
M.latissimus dorsi
M. trapezius
M. rhomboideus major kaldırılmış

***M. serratus posterior superior***
*(rhomboid kasların altında yerleşir)*

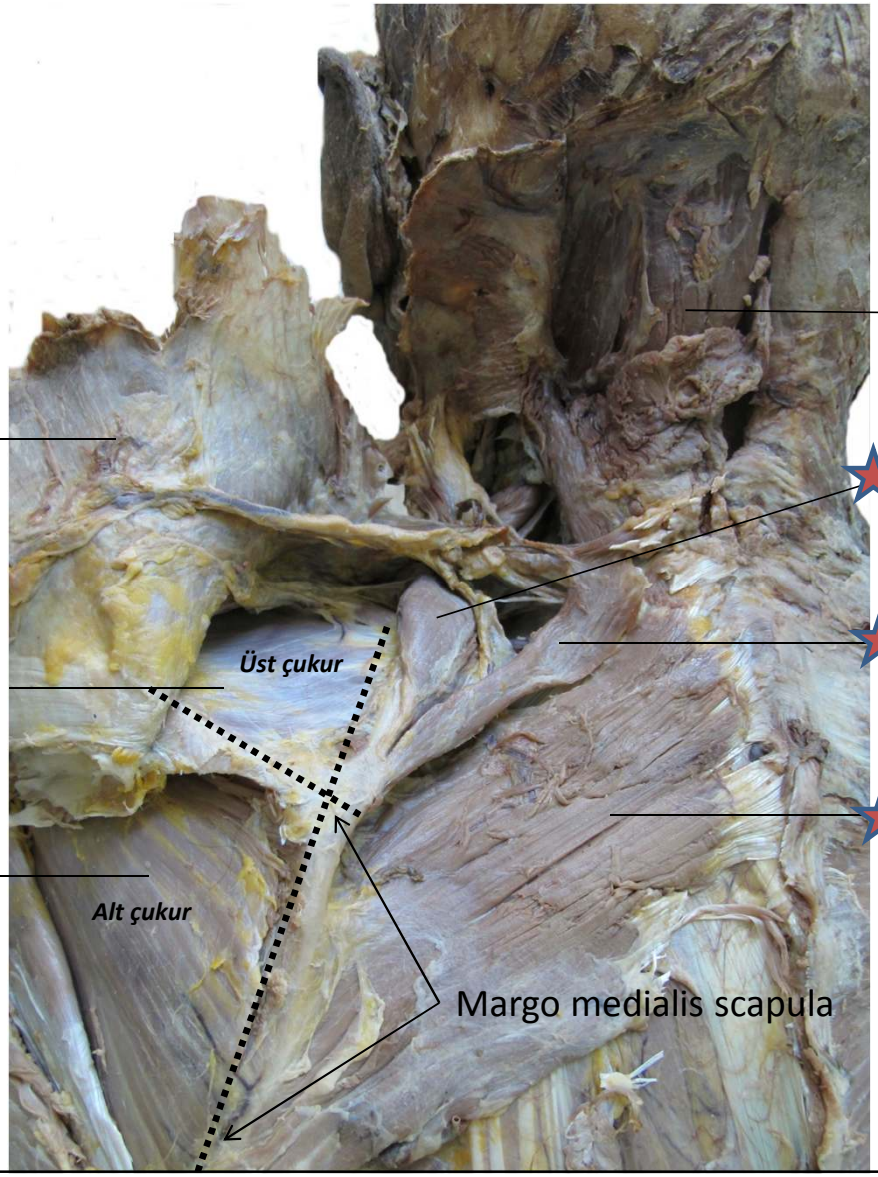
***M. serratus posterior inferior***
*(latissimus dorsi kasının altında yerleşir)*


M. trapezius
(kesilerek kaldırılmış)
N. accessorius
M. levator scapula
M. rhomboideus minor
M. rhomboideus major

17


M. trapezius
(kesilerek kaldırılmış)
M. supraspinatus
spina scapulae
M. infraspinatus
Orta hat
M. rhomboideus minor
M. rhomboideus major
Margo medialis scpalua
18

**Scapula dorsal yüzünün spina scapula aracılığıyla iki çukur alana (üst=fossa supraspinata, alt=fossa infrapinata) bölündüğüne dikkat edin**




**Angulus superior scapula ve margo medialis scapula ile ilişkili kasları gözlemleyin**

*M. splenius capitis*

*M. trapezius*
*(kaldırılmış)*

*M. levator scapula*

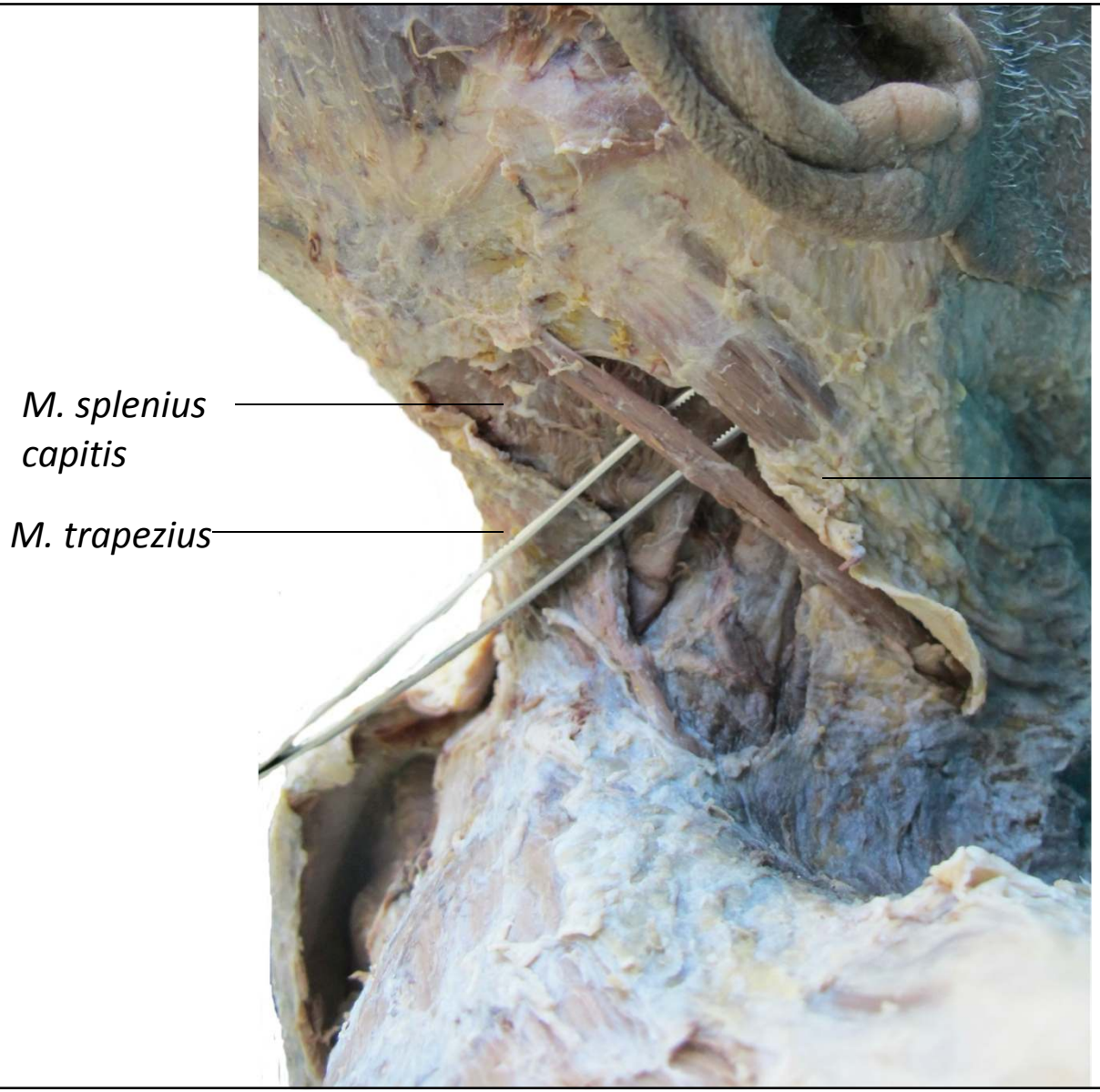
*M. rhomboideus minor*

*M. **supra**spinatus*

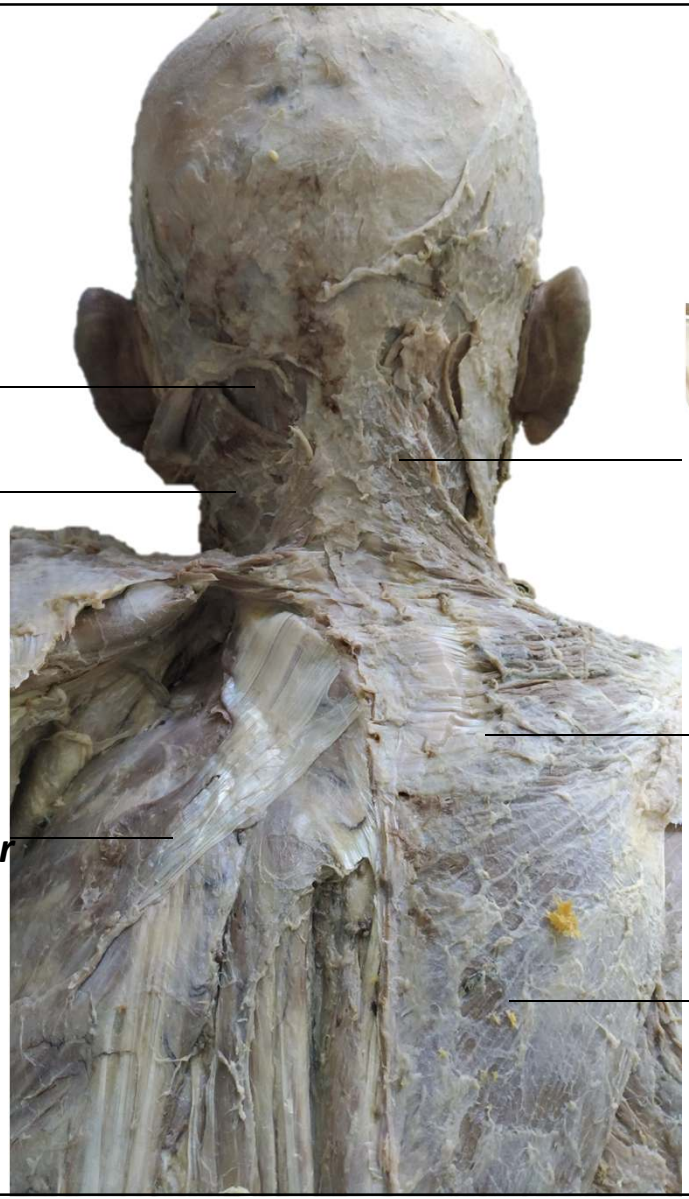
*M. rhomboideus major*

*M. **infra**spinatus*

19


M. splenius capitis
M. trapezius
M. sternocleido masteidous
20

**SOL TARAFTA**
**M. TRAPEZIUS KALDIRILMIŞ**






***M. semispinalis capitis***

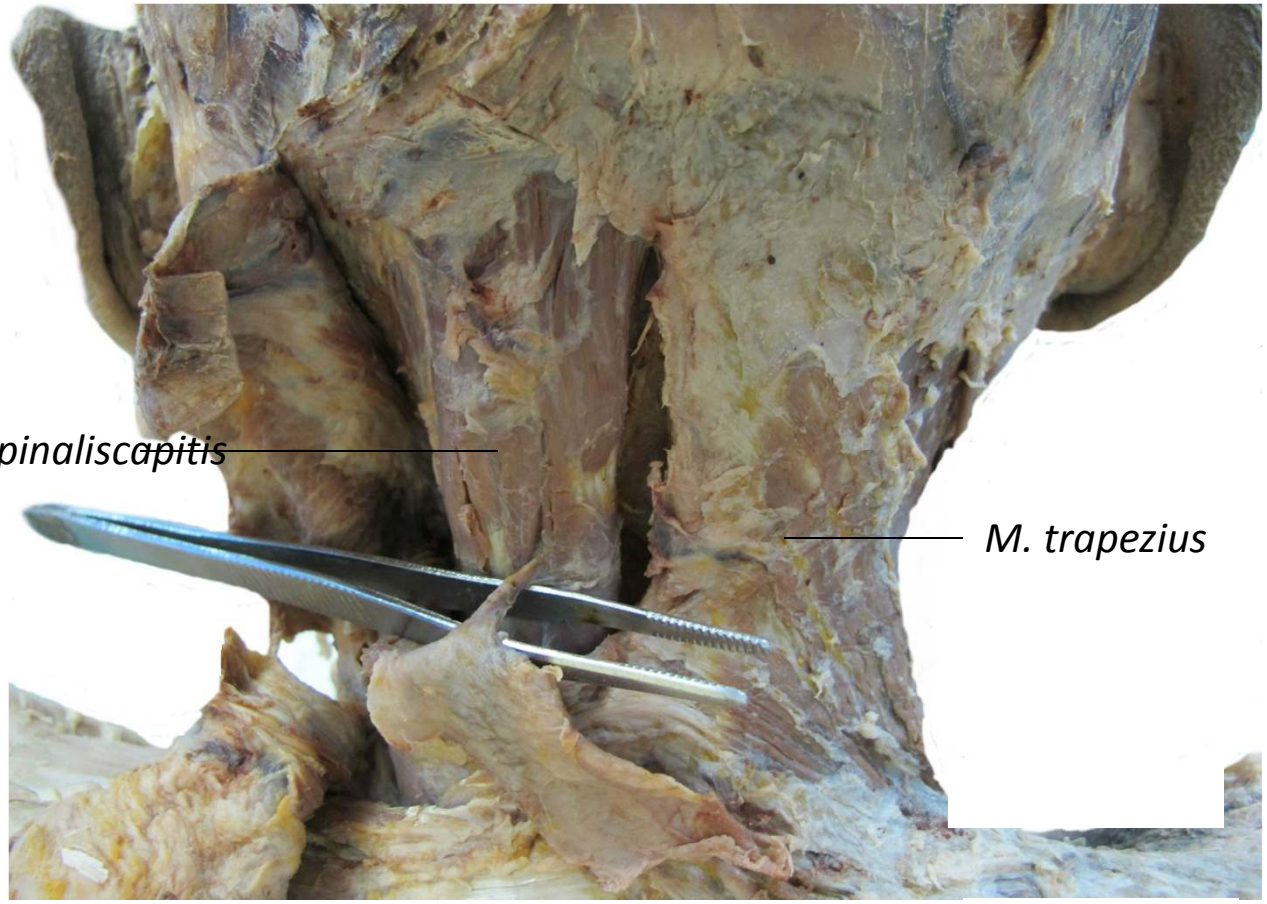
***M. splenius capitis***

***M. trapezius***

***M. trapezius***

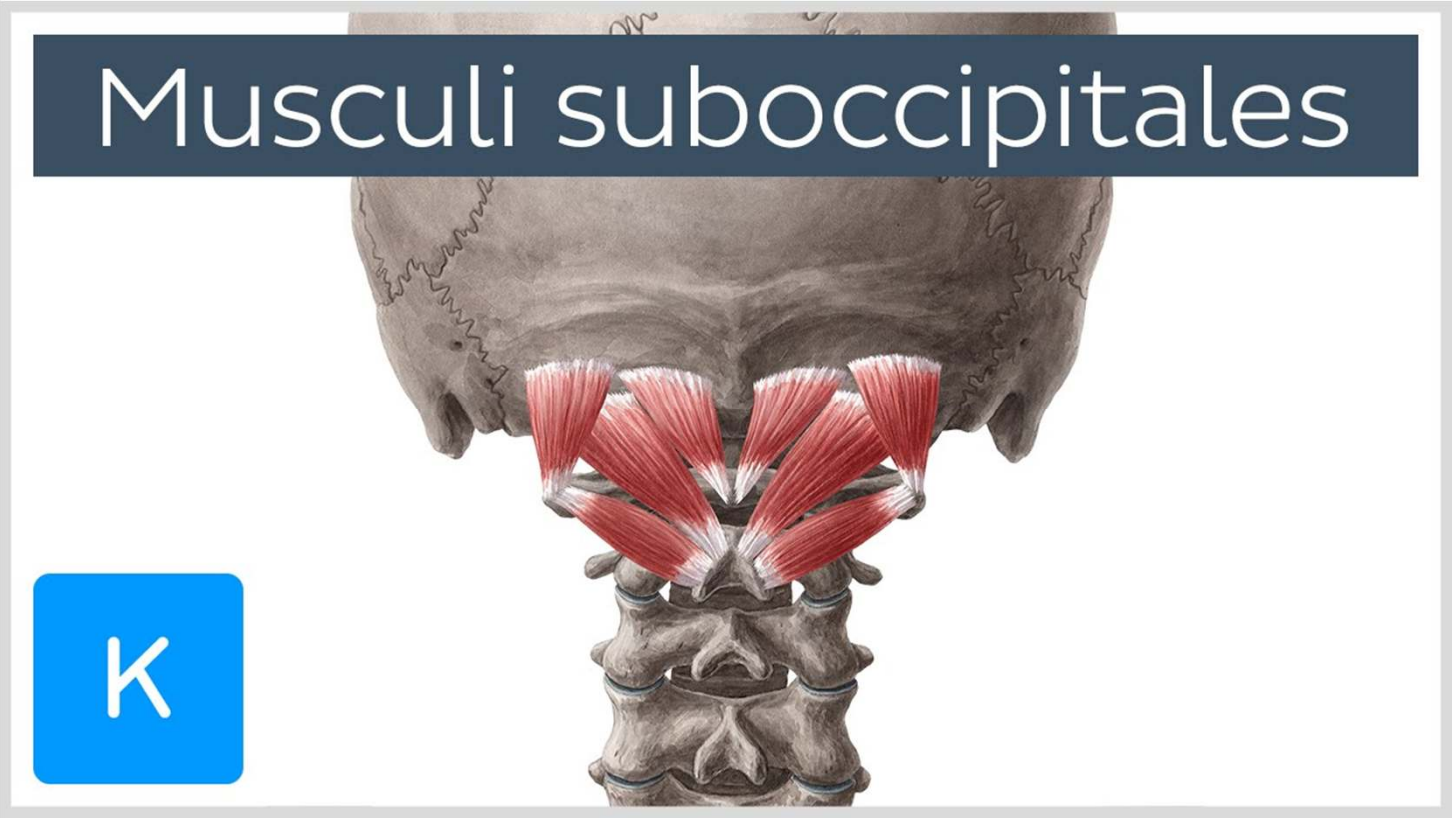
***M. serratus posterior superior***

***M. trapezius***



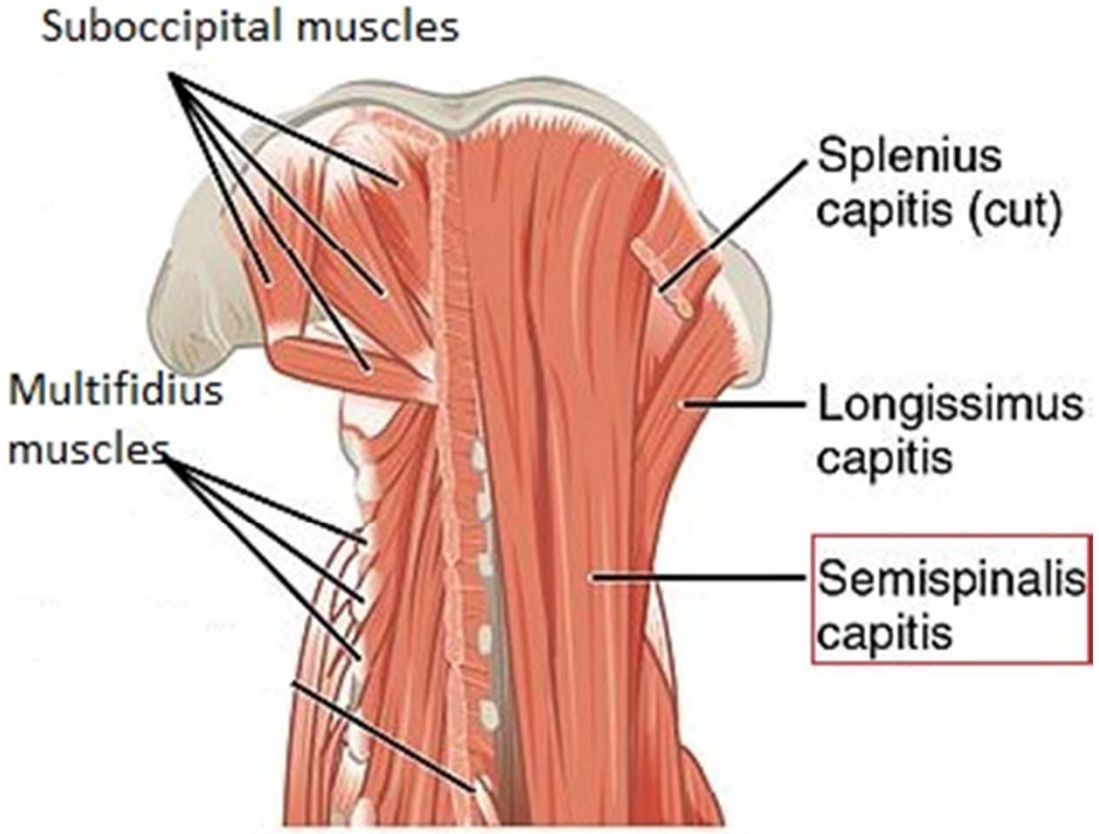

22

*KADAVRALARDA DİSEKSİYONU ZOR BİR BÖLGEDİR.* ***<u>TEORİK OLARAK BÖLGEYİ ÖĞRENİN</u>***




23

SOL TARAF DERİN PLAN
SAĞ TARAF YÜZEYSEL




Deep neck muscles: left side semispinalis capitis removed (posterior view)

24

# *KONTROL LİSTESİ*

- **BÖLGE KASLARI**

- M. trapezius
- M. latissimus dorsi
- M. levator scapula
- M. rhomboideus major
- M. rhomboideus minor
- M. serratus posterior superior
- M. serratus posterior inferior

- M. splenius capitis
- M. semispinalis capitis
- m. iliocostalis
- m. longissimus
- m. spinalis

- M. rectus capitis posterior major*
- M. rectus capitis posterior minor*
- M. obliquus capitis superior*
- M. obliquus capitis inferior*

*: Bu yapıları kadavralarda net olarak göremeyebilirsiniz.

- **BÖLGE DAMARLARI**
  - A. vertebralis

- **BÖLGE SİNİRLERİ**
  - N. occipitalis major*
  - N. occipitalis tertius*
  - N. suboccipitalis*
  - N. accesorius*

- **DİĞER OLUŞUMLAR**

- Oskültasyon üçgeni
- Fascia thoracolumbalis
- Trionum lumbale (petit üçgeni)
- Trigonum suboccipitale