TOPOGRAFİK ANATOMİ ENTEGRE DERS KURULU -III

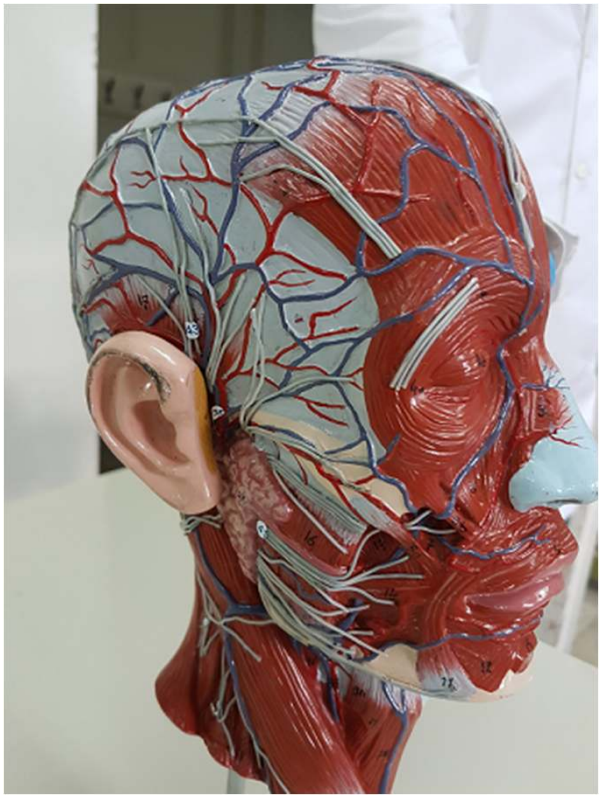
BAŞ BÖLGESİ FOSSA'LARI, YÜZ OLUŞUMLARI VE KAFA DERİSİ ANATOMİSİ

Uludağ Üniversitesi Tıp Fakültesi
Anatomi Anabilim Dalı

Tüm hakları Uludağ Üniversitesi Tıp Fakültesi Anatomi AD'na aittir. Kopyalanamaz. Çoğaltılamaz. Paylaşılamaz

YÜZÜN MİMİK KASLARI ***(kadavra üzerinde bu kasların tamamını ayırt edebilmek zordur, ayırt edilebilenler gösterilmiştir, model destekli olarak yüzün mimik kaslarını çalışın)***





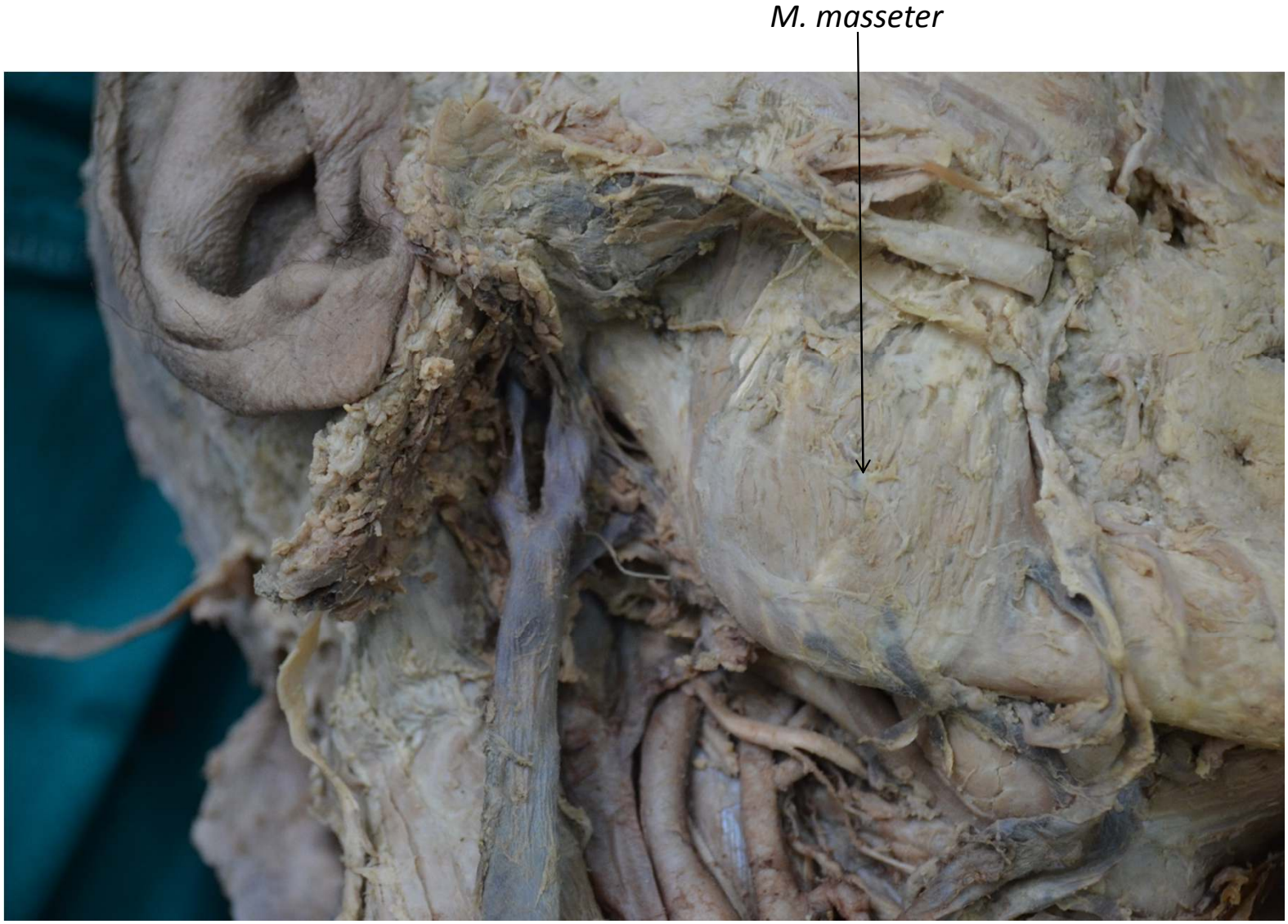
MİMİK KASLARI İÇİN MODELLERİ İNCELEYİN

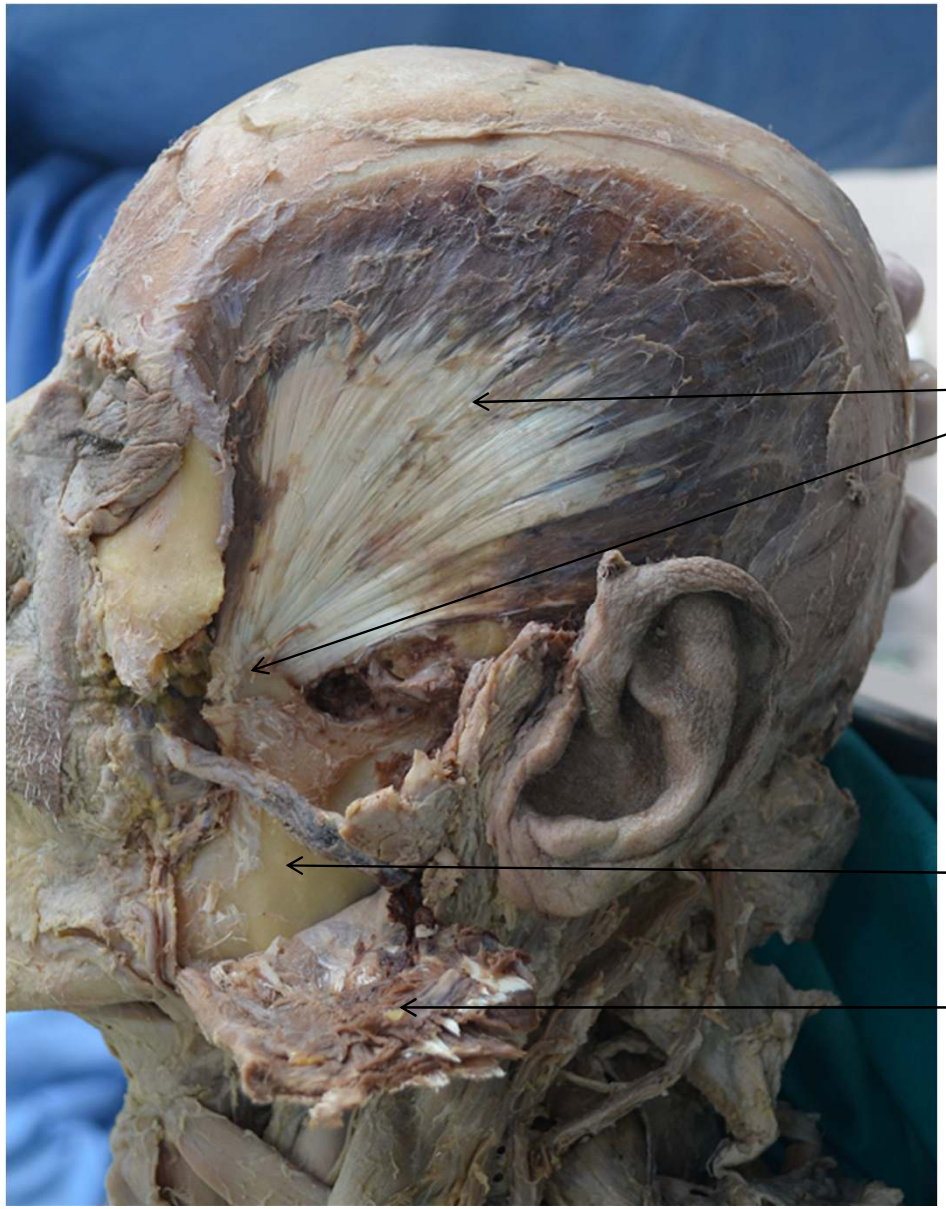
ÇİĞNEME KASLARI





ÇİĞNEME KASLARI





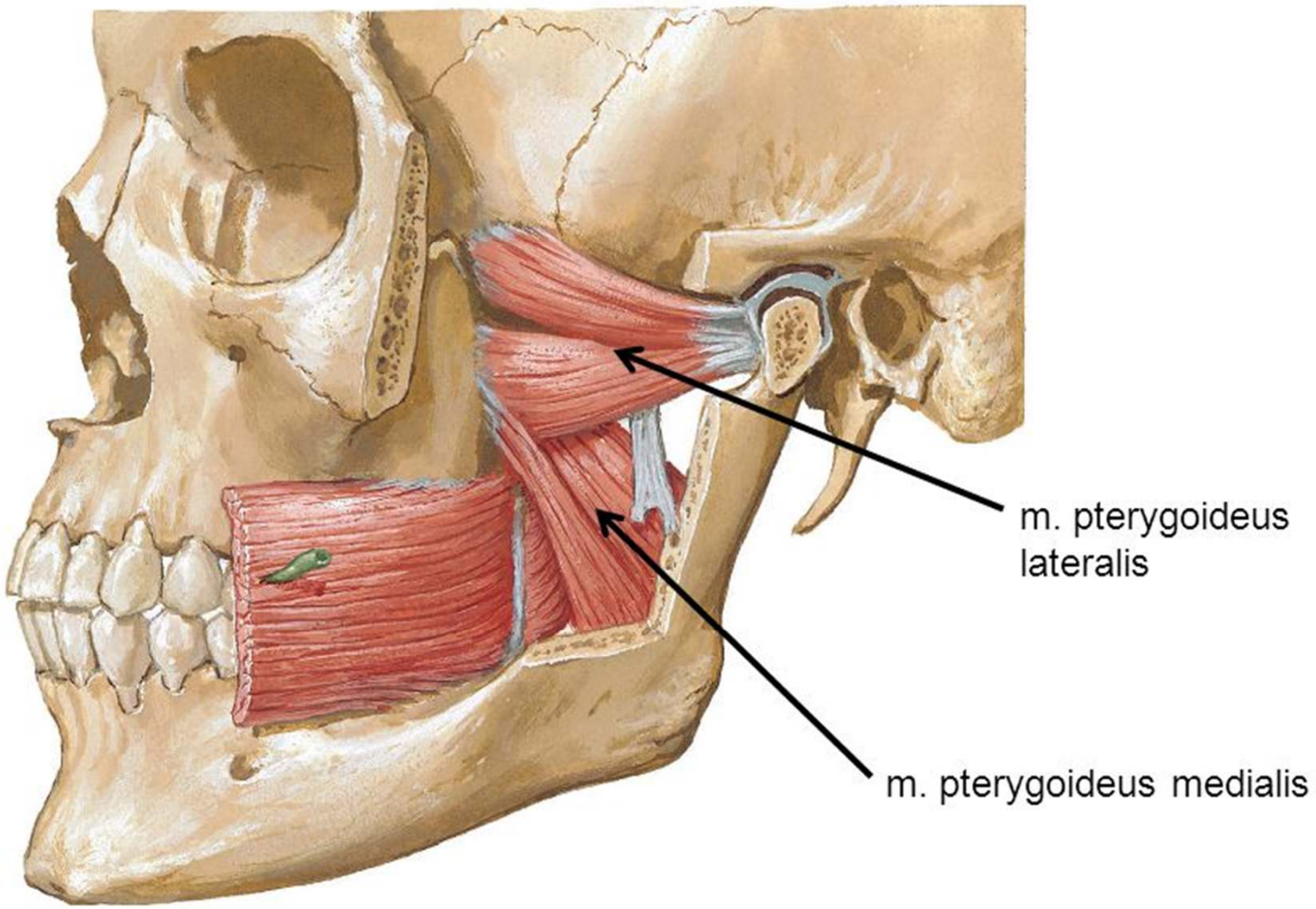
ARCUS ZYGOMATICUS KESİLEREK ORTAMDAN UZAKLAŞTIRILMIŞ

M. temporalis

RAMUS MANDIBULA

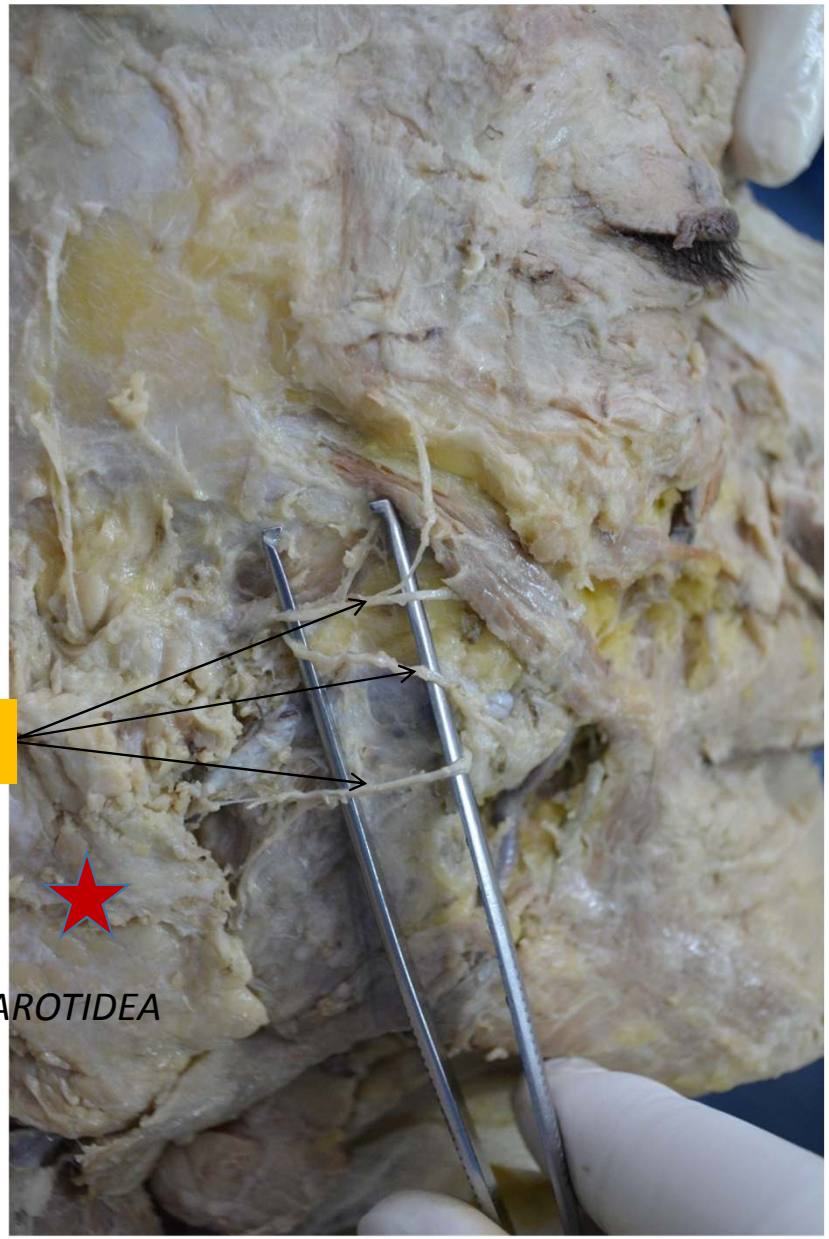
M. masseter, kesilerek kaldırılmış


M. temporalis, kesilerek kaldırılmış
OS TEMPORALE
RAMUS MANDIBULA
DUCTUS PAROTIDEUS



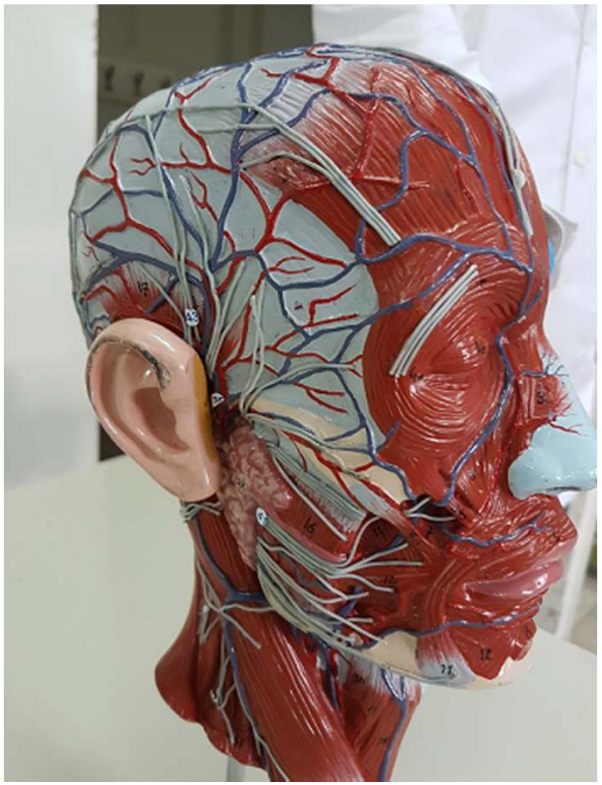
Bu iki kası modellerden çalışın

YÜZ BÖLGESİ SİNİRİ

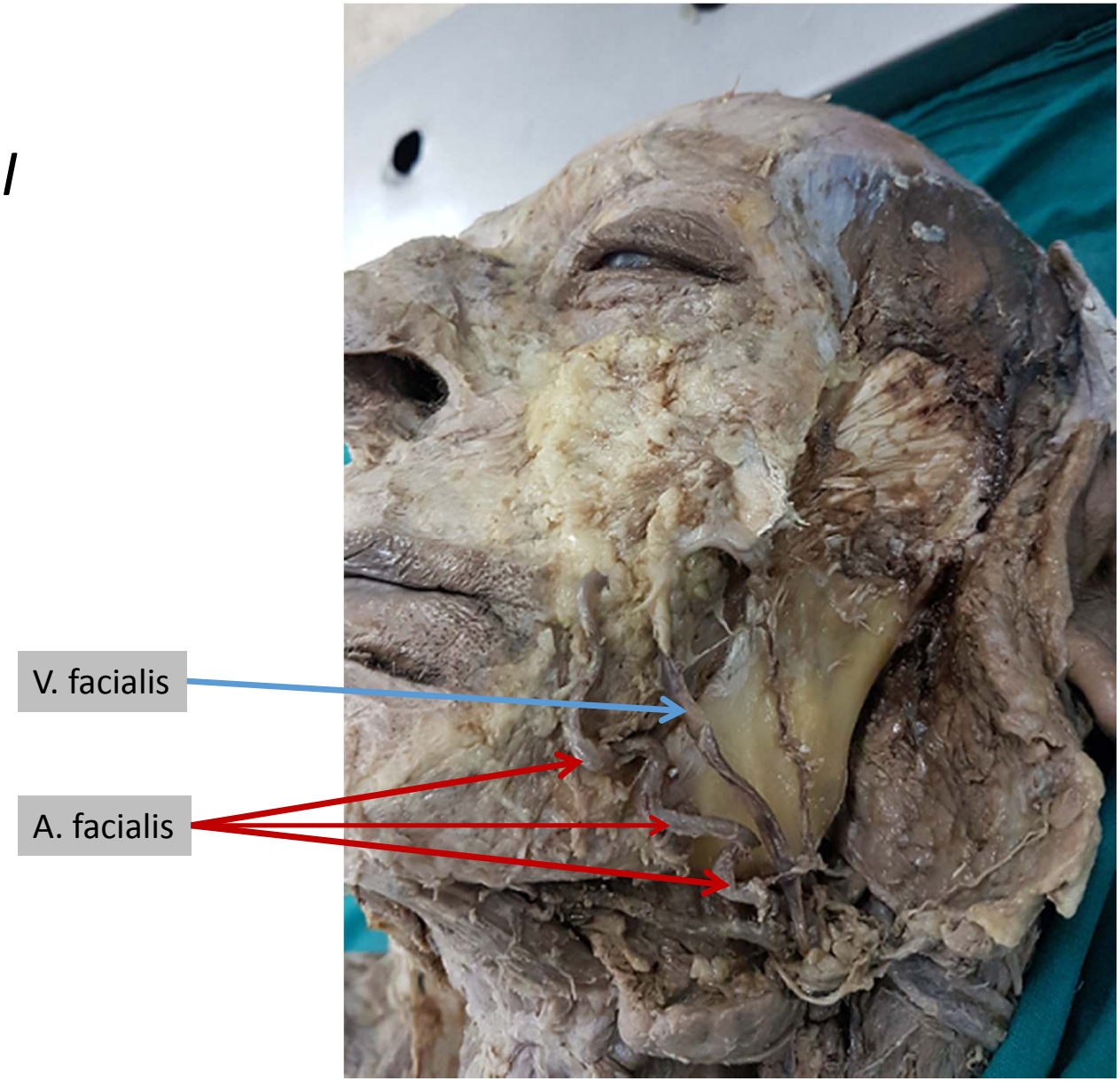


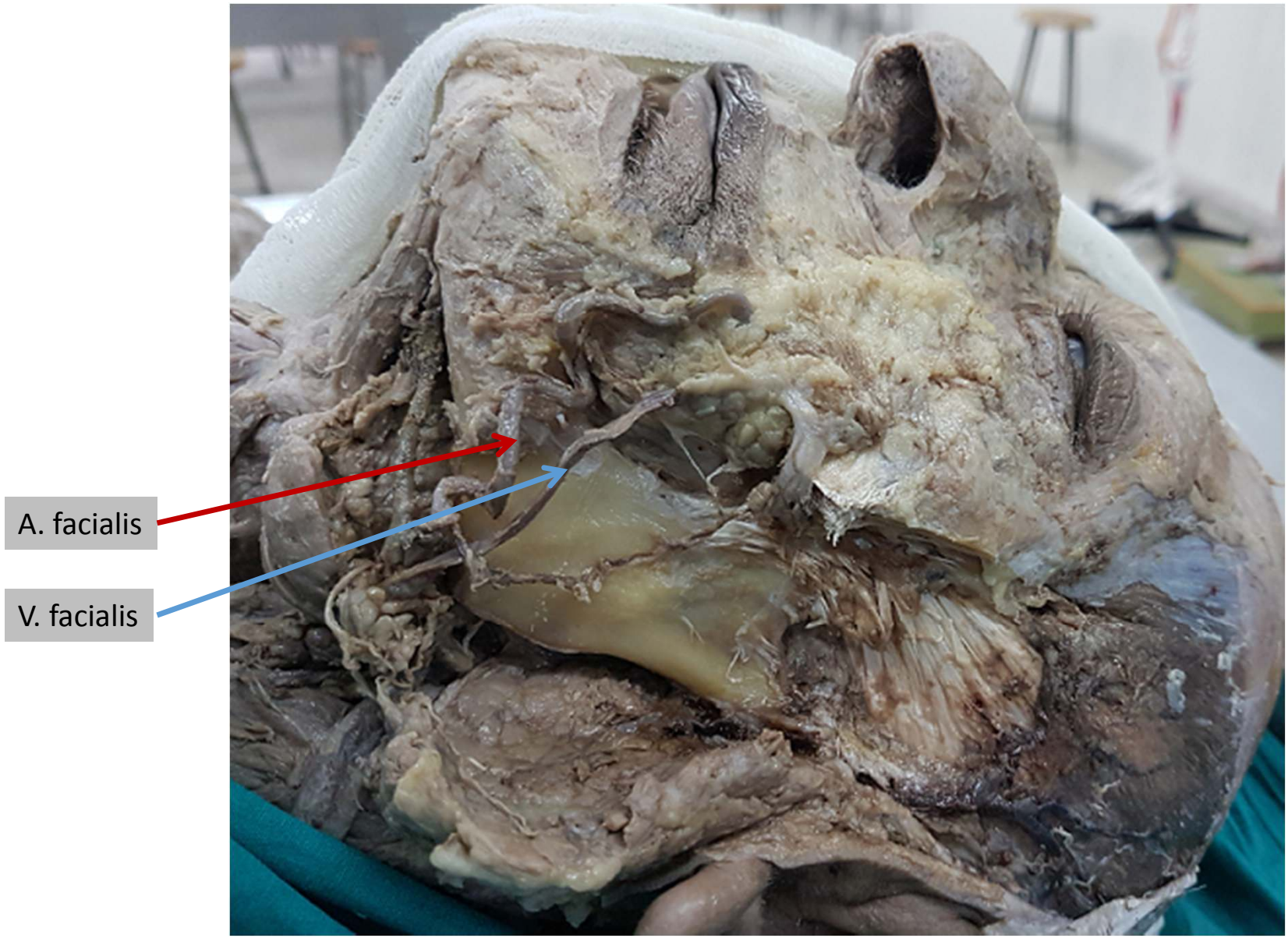
YÜZ BÖLGESİ DAMAR YAPILARI





YÜZ BÖLGESİ
DAMAR YAPILARI



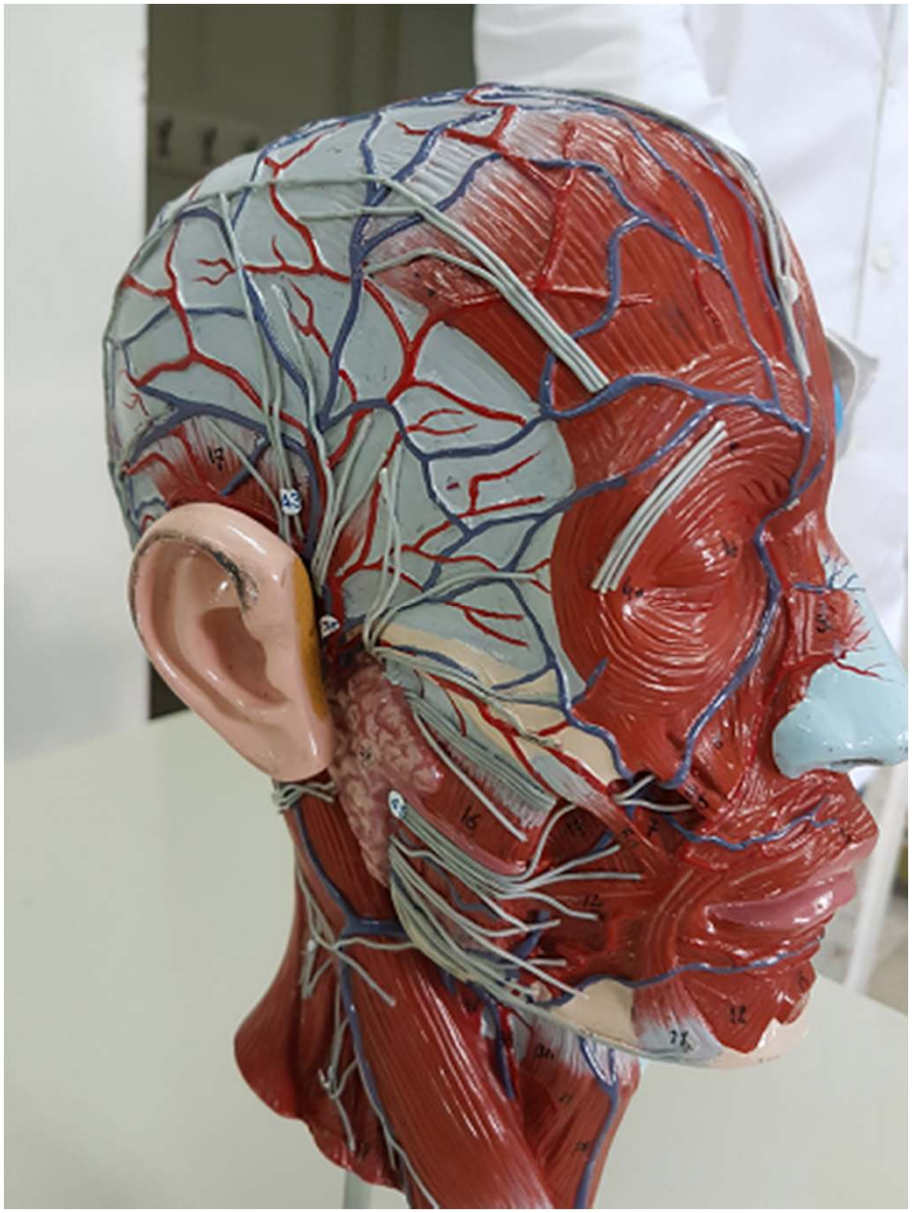

A. facialis
V. facialis

A. FACIALIS'IN KIVRIMLI SEYRİNE DİKKAT

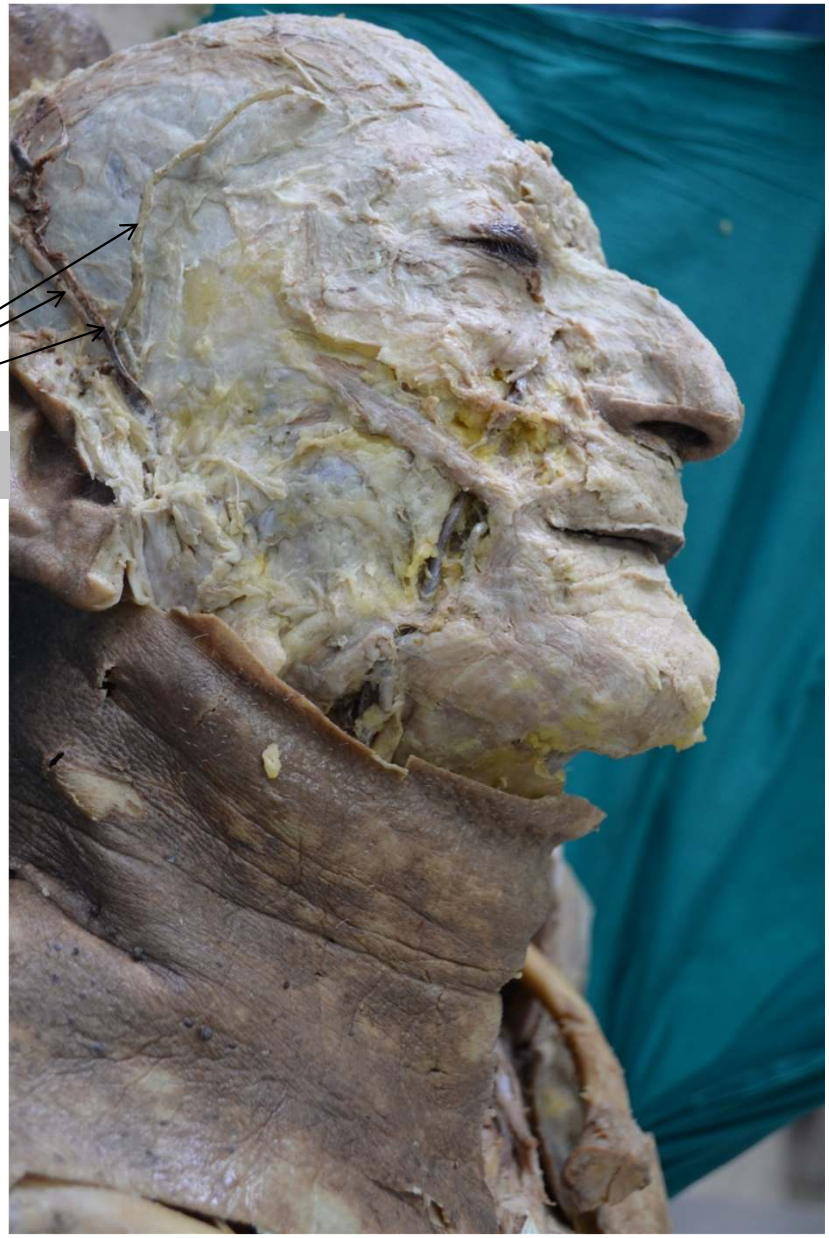


A. ve v. supraorbitalis
ve
A. ve v. supratrochlearis için model

(kadavralarda bu damarları görebilmek
çoğu zaman mümkün olamıyor)



A. ve v. temporalis superficialis



A. temporalis superficialis

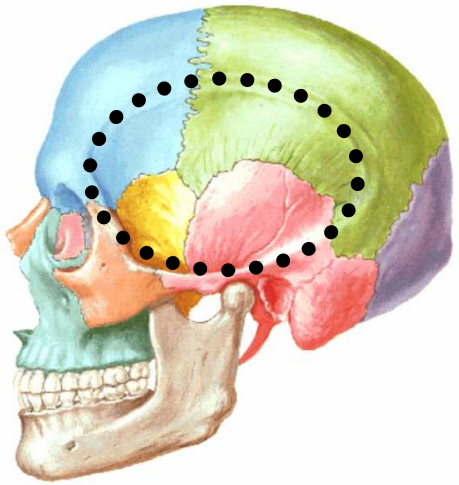


YÜZ BÖLGESİ FOSSALARI

FOSSA TEMPORALIS

ARCUS ZYGOMATICUS

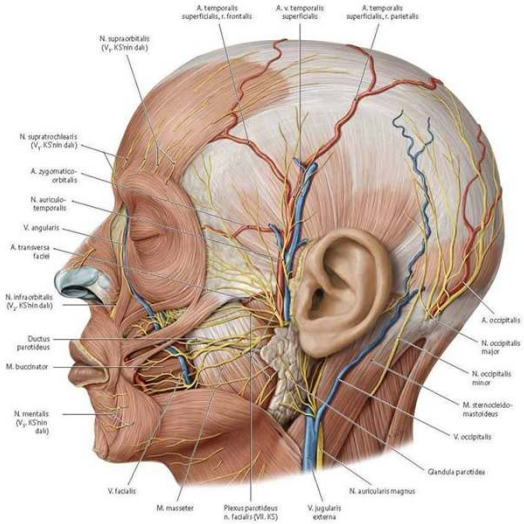




FOSSA TEMPORALIS OLUŞUMLARI

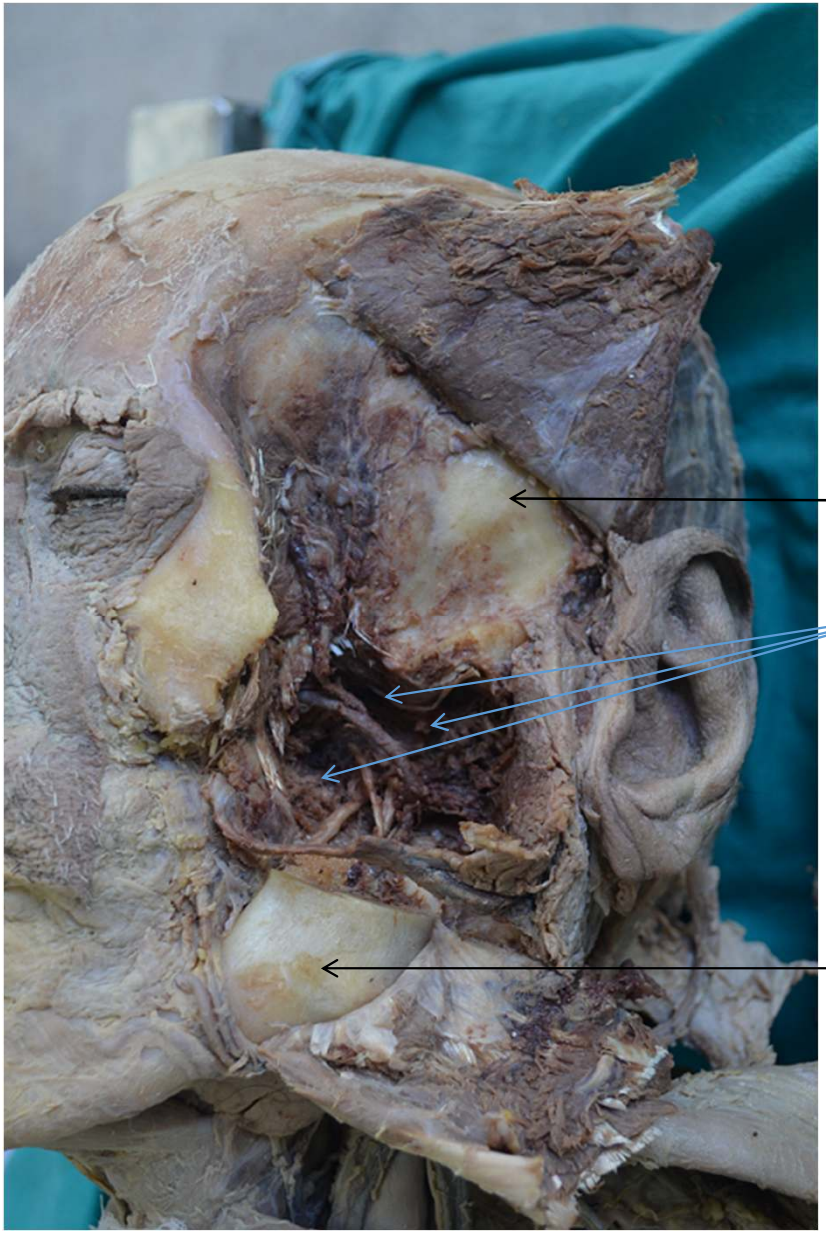
A. ve v. temporalis superficialis





N. AURICULOTEMPORALIS: *kadavralarda görülmeyebilir, modeller üzerinden bakın…*

FOSSA INFRATEMPORALIS



RAMUS MANDIBULA'NIN BİR BÖLÜMÜ KESİLEREK ORTAMDAN UZAKLAŞTIRILMIŞ. FOSSA INFRATEMPORALIS GÖRÜNÜR HALE GETİRİLMİŞ

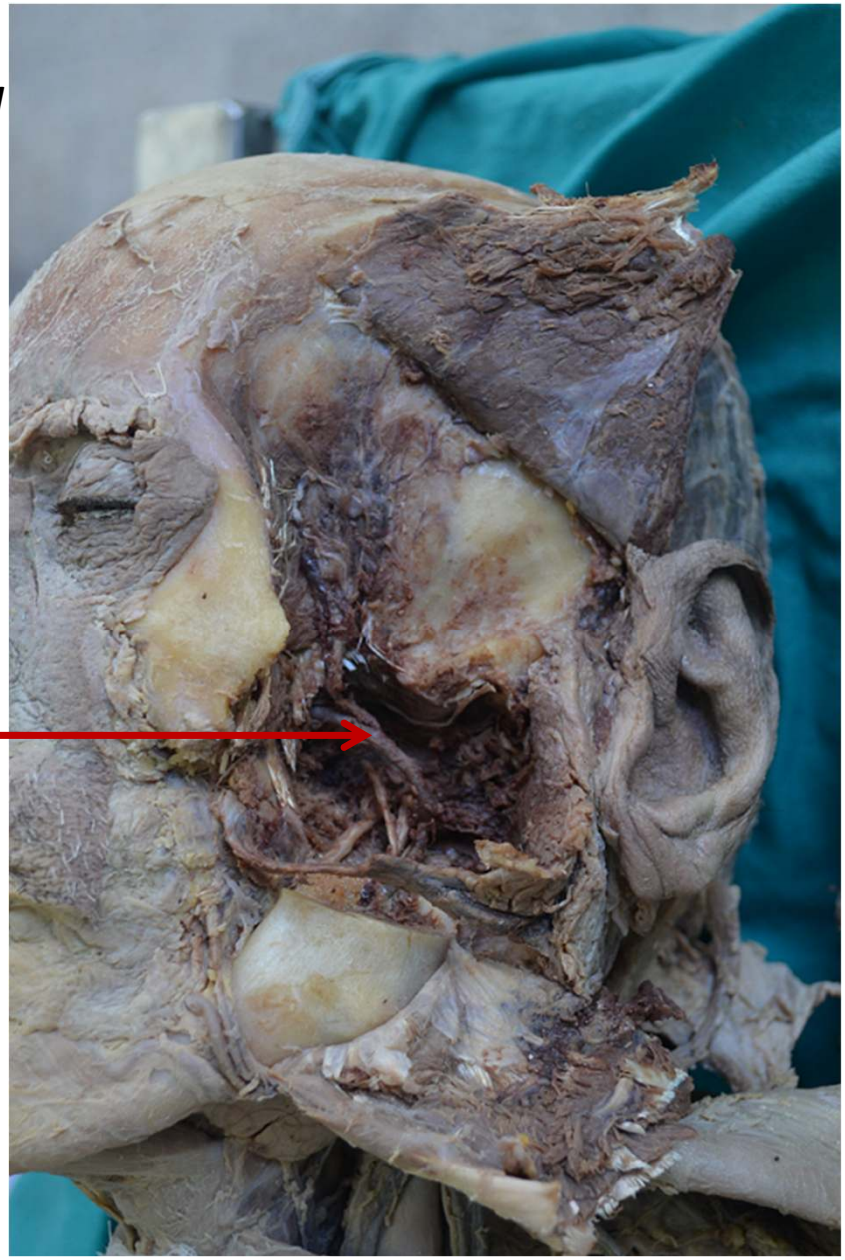
OS TEMPORALE

FOSSA INFRATEMPORALIS

RAMUS MANDIBULA

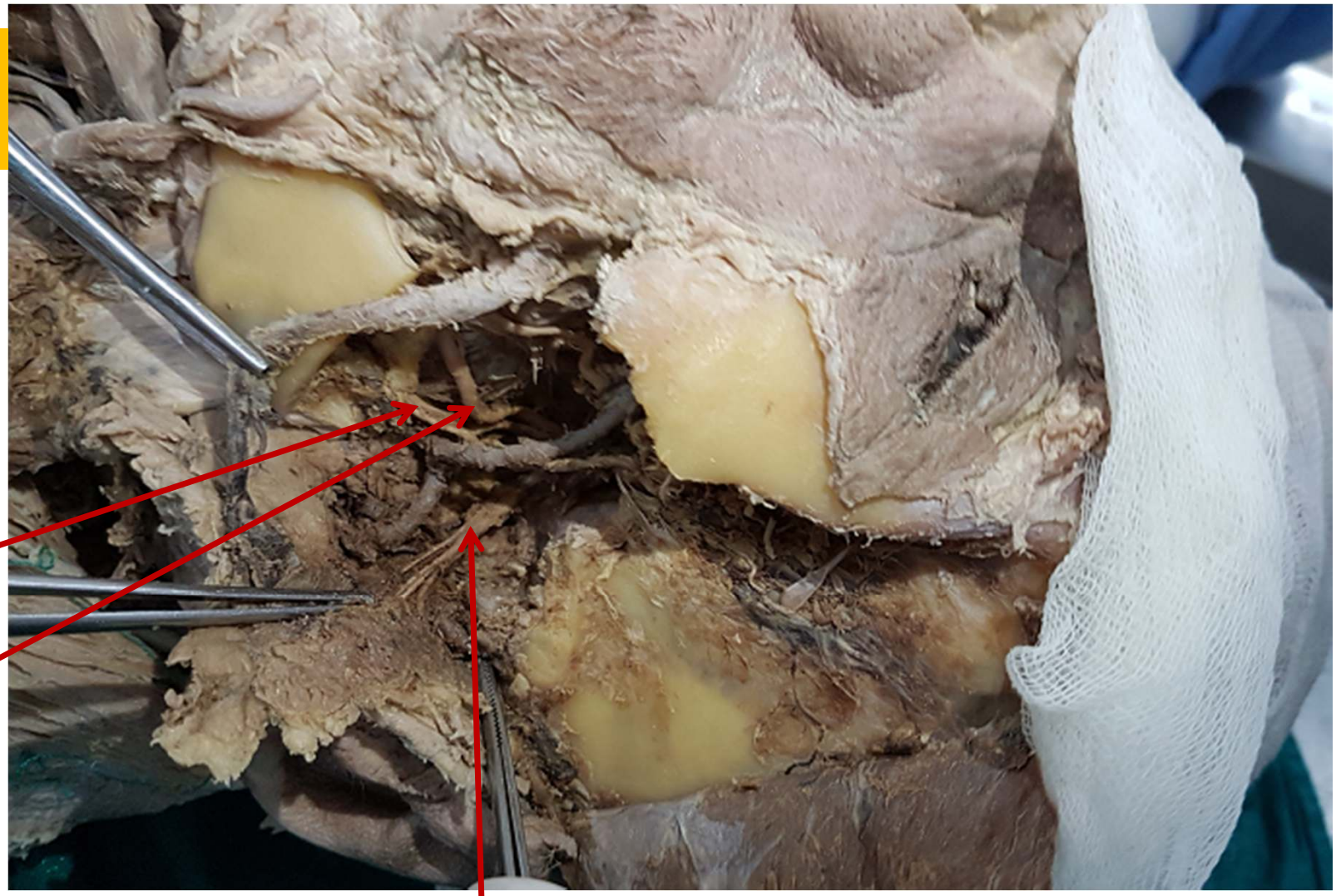
FOSSA INFRATEMPORALIS YAPILARI

A. maxillaris





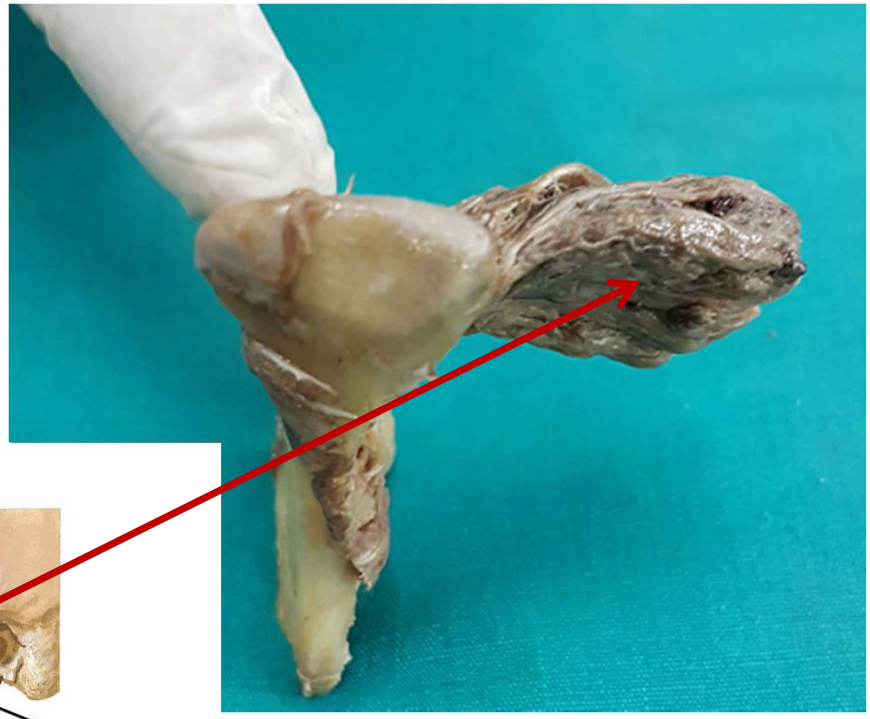
FOSSA INFRATEMPORALIS YERLEŞİMLİ PERİFERİK SİNİRLER

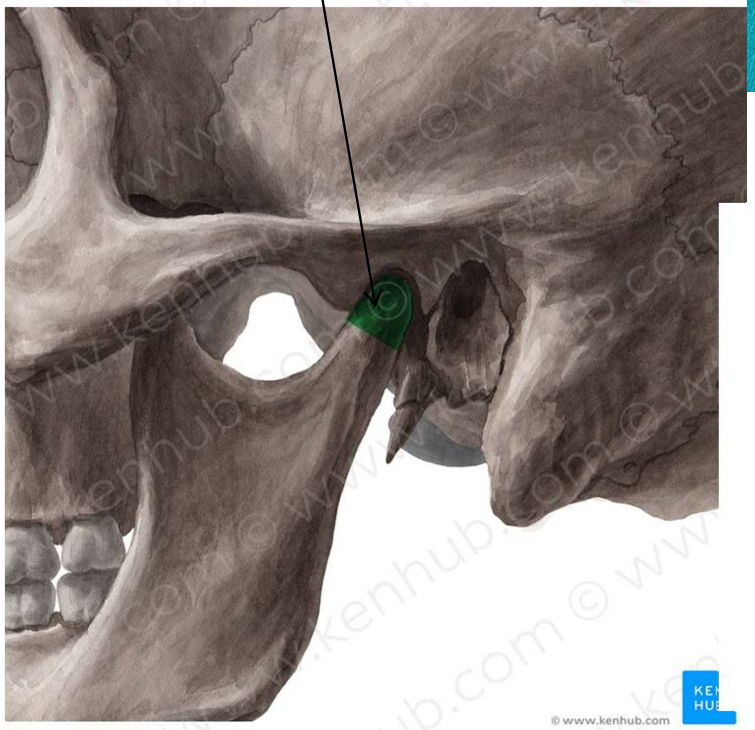


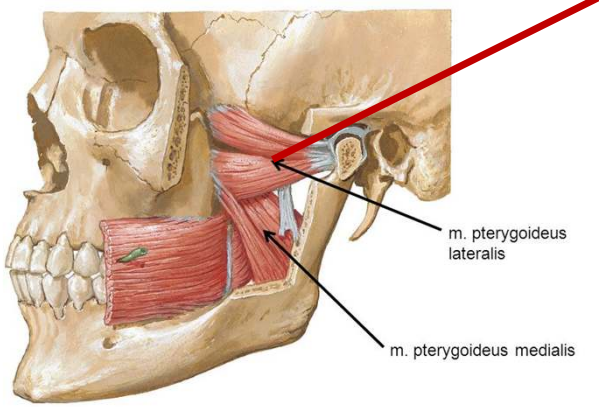


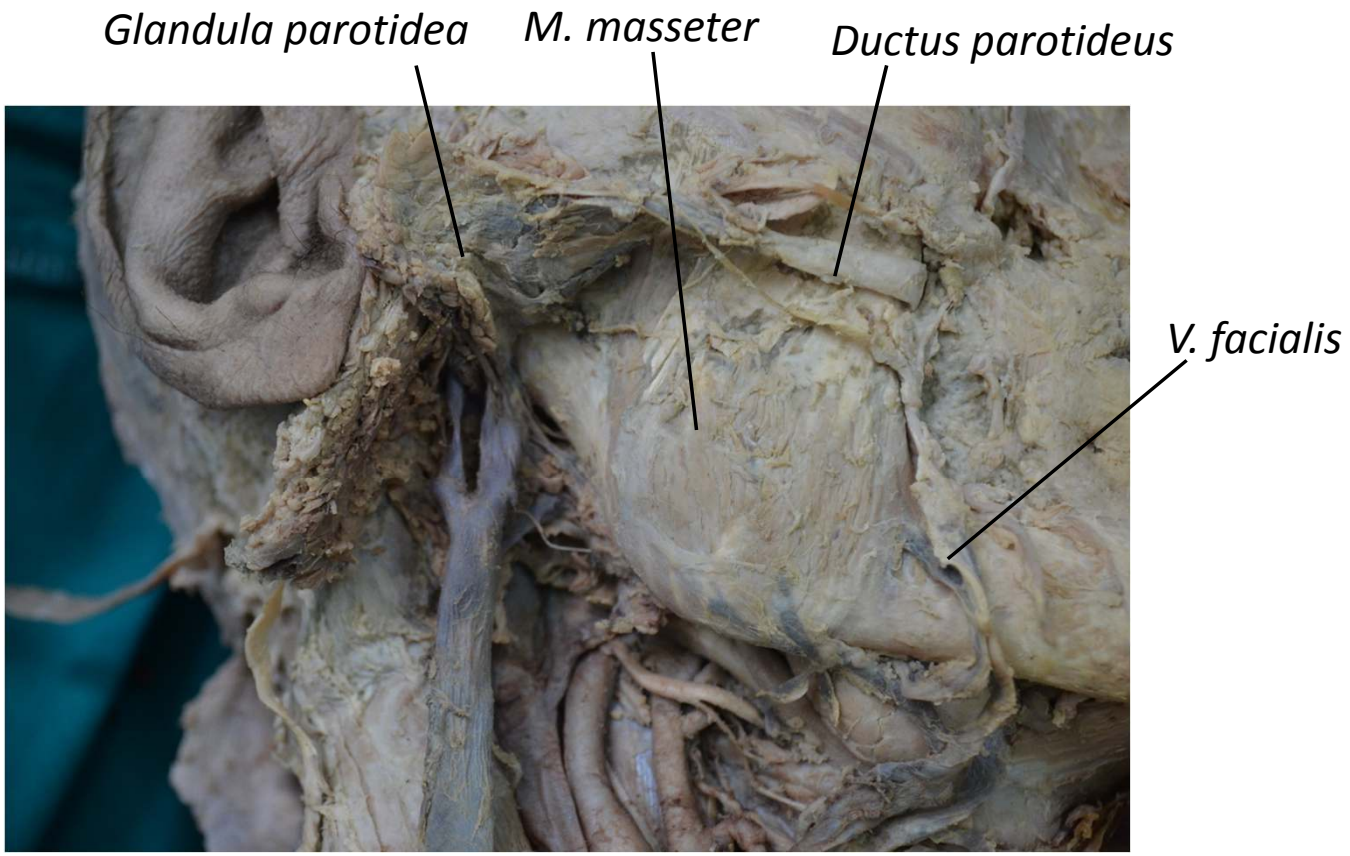
RAMUS MANDIBILA, FOSSA INFRATEMPORALIS'E ULAŞABİLMEK İÇİN KESİLEREK ÇIKARILDI.

ÇENE EKLEMİ YAPISINA KATILAN **CAPUT MANDIBULA**







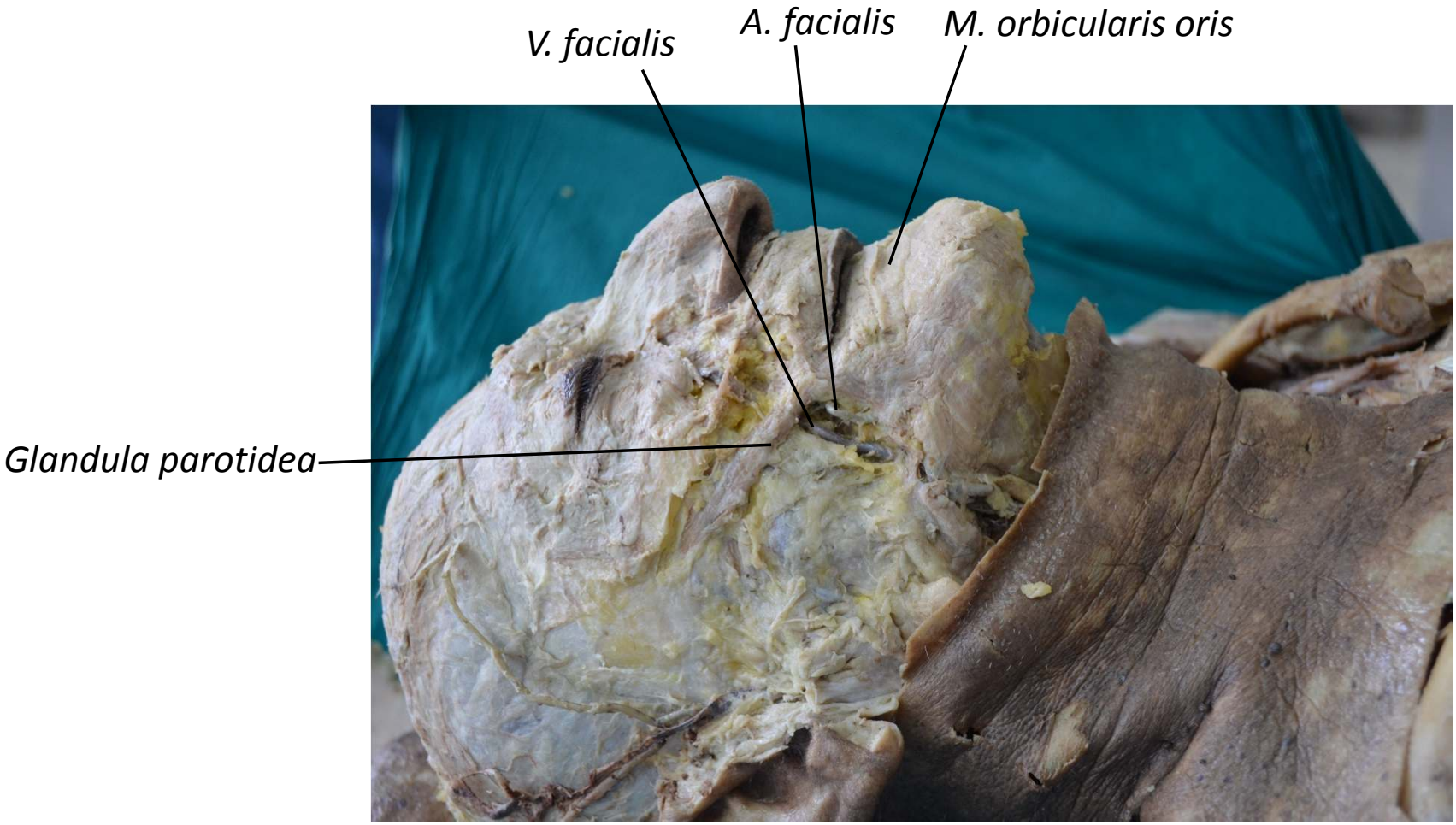

Glandula parotidea
M. masseter
Ductus parotideus
V. facialis

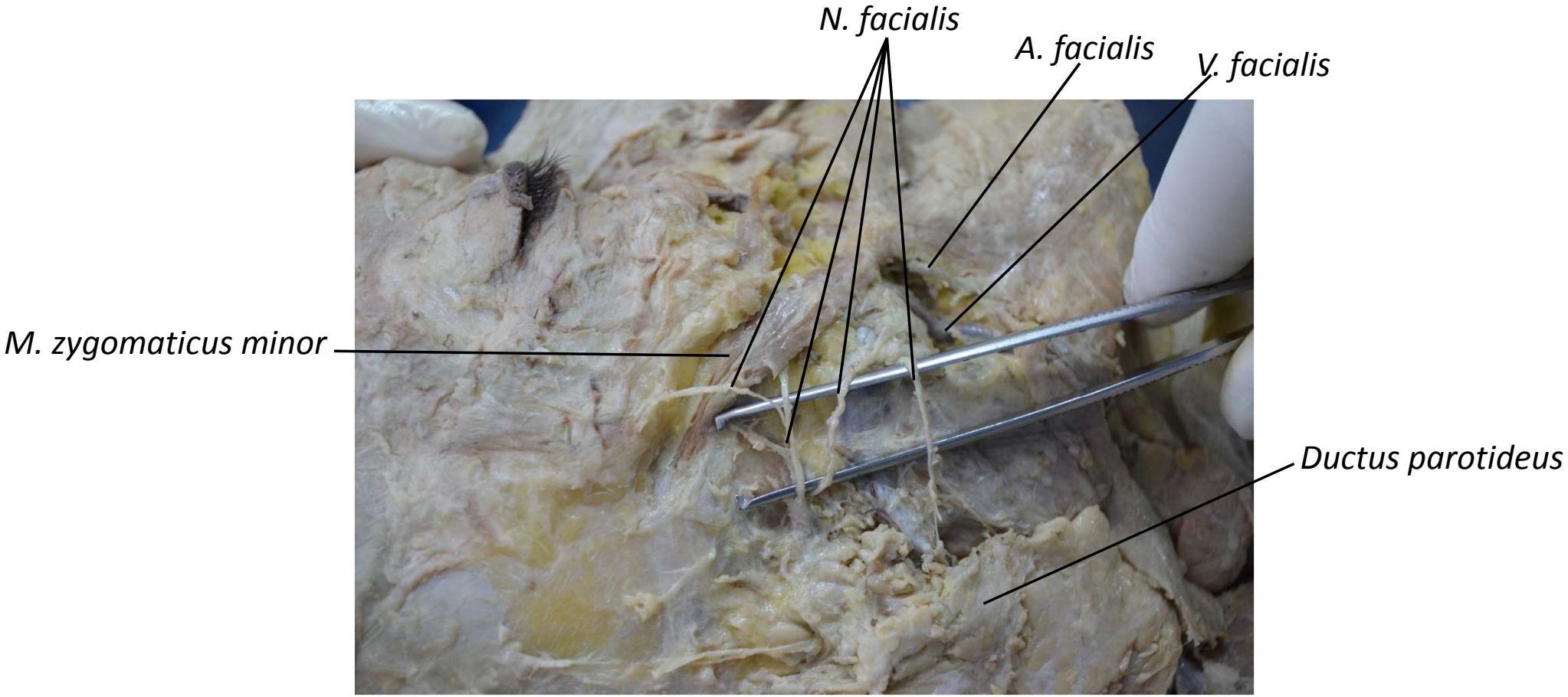
GLANDULA PAROTIDEA (PAROTİS BEZİ)

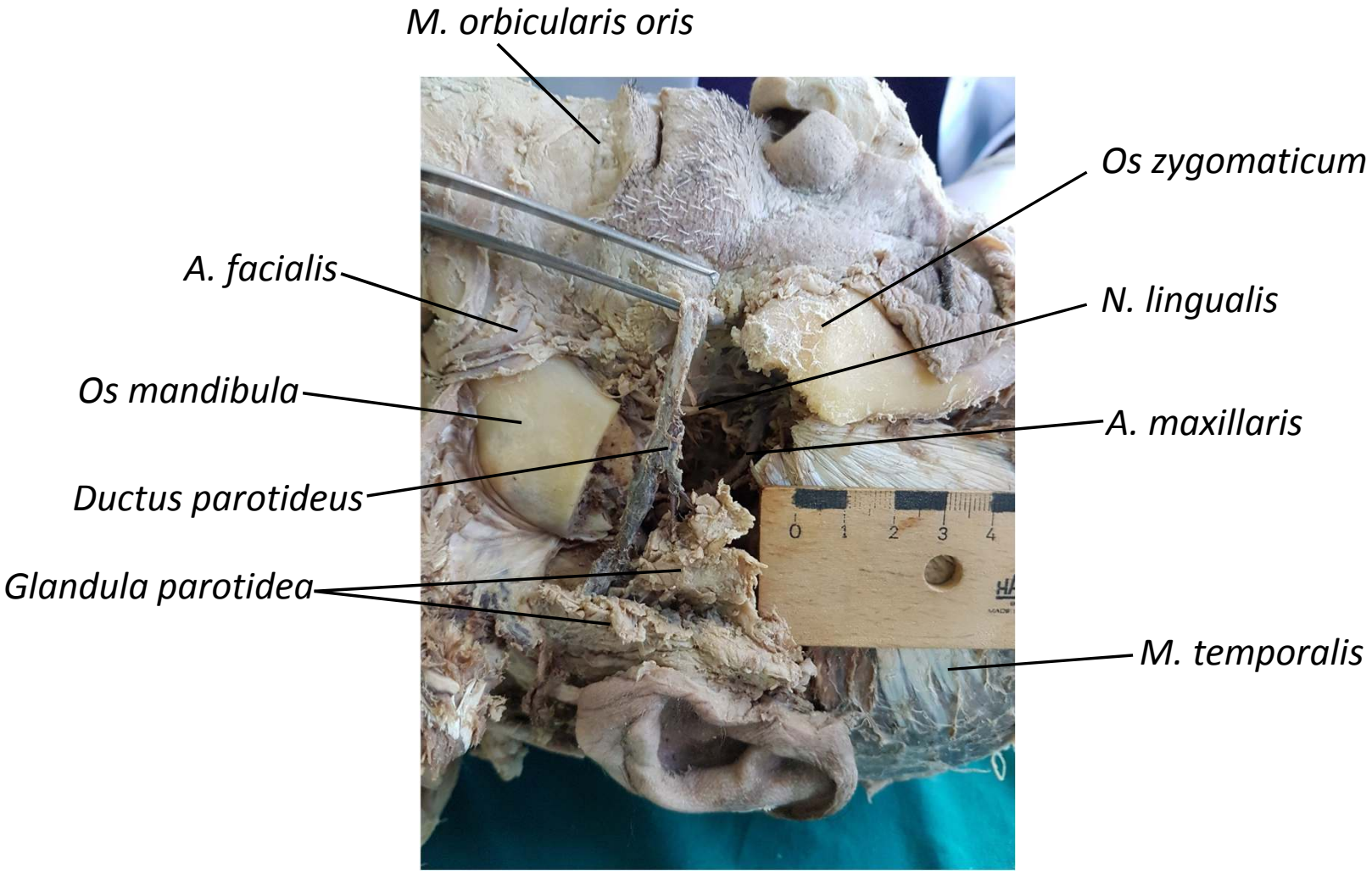


GLANDULA PAROTIDEA İÇERİSİNDE YER ALAN OLUŞUMLAR




V. facialis
A. facialis
M. orbicularis oris
Glandula parotidea


N. facialis
A. facialis
V. facialis
M. zygomaticus minor
Ductus parotideus


M. orbicularis oris
Os zygomaticum
A. facialis
N. lingualis
Os mandibula
A. maxillaris
Ductus parotideus
Glandula parotidea
M. temporalis

0
1
2
3
4

KONTROL LİSTESİ

Sinirler

N. trigeminalis dalları (cutaneous)

- ❒ N. supratrochlearis*
- ❒ N. supraorbitalis*
- ❒ N. zygomaticotemporalis*
- ❒ N. zygomaticofacialis*
- ❒ N. auriculotemporalis
- ❒ N. infratrochlear*
- ❒ N. infraorbital*

N. facialis dalları (motor)

- ❒ Ramus temporalis
- ❒ Ramus zygomaticus
- ❒ Ramus buccalis
- ❒ Ramus marginalis mandibulae
- ❒ Ramus cervicalis

- ❒ N. alveolaris inferior
- ❒ N. lingualis

Arterler

- ❒ A. carotis externa*
- ❒ A. temporalis superficialis
- ❒ A. maxillaris
- ❒ A. transversa faciei*
- ❒ A. facialis
- ❒ A. labialis superior*
- ❒ A. labialis inferior*
- ❒ A. angularis*
- ❒ A. supratrochlearis
- ❒ A. supraorbitalis

Venler

- ❒ V. supratrochlearis
- ❒ V. supraorbitalis
- ❒ V. facialis
- ❒ V. temporalis superficialis
- ❒ V. retromandibularis*

Kaslar

- ❒ M. occipitofrontalis*
  - ❒ Venter frontalis
  - ❒ Galea aponeurotica
  - ❒ Venter occipitalis
- ❒ M. procerus*
- ❒ M. orbicularis oculi
- ❒ M. orbicularis oris
- ❒ M. levator labii superioris*
- ❒ M. levator anguli oris*
- ❒ M. risorius*
- ❒ M. zygomaticus major/minor
- ❒ M. buccinator*
- ❒ M. depressor anguli oris
- ❒ M. depressor labii inferioris
- ❒ M. mentalis
- ❒ M. platysma
- ❒ M. temporalis
- ❒ M. masseter

Kemikler

- ❒ Os frontale
- ❒ Os zygomaticum
- ❒ Os temporale
- ❒ Os maxilla
- ❒ Os mandibula
  - ❒ Caput mandıbula

Bezler

- ❒ Glandula parotidea
- ❒ Ductus parotideus (Stensen kanalı)

*** Mevcut kadavralarda görülmeyebilir.**