TOPOGRAFİK ANATOMİ ENTEGRE DERS KURULU

Üst Ekstremite Ön Yüz Oluşumları

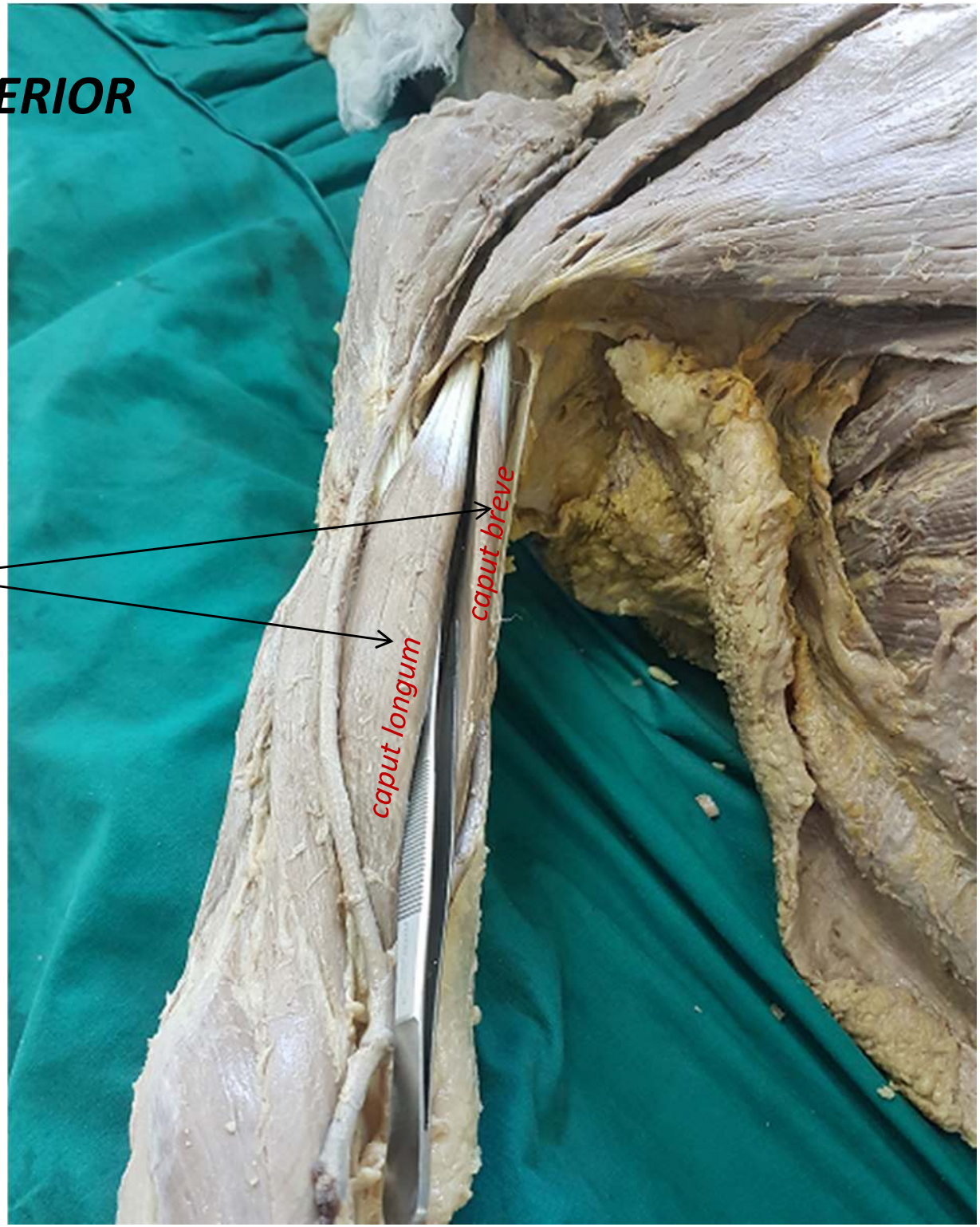
Uludağ Üniversitesi Tıp Fakültesi
Anatomi Anabilim Dalı

**Tüm hakları Uludağ Üniversitesi Tıp Fakültesi Anatomi AD'na aittir.
Kopyalanamaz. Çoğaltılamaz. İnternet ortamında paylaşılması kesinlikle yasaktır.**

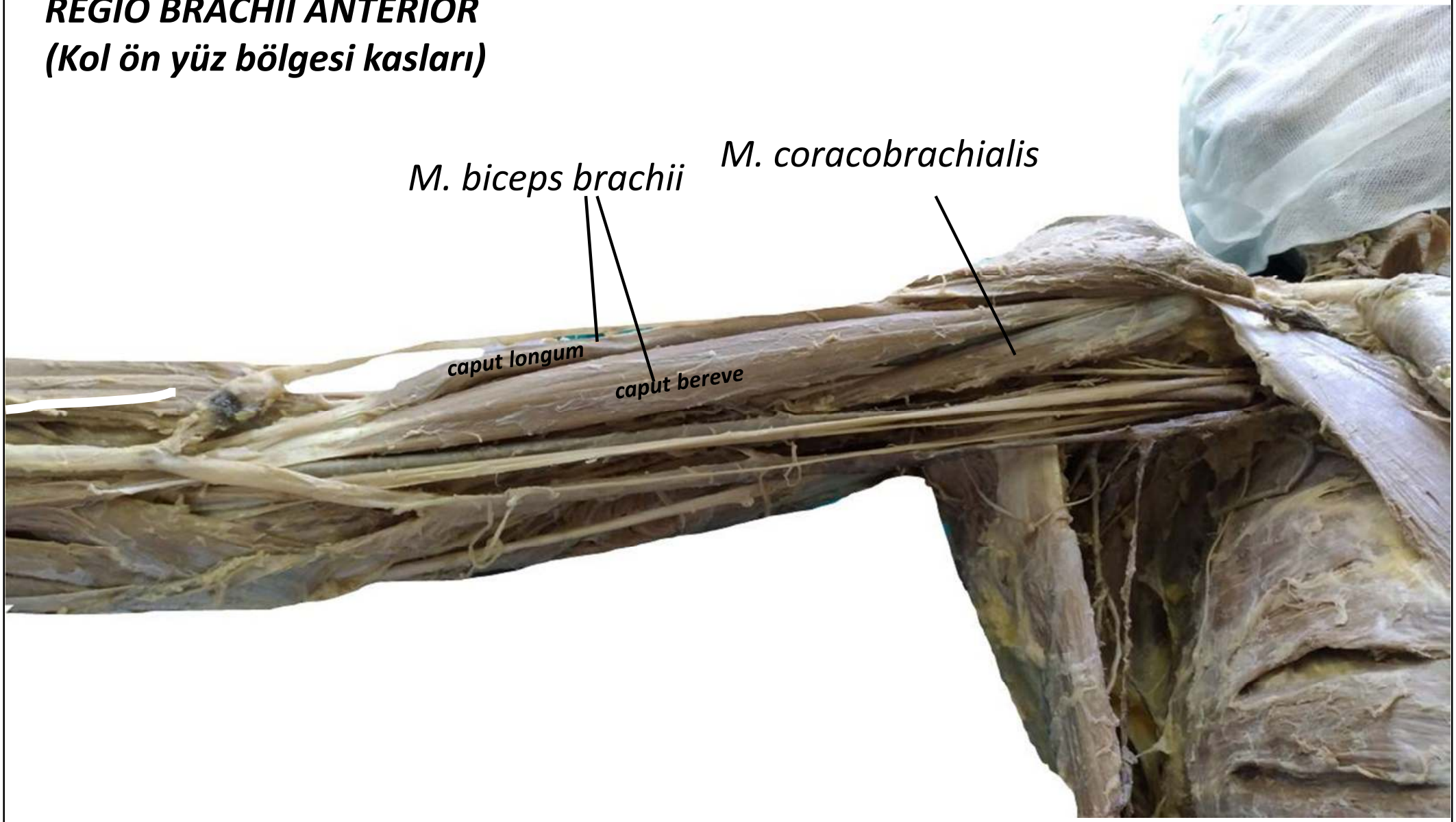
ÜST EKSTREMİTE ÖN YÜZ



REGIO BRACHII ANTERIOR
KASLARI



REGIO BRACHII ANTERIOR
(Kol ön yüz bölgesi kasları)





M. coracobrachialis

M. biceps brachii

caput breve

M. biceps brachii

caput longum

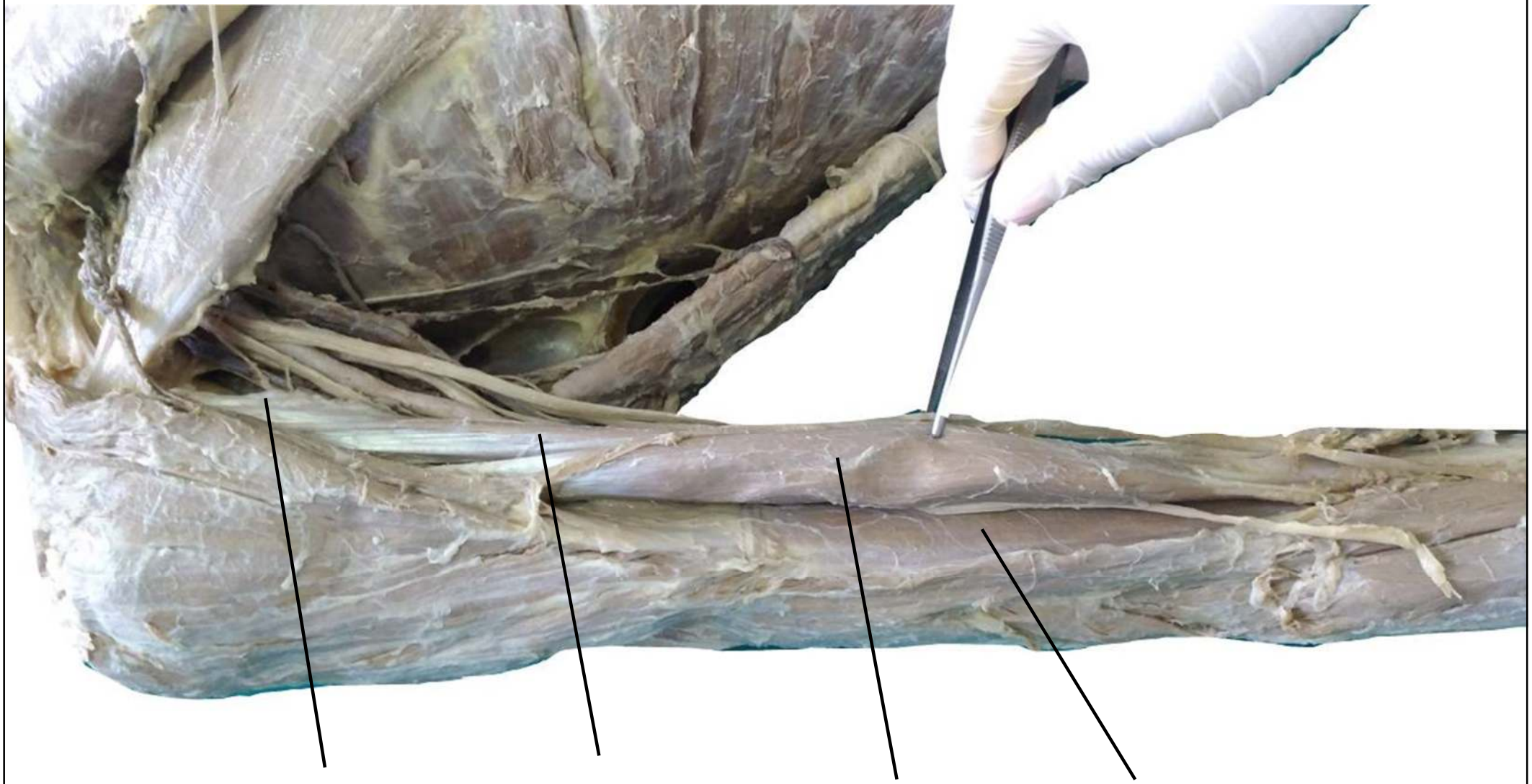
M. biceps brachii

caput breve

Tendo musculi bicipitis brachii

m. pectoralis minor

m. serratus anterior

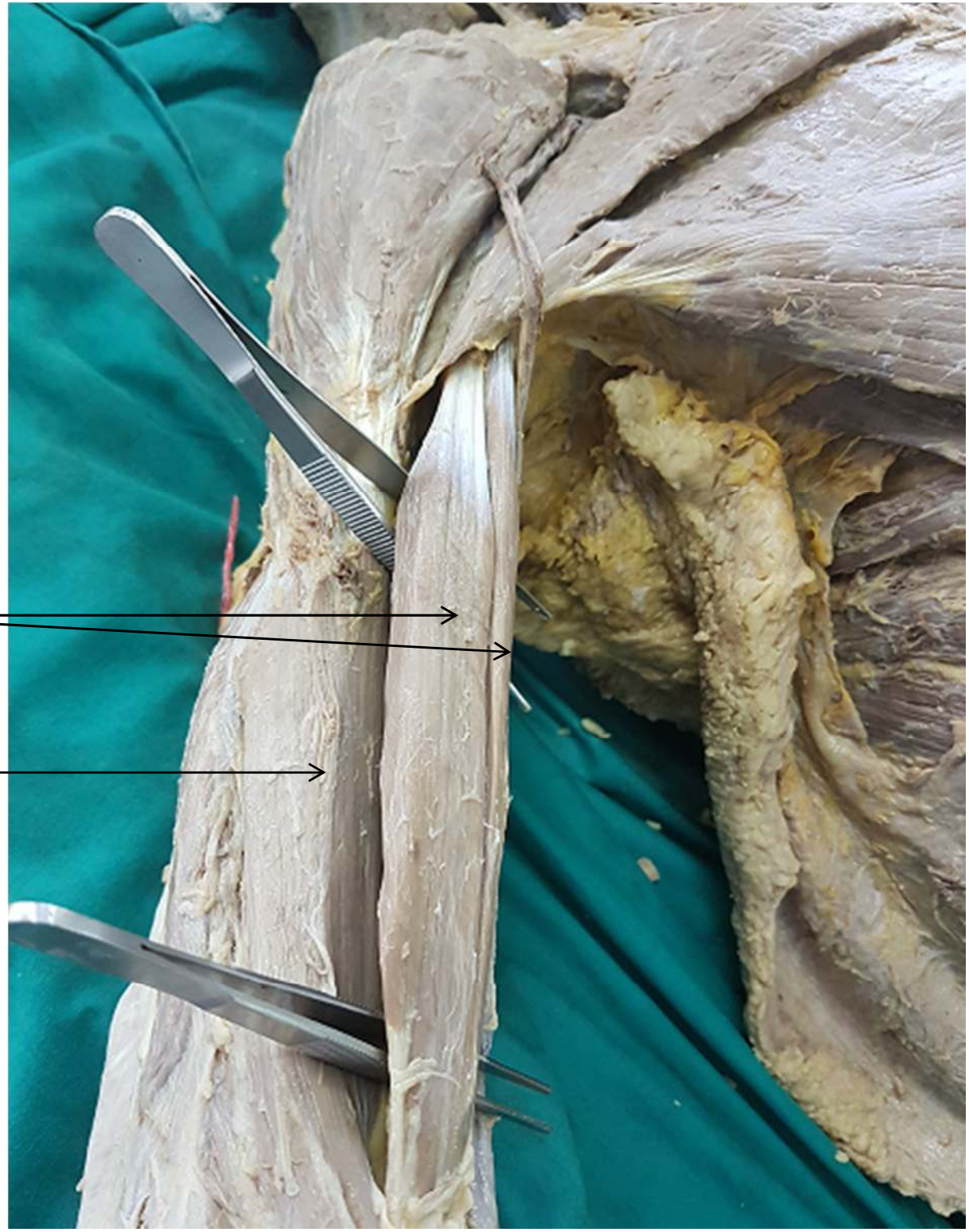


*M. **coraco**brachialis*

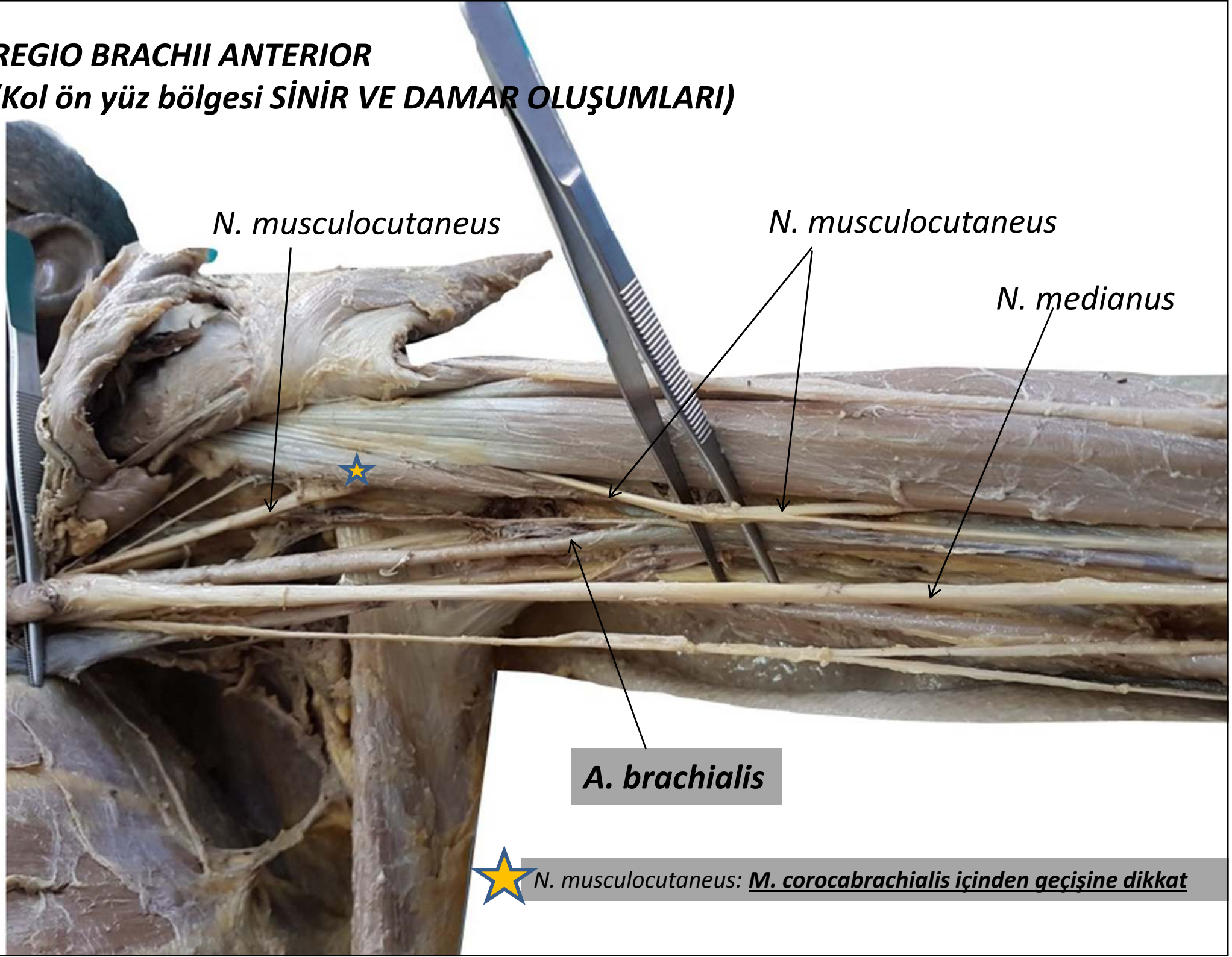
M. biceps brachii ***caput breve***

M. biceps brachii ***caput longum***

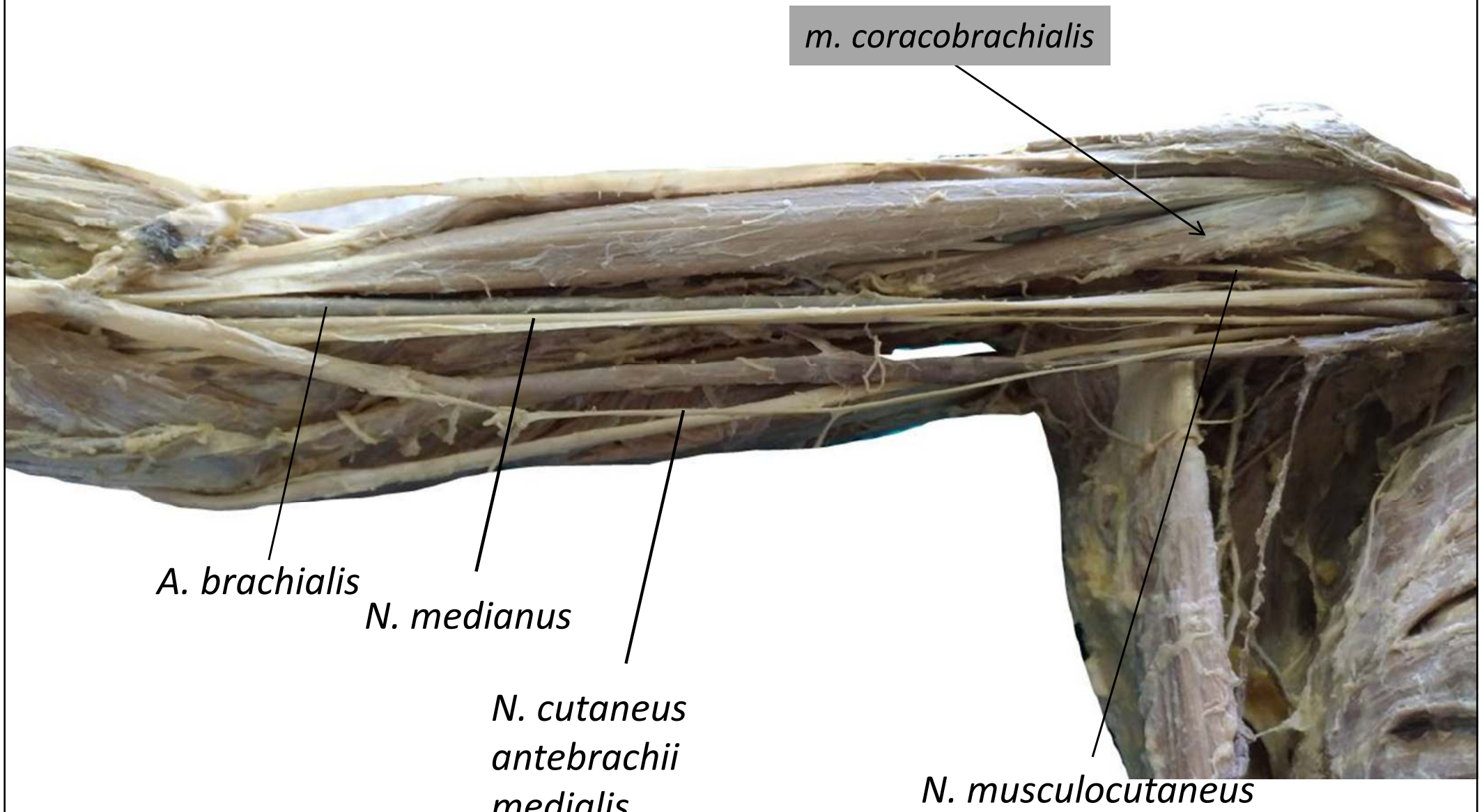
M. brachialis ***(m. biceps brachii altında yerleşir)***

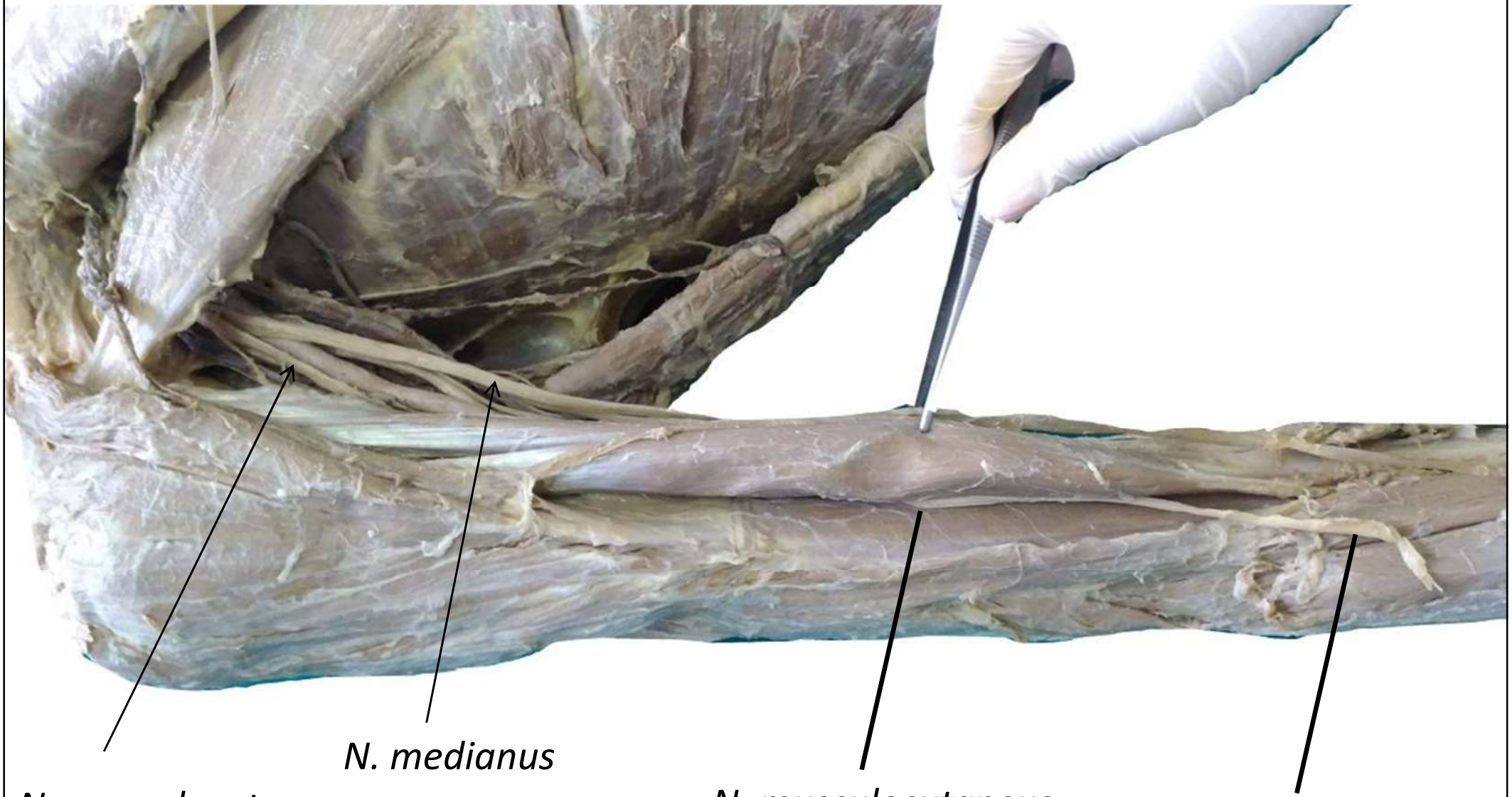

M. biceps brachii
M. brachialis
(m. biceps brachii altında)

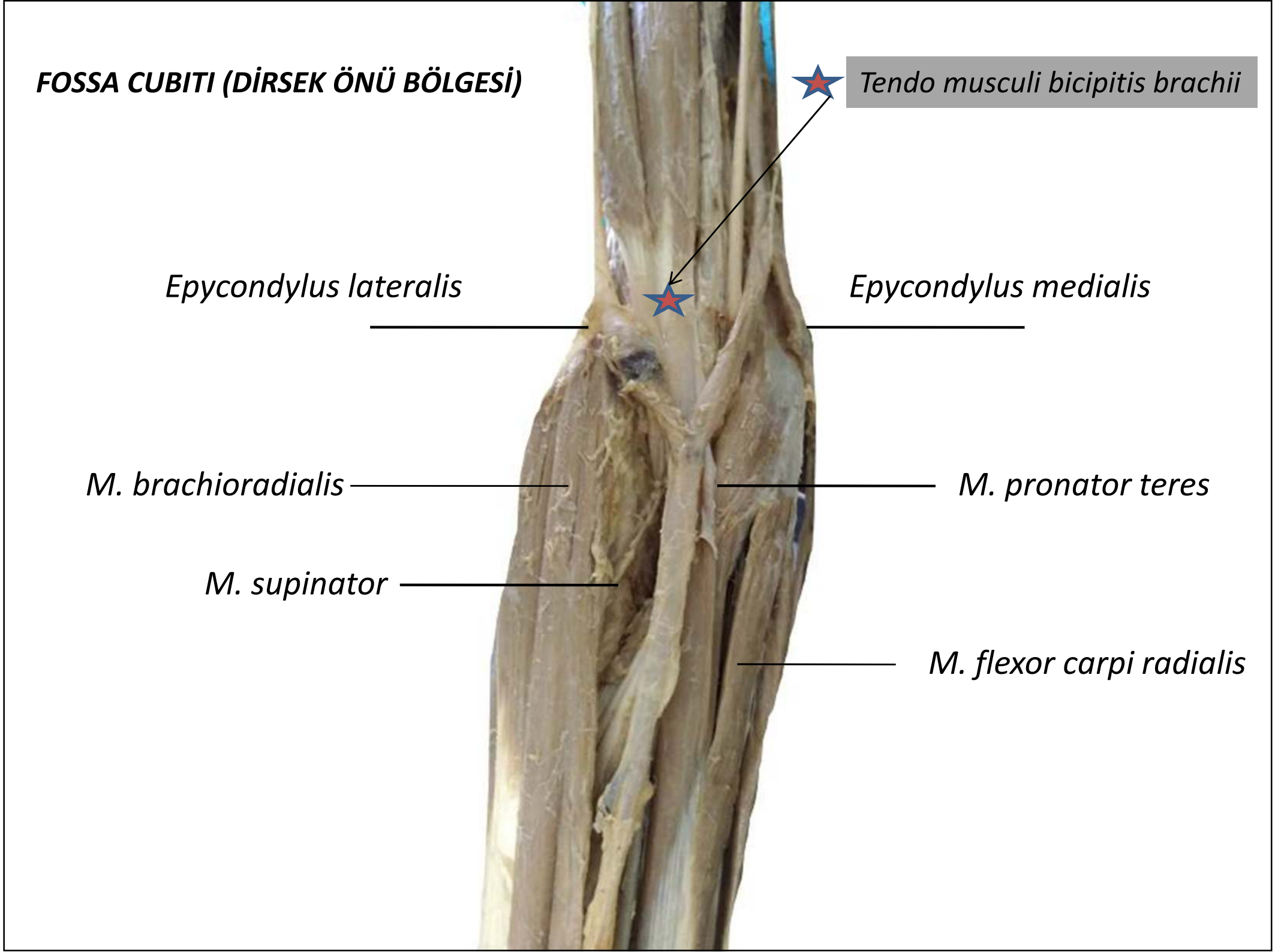
REGIO BRACHII ANTERIOR
(Kol ön yüz bölgesi SİNİR VE DAMAR OLUŞUMLARI)


N. musculocutaneus: ***M. corocabrachialis içinden geçişine dikkat***


m. coracobrachialis
A. brachialis
N. medianus
N. cutaneus antebrachii medialis
N. musculocutaneus

N. musculocutaneus
N. medianus
N. musculocutaneus
N. cutaneus
antebrachii lateralis

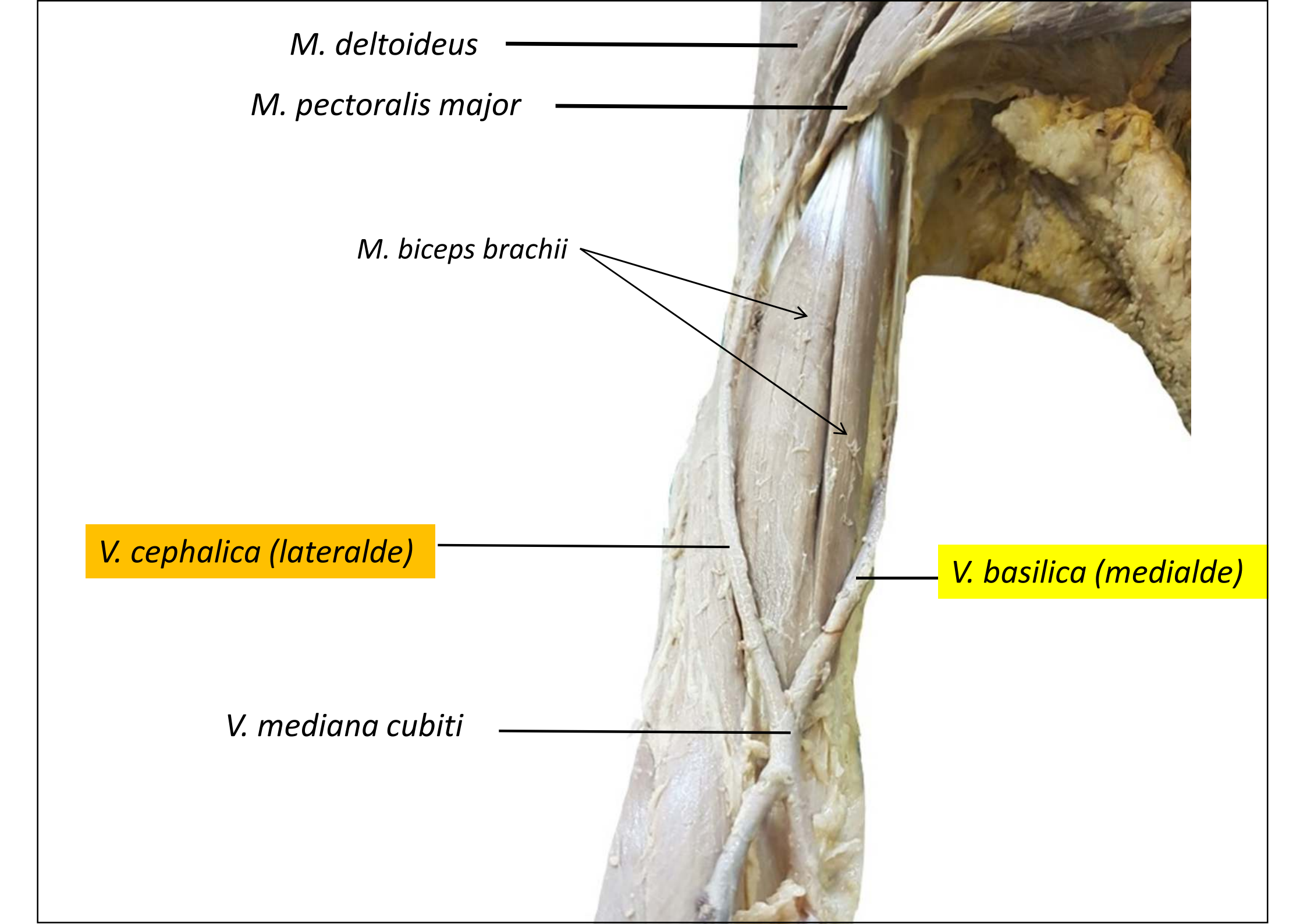

FOSSA CUBITI (DİRSEK ÖNÜ BÖLGESİ)
Tendo musculi bicipitis brachii
Epycondylus lateralis
Epycondylus medialis
M. brachioradialis
M. pronator teres
M. supinator
M. flexor carpi radialis



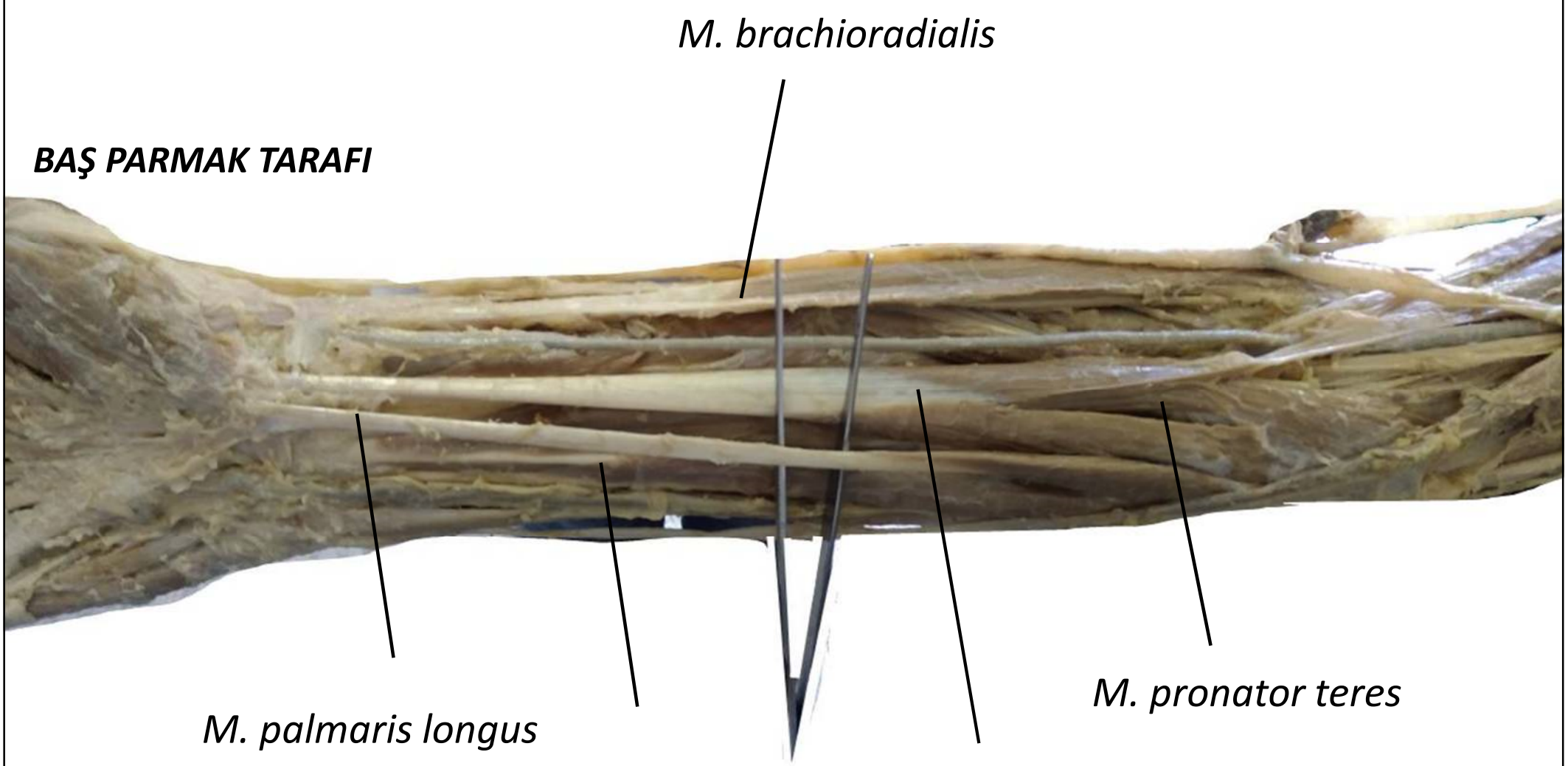
Regio cubiti anterior

CİLT ALTI YERLEŞİMLİ YÜZEYSEL VENLER




M. deltoideus
M. pectoralis major
M. biceps brachii
V. cephalica (lateralde)
V. basilica (medialde)
V. mediana cubiti

REGIO ANTEBRACHII ANTERIOR



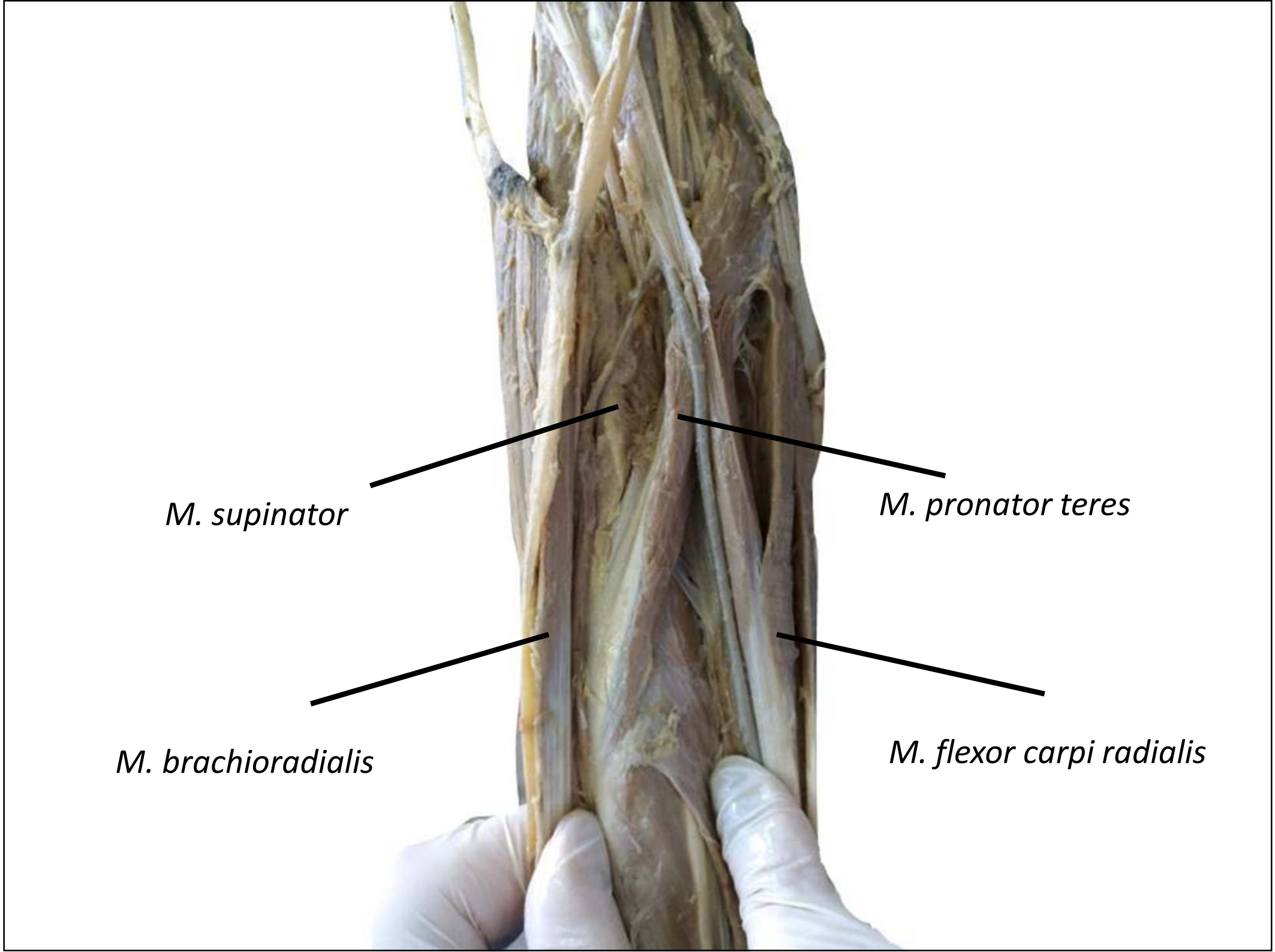


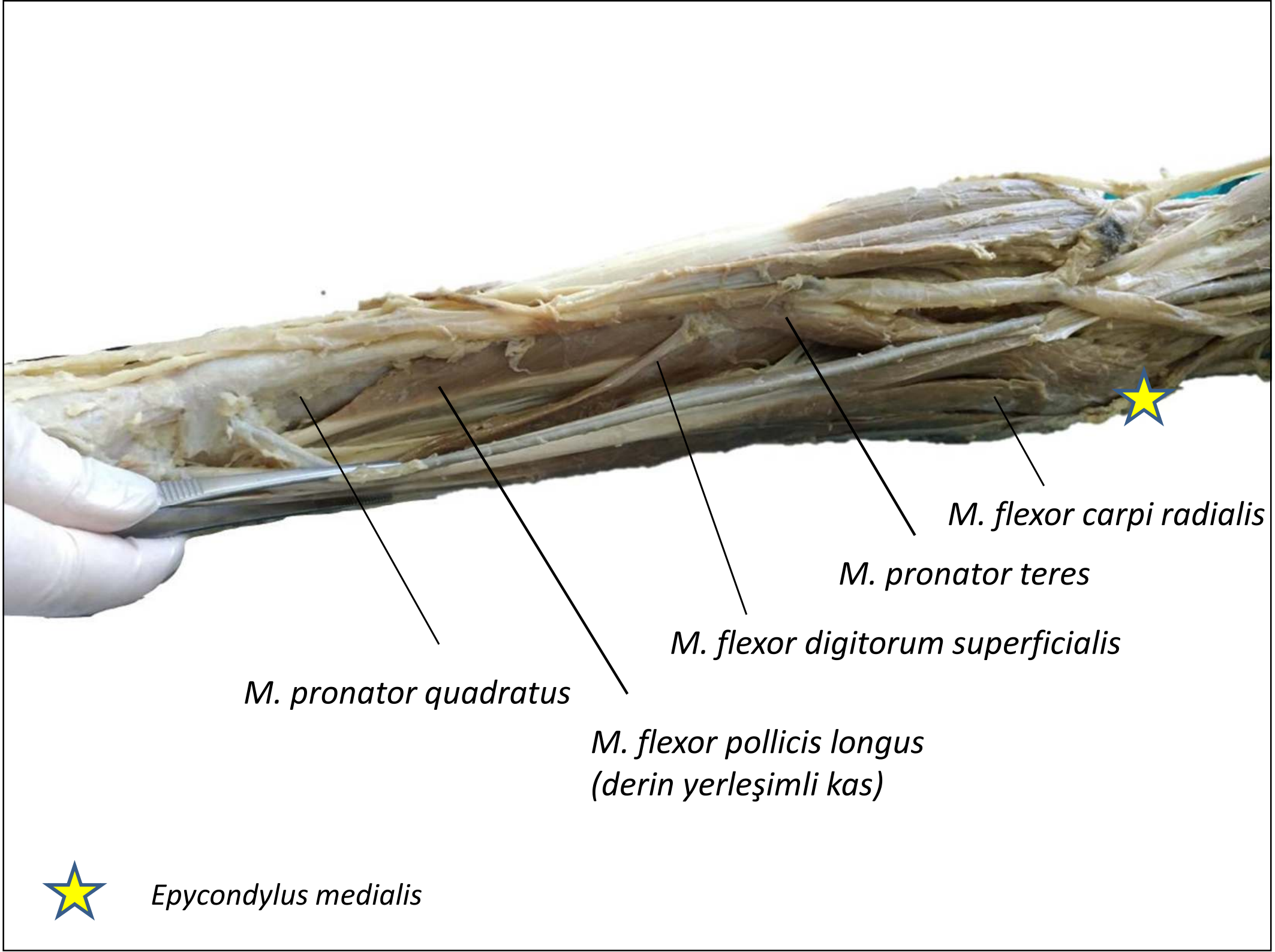


1: M. pronator teres
2: M. flexor carpi radialis
3: M. palmaris longus
4. M. flexor carpi ulnaris

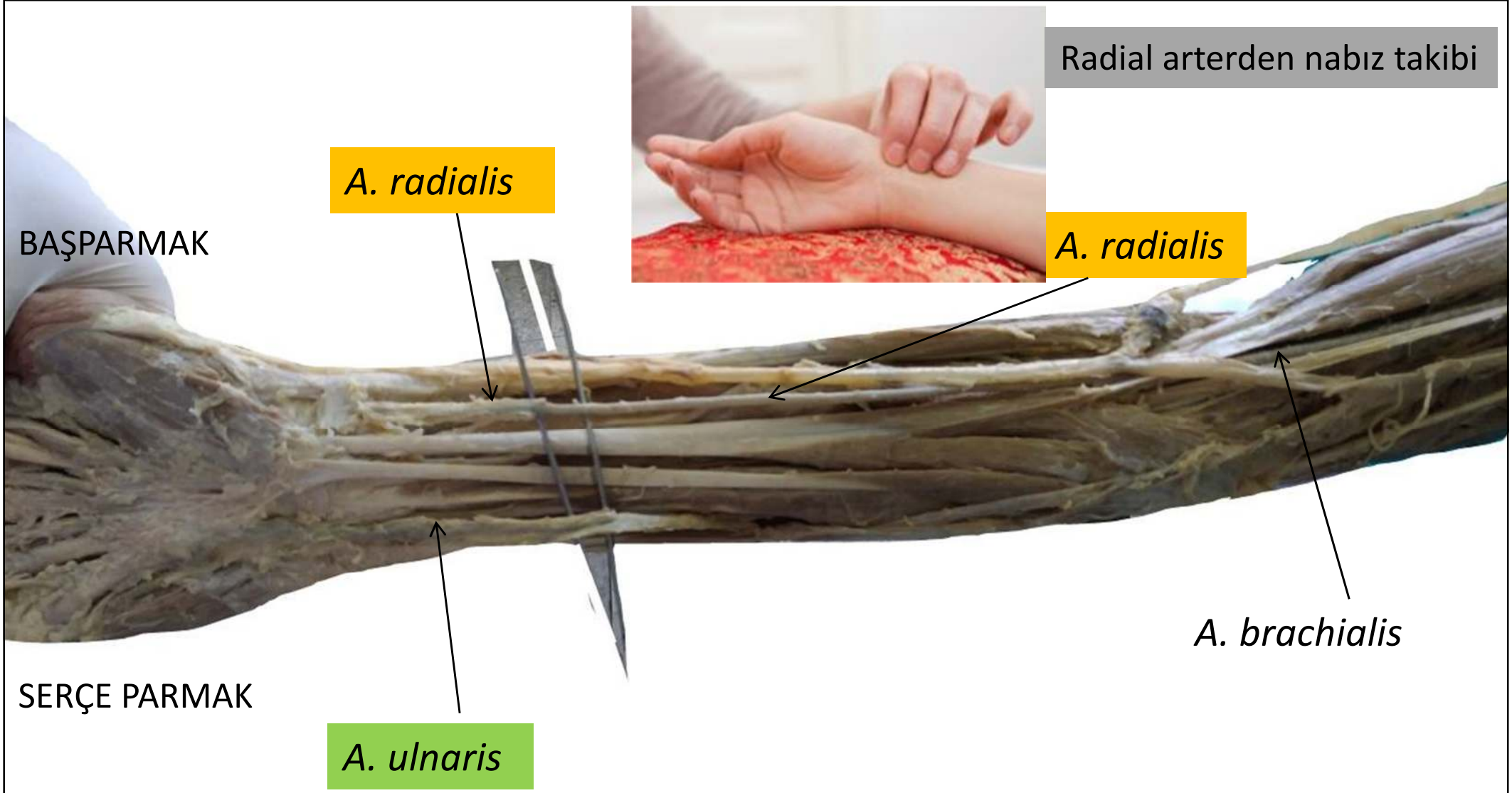
Radial-
başparmak
tarafı

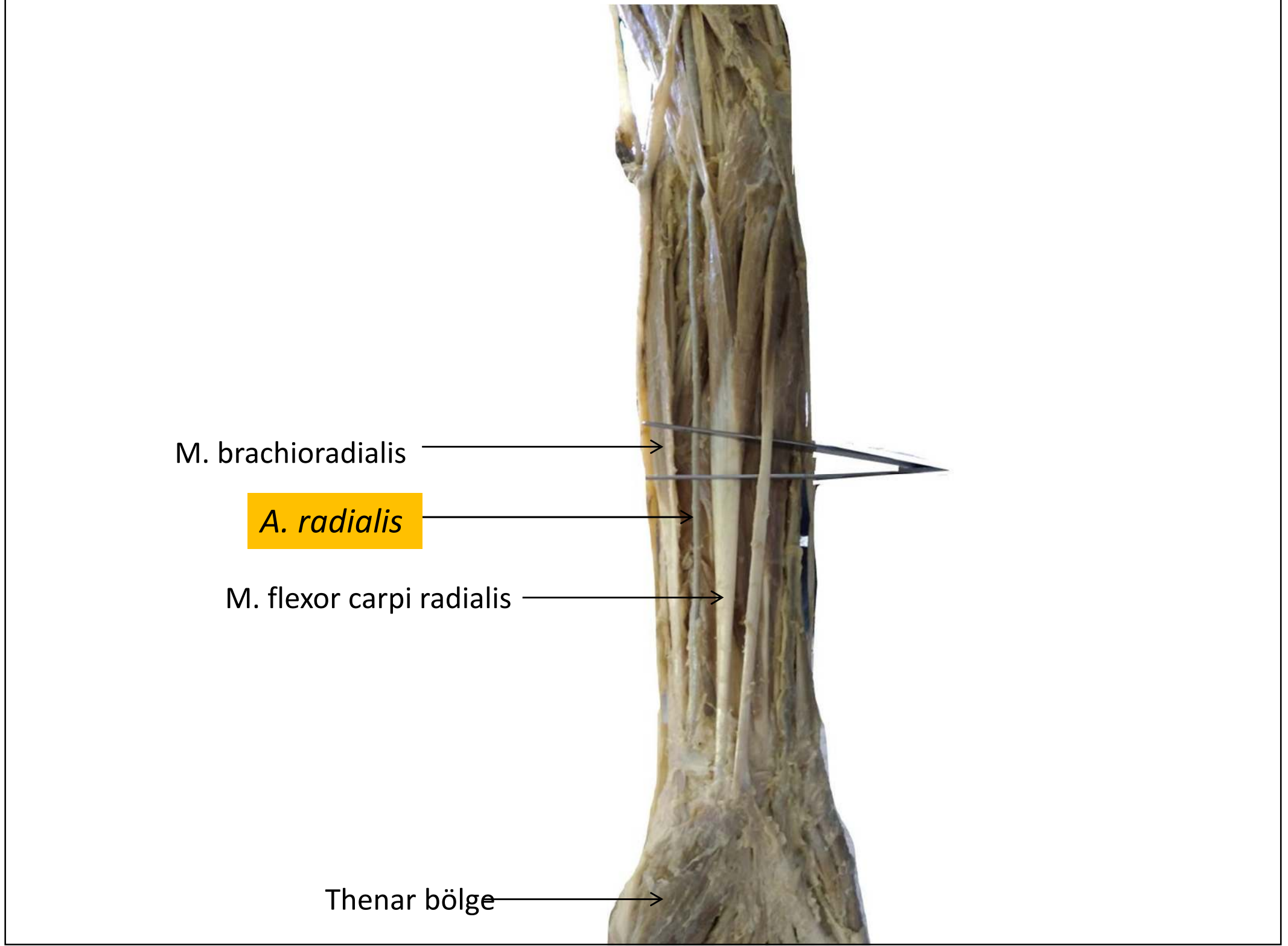
Avuç içi=palma manus

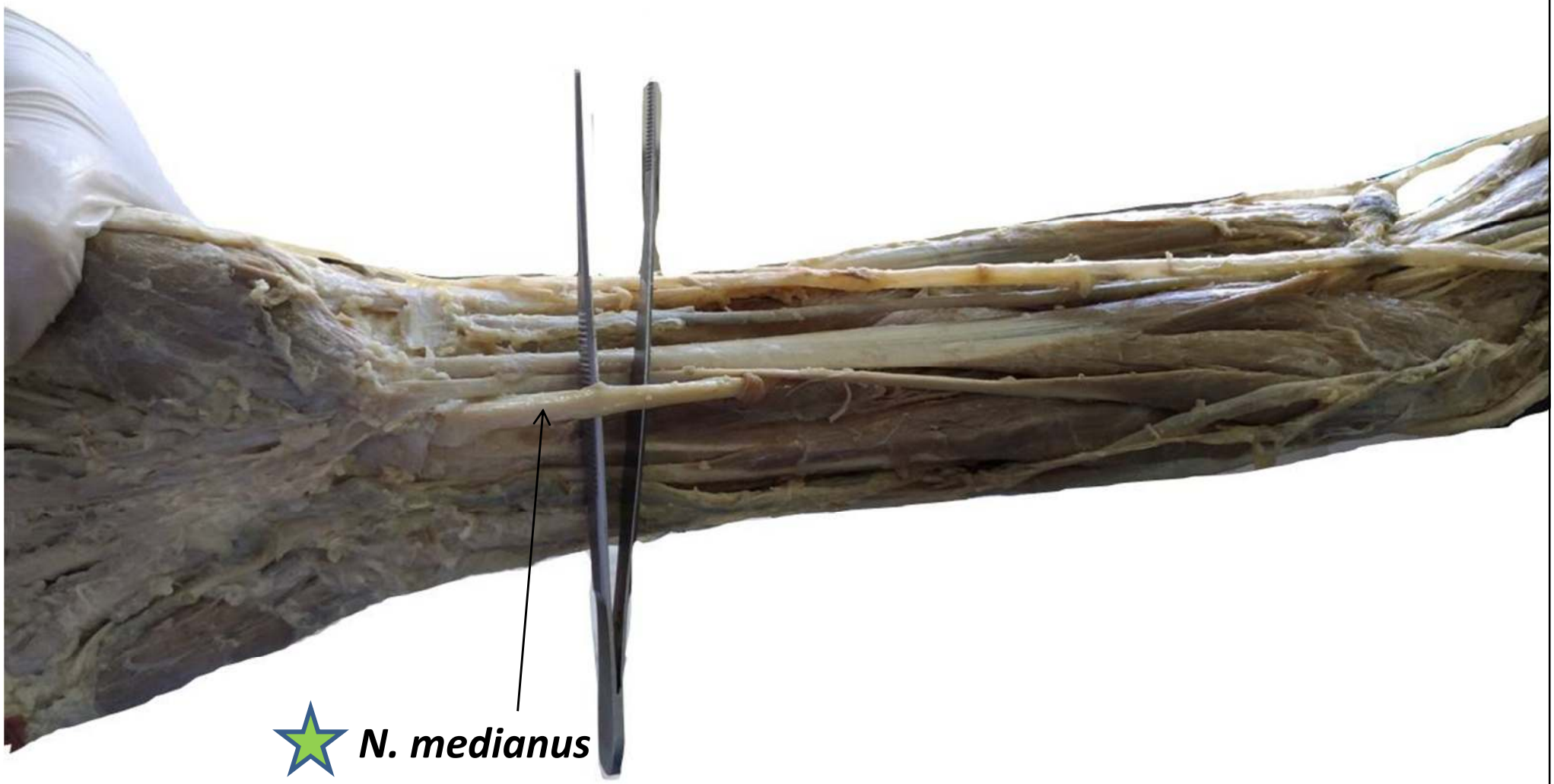

M. supinator
M. pronator teres
M. brachioradialis
M. flexor carpi radialis


M. flexor carpi radialis
M. pronator teres
M. flexor digitorum superficialis
M. pronator quadratus
M. flexor pollicis longus
(derin yerleşimli kas)
Epycondylus medialis


Olecranon
N. ulnaris
N. ulnaris


Radial arterden nabız takibi
A. radialis
A. radialis
BAŞPARMAK
A. brachialis
SERÇE PARMAK
A. ulnaris

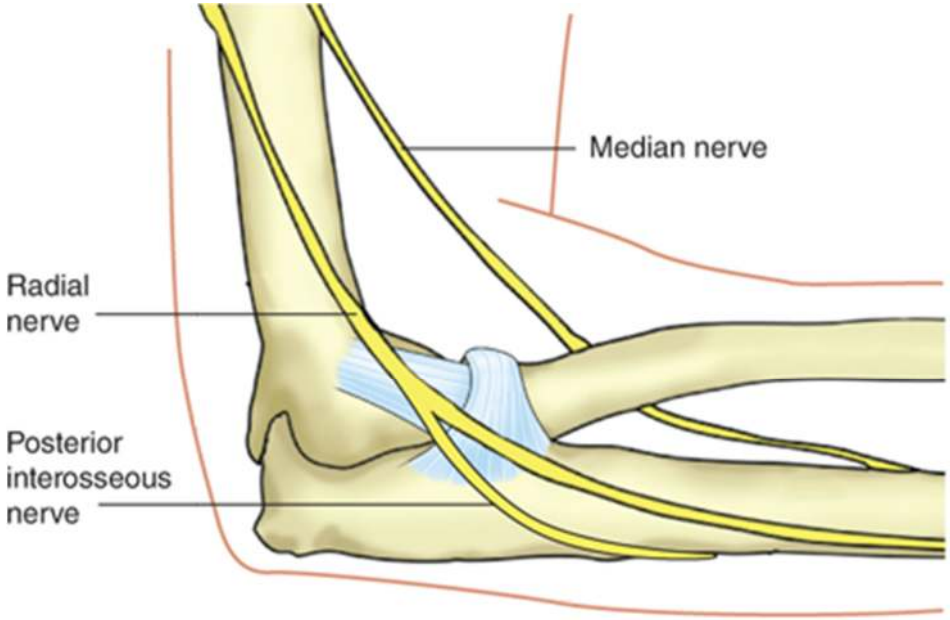

M. brachioradialis
A. radialis
M. flexor carpi radialis
Thenar bölge

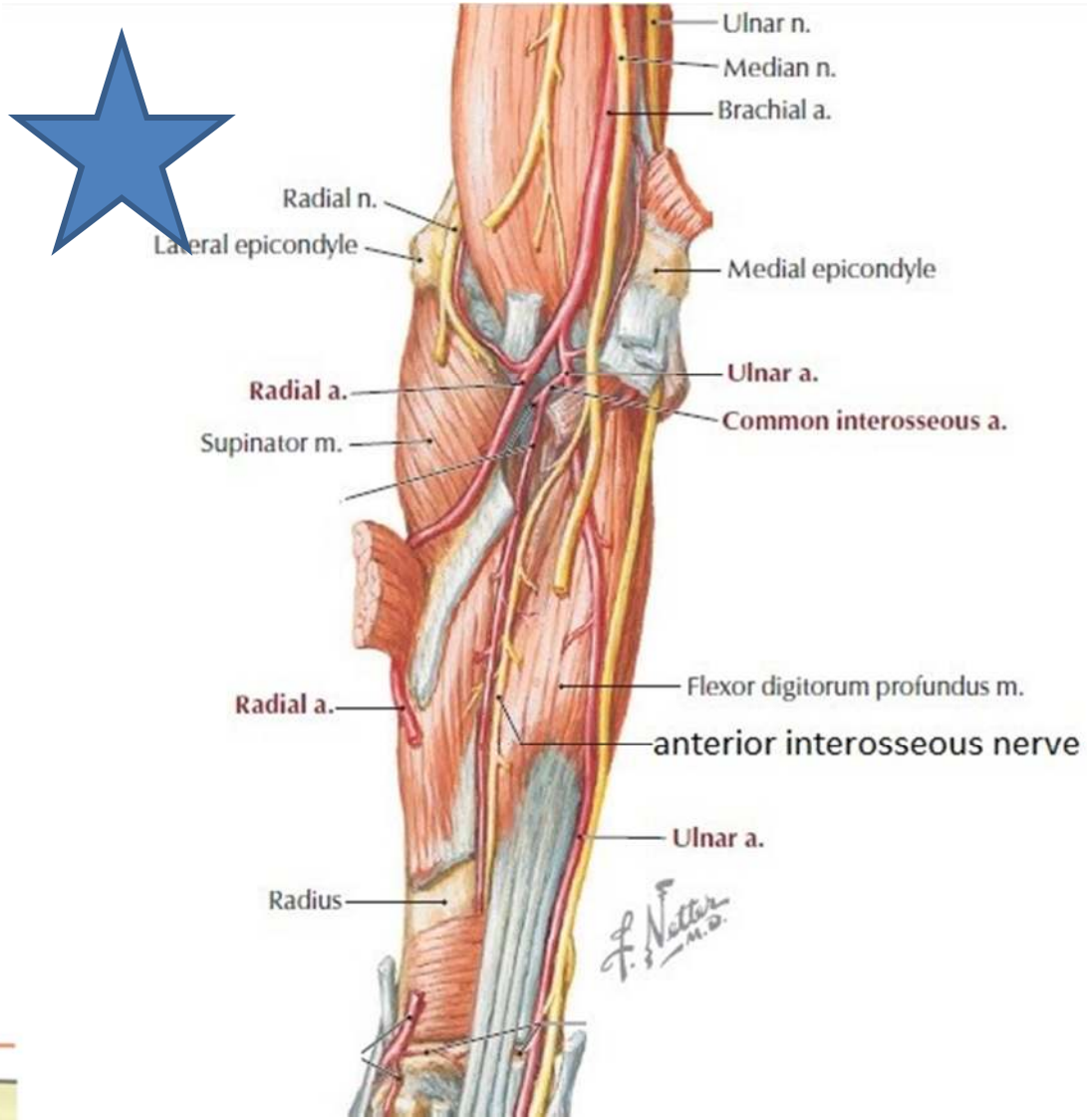


Retinaculum flexorum'un altından geçer. Karpal tünelde sıkışabilen sinir.

N. interosseos antebrachii anterior
(n. medialis'in dalıdır)
(modelden bakın)

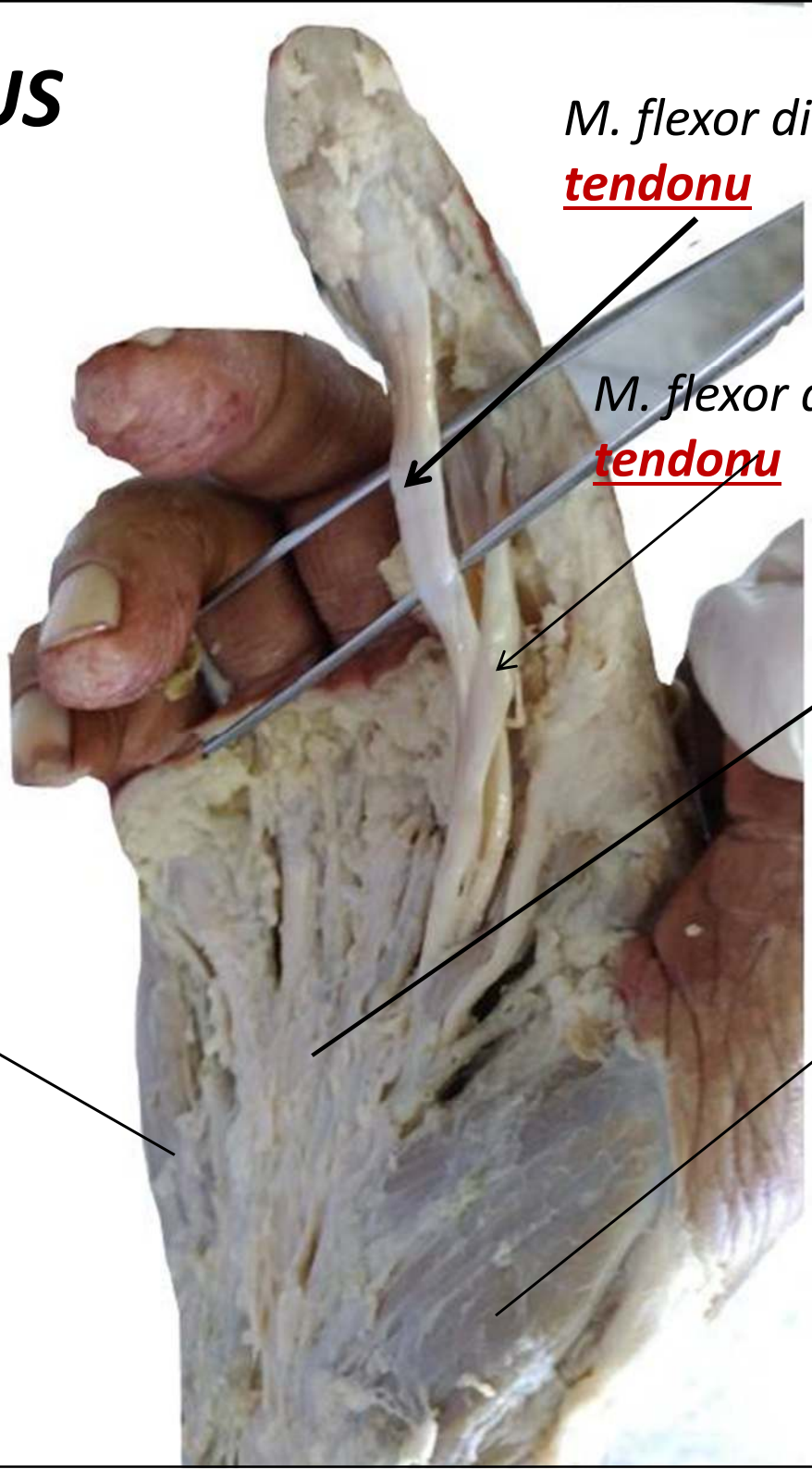
N. interosseos antebrachii posterior
(n. radialis'in dalıdır)
(modelden bakın)





Source: J.E. Tintinalli, J.S. Stapczynski, O.J. Ma, D.M. Yealy, G.D. Meckler, D.M. Cline: Tintinalli's Emergency Medicine: A Comprehensive Study Guide, 8th Edition
www.accessmedicine.com
Copyright © McGraw-Hill Education. All rights reserved.

PALMA MANUS



*M. flexor digitorum **profundus tendonu***

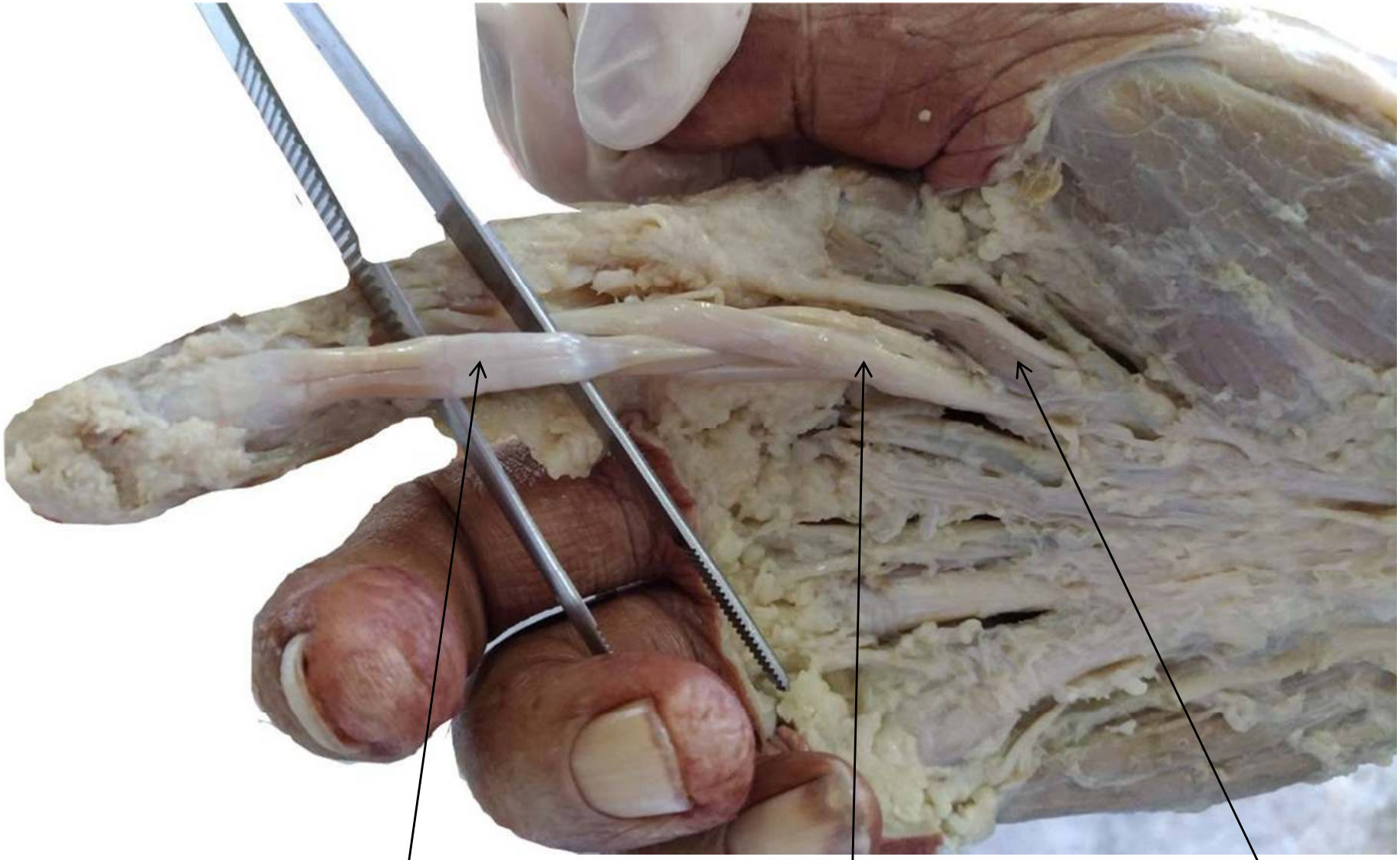
*M. flexor digitorum **superficialis tendonu***

Aponeurosis palmaris

Hypothenar Bölge Kasları

Thenar Bölge Kasları

PALMA MANUS



Mm. lumbricales

*M. flexor digitorum **profundus***

*M. flexor digitorum **superficialis***

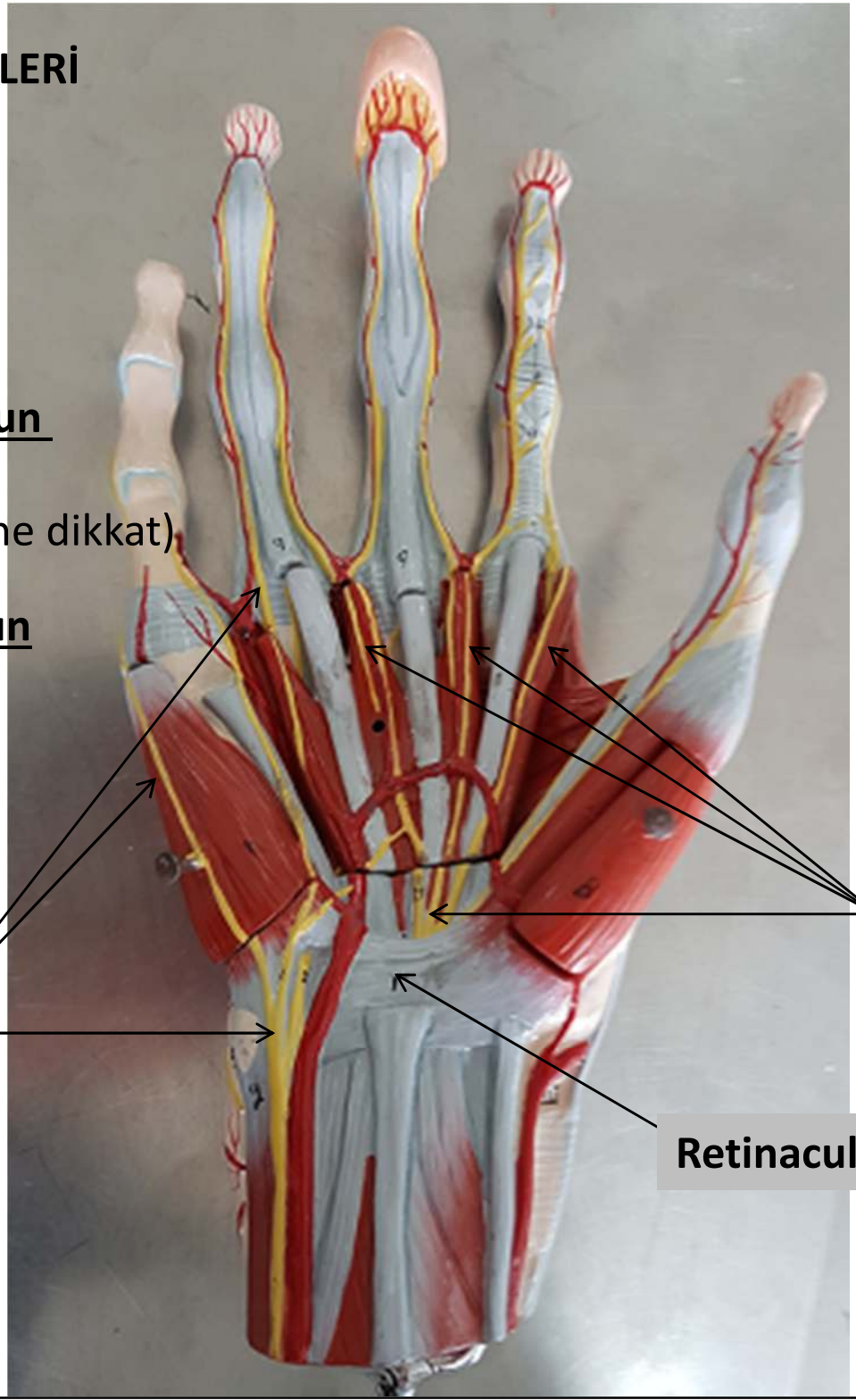
PALMA MANUS'UN PERİFERİK SİNİRLERİ

MUTLAKA BİLİN
ASLA UNUTMAYIN ☺

N. medianus **<u>retinaculum fleksorumun altından geçerek</u>** el ayasına (palma manus) ulaşır (derinden seyrine dikkat)

N. ulnaris ise **<u>retinaculum flexorum'un yüzeyelinden (üzerinden)</u>** geçerek el ayasına ulaşır

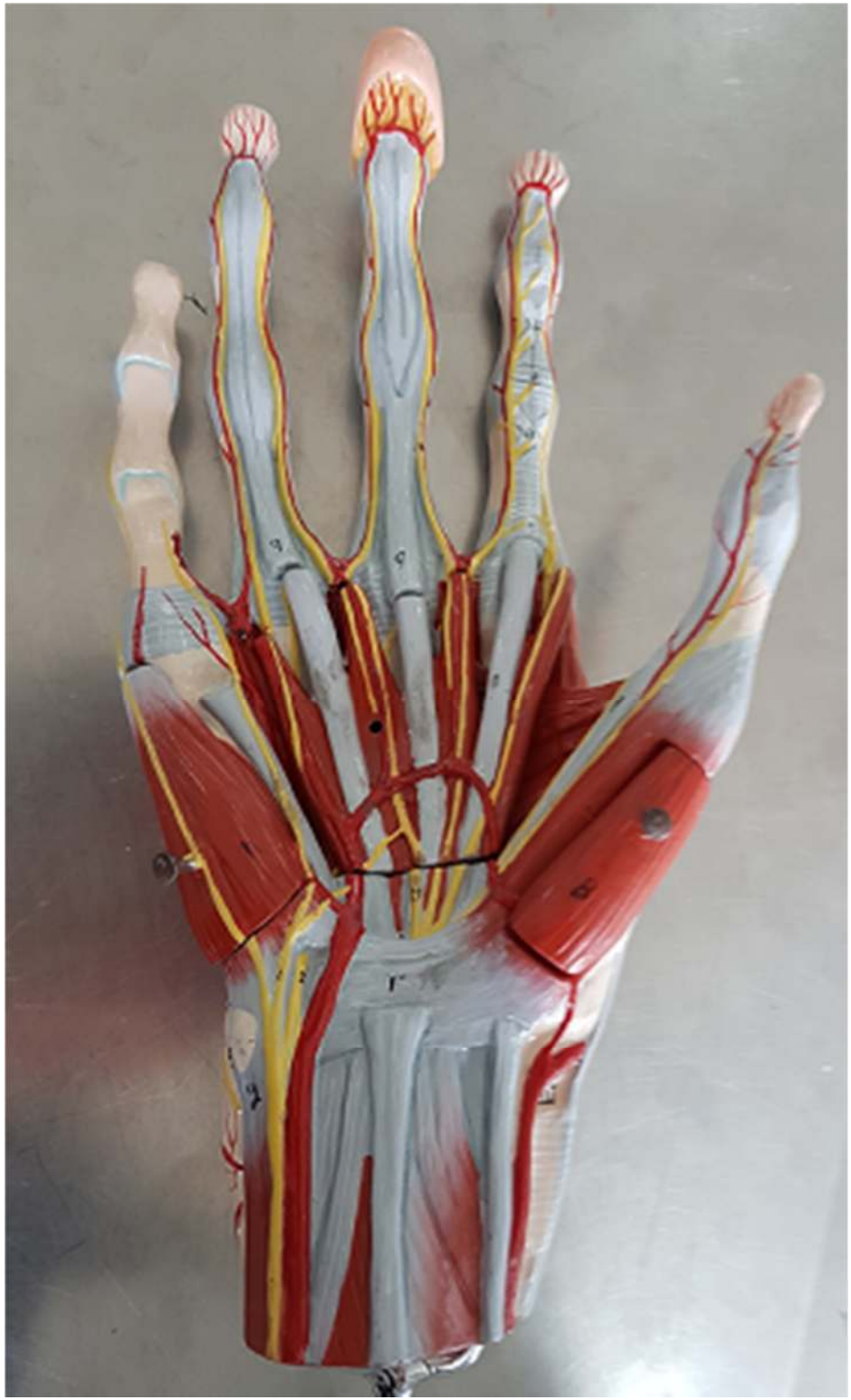
3,5:N. medianus
1,5: N. ulnaris



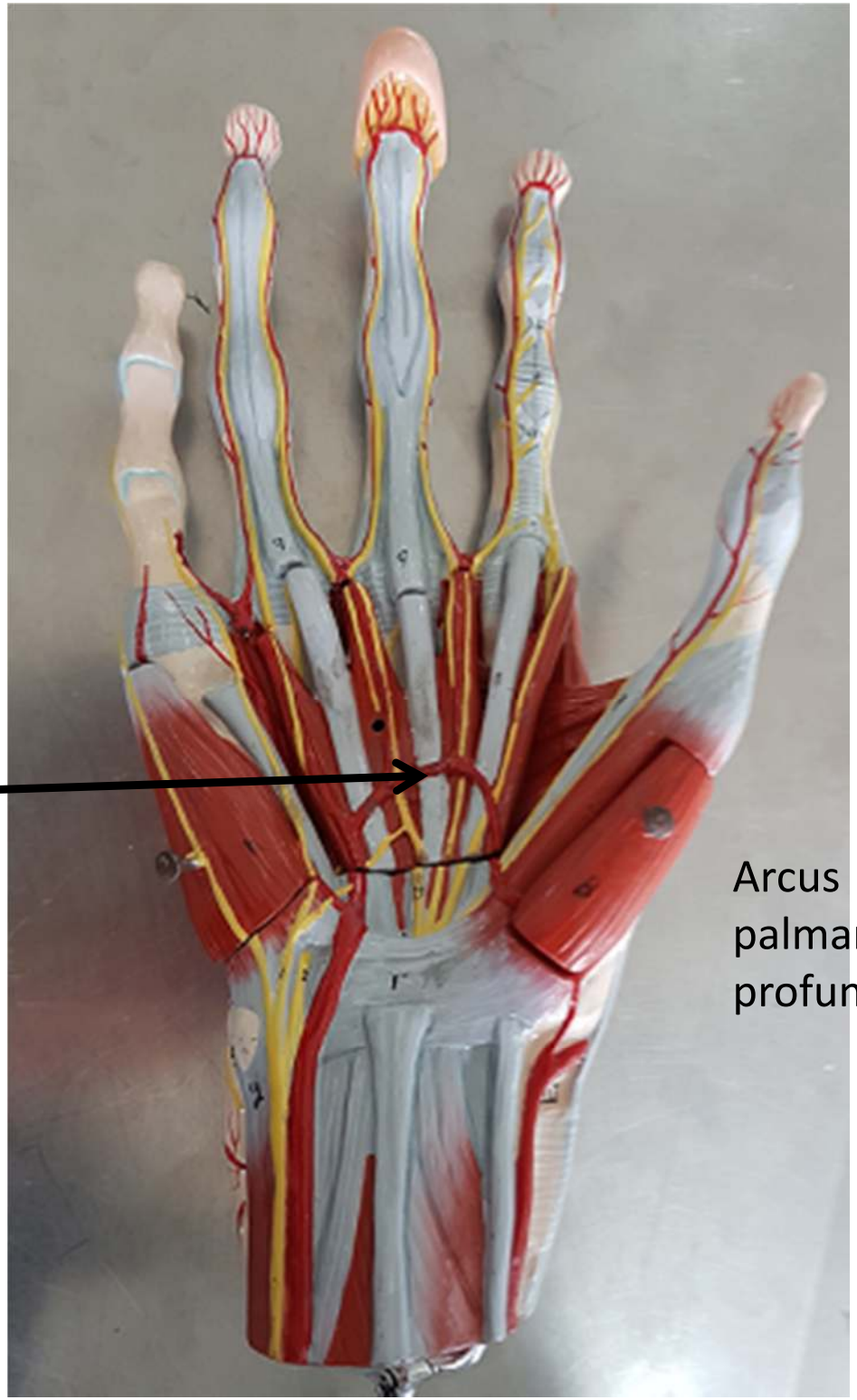


Bu görsel internetten alınmıştır

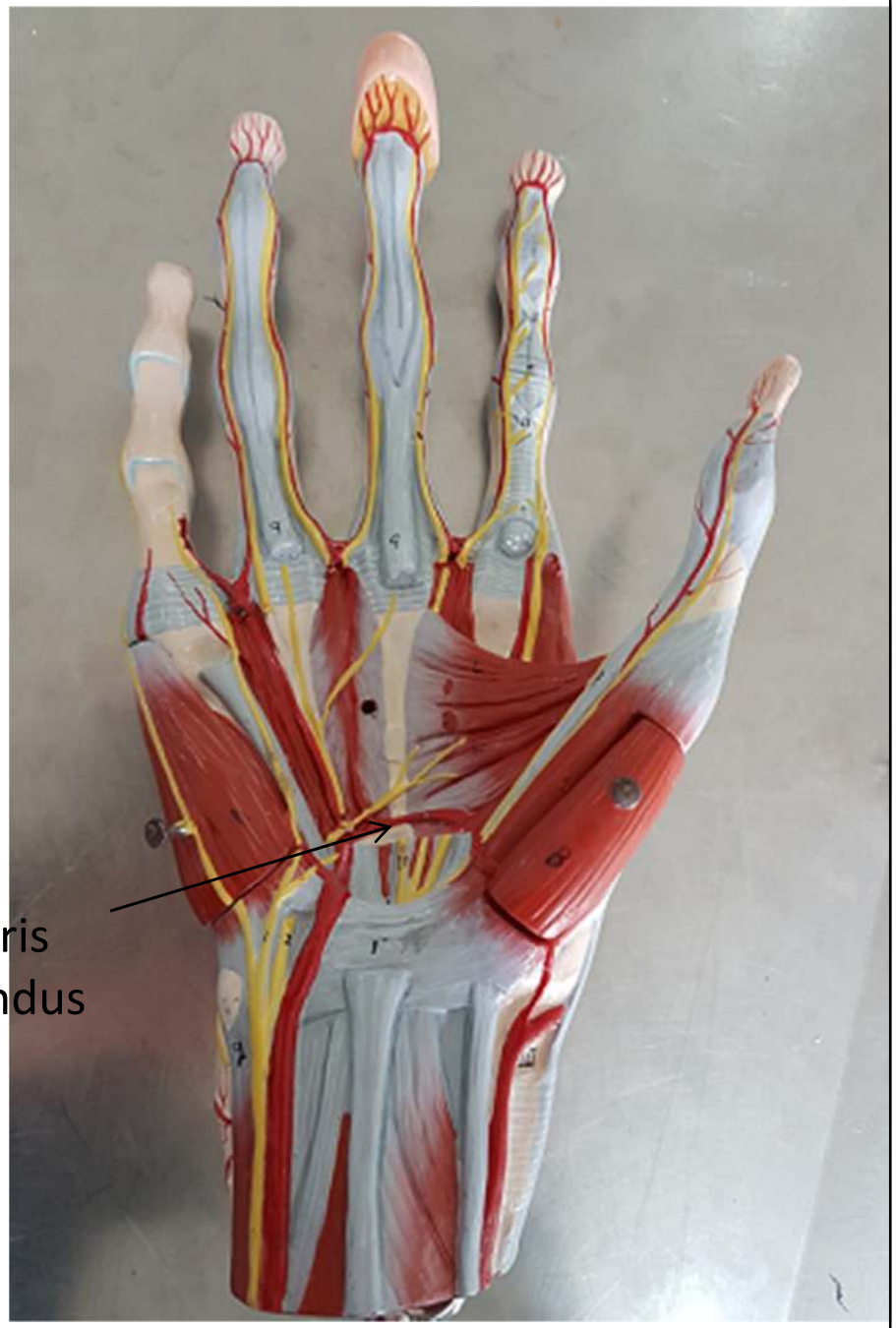




Arcus palmaris superficialis



Arcus palmaris profundus



Kontrol Listesi

Kol ön yüz kasları:

- ❑ *M. brachialis*
- ❑ *M. biceps brachii*
  - *M. biceps brachii caput longum*
  - *M. biceps brachii caput breve*
- ❑ *M. coracobrachialis*

Ön Kol ön yüz kasları:

Yüzeyel Grup Kaslar

- ❑ *M. pronator teres*
- ❑ *M. flexor carpi radialis*
- ❑ *M. flexor carpi ulnaris*
- ❑ *M. palmaris longus*
- ❑ *M. flexor digitorum superficialis*

Derin Grup Kaslar

- ❑ *M. flexor digitorum profundus*
- ❑ *M. flexor pollicis longus*
- ❑ *M. pronator quadratus*

Kontrol Listesi

Kol ve ön kol ön yüz

Arterler:

- ❑ *A. brachialis*
- ❑ *A. radialis*
- ❑ *A. ulnaris*

Palma manus

- ❑ *Arcus palmaris superficialis*
- ❑ *Arcus palmaris profundus*

Kol ve ön kol ön yüz

Sinirler:

- ❑ *N. medianus*
- ❑ *N. ulnaris*
- ❑ *N. cutaneus brachii medialis*
- ❑ *N. cutaneus antebrachii medialis*
- ❑ *N. cutaneus antebrachii lateralis*