TOPOGRAFİK ANATOMİ ENTEGRE DERS KURULU

Üst Ekstremite Arka Yüz Oluşumları

Uludağ Üniversitesi Tıp Fakültesi
Anatomi Anabilim Dalı

Tüm hakları Uludağ Üniversitesi Tıp Fakültesi Anatomi AD'na aittir. Kopyalanamaz. Çoğaltılamaz

Üst Ekstremite
Arka Yüz

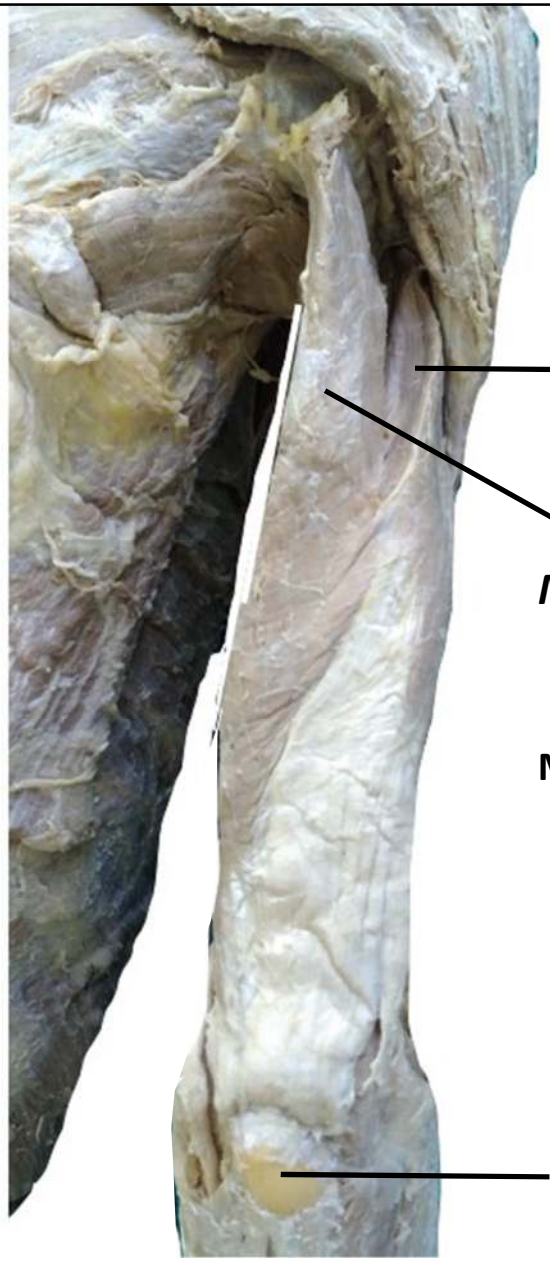


Regio brachii posterior

Regio antebrachii posterior

Dorsum manus

REGIO BRACHII POSTERIOR

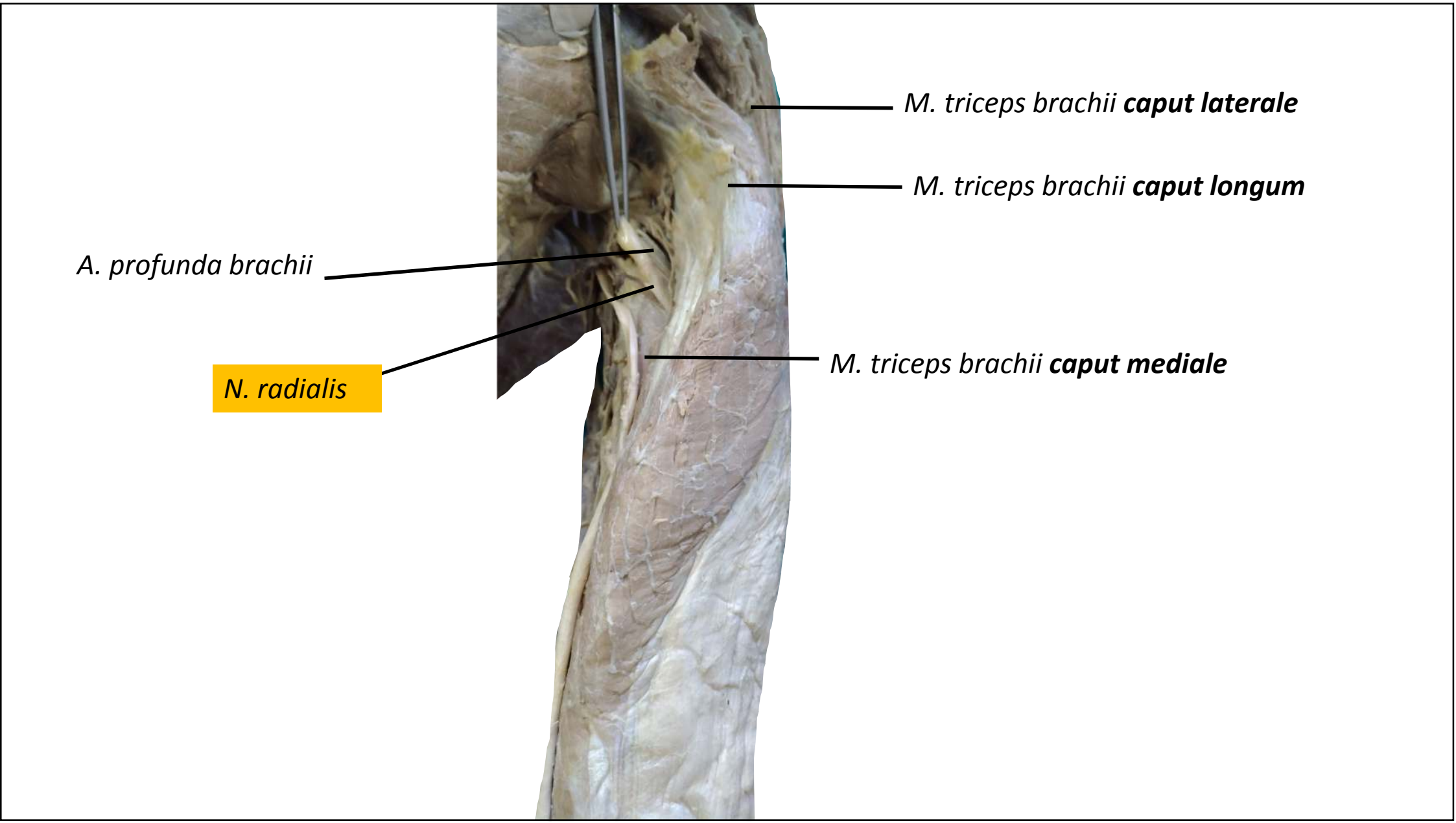


M. triceps brachii *caput laterale*

M. triceps brachii *caput longum*

M. triceps brachii caput mediale

Olecranon


M. triceps brachii **caput laterale**
M. triceps brachii **caput longum**
A. profunda brachii
N. radialis
M. triceps brachii **caput mediale**

REGIO ANTEBRACHII POSTERIOR KASLARI

SOL KOL



M. BRACHIORADIALIS

M. EXTENSOR CARPI RADIALIS LONGUS

M. EXTENSOR CARPI RADIALIS BREVIS

M. EXTENSOR DIGITORUM

M. EXTENSOR CARPI ULNARIS

BAŞ PARMAK (RADIAL)TARAFI

ULNAR TARAF

REGIO ANTEBRACHII POSTERIOR KASLARI



M. brachioradialis

M. extensor carpi radialis longus

M. extensor carpi radialis brevis

M. extensor digitorum

M. extensor carpi ulnaris

SAĞ KOL

Epycondylus lateralis

SOL KOL

M. BRACHIORADIALIS →



M. EXTENSOR CARPI RADIALIS ***LONGUS***



M. BRACHIORADIALIS

M. EXTENSOR CARPI RADIALIS LONGUS

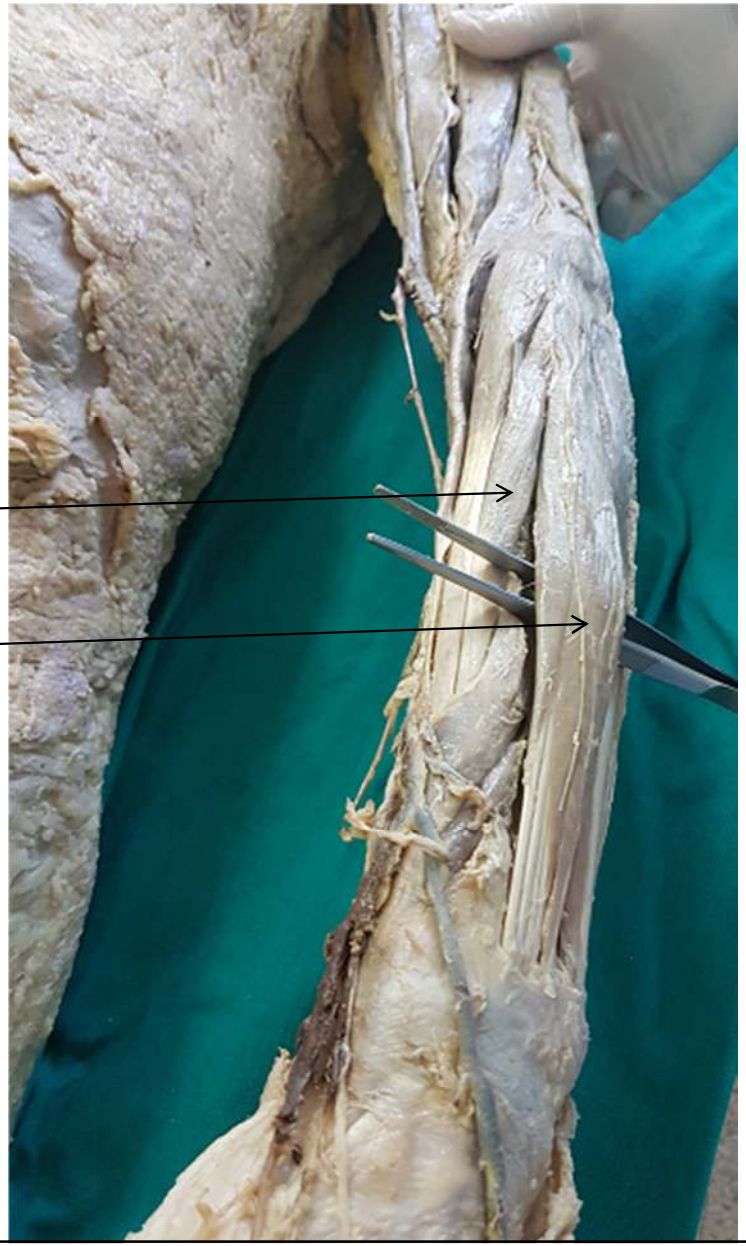


*M. EXTENSOR CARPI RADIALIS **BREVIS***



*M. EXTENSOR CARPI RADIALIS **BREVIS***

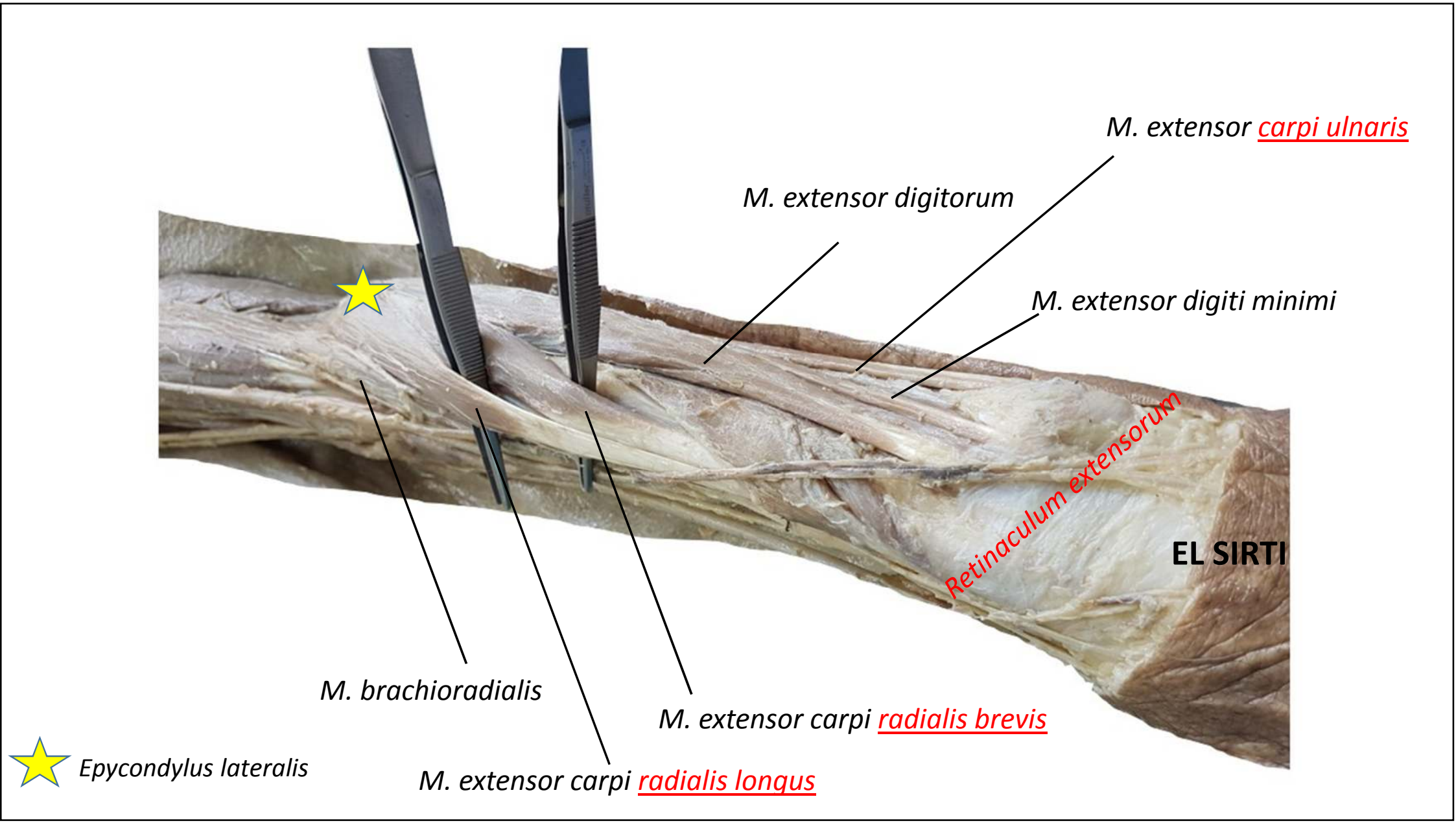
*M. EXTENSOR **DIGITORUM***

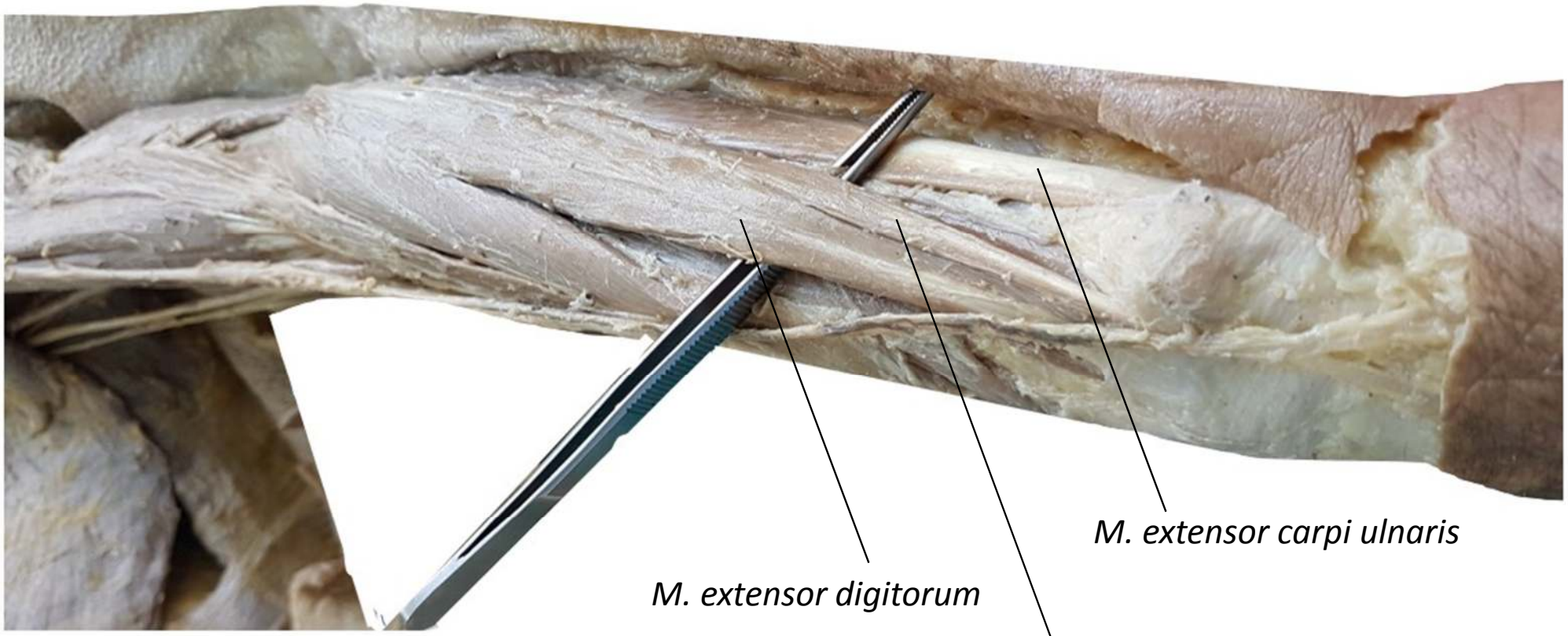


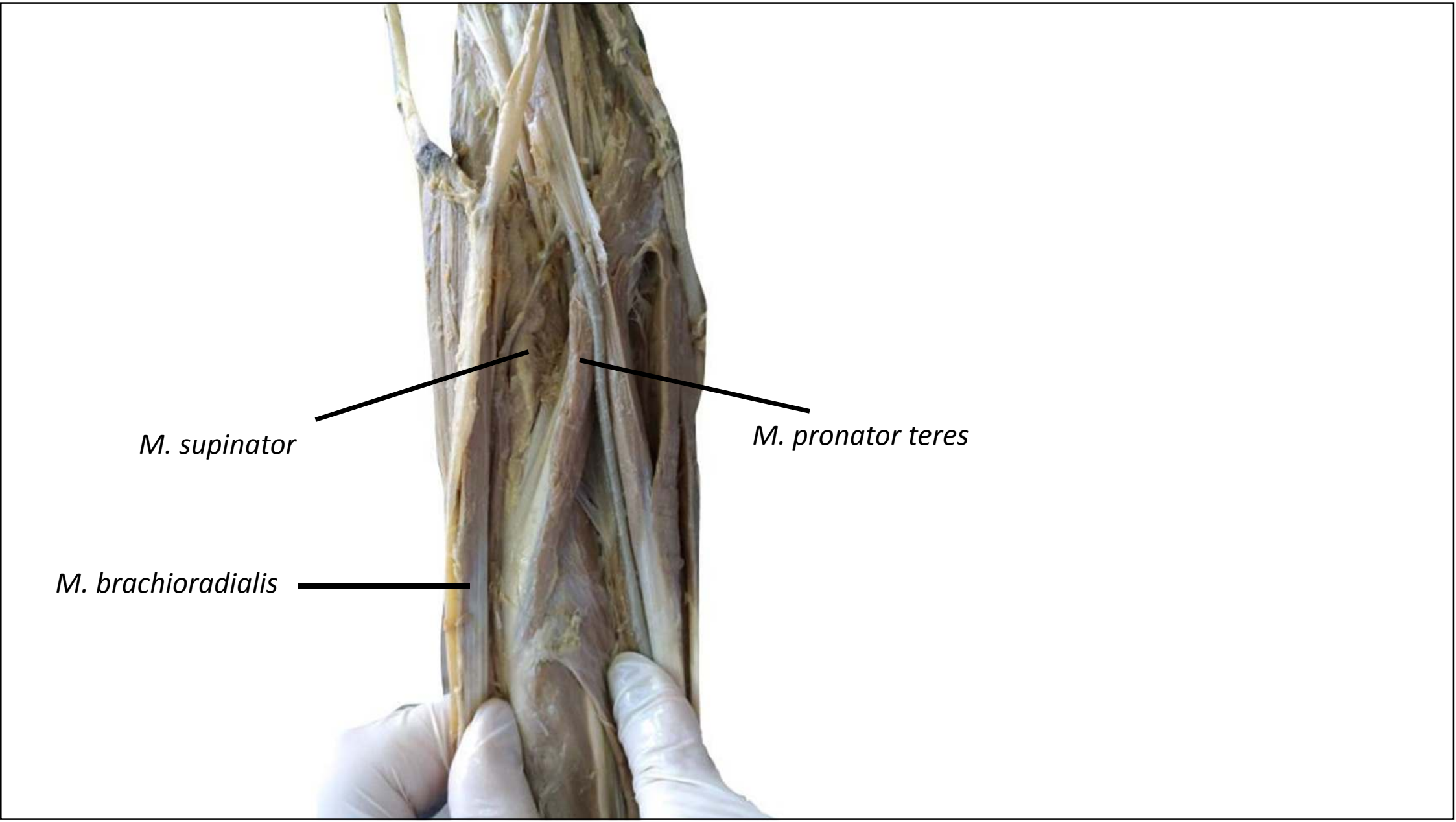
M. EXTENSOR DIGITORUM

M. EXTENSOR CARPI ULNARIS




M. extensor carpi ulnaris
M. extensor digitorum
M. extensor digiti minimi
Retinaculum extensorum
EL SIRTI
M. brachioradialis
M. extensor carpi radialis brevis
M. extensor carpi radialis longus
Epycondylus lateralis


M. extensor carpi ulnaris
M. extensor digitorum
M. extensor digiti minimi


M. supinator
M. pronator teres
M. brachioradialis

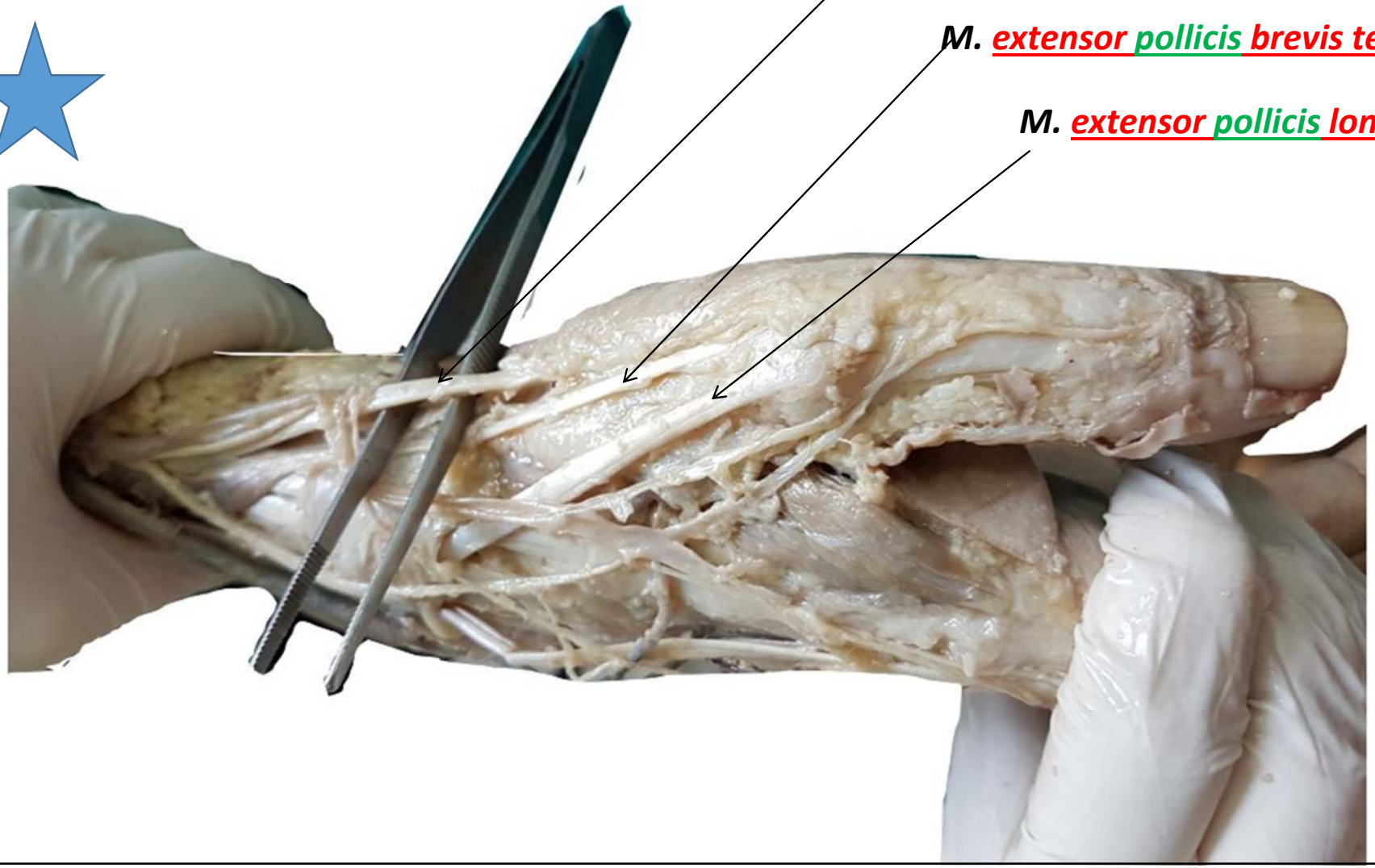
BAŞPARMAK KASLARI
(pollicis: başparmak)



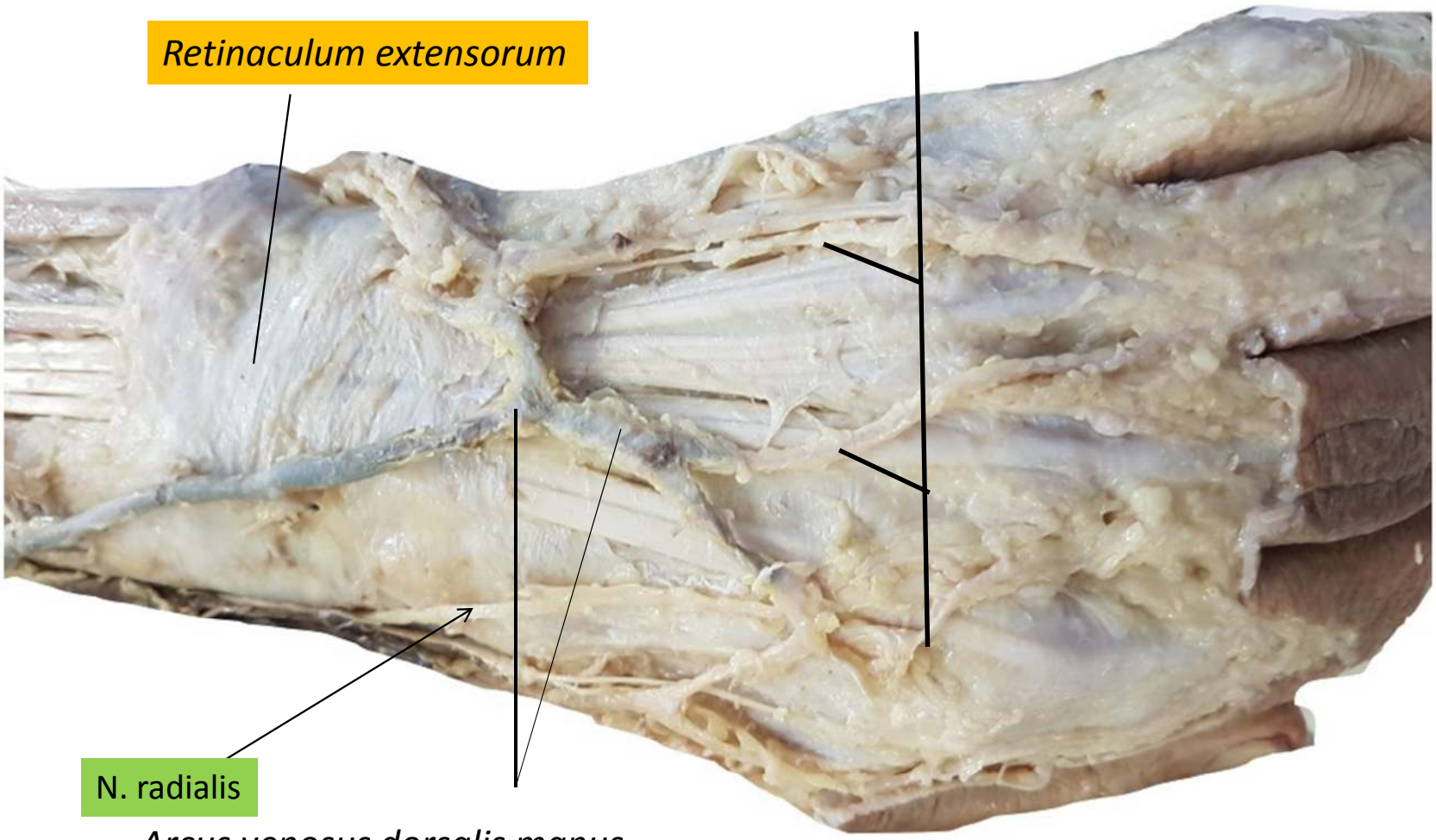
*M. abductor **pollicis** longus*

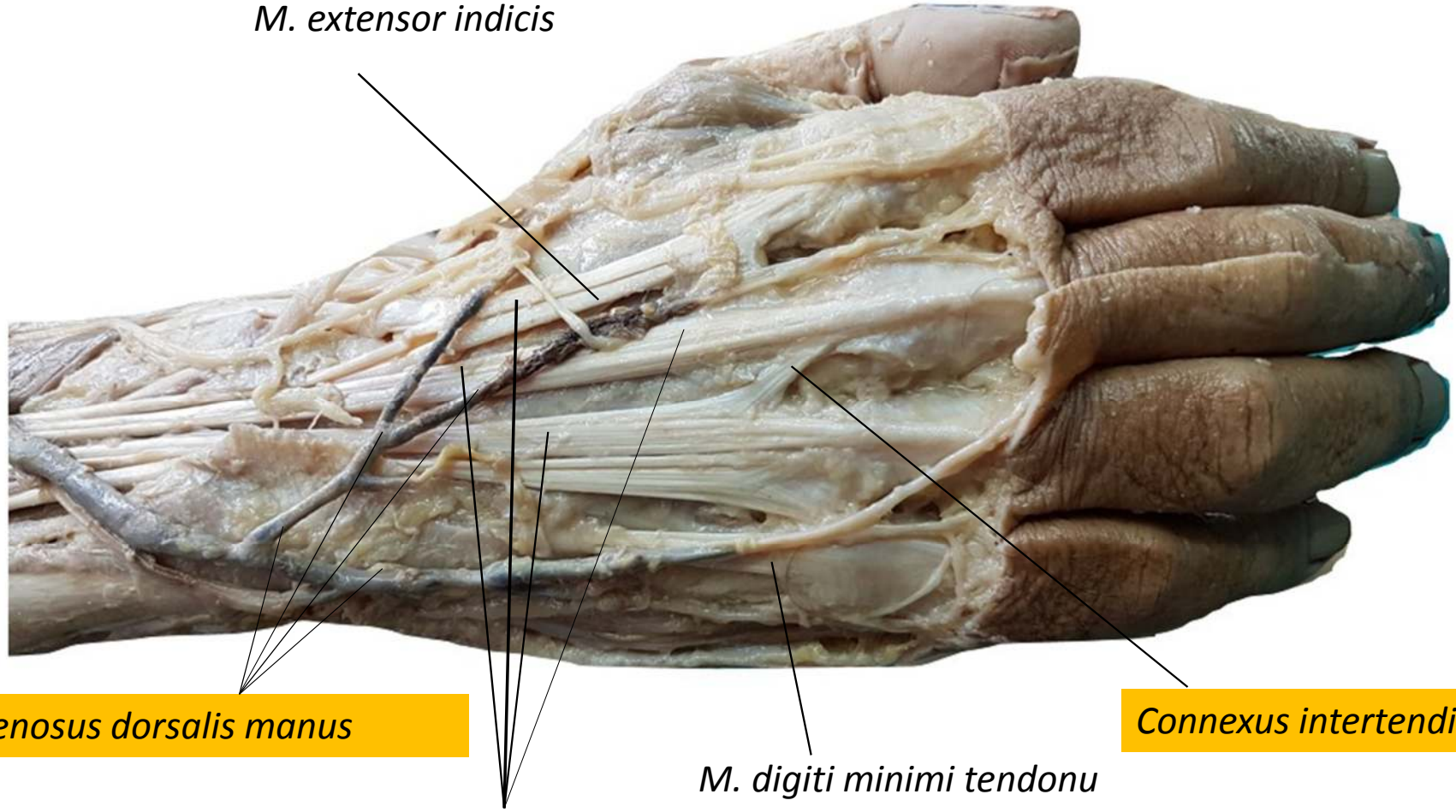
*M. extensor **pollicis** brevis*

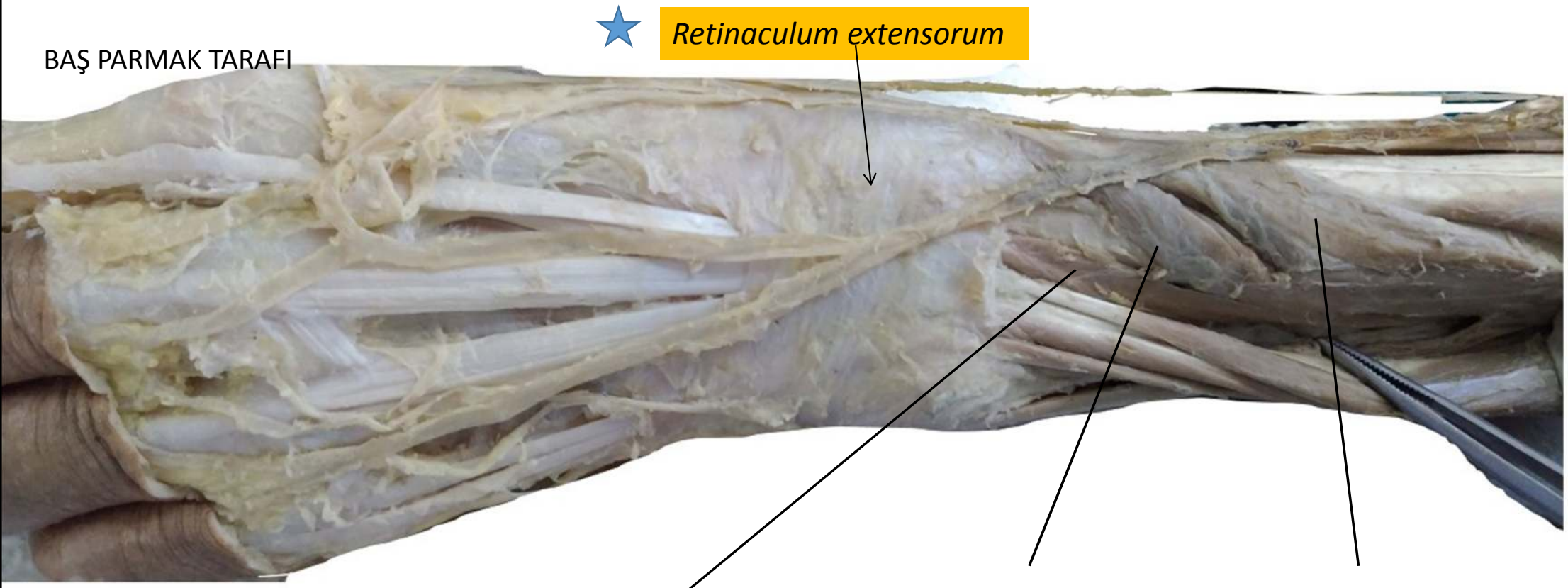
Başparmak kasları



DORSUM MANUS=EL SIRTI

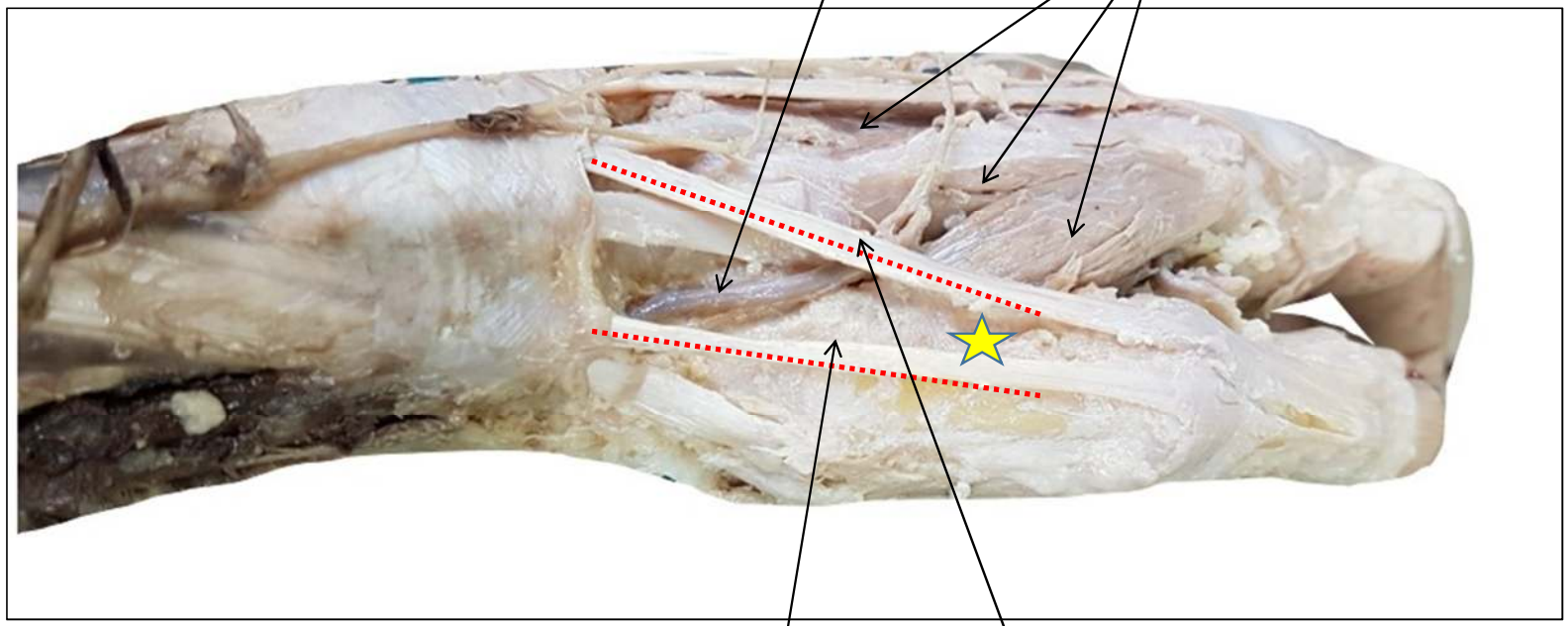



M. extensor indicis
Arcus venosus dorsalis manus
M. digiti minimi tendonu
Connexus intertendineus
M. extensor digitorum tendonu
(**başparmak hariç** diğer dört
parmağa giden tendonlar)

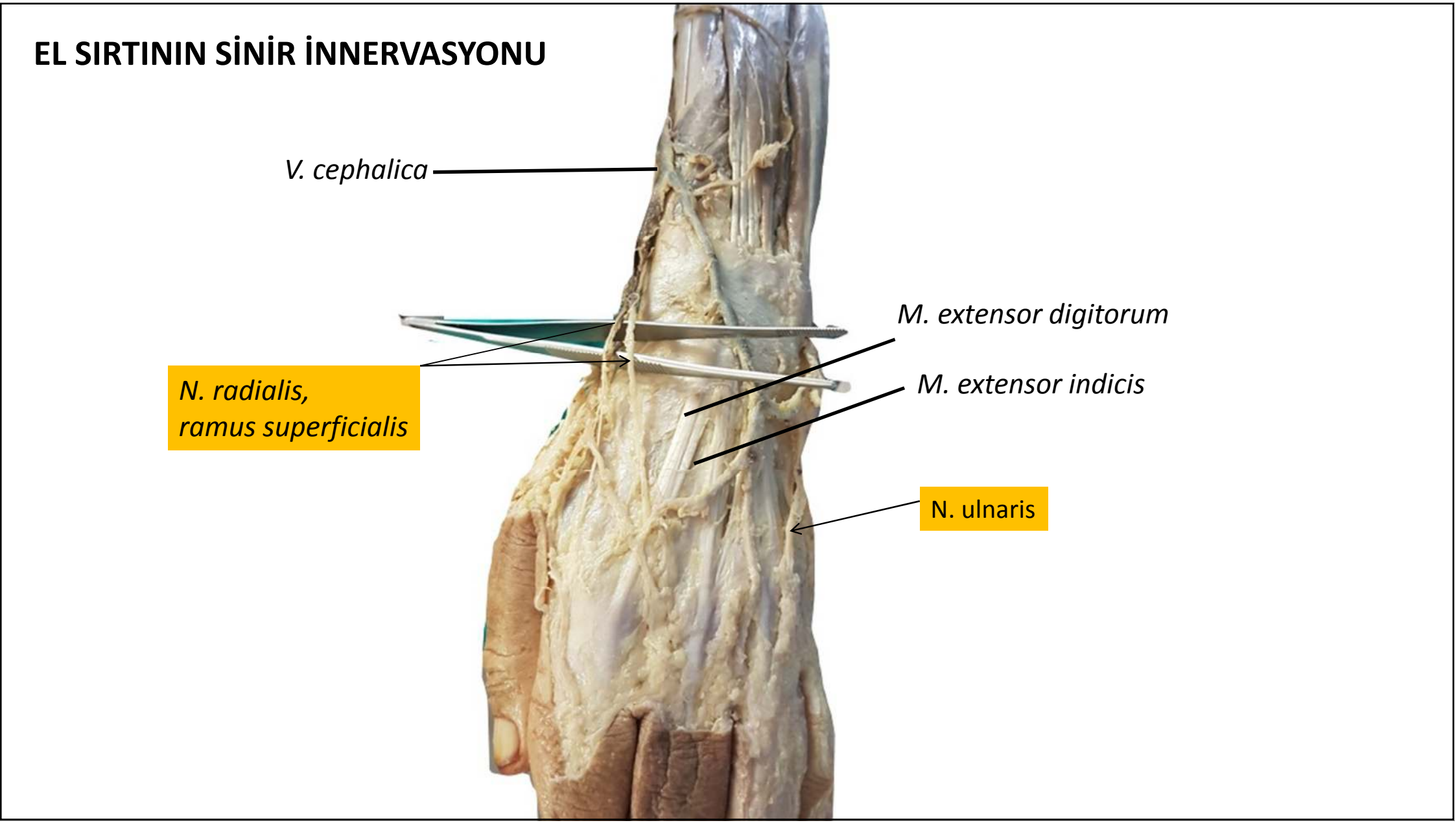


Ön kol arka yüz ekstensör kas tendnlarının retinaculum extensorum'un altından (derininden) geçişine dikkat edin

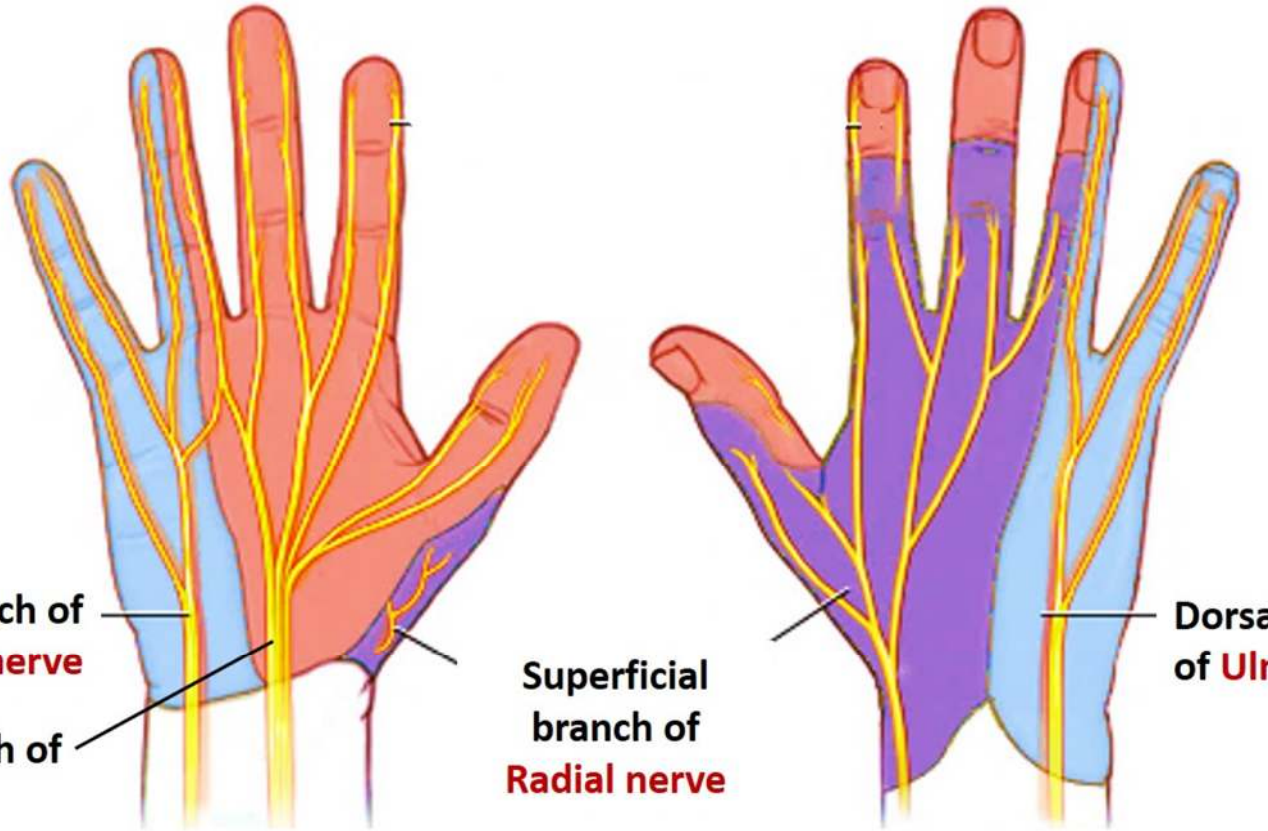
Fovea radialis
(Enfiye çukuru)



EL SIRTININ SİNİR İNNERVASYONU



Cutaneous Innervation of Hand



Palmar cutaneous branch of Ulnar nerve

Palmar cutaneous branch of Median nerve

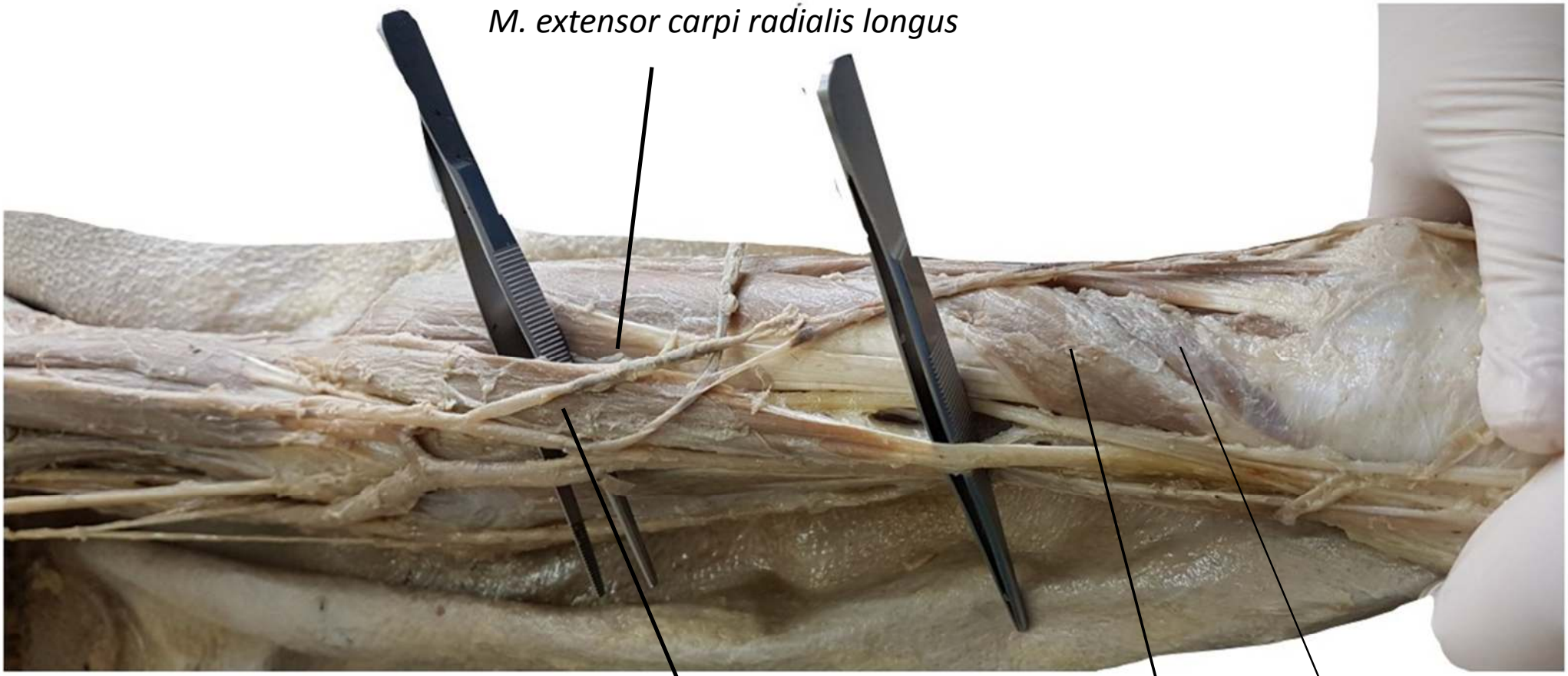
Superficial branch of Radial nerve

Dorsal cutaneous branch of Ulnar nerve

Area supplied by ulnar nerve

Area supplied by median nerve

Area supplied by radial nerve

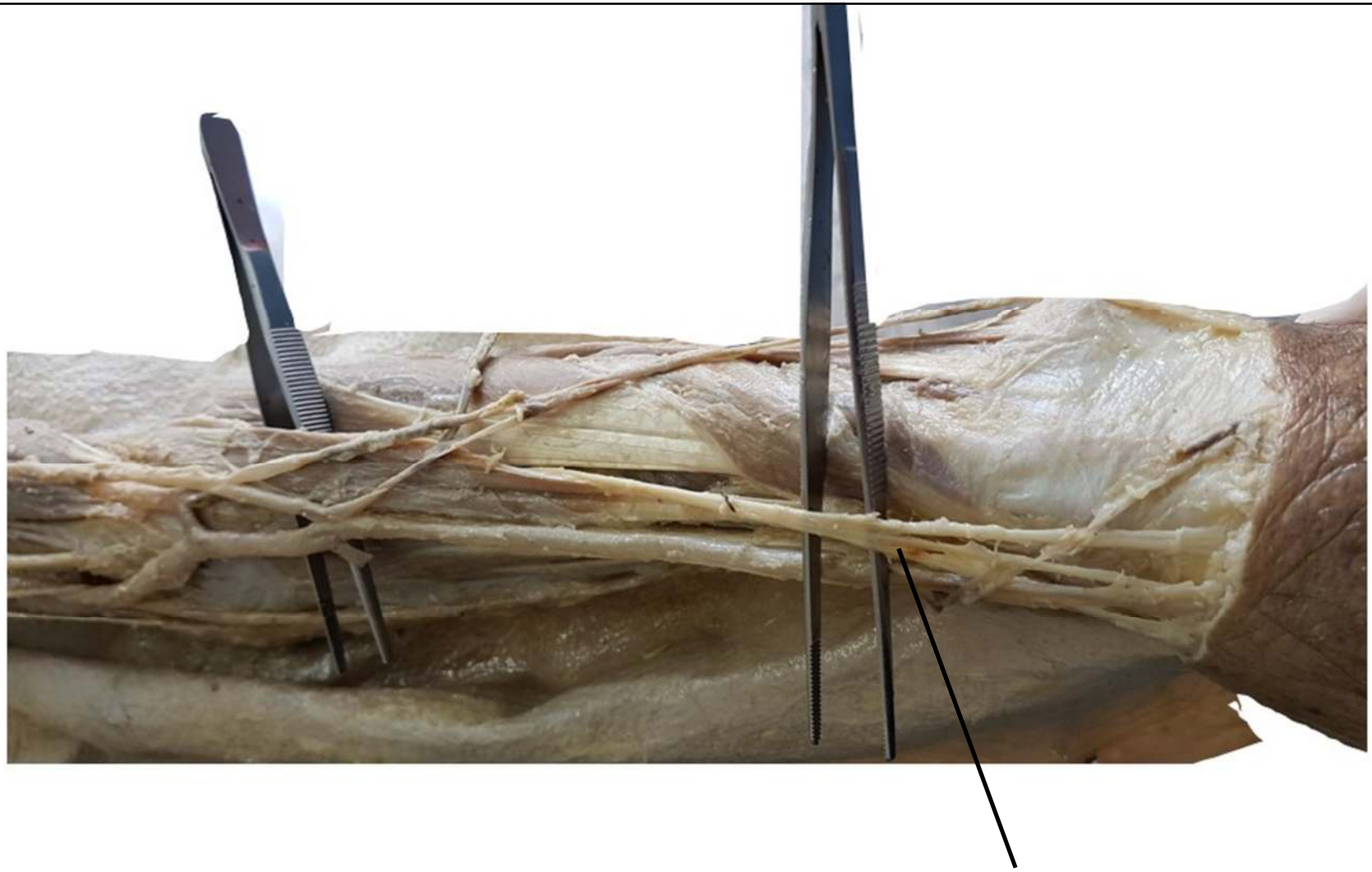

M. extensor carpi radialis longus
M. brachioradialis
M. extensor pollicis brevis
M. abductor pollicis longus

N. ulnaris
(Sulcus nervi ulnaris içerisinde*)*



Olercranon

N. ulnaris



N. radialis ramus superficialis

Kontrol Listesi

Kol arka yüz kasları:

- ❑ *M. triceps brachii*
  - *M. triceps brachii caput longum*
  - *M. triceps brachii caput laterale*
  - *M. triceps brachii caput mediale*

Ön Kol arka yüz kasları:

Yüzeyel Grup Kaslar

- ❑ *M. extensor carpi radialis longus*
- ❑ *M. extensor carpi radialis brevis*
- ❑ *M. extensor carpi ulnaris*
- ❑ *M. extensor digitorum*
- ❑ *M. extensor digiti minimi*
- ❑ *M. extensor indicis*
- ❑ *M. brachioradialis*

Derin Grup Kaslar

- ❑ *M. abductor pollicis longus*
- ❑ *M. extensor pollicis brevis*
- ❑ *M. extensor pollicis longus*
- ❑ *M. supinator*

Kontrol Listesi

Kol ve ön kol arka yüz damarları :

- ❑ *A. radialis*
- ❑ *A. profunda brachii*

Kol ve ön kol arka yüz sinirleri :

- ❑ *N. radialis*
- ❑ *N. radialis, ramus superficialis*
- ❑ *N. radialis, ramus profundus*
- ❑ *N. ulnaris*
- ❑ *N. cutaneus antebrachii posterior*