Karın Ön Duvarı ve Canalis Inguinalis Anatomisi

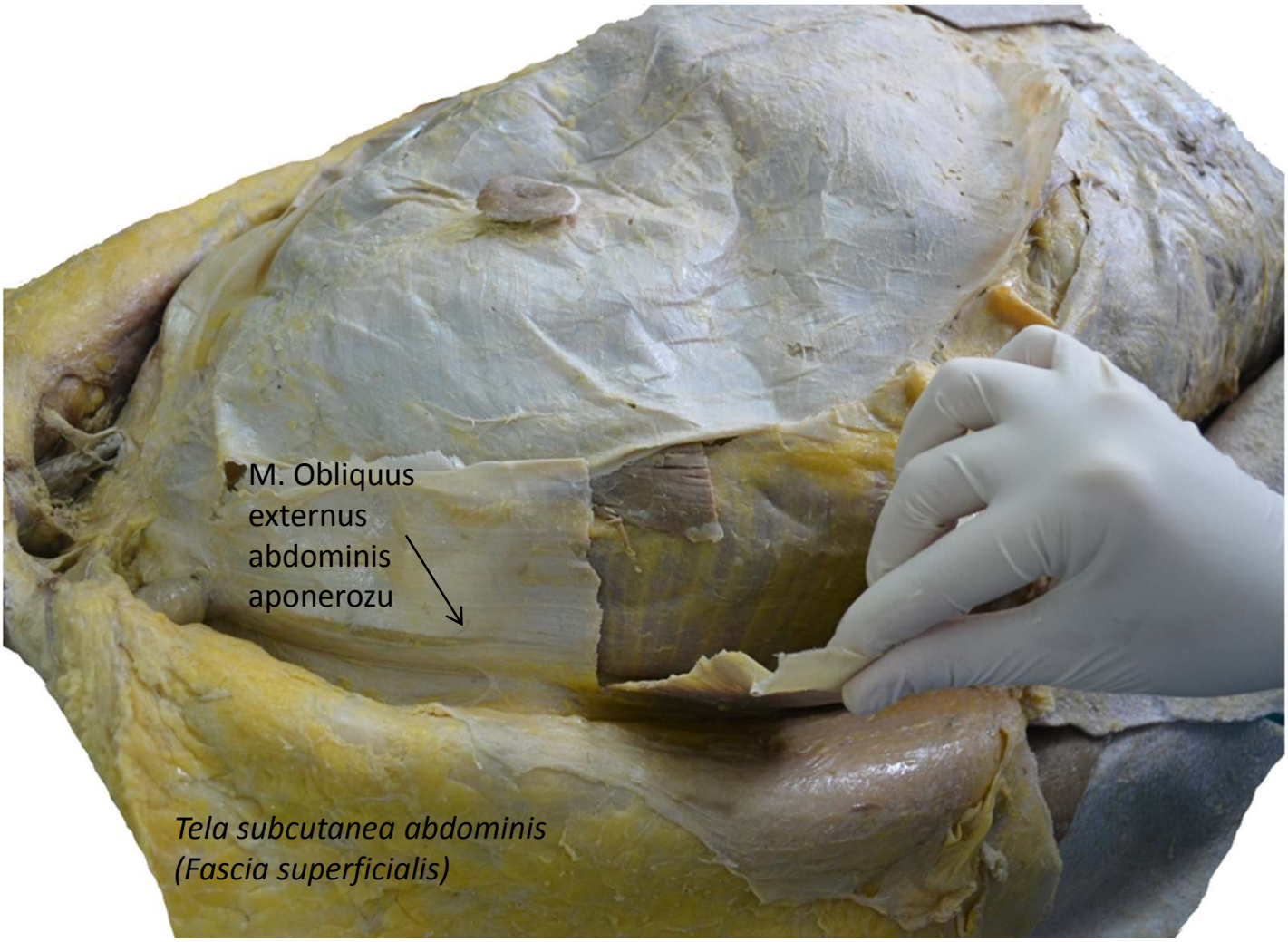
Uludağ Üniversitesi Tıp Fakültesi
Anatomi Anabilim Dalı

Tüm hakları Uludağ Üniversitesi Tıp Fakültesi Anatomi AD'na aittir. Kopyalanamaz. Çoğaltılamaz. Paylaşılamaz

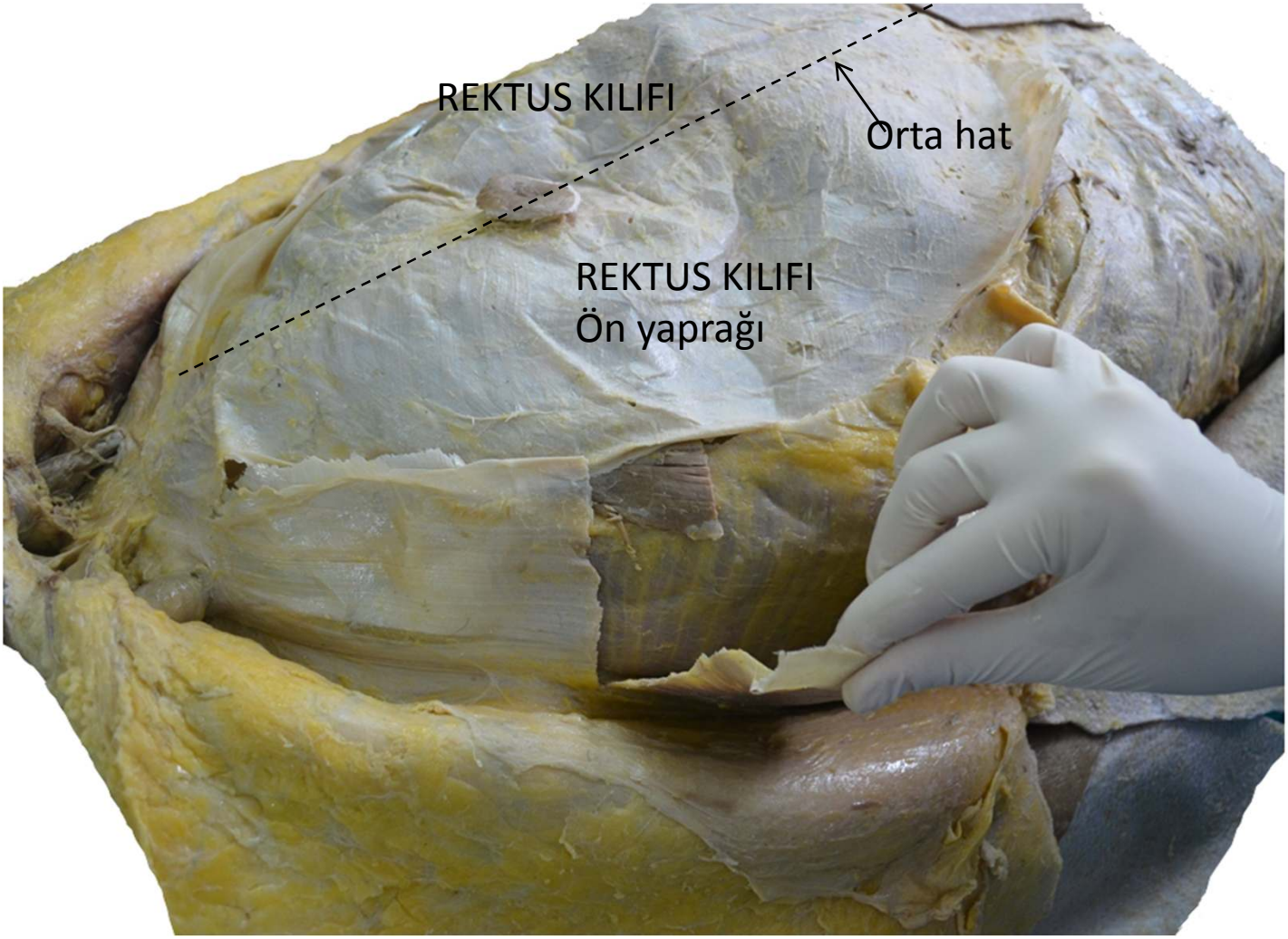
Karın Ön Duvarı

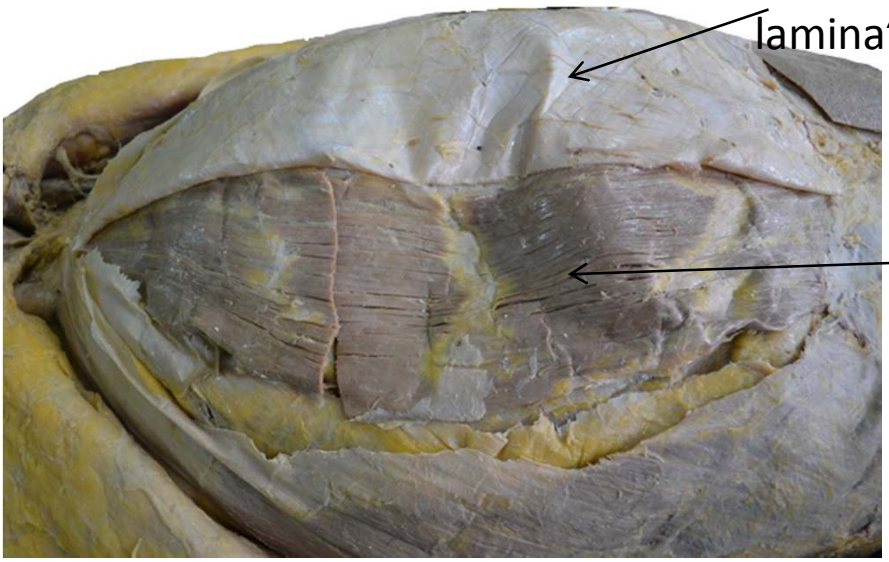


Karın Ön Duvarı



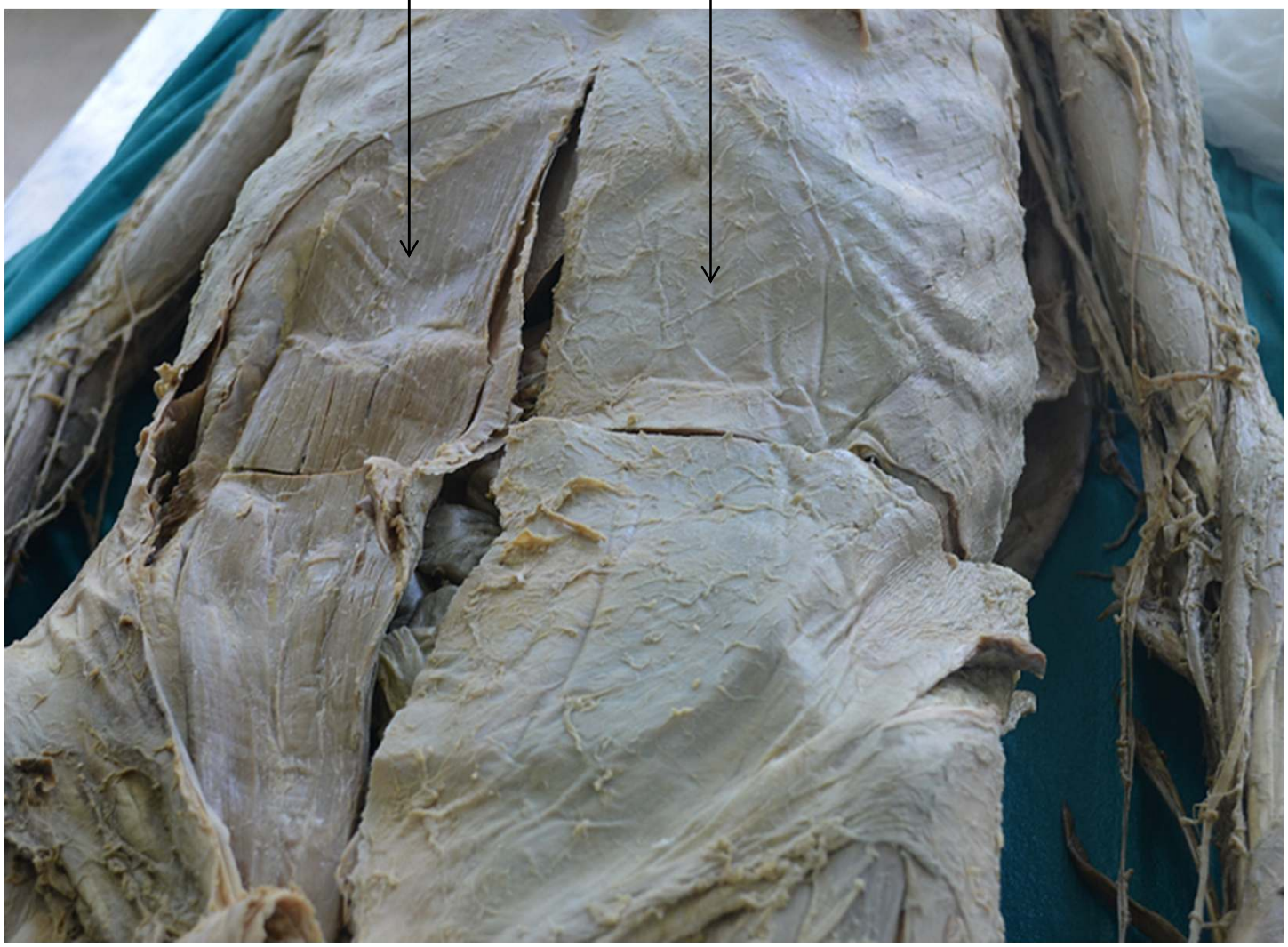
Karın ön duvarı derisi ve deri altı tabakası (fascia superficialis=yağ tabakası) kaldırılmış.


REKTUS KILIFI
Orta hat
REKTUS KILIFI
Ön yaprağı

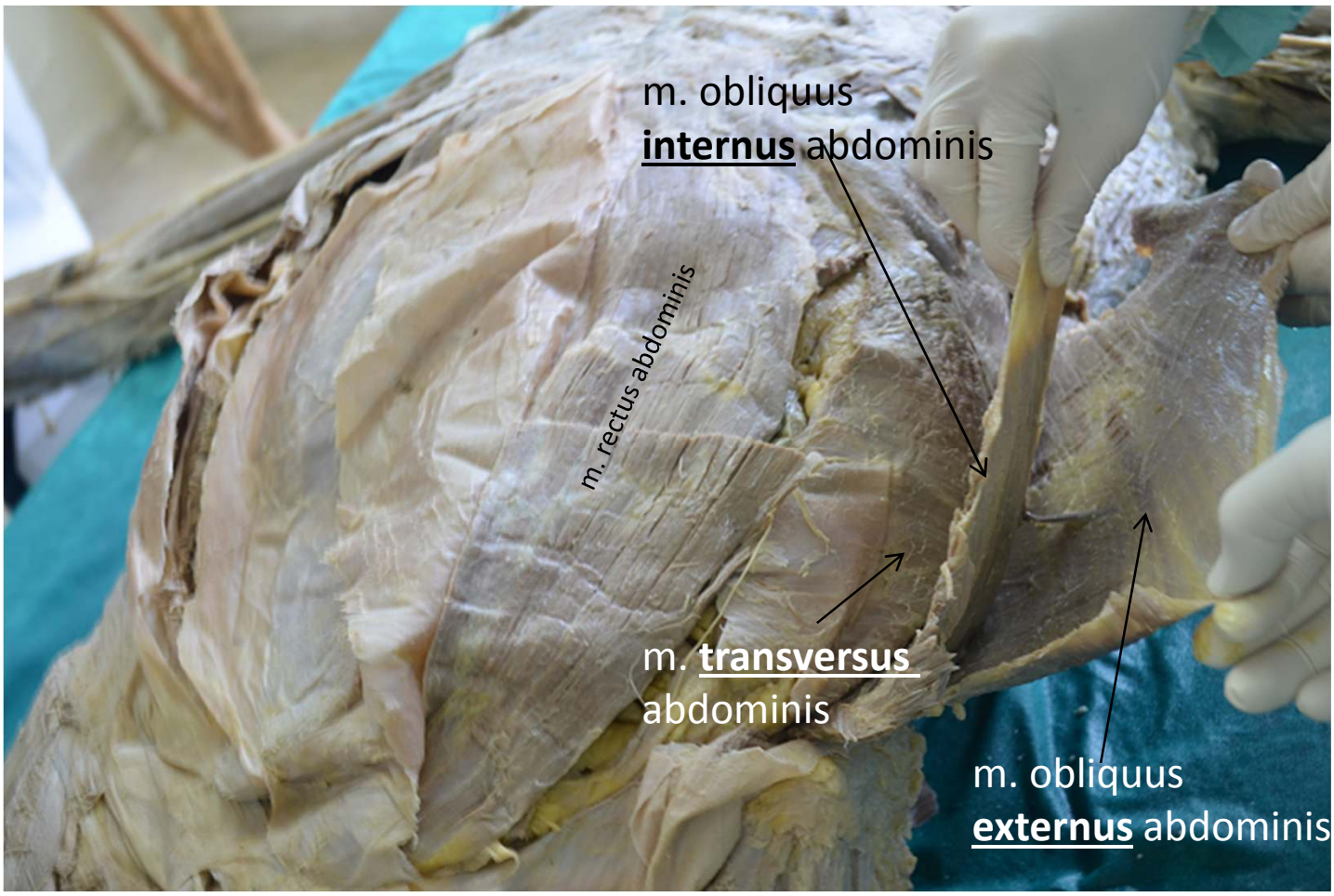

Rektus kılıfı ön lamina’sı kaldırılmış
Kılıfın sardığı rektus kası görünür hale gelmiş

m. rectus abdominis

vagina m. recti abdominis, lamina anterior



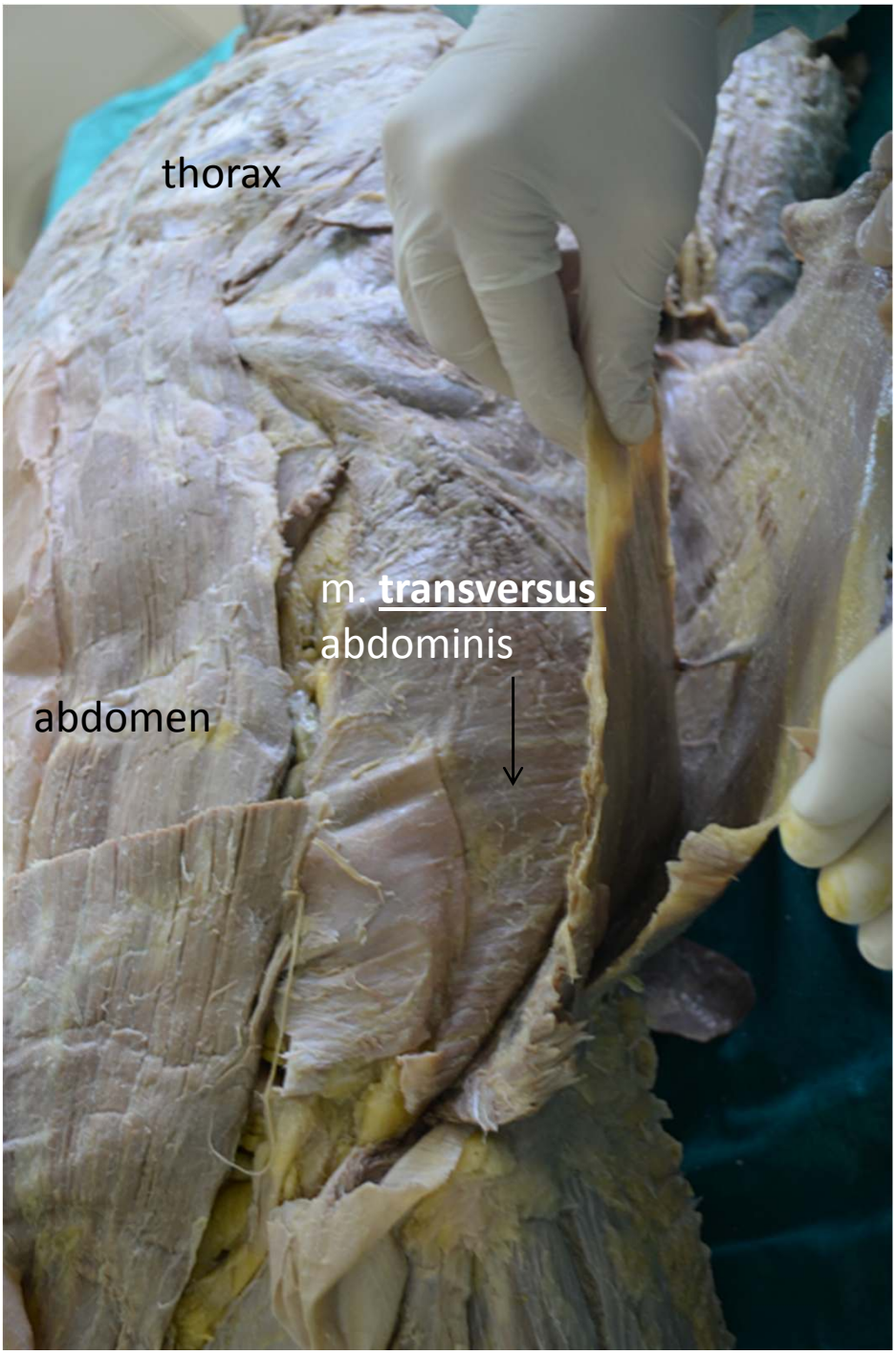
*KARIN **ÖN-YAN DUVAR** KASLARINI YÜZEYELDEN DERİNE TAKİP EDİNİZ*





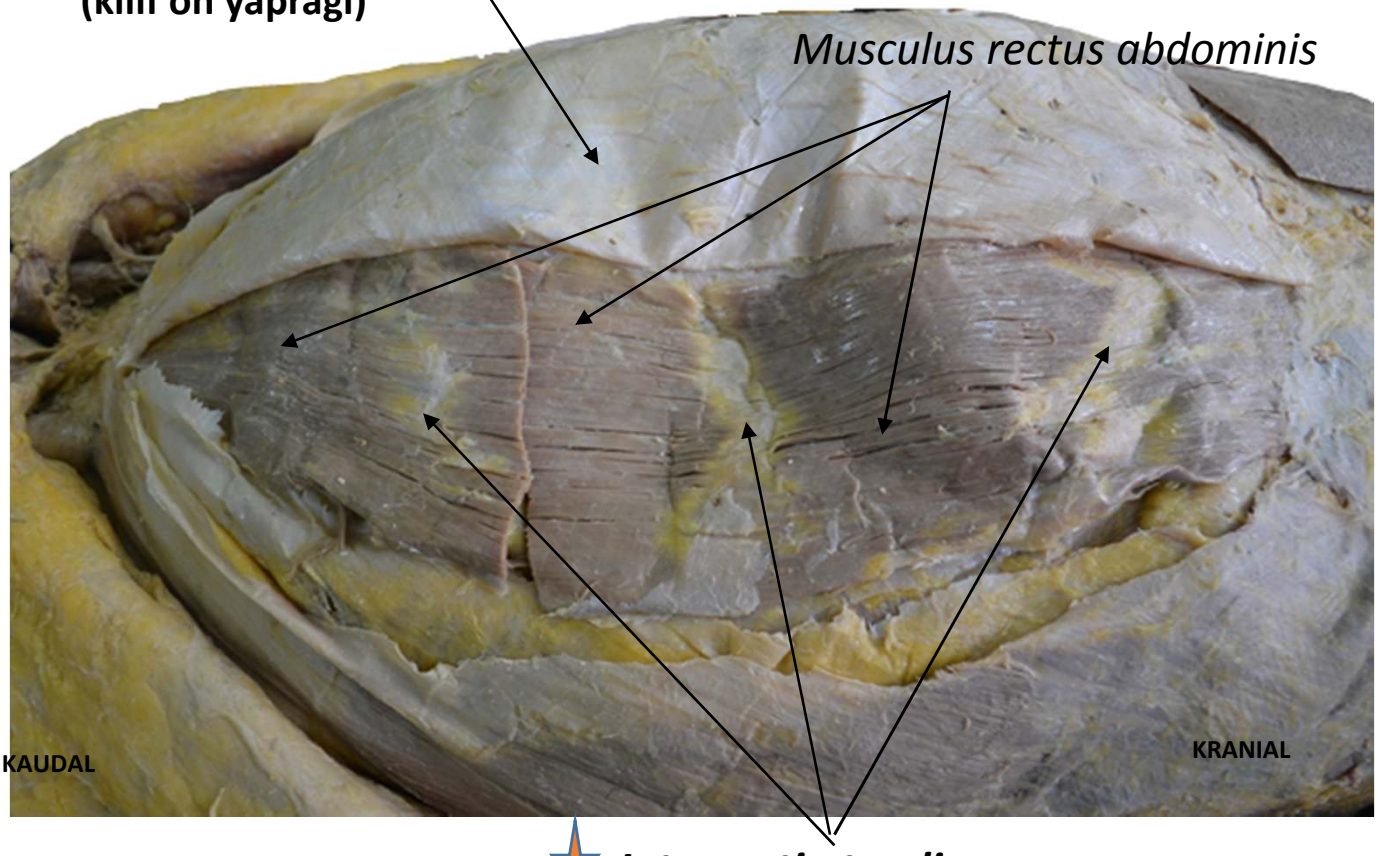


(kas liflerinin **oblik olarak** yukarıdan aşağıya dıştan içe seyrine dikkat….) oklar ile gösterilmiş.


thorax
m. **transversus**
abdominis
abdomen

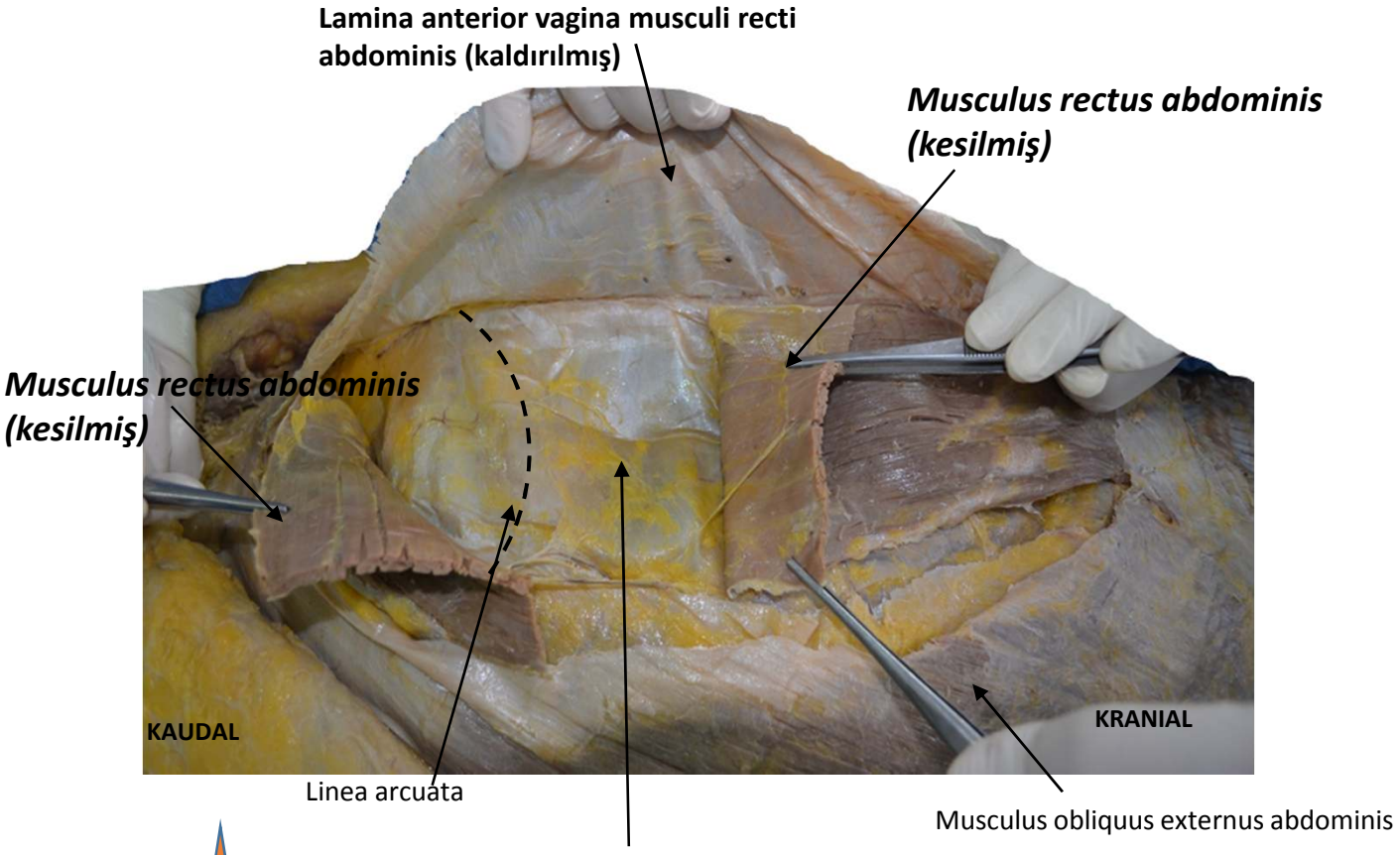
REKTUS KILIFI ÖN YAPRAĞI KALDIRILDIĞINDA M. RECTUS ABDOMİNİS

Lamina anterior vagina musculi recti abdominis
(kılıf ön yaprağı)



Intersectio tendinea
(rektus kasını bölen tendinöz çizgiler)

Lamina posterior *vagina musculi recti abdominis: rektus kasının arkasında yer alır. Rektus kası kesilerek kaldırıldığında kası saran kılıfın arka yaprağı izlenir*



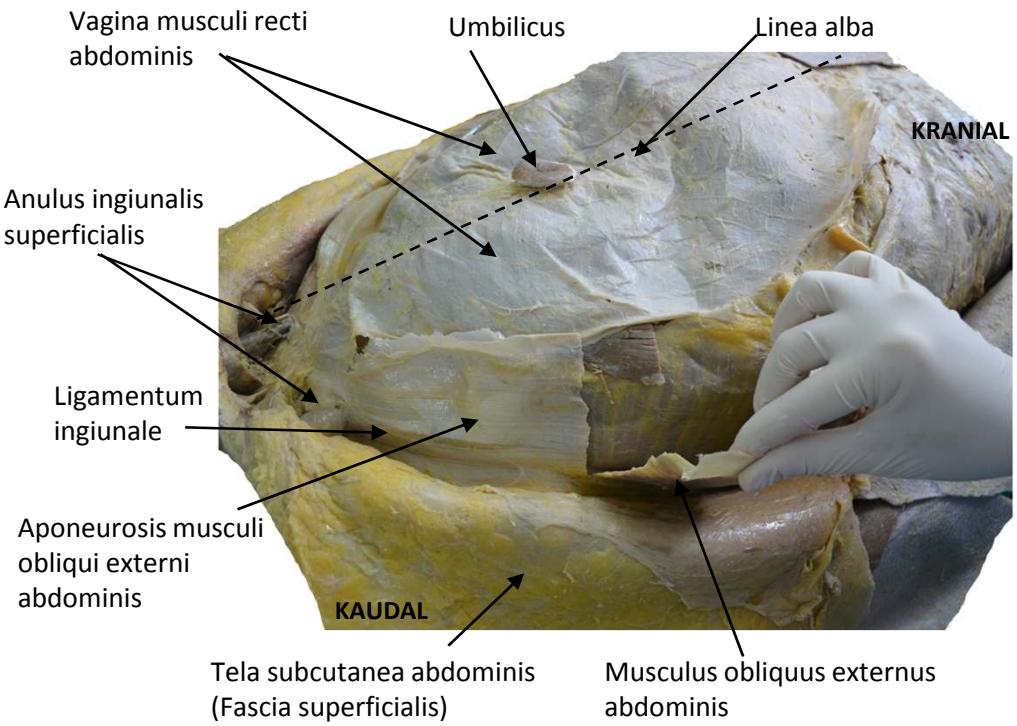
Lamina posterior vagina musculi recti abdominis
(rektus kasını saran kılıfın arka laminası.
Rektus kasının arkasında)

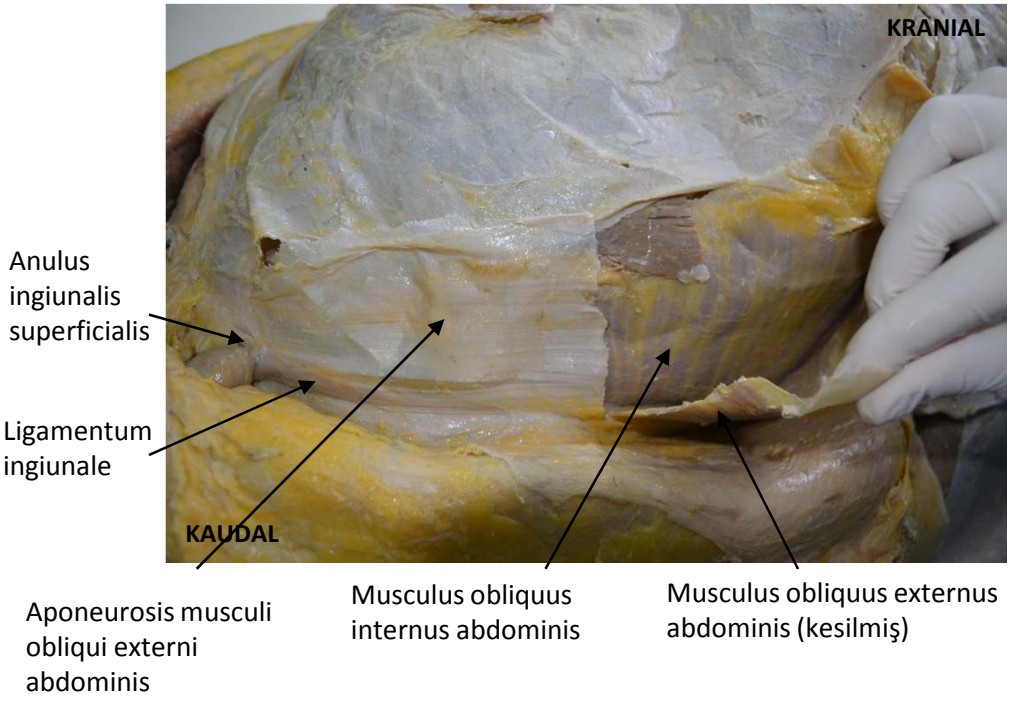


m. rectus abdominis
(kesilerek kaldırılmış)

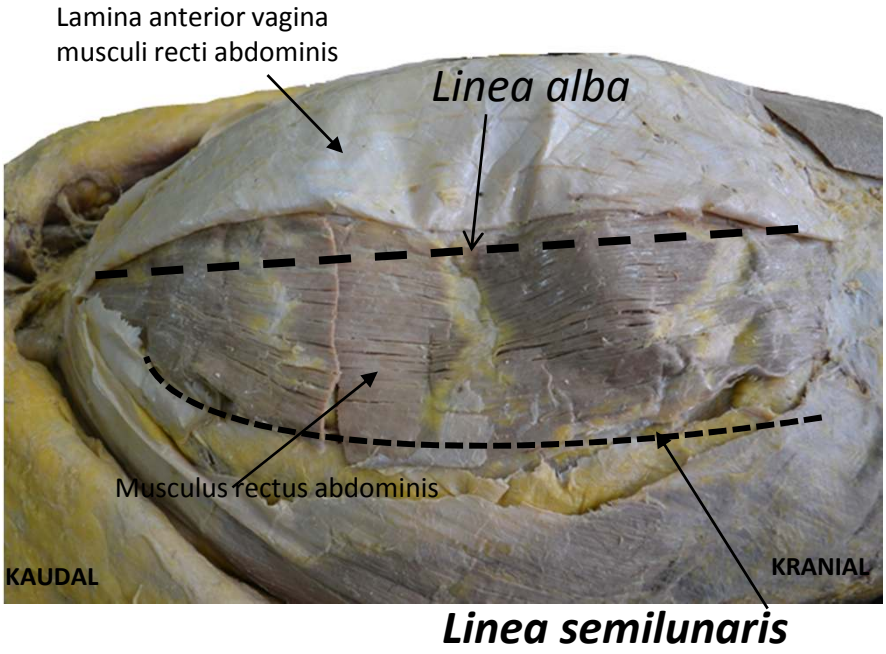


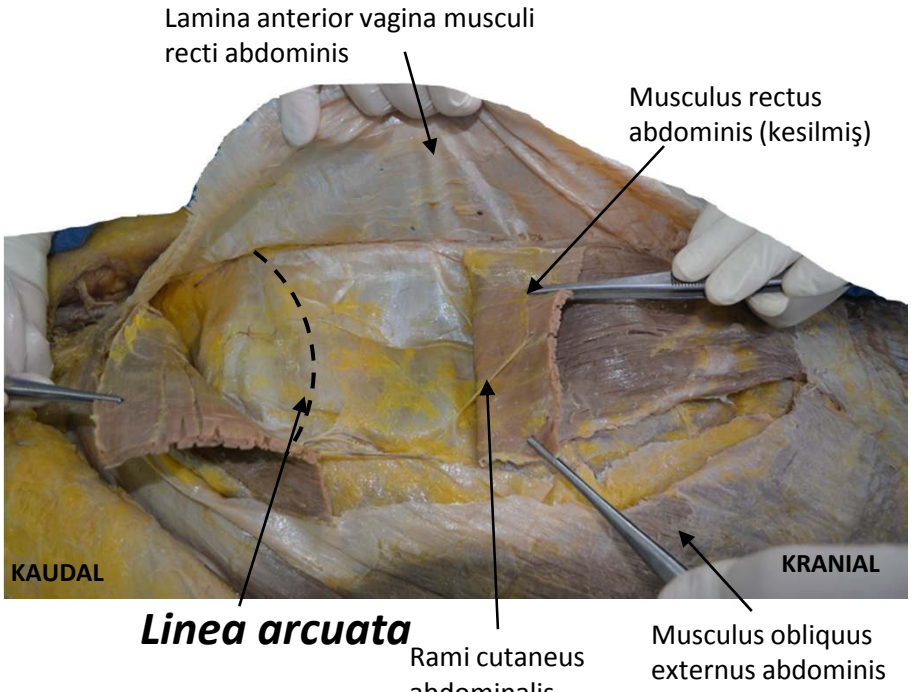
vagina m. recti abdominis,
lamina posterior
(kasın arkasında, kası saran kılıfın arka yaprağı)

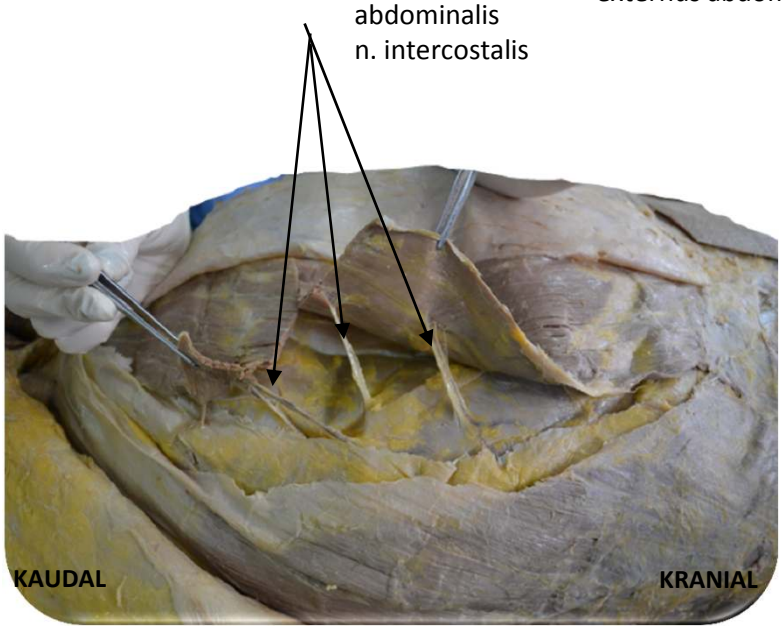

Vagina musculi recti abdominis
Umbilicus
Linea alba
KRANIAL
Anulus ingiunalis superficialis
Ligamentum ingiunale
Aponeurosis musculi obliqui externi abdominis
KAUDAL
Tela subcutanea abdominis (Fascia superficialis)
Musculus obliquus externus abdominis

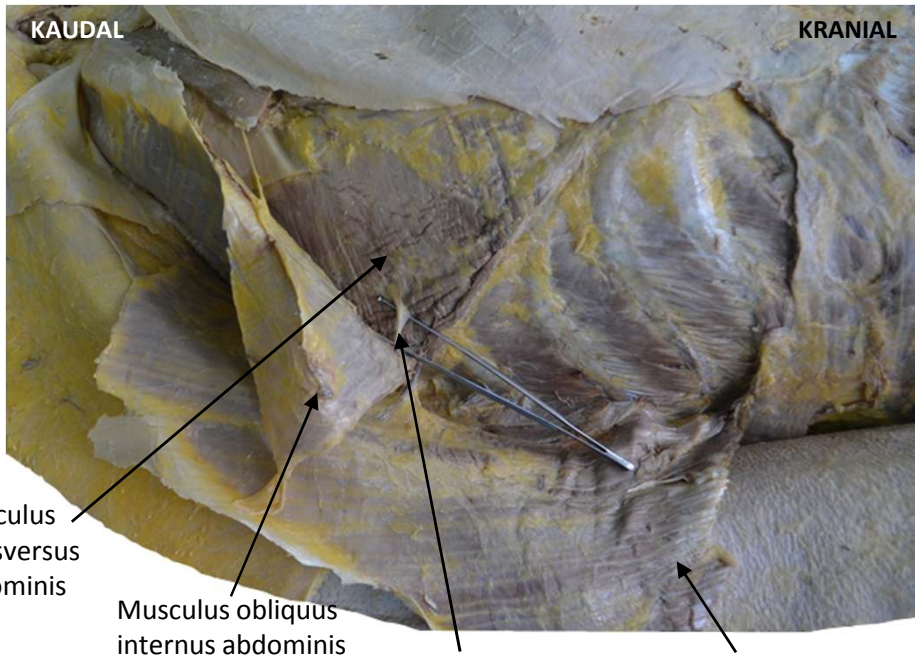

KRANIAL
Anulus ingiunalis superficialis
Ligamentum ingiunale
KAUDAL
Aponeurosis musculi obliqui externi abdominis
Musculus obliquus internus abdominis
Musculus obliquus externus abdominis (kesilmiş)

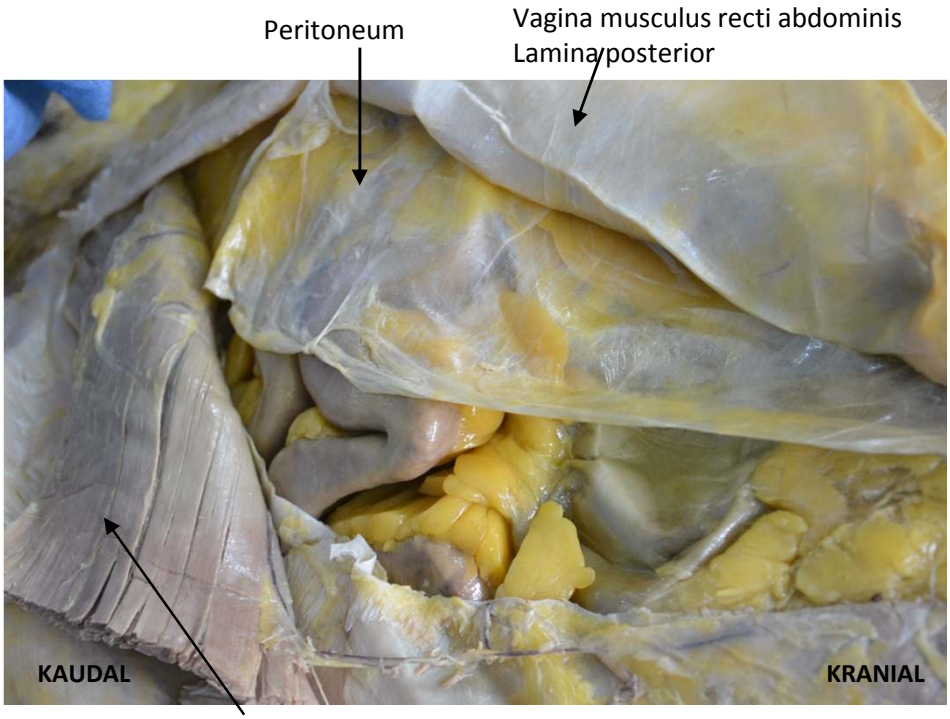
- Karın ön duvar çizgilerini inceleyiniz.
  - Linea alba
  - Linea arcuata (semicircularis)
  - Linea semilunaris








KAUDAL
KRANIAL
Musculus transversus abdominis
Musculus obliquus internus abdominis
Rami cutaneus abdominalis n. intercostalis
Musculus obliquus externus abdominis


Peritoneum
Vagina musculus recti abdominis Lamina posterior
KAUDAL
KRANIAL
Musculus rectus abdominis

DIŞTAN → İÇE YÜZEYELDEN → DERİNE

1. Deri (cutis)
2. Fascia superficialis (subcutis)
   a) Lamina superficialis (Camper tabakası - Panniculus adiposus)
   b) Lamina profunda (Scarpa tabakası - Stratum membranosum)
3. Fascia profunda (Fascia innominata - Gallaudet fasyası)
4. Karın ön-dış duvarı kasları (MUSKULOAPONERÖTİK TABAKA)
   a) M. obliquus externus abdominis
   b) M. obliquus internus abdominis
   c) M. transversus abdominis
   Karın ön duvarı vertikal seyirli kasları
   d) M. rectus abdominis
   e) M. pyramidalis
5. Fascia transversalis
6. Fascia subserosa (Preperitoneal-ekstraperitoneal bağ dokusu)
7. Peritoneum parietale

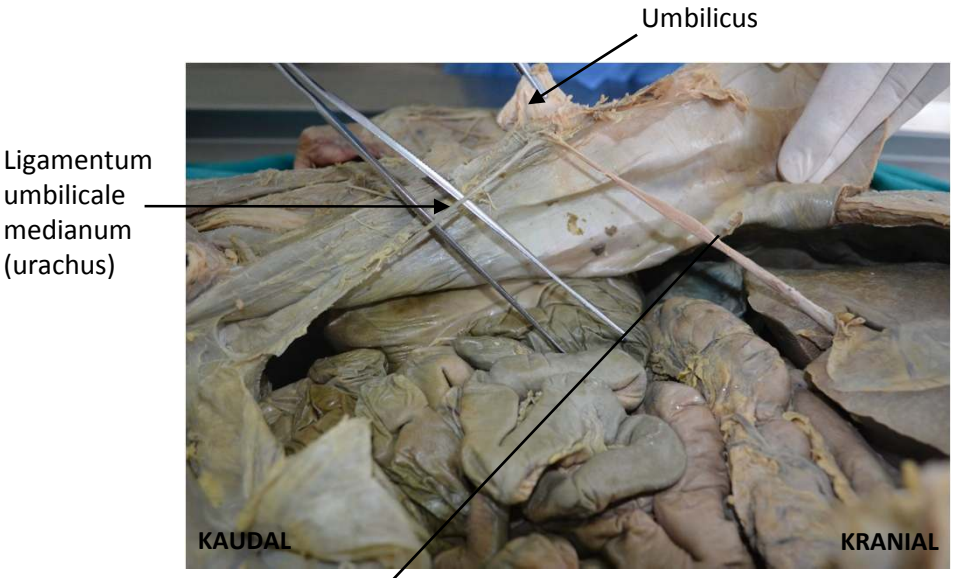
PERITONEUM
(karın ön duvarının
en derin (iç) tabakası.

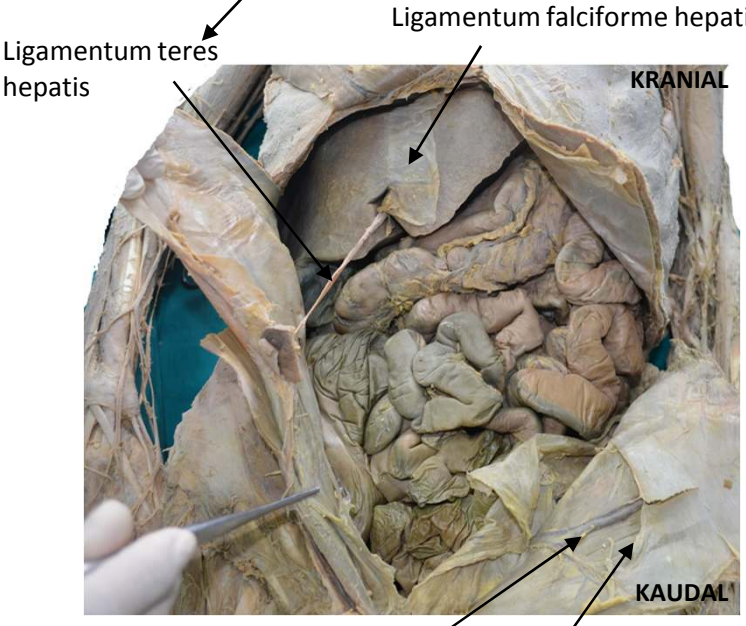


Karın ön duvarı iç yüzünü inceleyiniz.

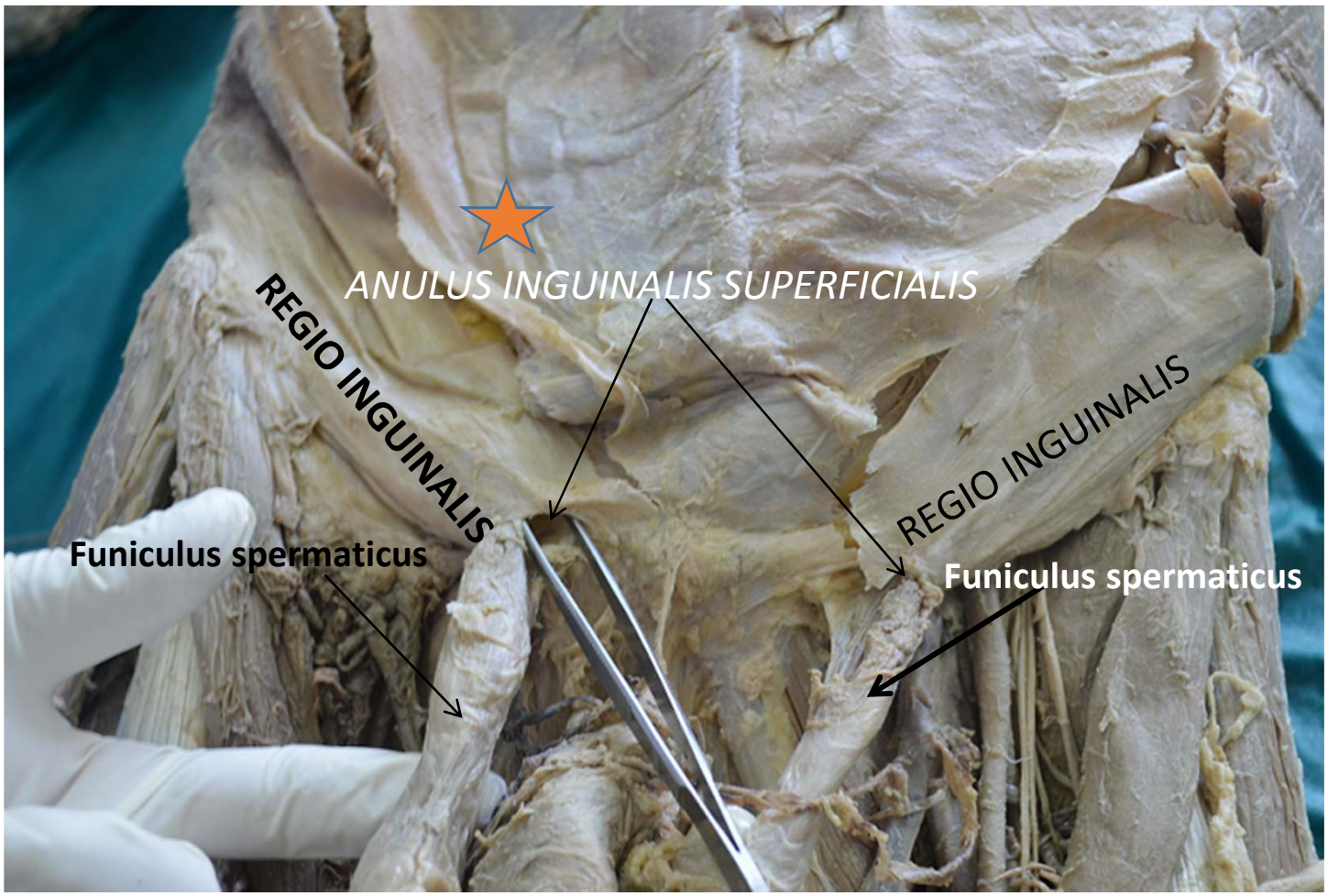
Hesselbach üçgenini inceleyiniz.



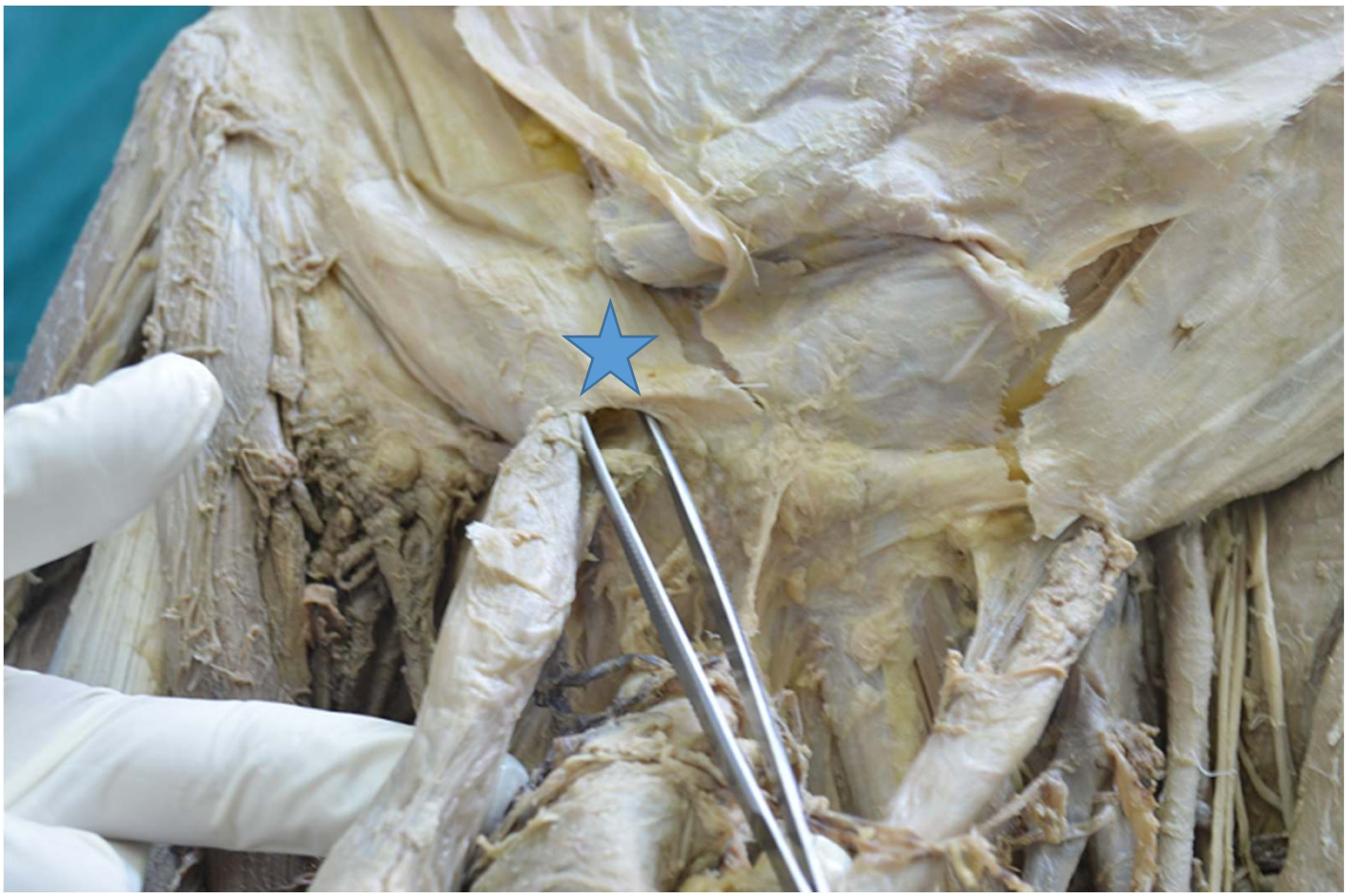




REGIO INGUINALIS (KASIK BÖLGESİ)

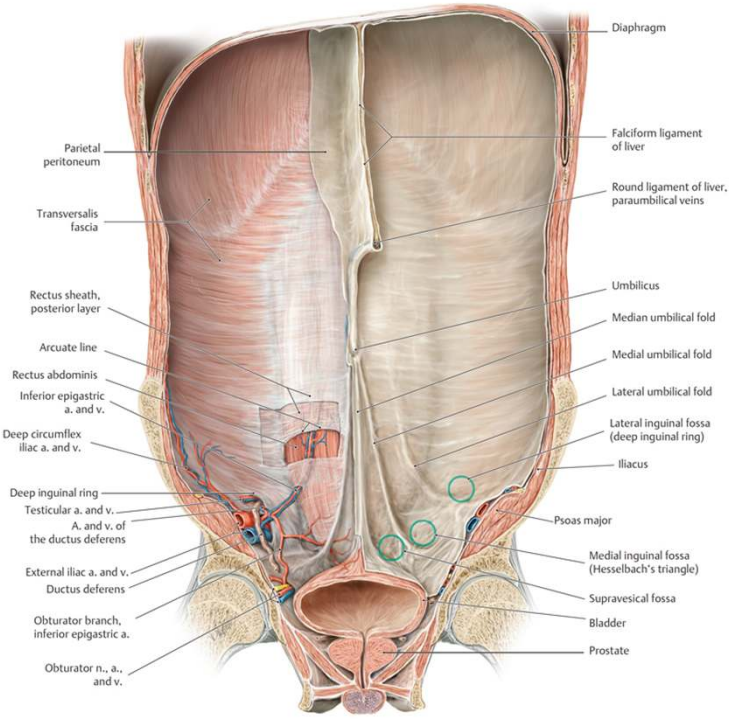


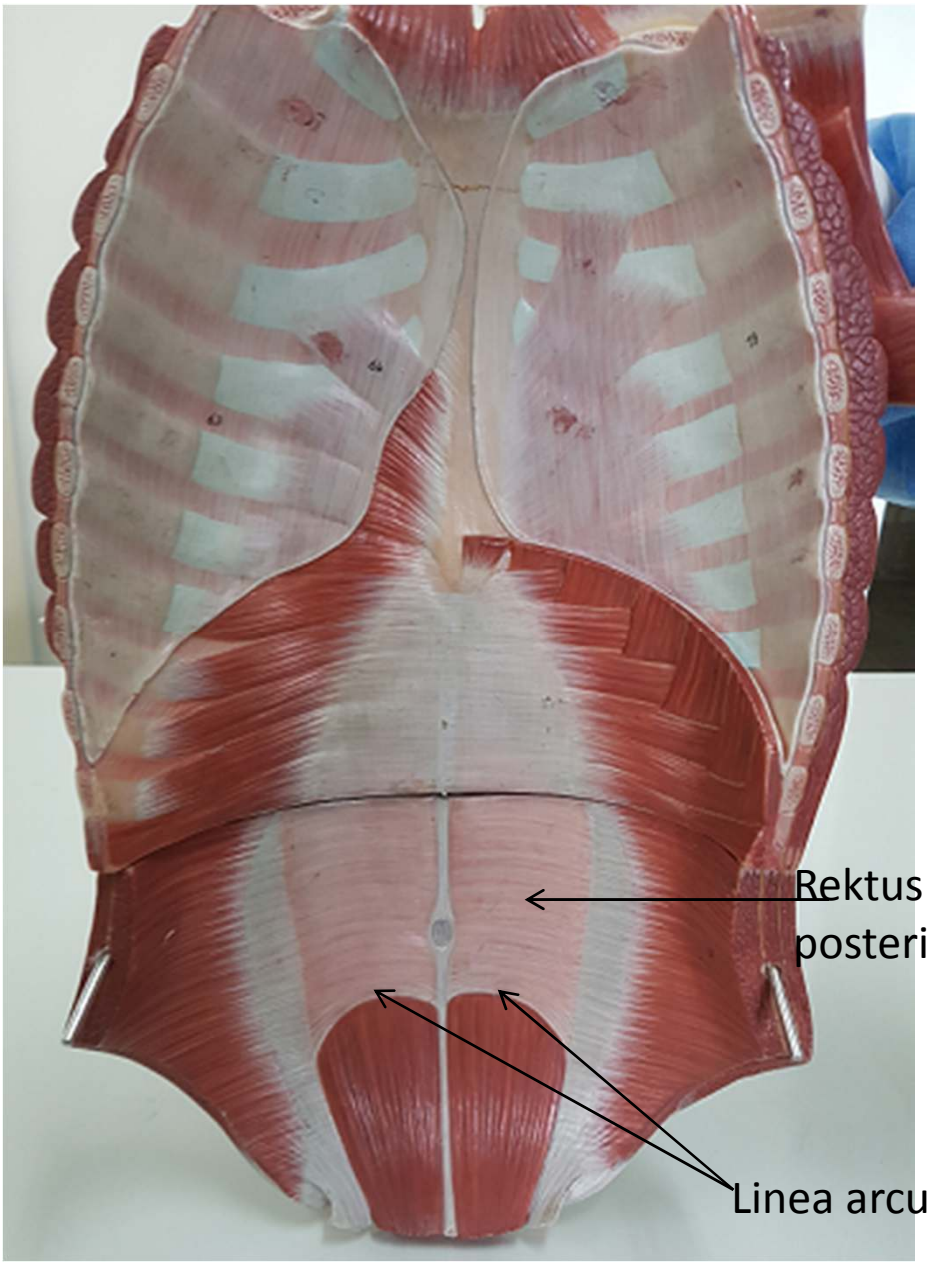
Kasık kanalının yüzeysel (eksternal) ağzı m. obliquus externus abdominis aponerozu içerisinde yer alır



KARIN ÖN DUVARI İÇ YÜZÜ

Plikaları, bu plikaları yapan oluşumları ve plikalar arasında şekillenen fossa'ları İYİ ÖĞRENİN





KONTROL LİSTESİ

Kaslar

- Musculus obliquus externus abdominis
- Musculuc obliquus internus abdominis
- Musculus transversus abdominis
- Musculus rectus abdominis
- Musculus pyramidalis
- Musculus iliacus

Damarlar

- Arteria epigastrica inferior
- Vena epigastrica inferior
- Arteria epigastrica superior
- Vena epigastrica superior
- Arteria phrenica inferior
- Arteriae lumbales
- Arteria sacralis media
- Truncus coeliacus
- Arteria mesenterica superior
- Arteria mesenterica inferior
- Arteria suprarenalis media
- Arteria renalis

Sinirler

- Nervus intercostalis ramii cutanei abdominalis
- **Plexus lumbalis**
    - Nervus iliohypogastricus
    - Nervus ilioinguinalis
    - Nervus genitofemoralis
    - Nervus cutaneus femoris lateralis
    - Nervus obturatorius
    - Nervus femoralis

Fascia ve ligamentler

- Fascia superficialis
  (Tela subcutanea abdominis)
- Aponeurosis musculi obliqui externi
- Aponeurosis musculi obliqui interni
- **Vagina musculi recti abdominis**
  - **Lamina anterior**
  - **Lamina posterior**
- Fascia transversalis
- Peritoneum
- Ligamentum inguinale

Diğer oluşumlar

- Umblicus
- **Anulus inguinalis superficialis**
- **Anulus inguinalis profunda**
- **Intersectiones tendinea**
- **Linea alba**
- **Linea semilunaris**
- **Linea arcuata(semicircularis**)
- **Plica umbilicalis mediana**
- **Plica umbilicalis medialis**
- **Plica umbilicalis lateralis**