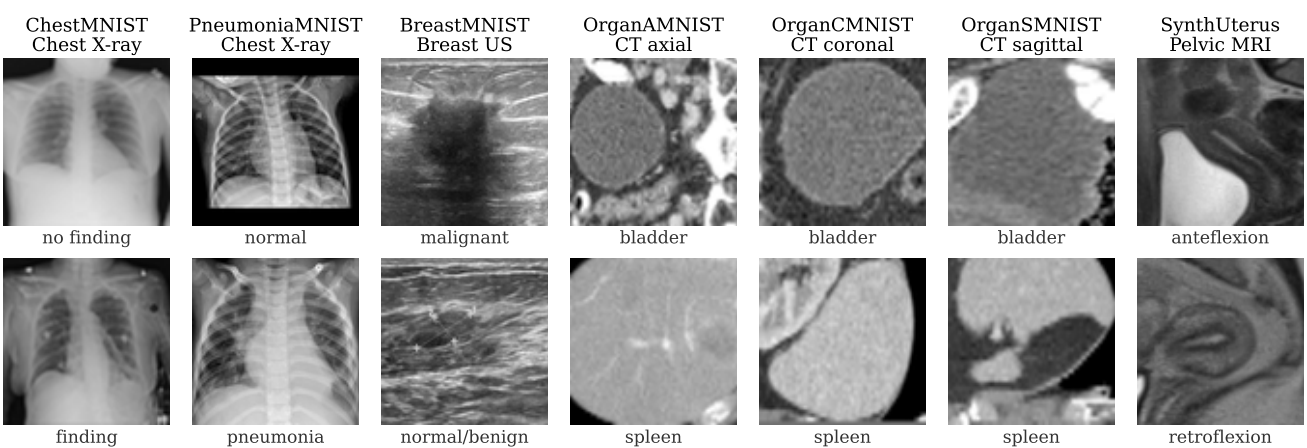

ChestMNIST
Chest X-ray
PneumoniaMNIST
Chest X-ray
BreastMNIST
Breast US
OrganAMNIST
CT axial
OrganCMNIST
CT coronal
OrganSMNIST
CT sagittal
SynthUterus
Pelvic MRI
no finding
normal
malignant
bladder
bladder
bladder
anteflexion
finding
pneumonia
normal/benign
spleen
spleen
spleen
retroflexion