

TIRUPATI MEDICAL CENTRE
C-10 Shivalik PANCHSHEEL GITANJALI ROAD NEW DELHI
PH:26680759,26680393

Patient ID: 2013060001
Name: Vibhor Gupta
Age: 29 Years
Sex: M

Date: 06-Jun-2013
Study: ENDOSCOPY
Ref By:
Examined By: Dr. Ashok Gupta

GASTROENDOSCOPY REPORT

Instrument Used : Olympus fibrogastroendoscope (Japanese)

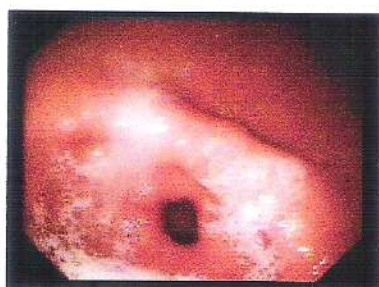

Pylorus

Oesophagus: No oesophagitis changes seen in upper, middle & lower 1/3rd of oesophagus. No oesophageal ulcer or any obstructive lesion seen. No hiatus hernia. Cardia is normal. No GERD present.

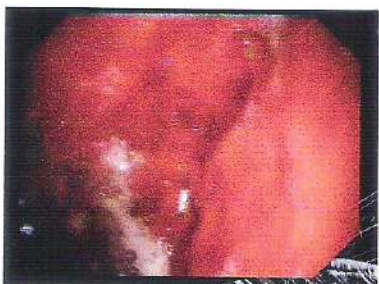

Gastric Ulcer

Stomach: Gastric ulcer with gastritis changes seen in fundal region of stomach. No SOL seen. Mucosal folds are normal.

Pylorus : Normal.

Duodenum: No Duodenal Ulcer or duodenitis changes seen in duodenum.



Gastritis

Impression : Gastric Ulcer with Gastritis on upper GI endoscopy.



Cardia



Dr. Ashok Gupta