

Diabetic Retinopathy Screening Report

Automated analysis to support clinical decision-making

Patient Information

Name	Patient ID	Age	Sex	Diabetes Duration
Jane Doe	P0003	54 years	F	12 years

Screening Result

Parameter	Right Eye (OD)	Left Eye (OS)
DR Grade	Level 3 - Severe NPDR	Level 2 - Moderate NPDR
Referral Decision	REFER	REFER
DME	Not assessed	Not assessed

Fundus Analysis

Right Eye (OD)	Original	Enhanced	Grad-CAM	Detected lesions Microaneurysms Hemorrhages Hard exudates
				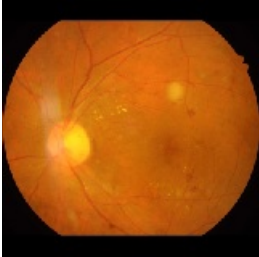 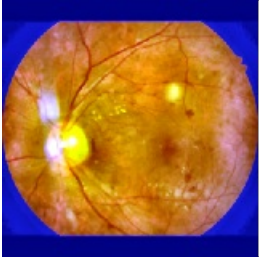 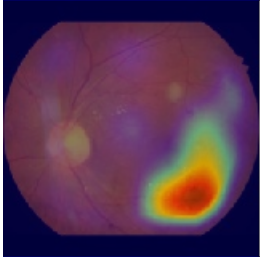 AI confidence 50%
				Image quality Good
Left Eye (OS)	Original	Enhanced	Grad-CAM	Detected lesions Hard exudates Neovascularization
				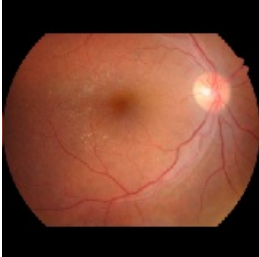 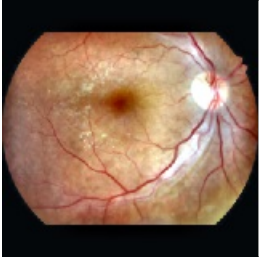 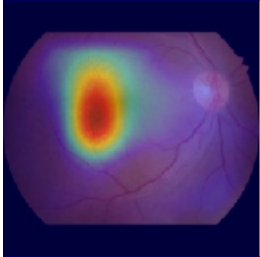 AI confidence 42%
				Image quality Good