case_00026 - Cyst view (axial z=196)

GT (all)



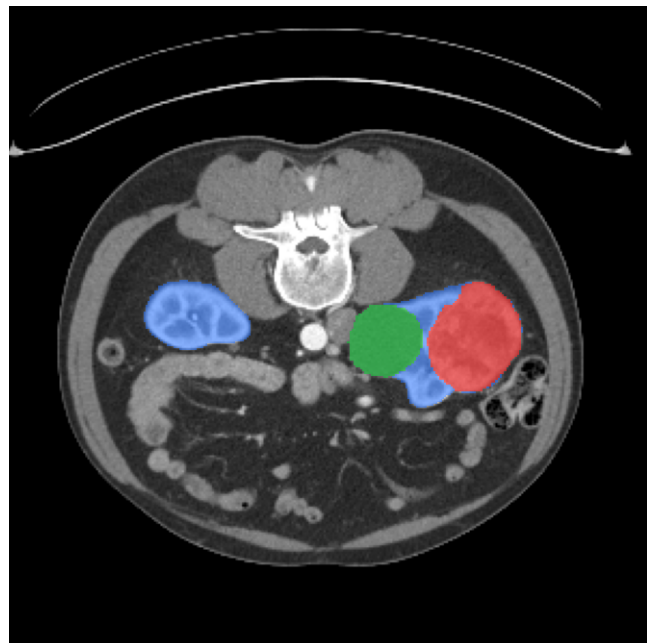

GT Kidney



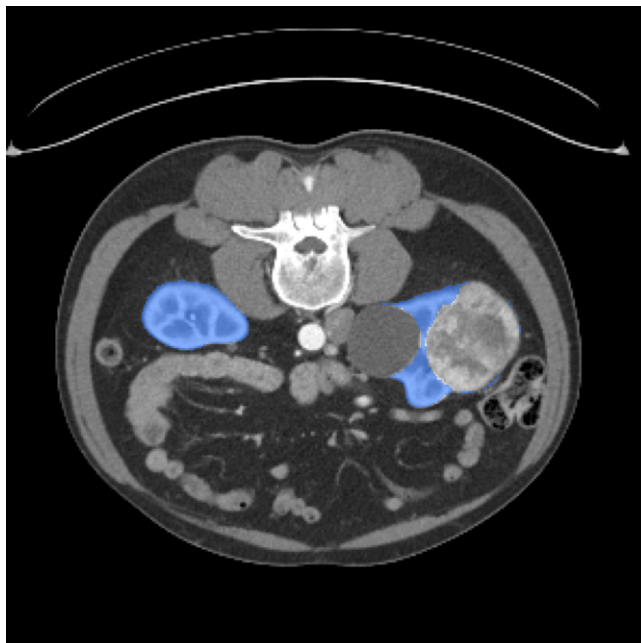

GT Tumor



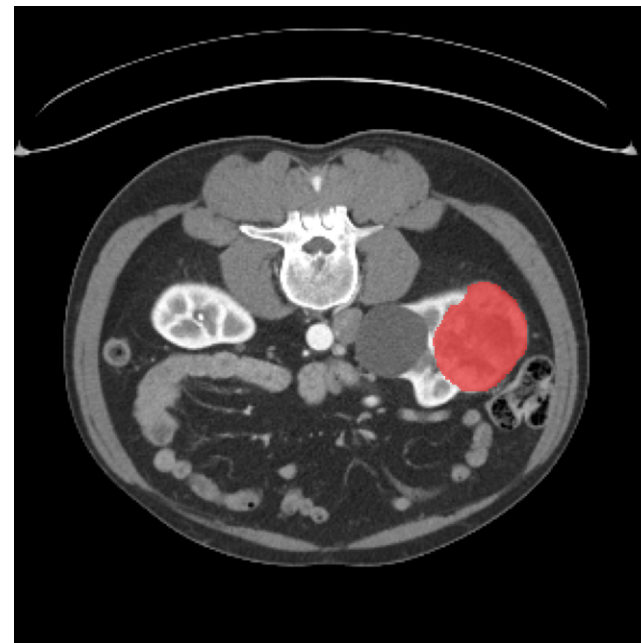

GT Cyst



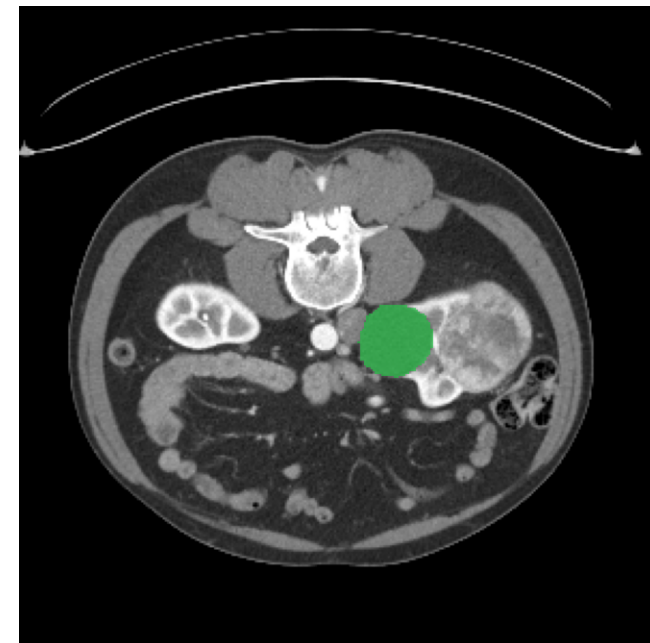

Pred (all)



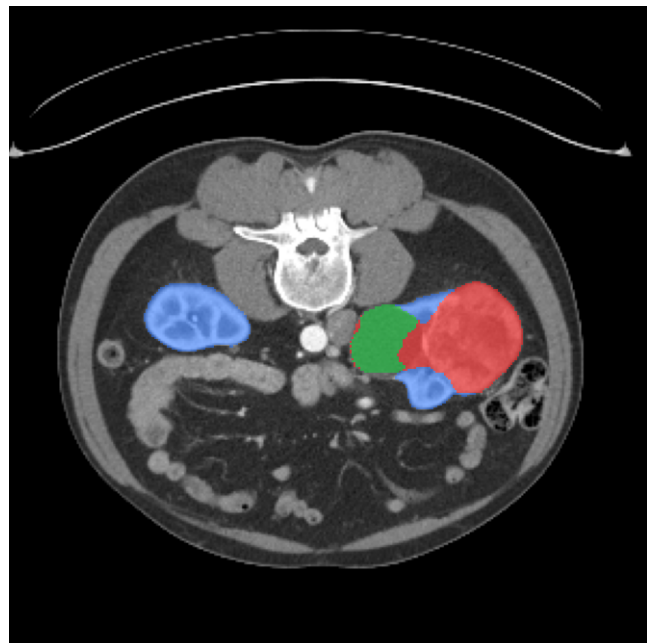

Pred Kidney (Dice=0.931)



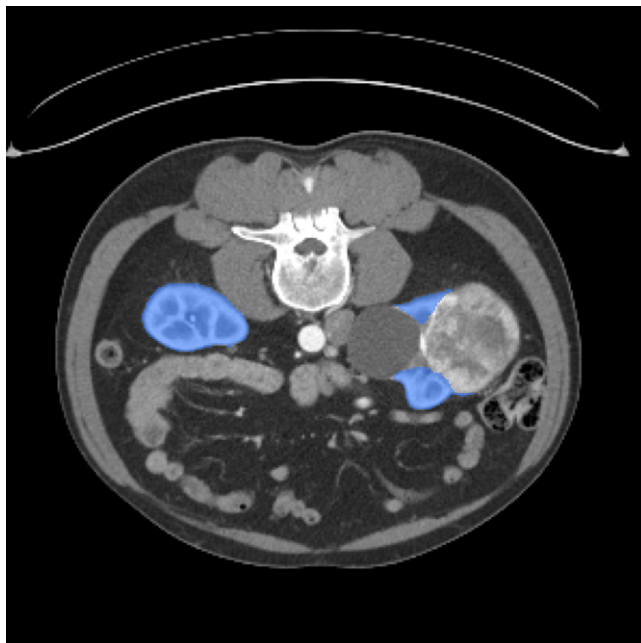

Pred Tumor (Dice=0.890)



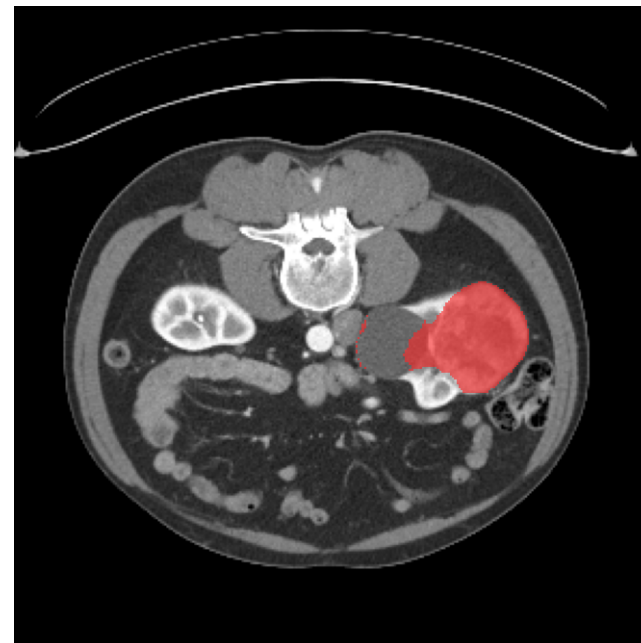

Pred Cyst (Dice=0.877)

