case_00051 - Cyst view (axial z=86)

GT (all)



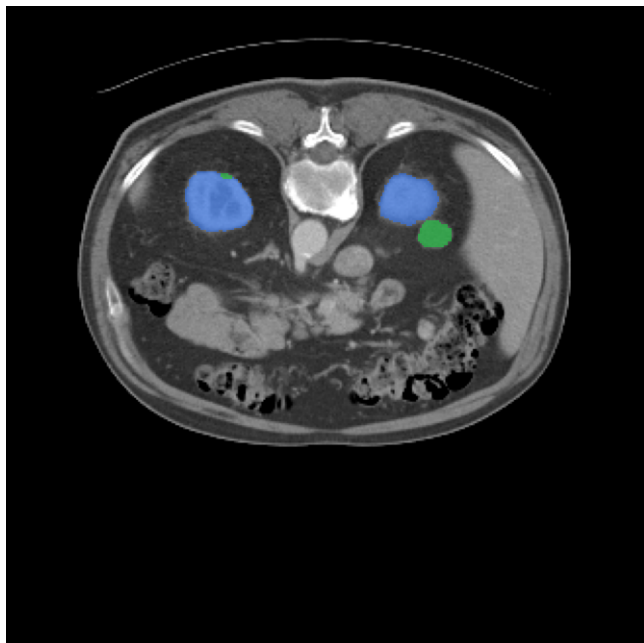

GT Kidney



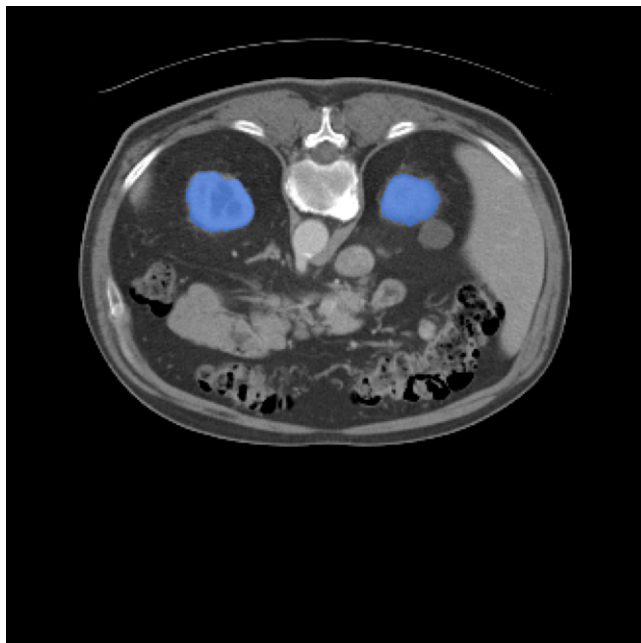

GT Tumor



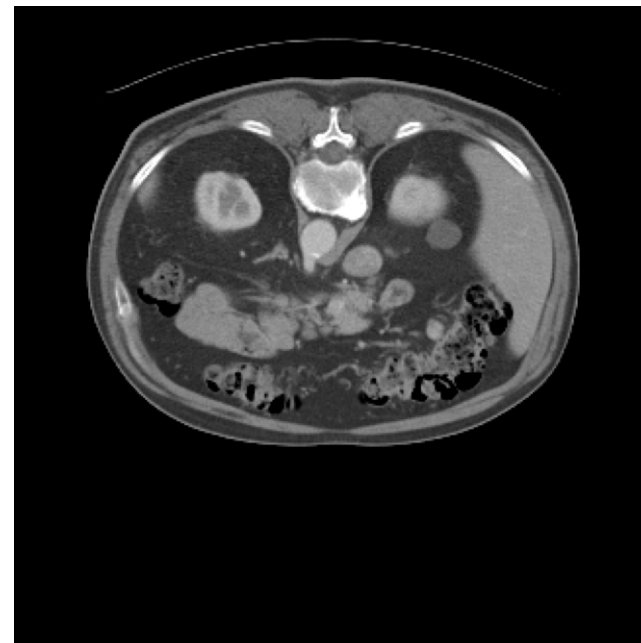

GT Cyst



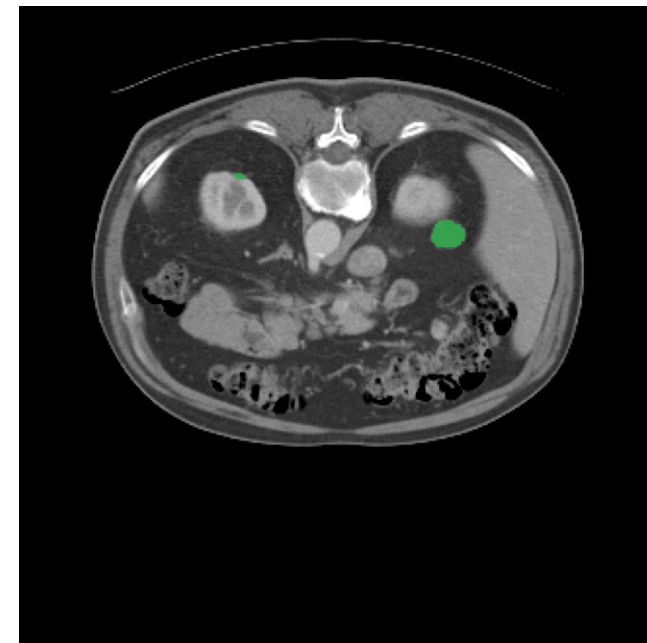

Pred (all)



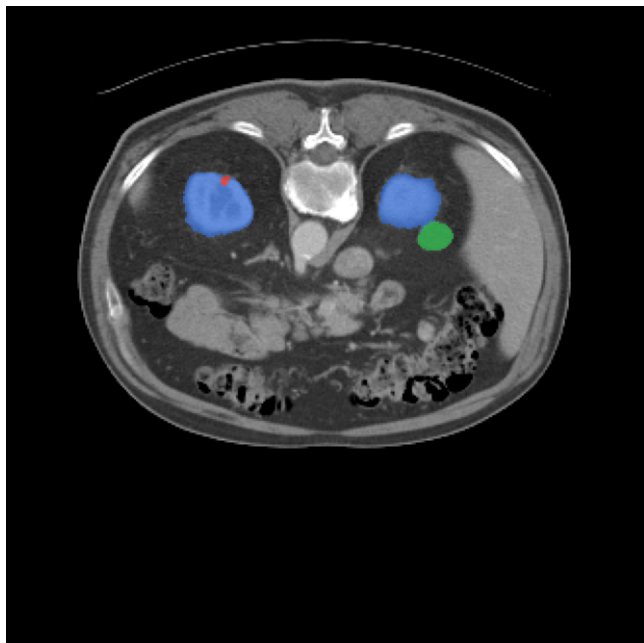

Pred Kidney (Dice=0.940)



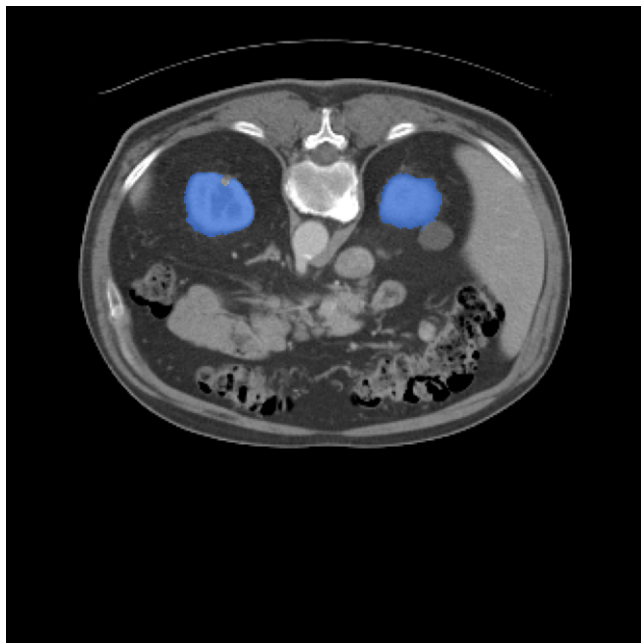

Pred Tumor (Dice=0.818)



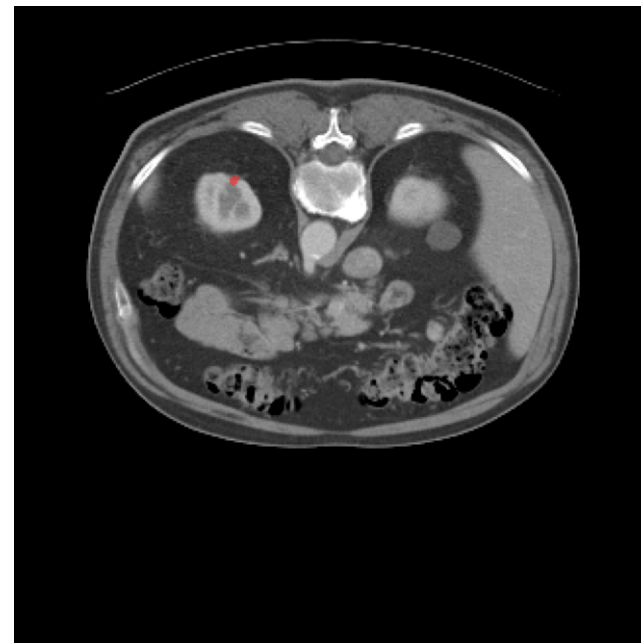

Pred Cyst (Dice=0.857)

