case_00060 - Cyst view (axial z=214)

GT (all)



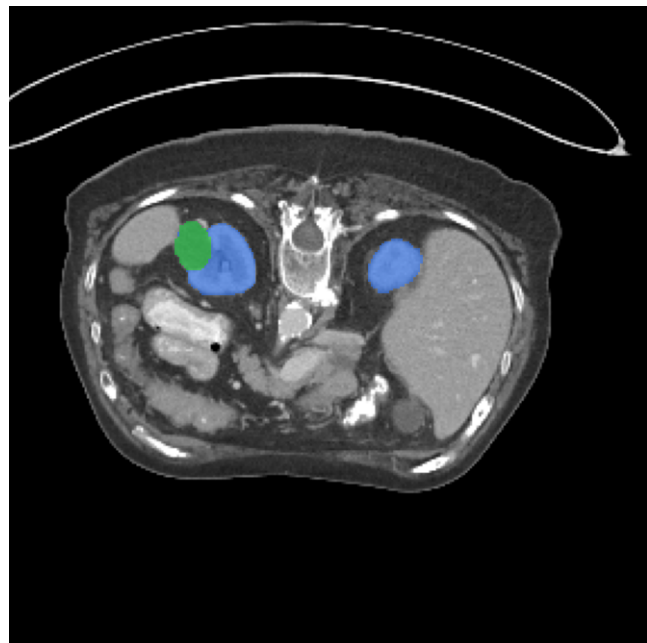

GT Kidney



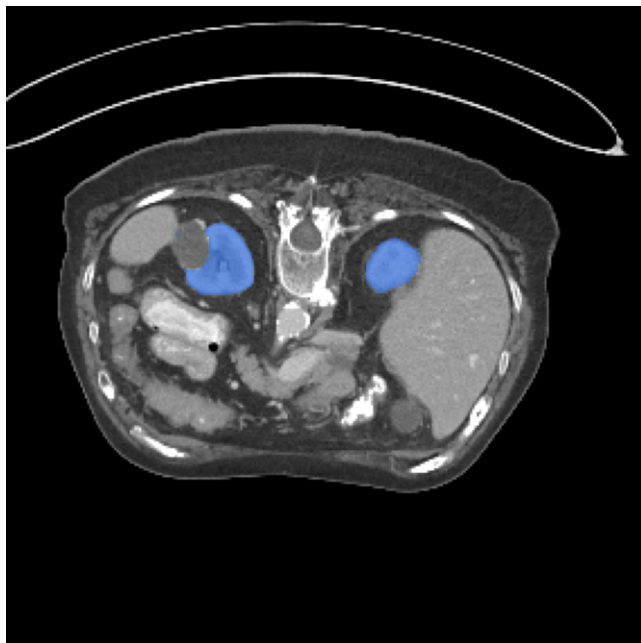

GT Tumor



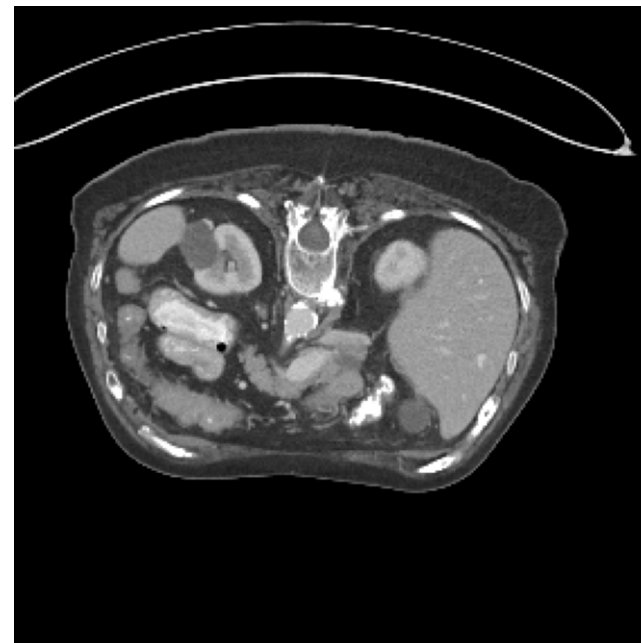

GT Cyst



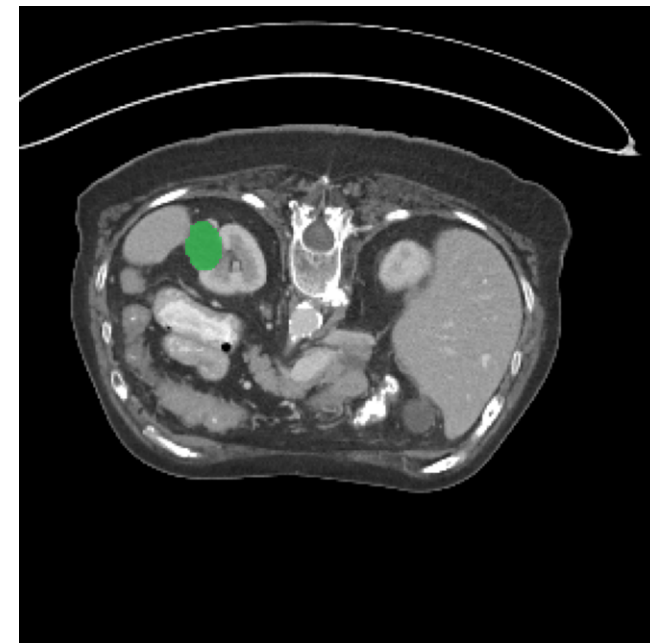

Pred (all)



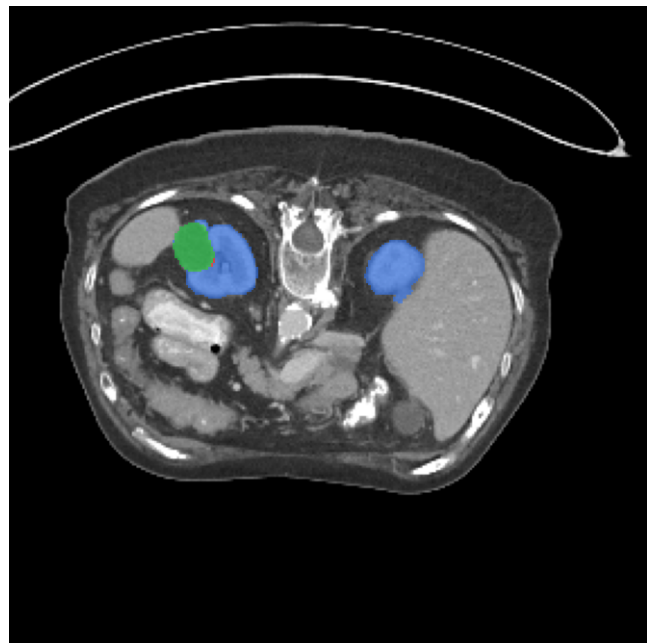

Pred Kidney (Dice=0.911)



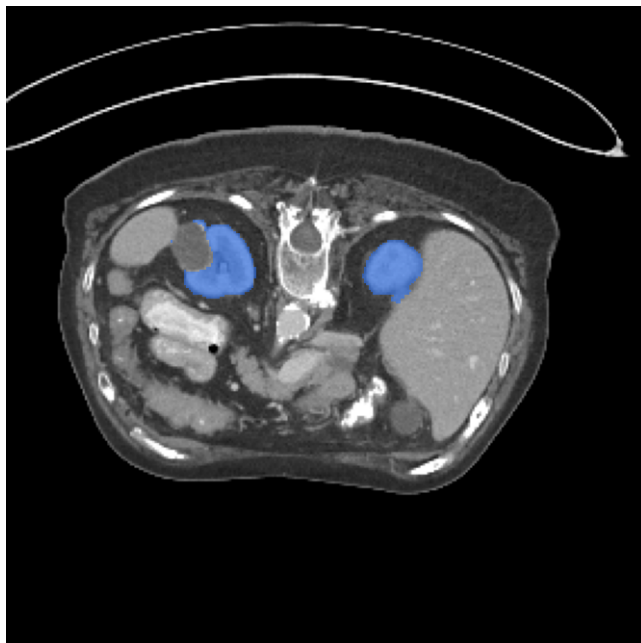

Pred Tumor (Dice=0.869)



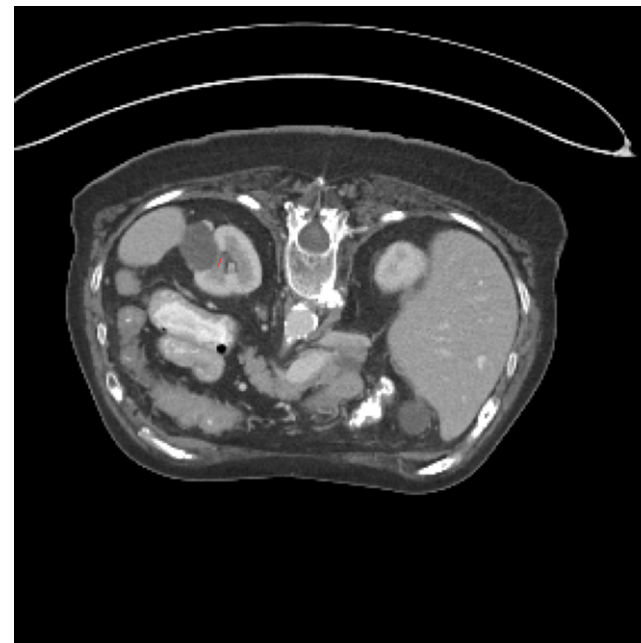

Pred Cyst (Dice=0.870)

