case_00027 - Kidney view (axial z=131)

GT (all)



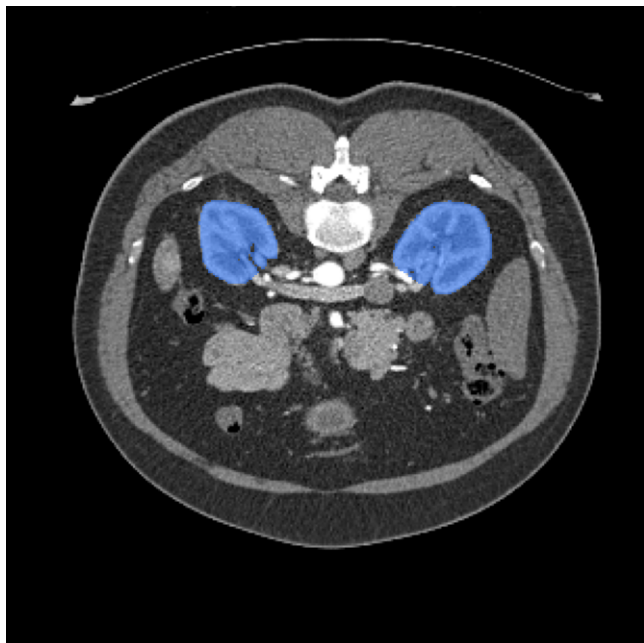

GT Kidney



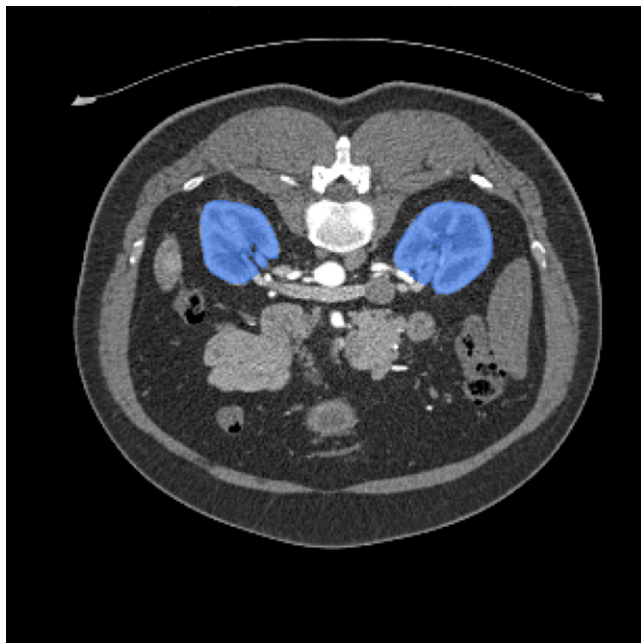

GT Tumor



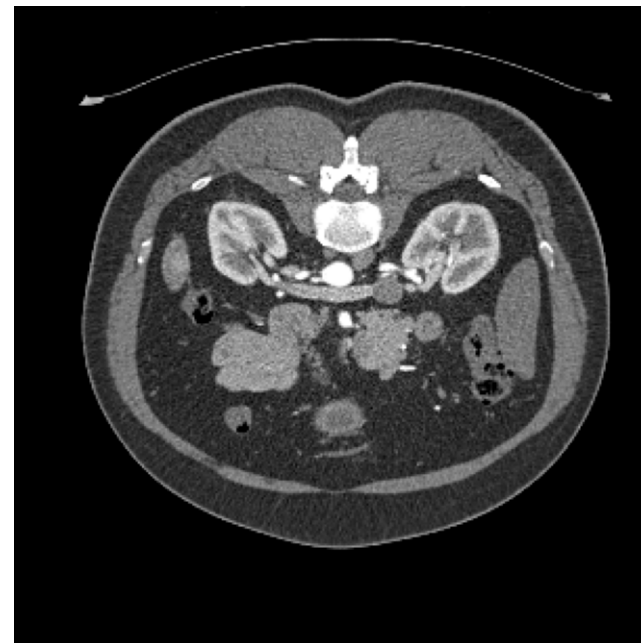

GT Cyst



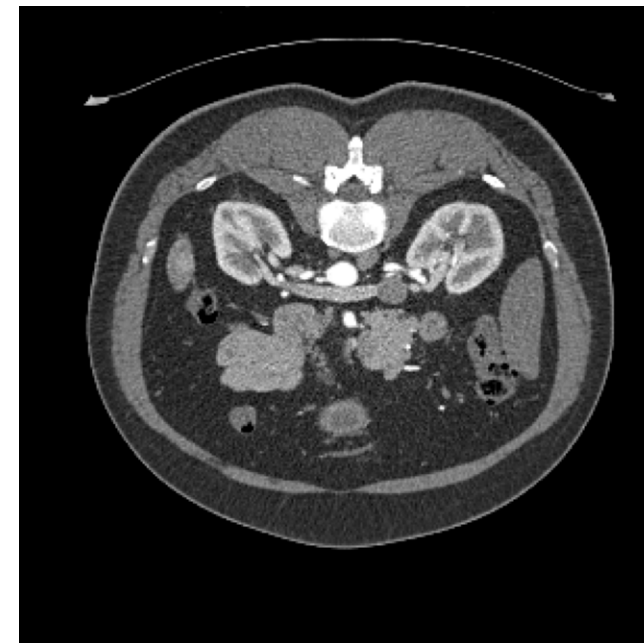

Pred (all)



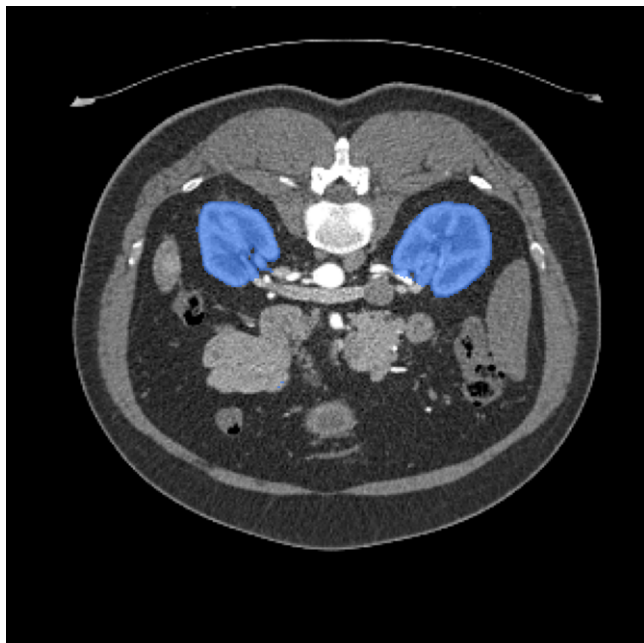

Pred Kidney (Dice=0.961)



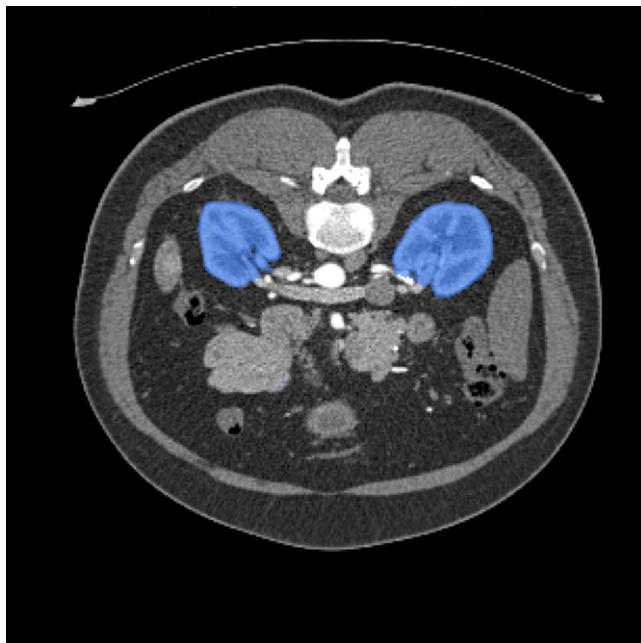

Pred Tumor (Dice=0.767)



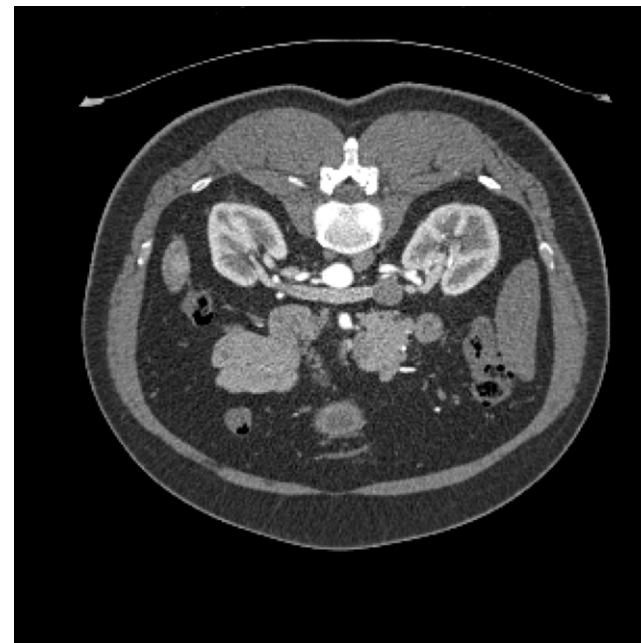

Pred Cyst (Dice=0.888)

