case_00043 - Kidney view (axial z=225)

GT (all)



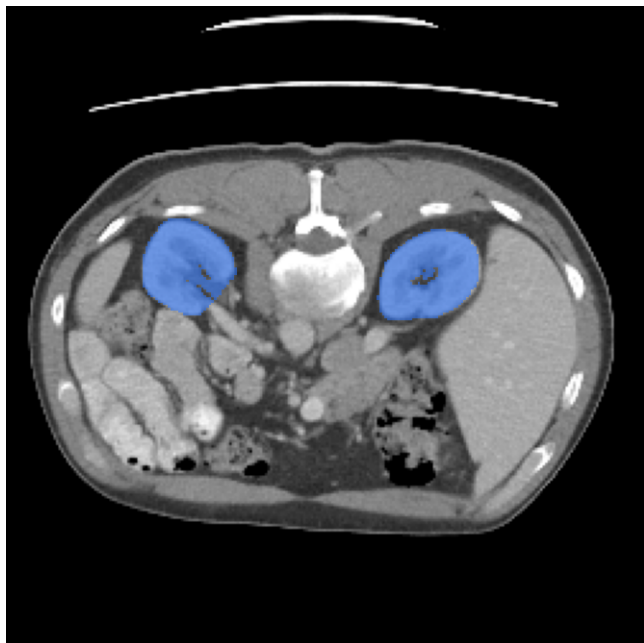

GT Kidney



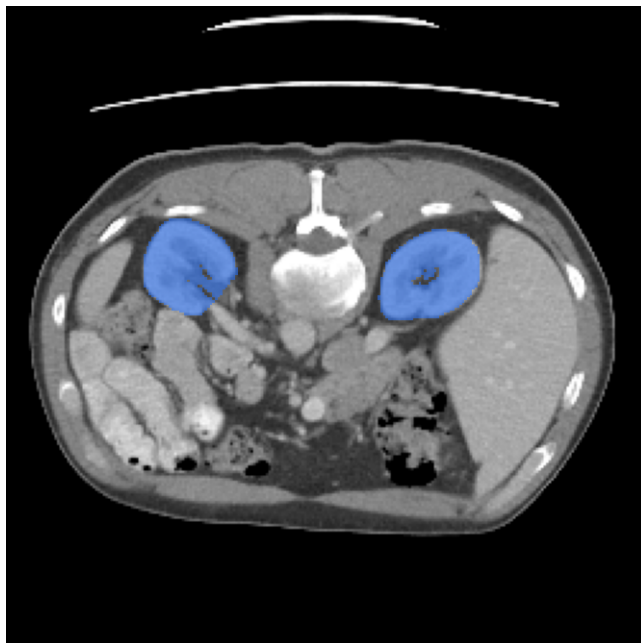

GT Tumor



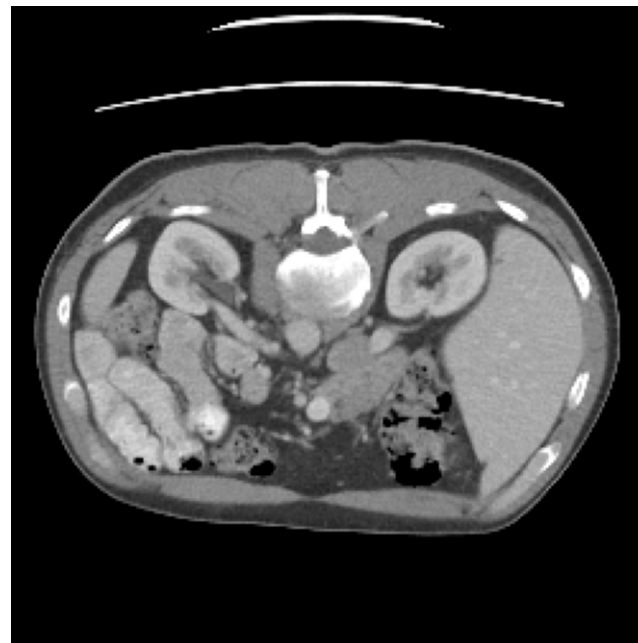

GT Cyst



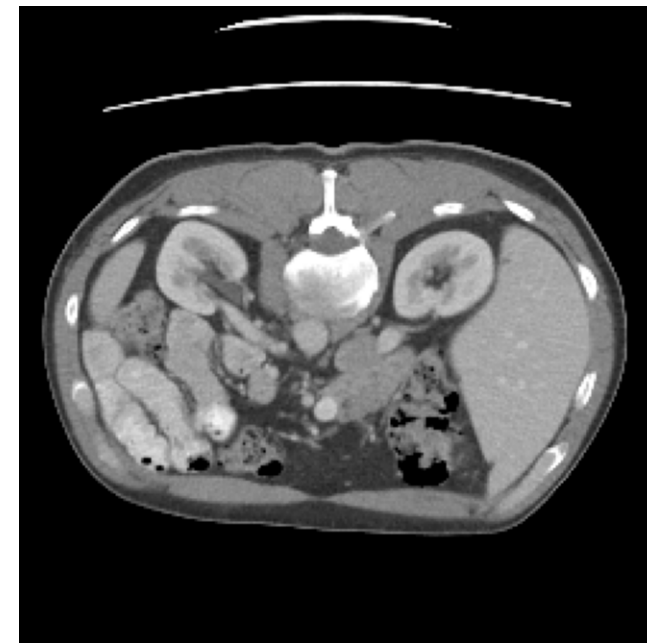

Pred (all)



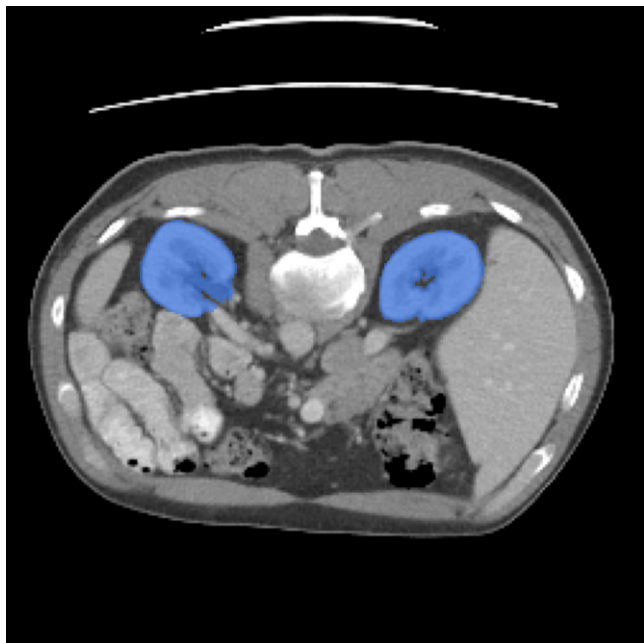

Pred Kidney (Dice=0.964)



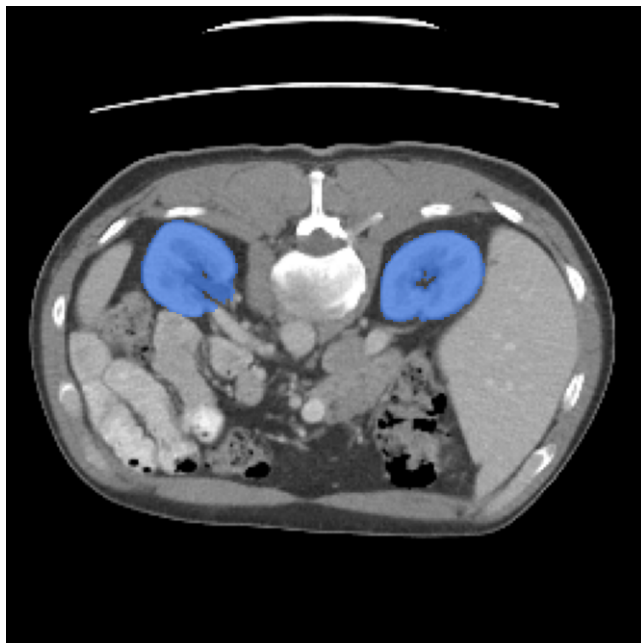

Pred Tumor (Dice=0.658)



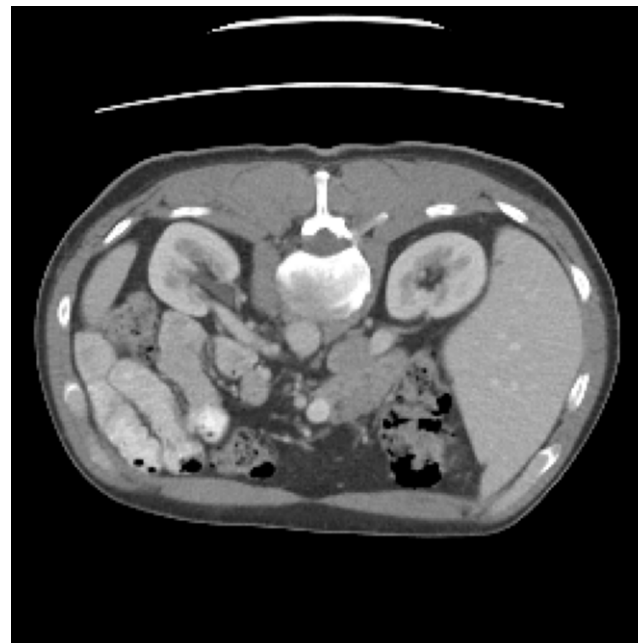

Pred Cyst (Dice=nan)

