case_00050 - Kidney view (axial z=98)

GT (all)



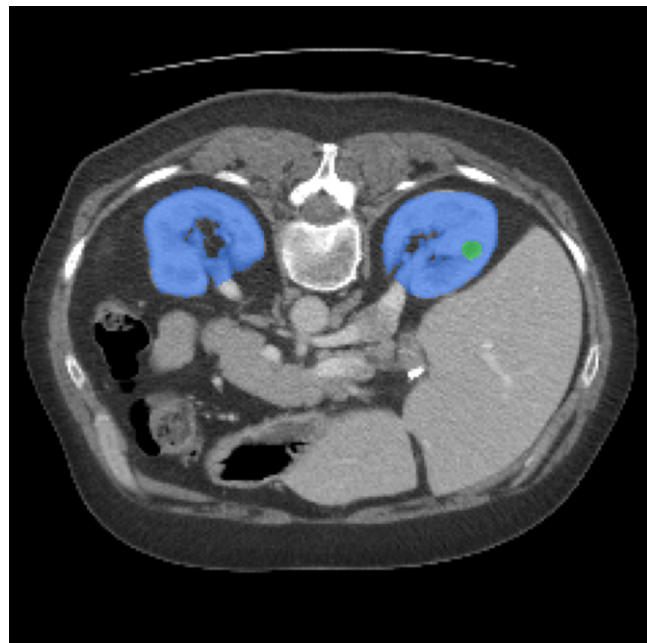

GT Kidney



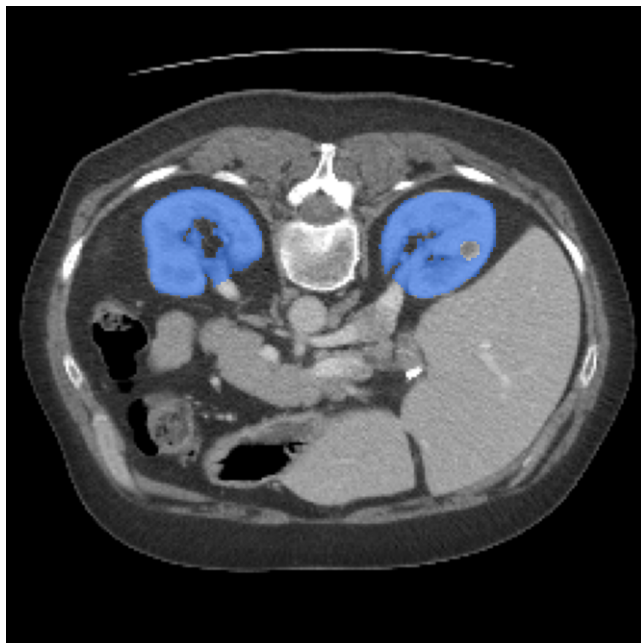

GT Tumor



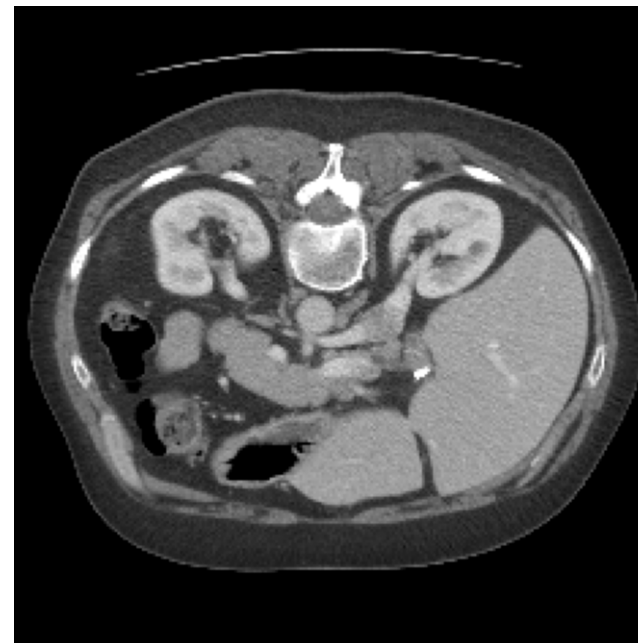

GT Cyst



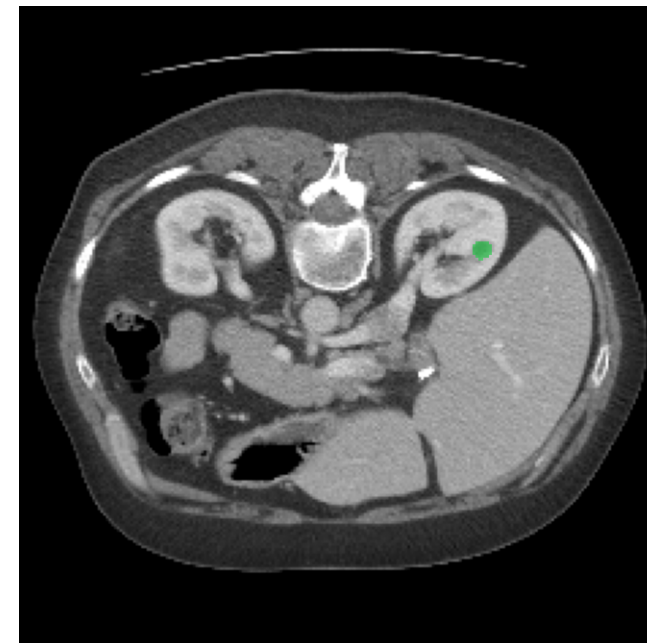

Pred (all)



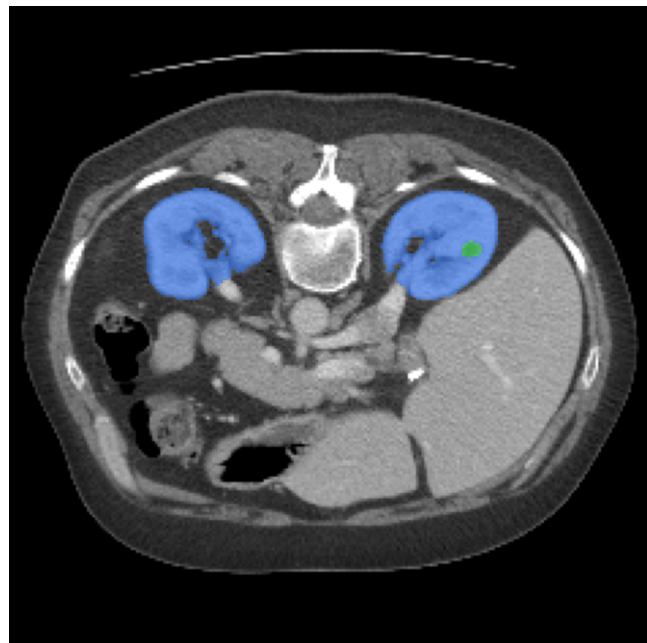

Pred Kidney (Dice=0.965)



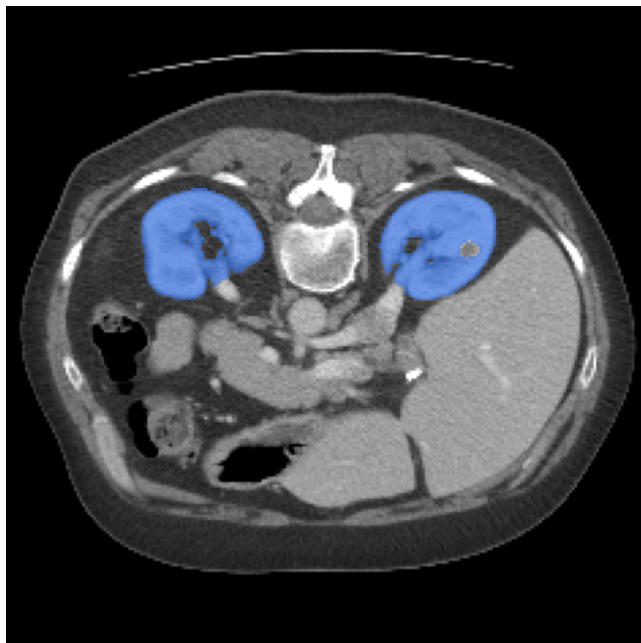

Pred Tumor (Dice=0.636)



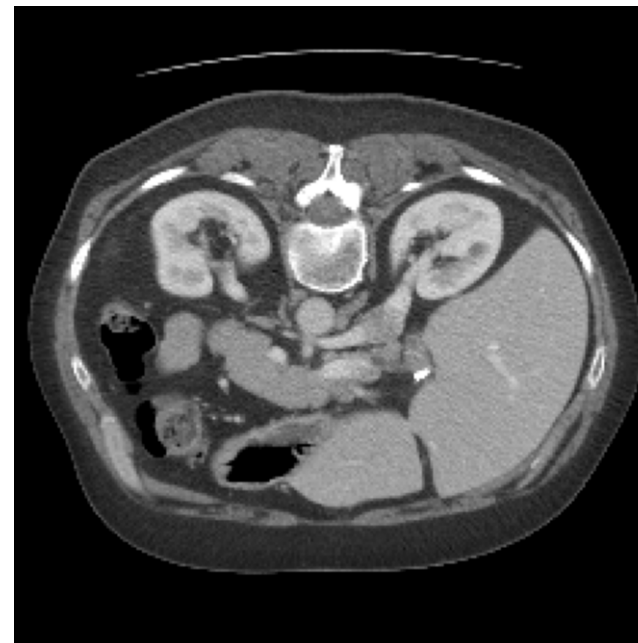

Pred Cyst (Dice=0.690)

