case_00072 - Kidney view (axial z=186)

GT (all)



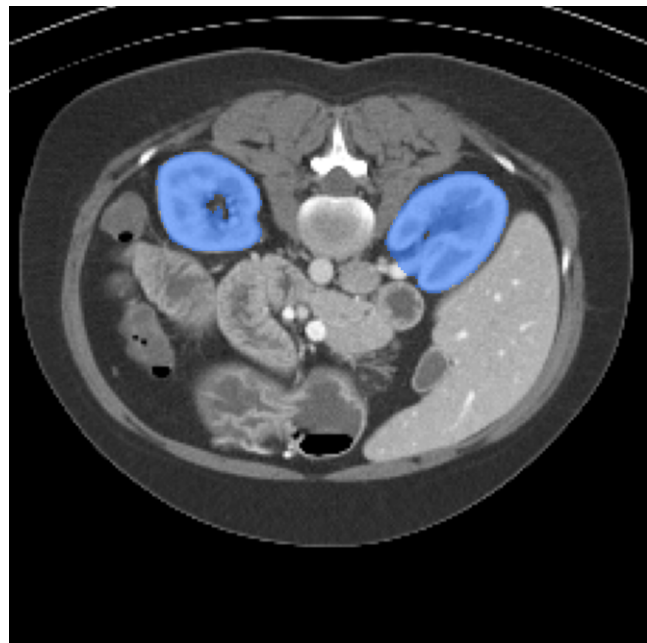

GT Kidney



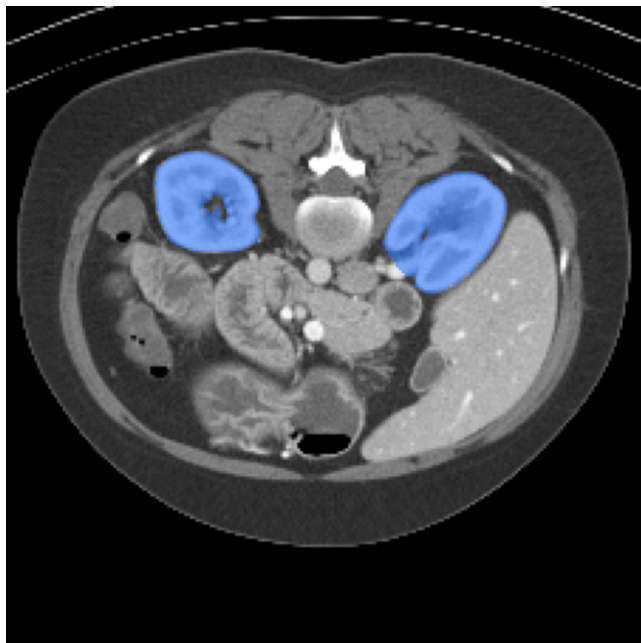

GT Tumor



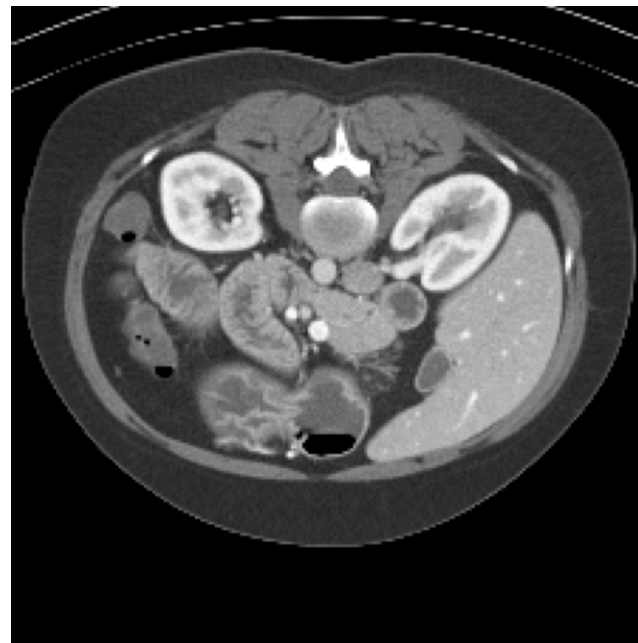

GT Cyst



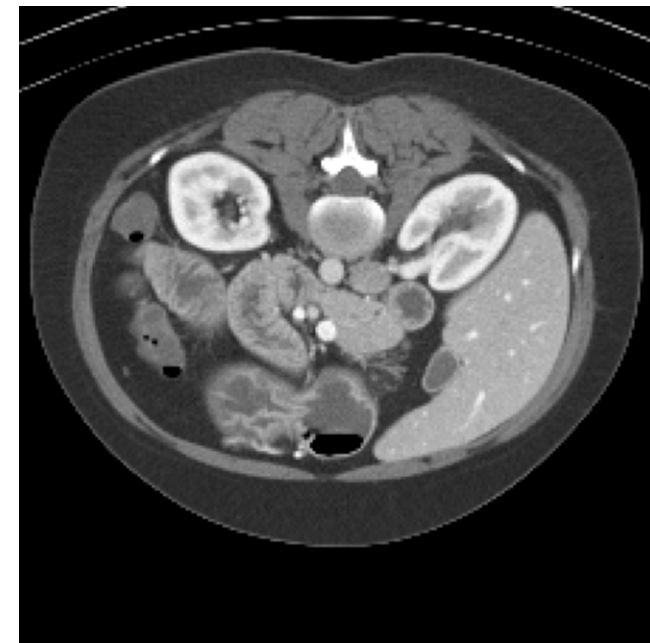

Pred (all)



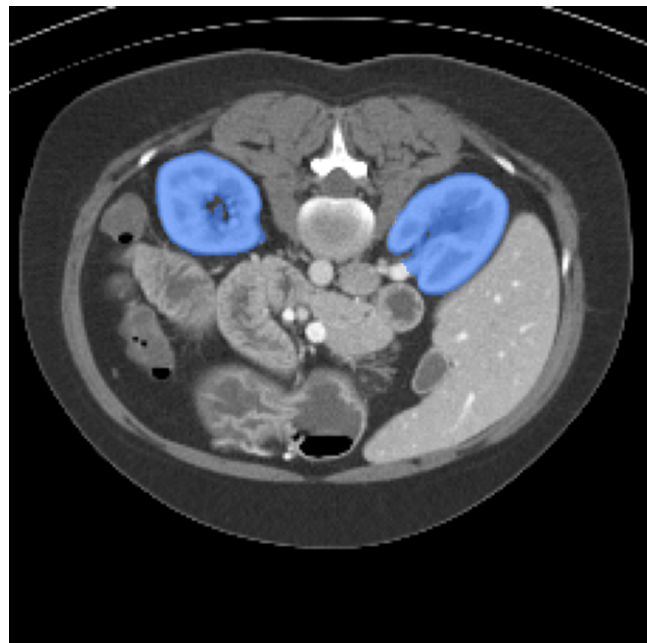

Pred Kidney (Dice=0.970)



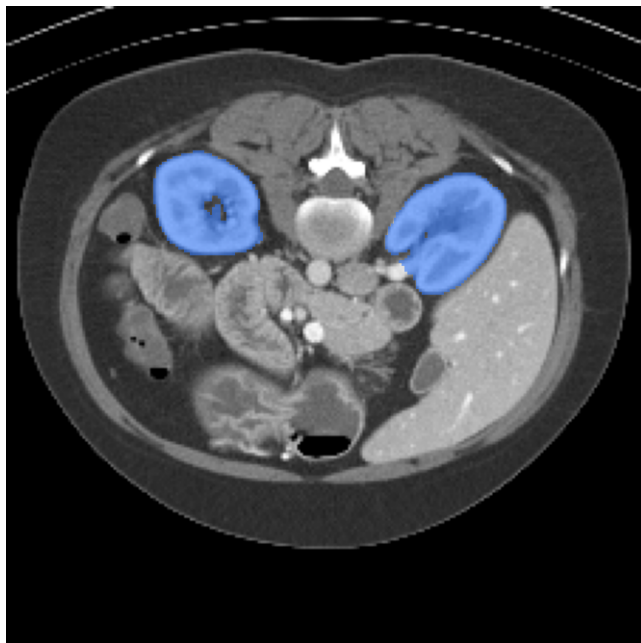

Pred Tumor (Dice=0.454)



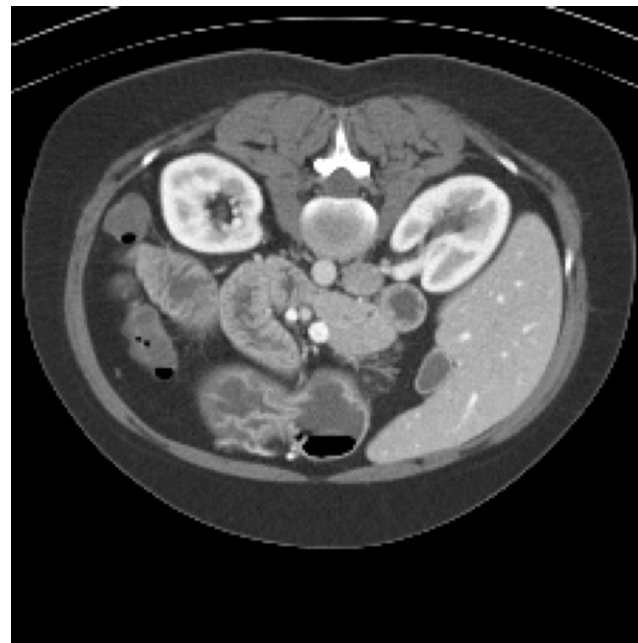

Pred Cyst (Dice=0.000)

