case_00024 - Tumor view (axial z=152)

GT (all)



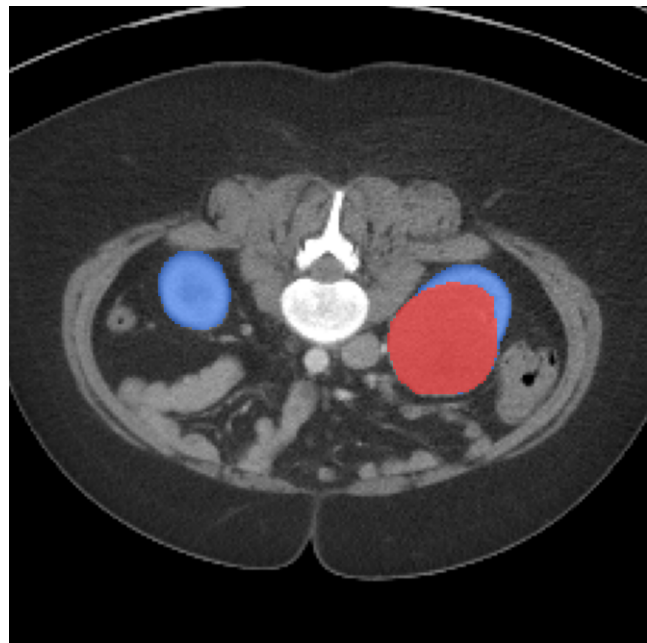

GT Kidney



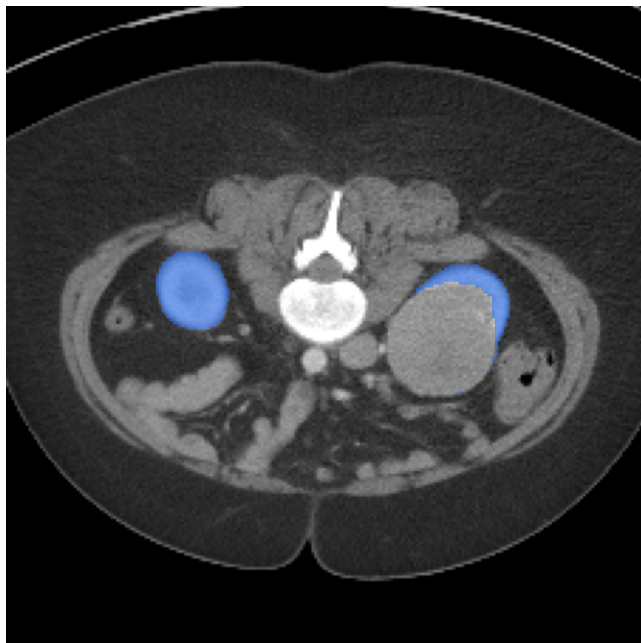

GT Tumor



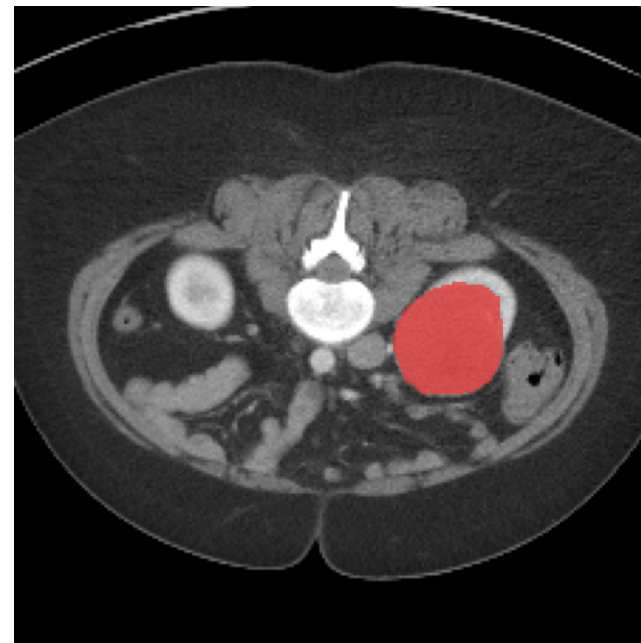

GT Cyst



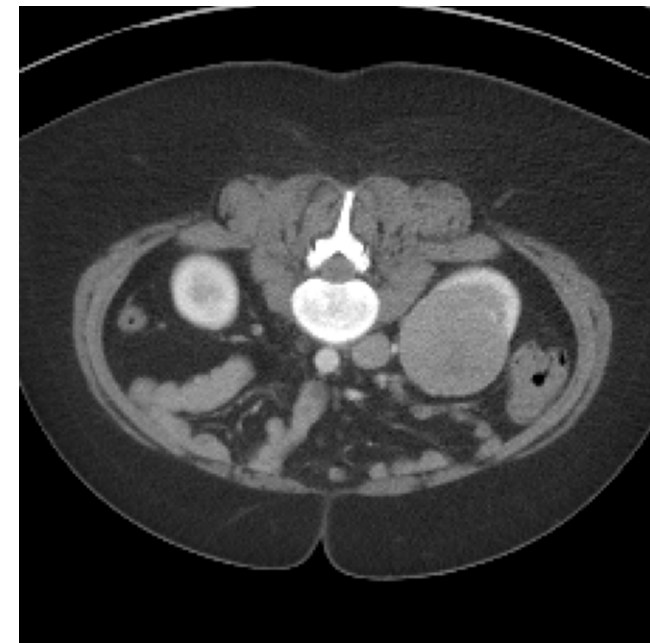

Pred (all)



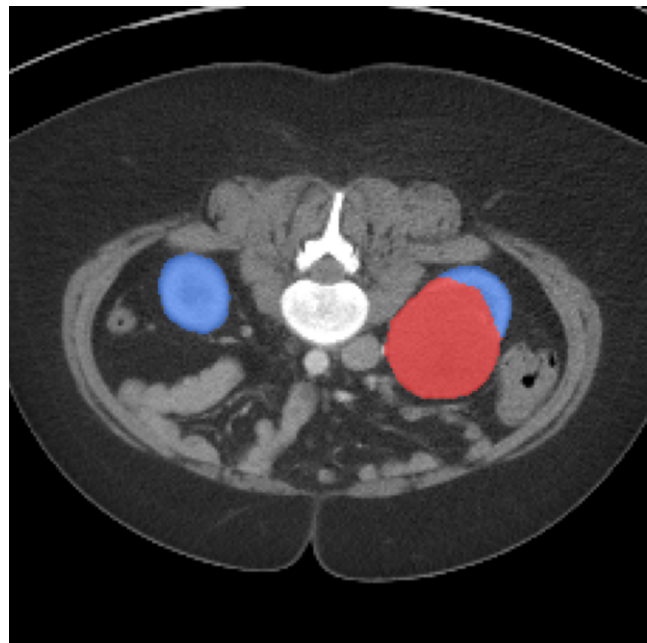

Pred Kidney (Dice=0.949)



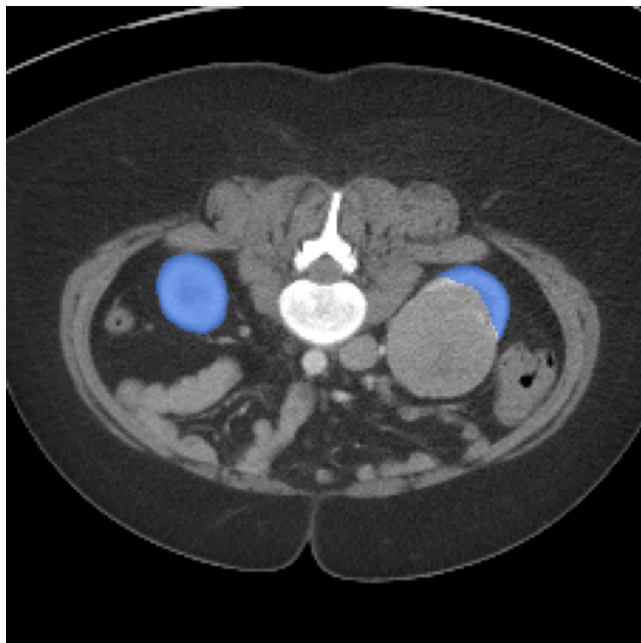

Pred Tumor (Dice=0.945)



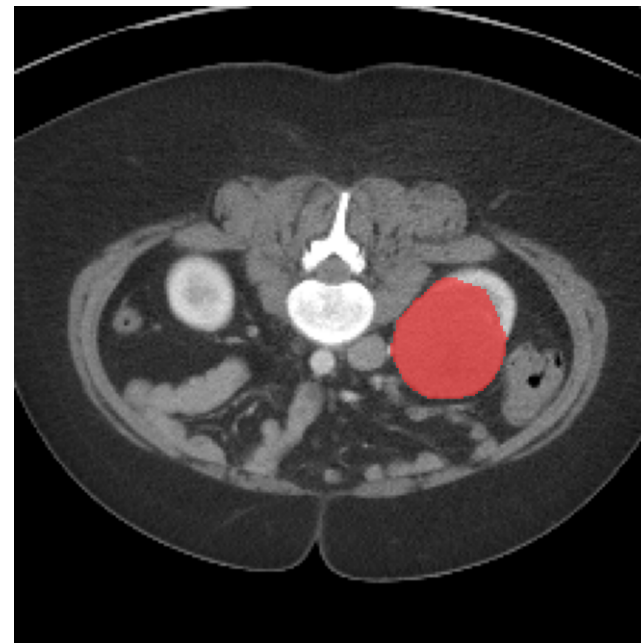

Pred Cyst (Dice=nan)

