case_00025 - Tumor view (axial z=80)

GT (all)



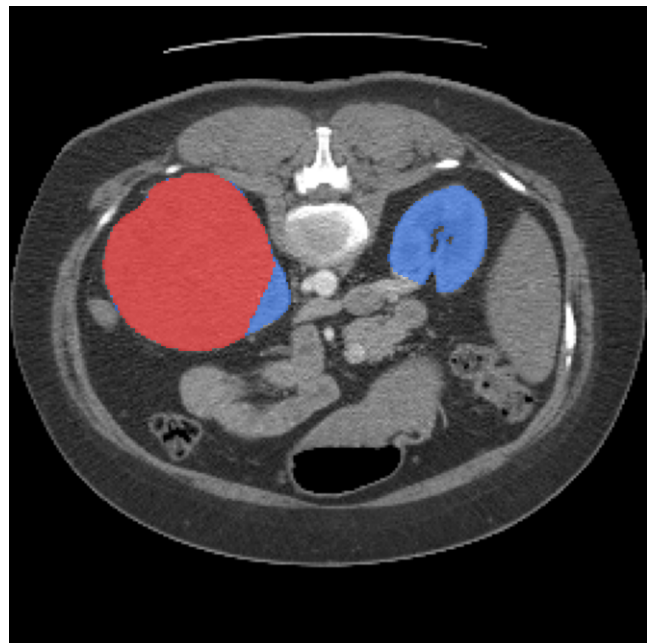

GT Kidney



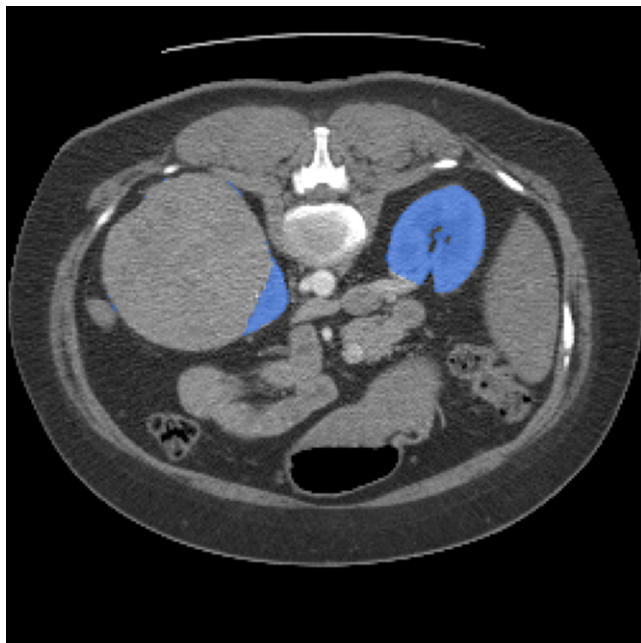

GT Tumor



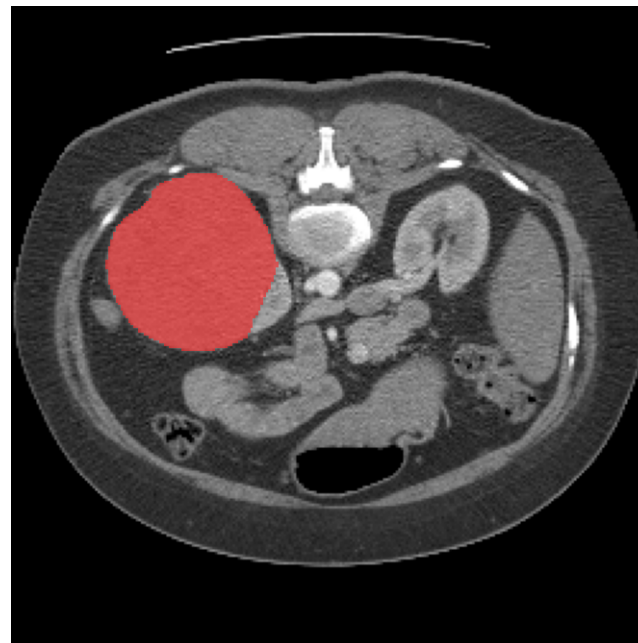

GT Cyst



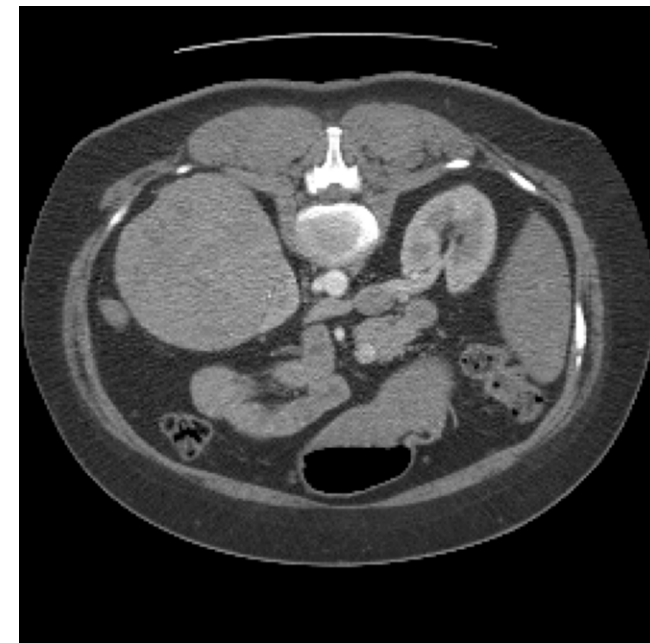

Pred (all)



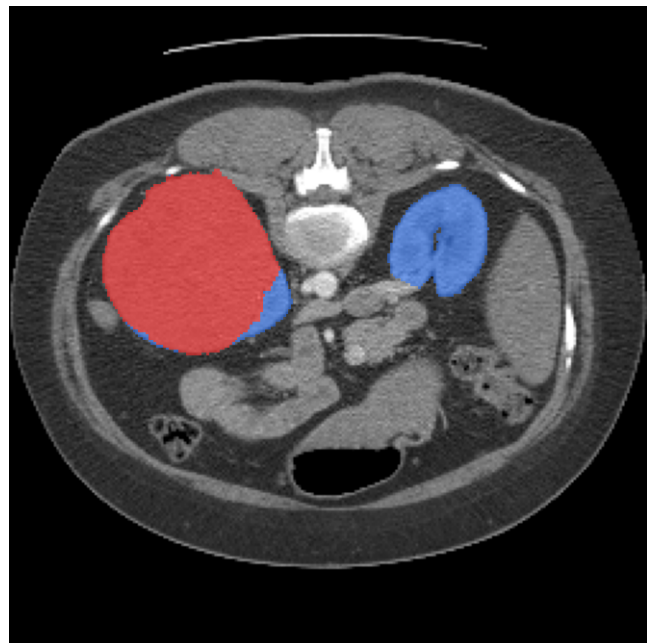

Pred Kidney (Dice=0.915)



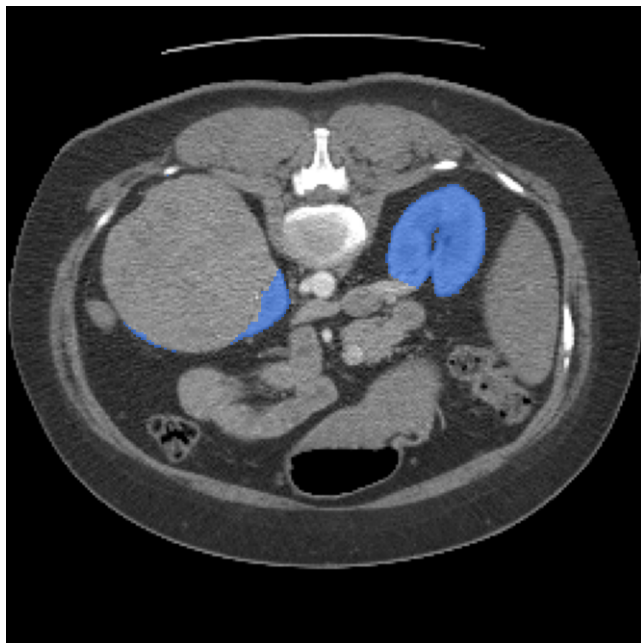

Pred Tumor (Dice=0.956)



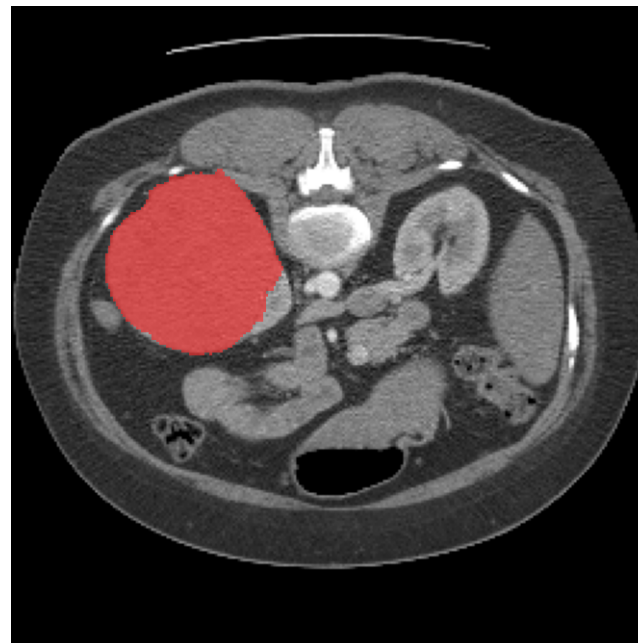

Pred Cyst (Dice=nan)

