case_00030 - Tumor view (axial z=59)

GT (all)



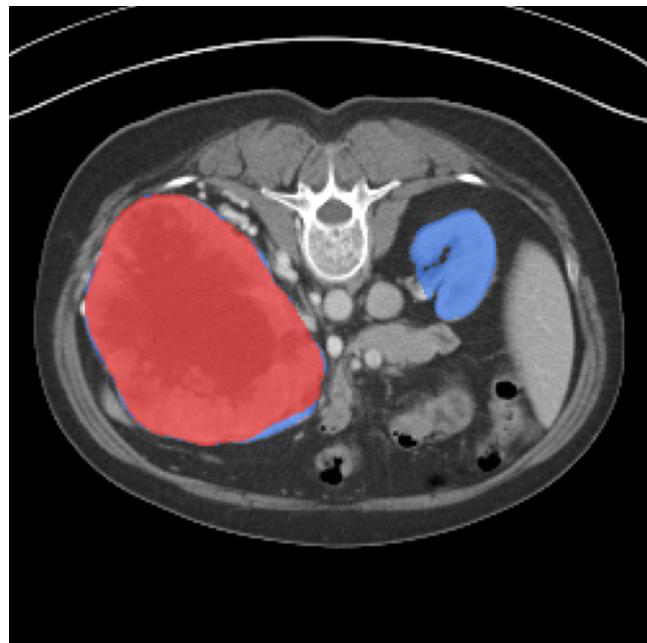

GT Kidney



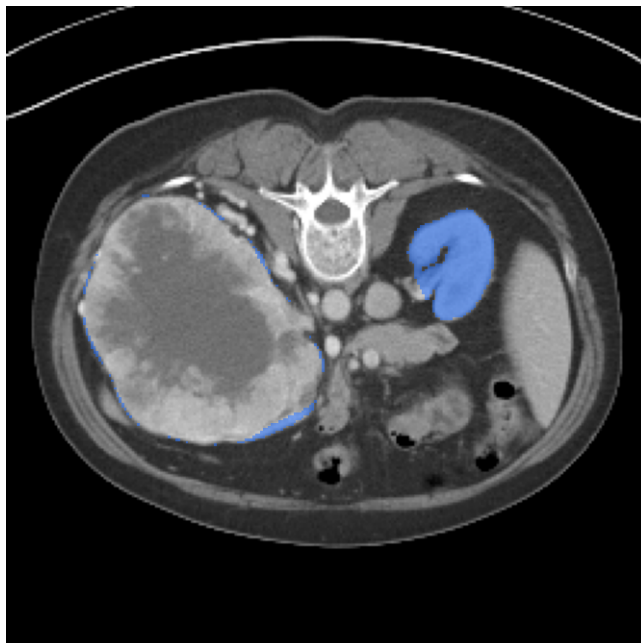

GT Tumor



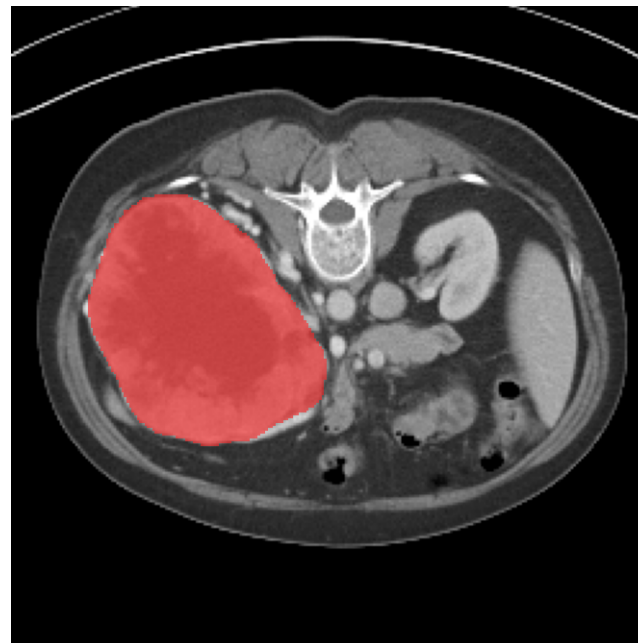

GT Cyst



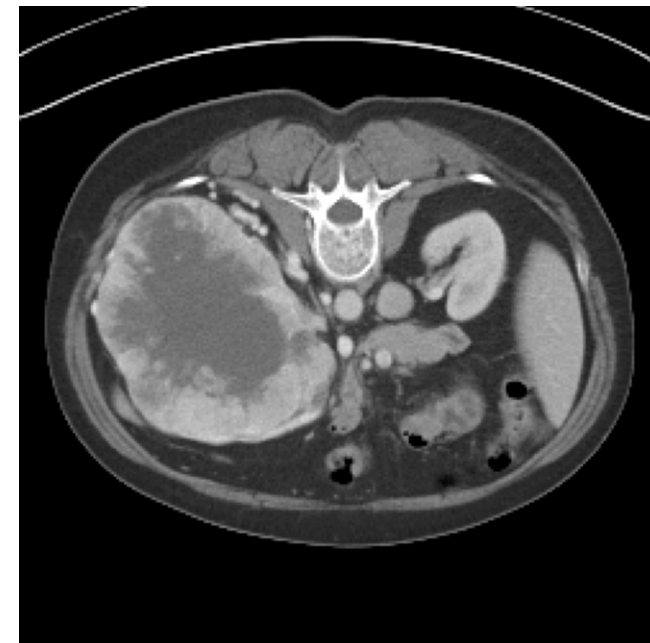

Pred (all)



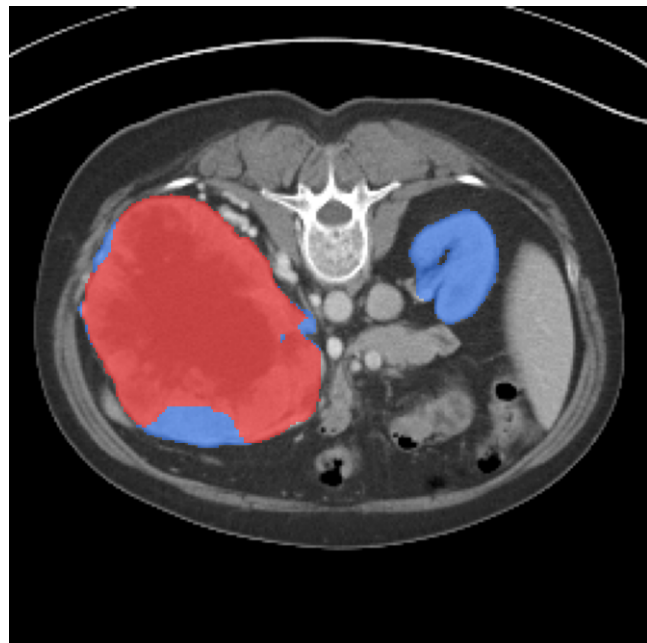

Pred Kidney (Dice=0.649)



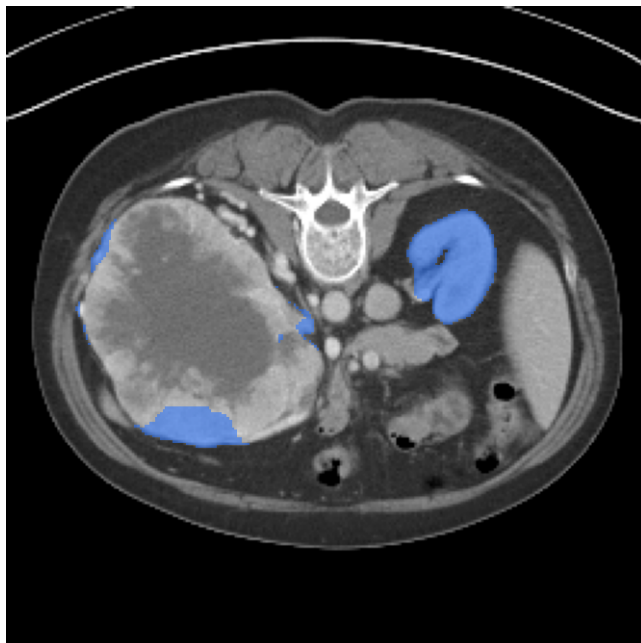

Pred Tumor (Dice=0.925)



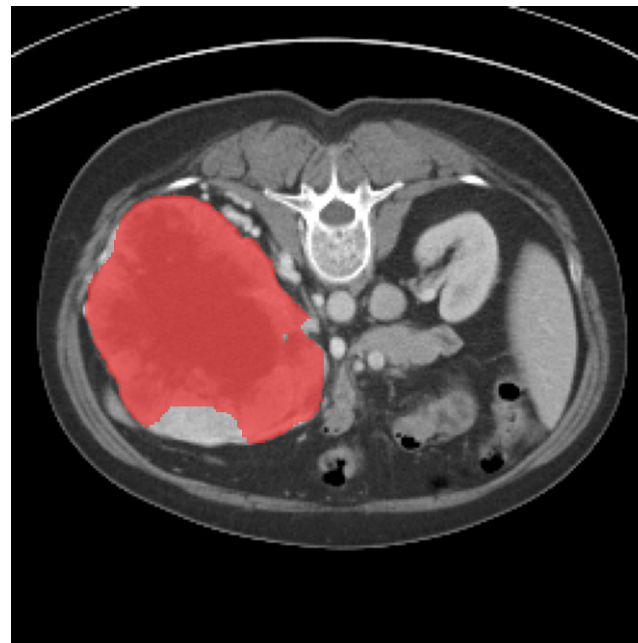

Pred Cyst (Dice=0.588)

