case_00067 - Tumor view (axial z=61)

GT (all)



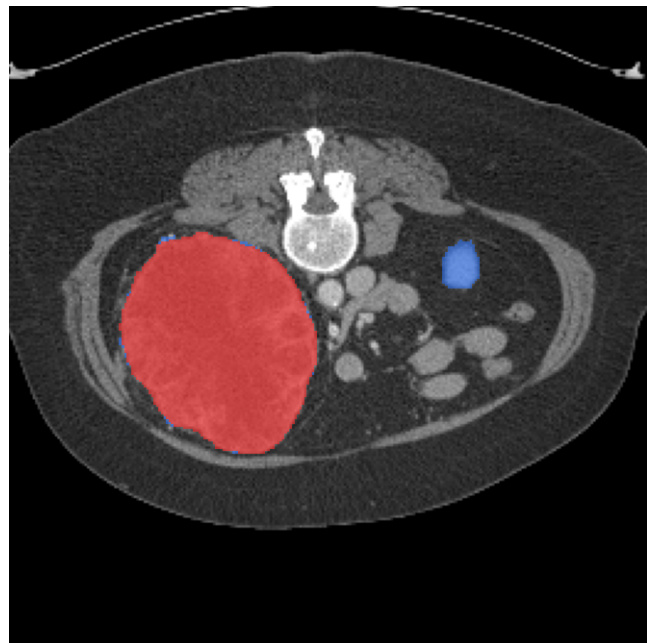

GT Kidney



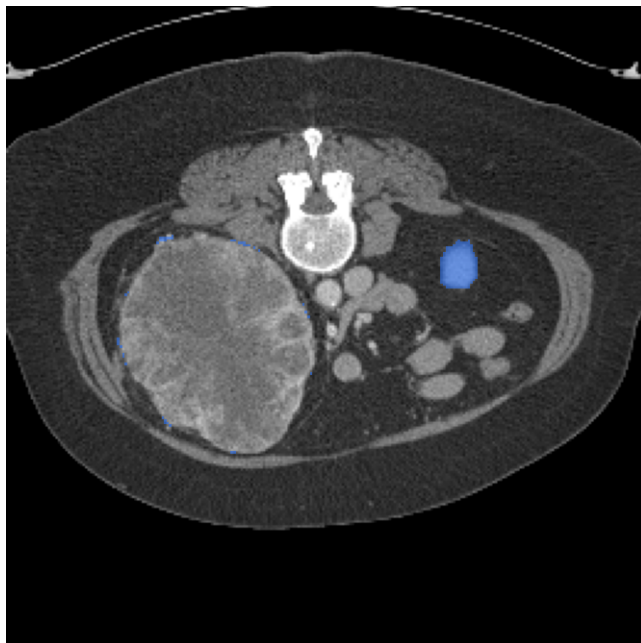

GT Tumor



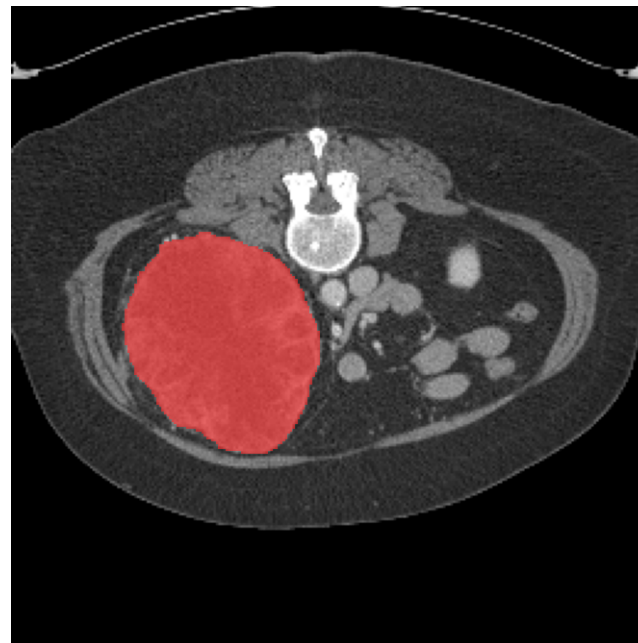

GT Cyst



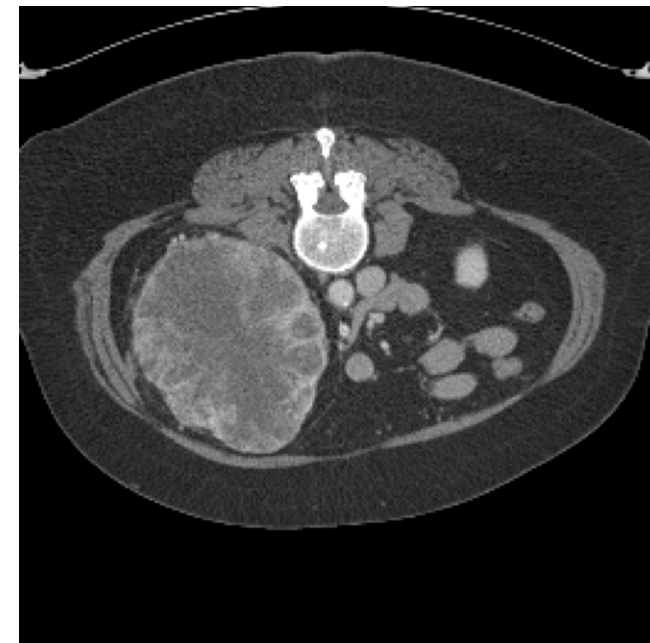

Pred (all)



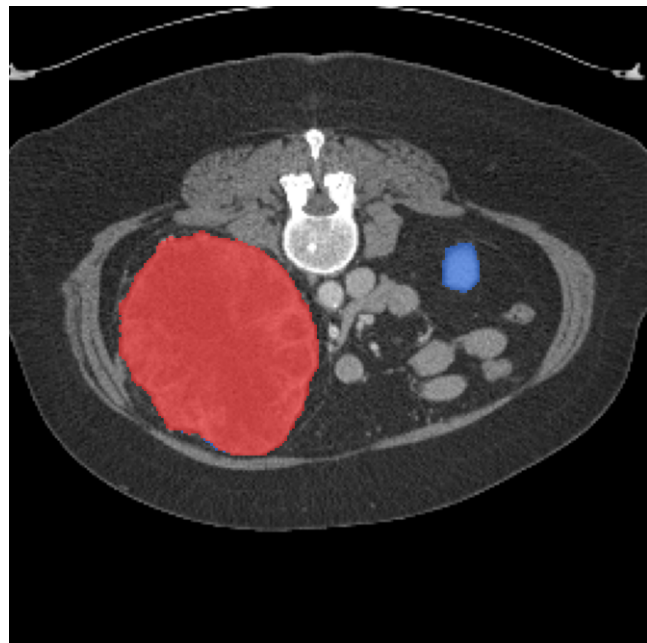

Pred Kidney (Dice=0.871)



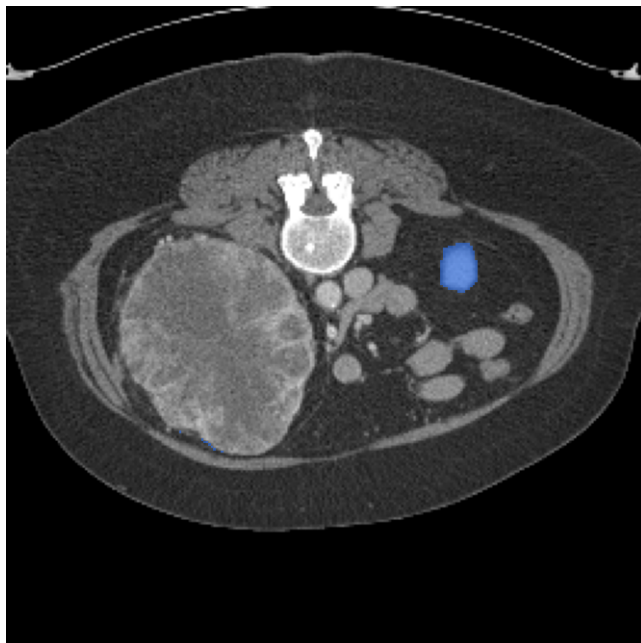

Pred Tumor (Dice=0.962)



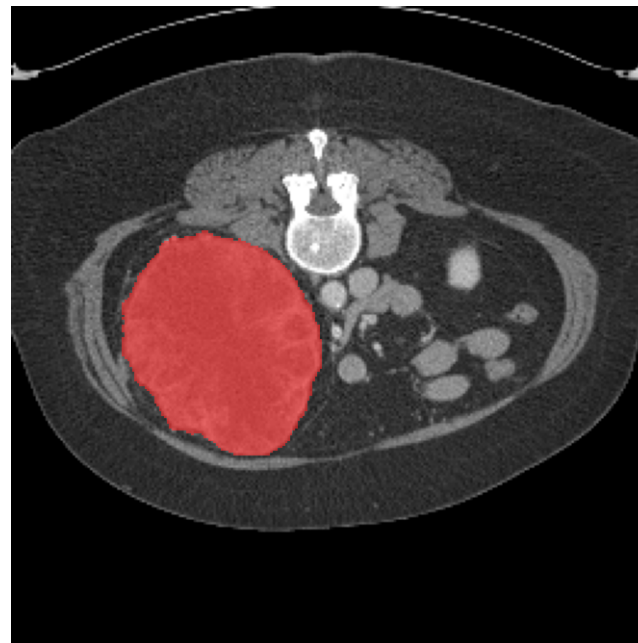

Pred Cyst (Dice=0.000)

