case_00073 - Tumor view (axial z=195)

GT (all)



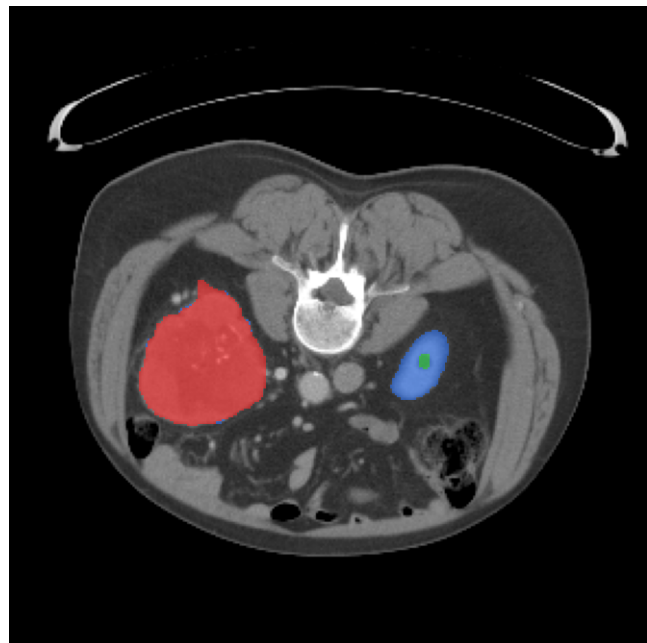

GT Kidney



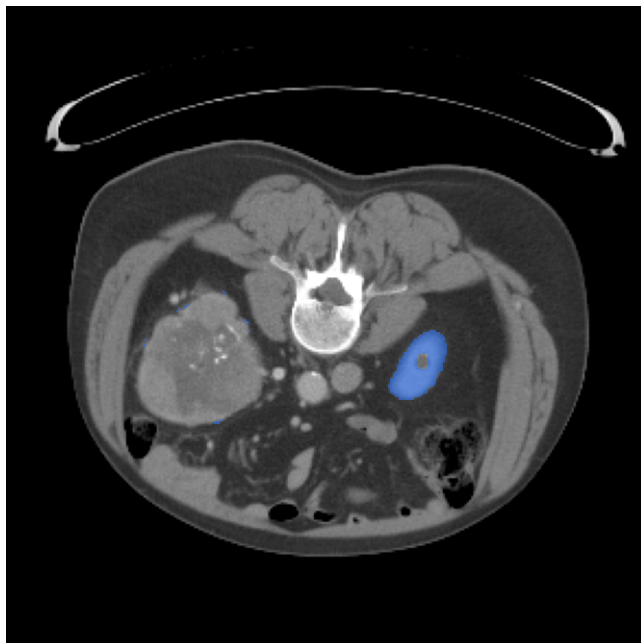

GT Tumor



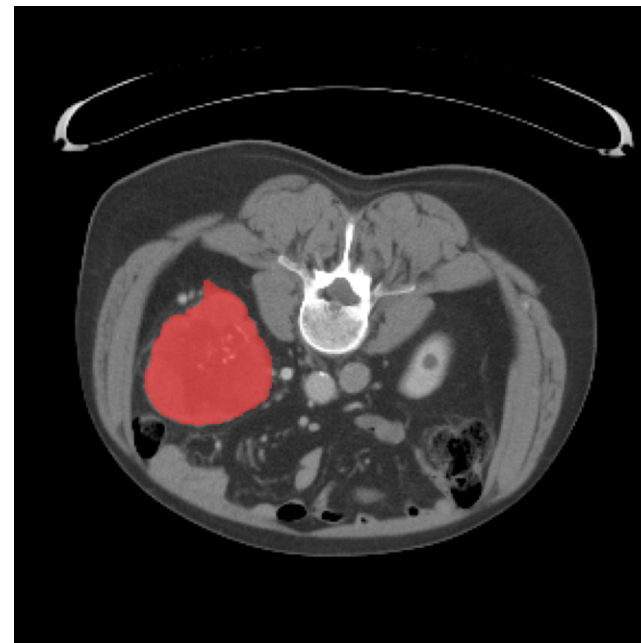

GT Cyst



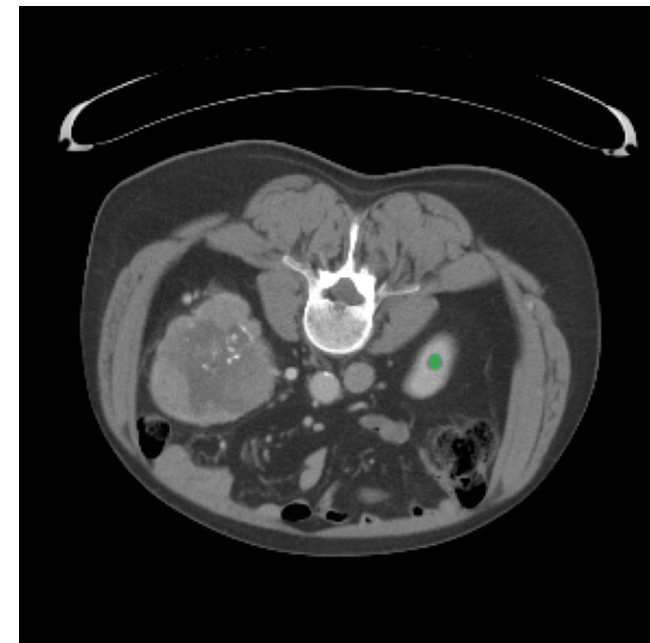

Pred (all)



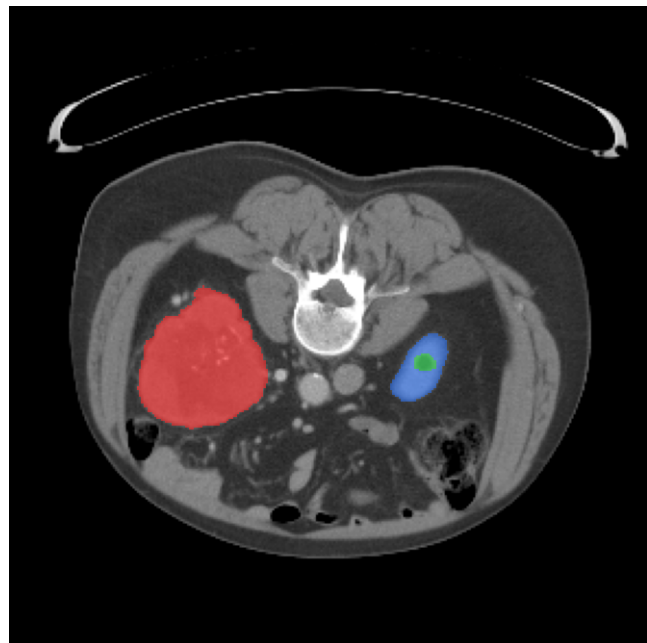

Pred Kidney (Dice=0.907)



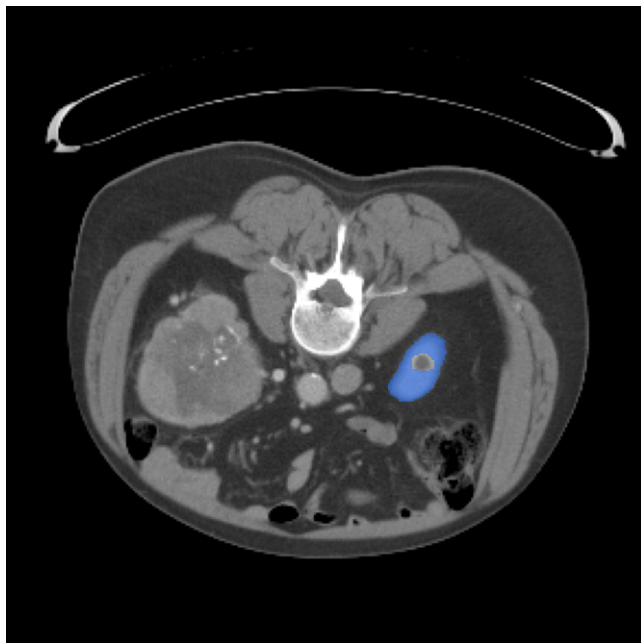

Pred Tumor (Dice=0.940)



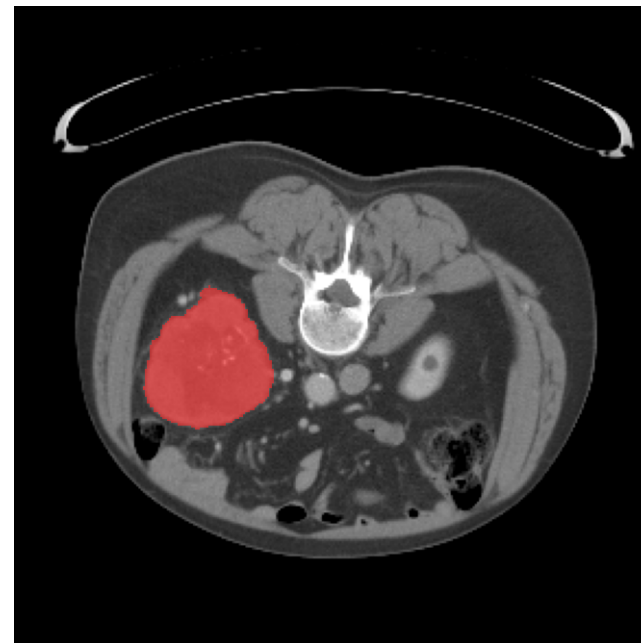

Pred Cyst (Dice=0.662)

