case_00092 - Tumor view (axial z=222)

GT (all)



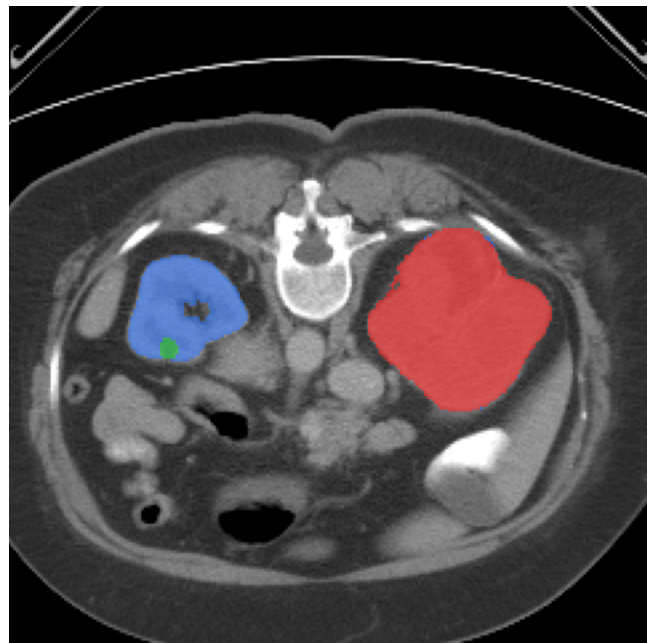

GT Kidney



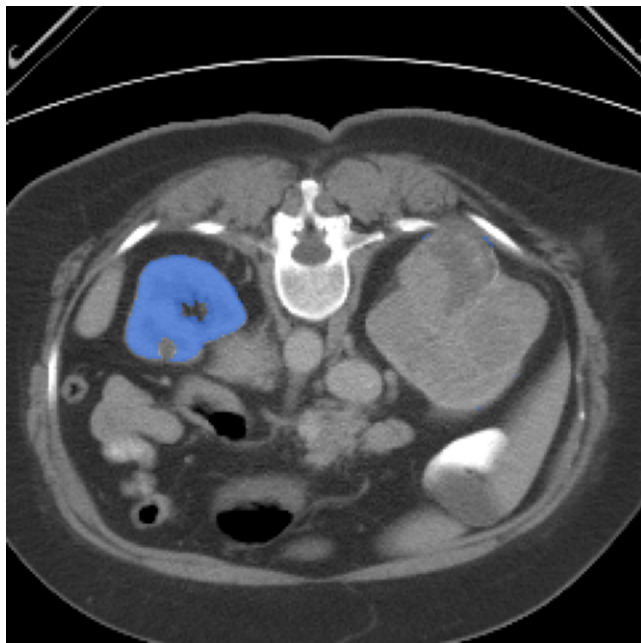

GT Tumor



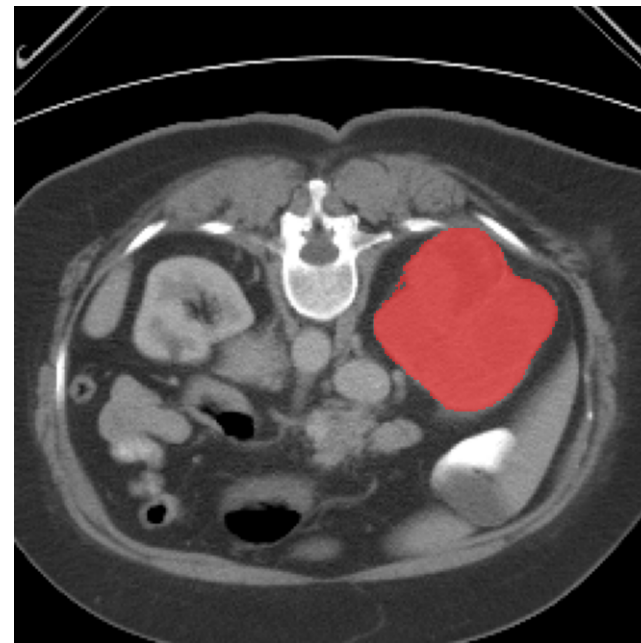

GT Cyst



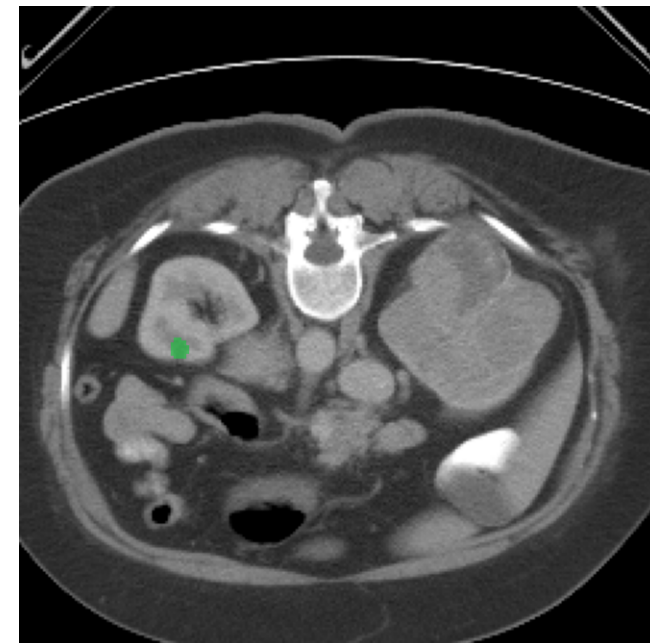

Pred (all)



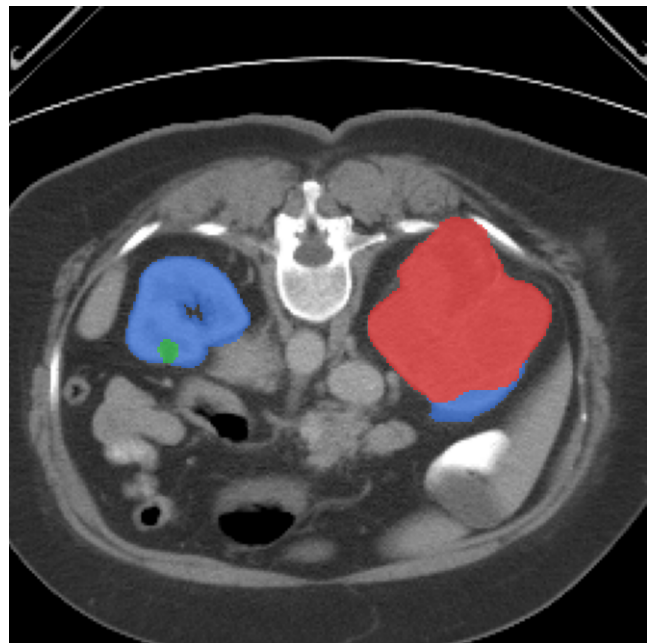

Pred Kidney (Dice=0.903)



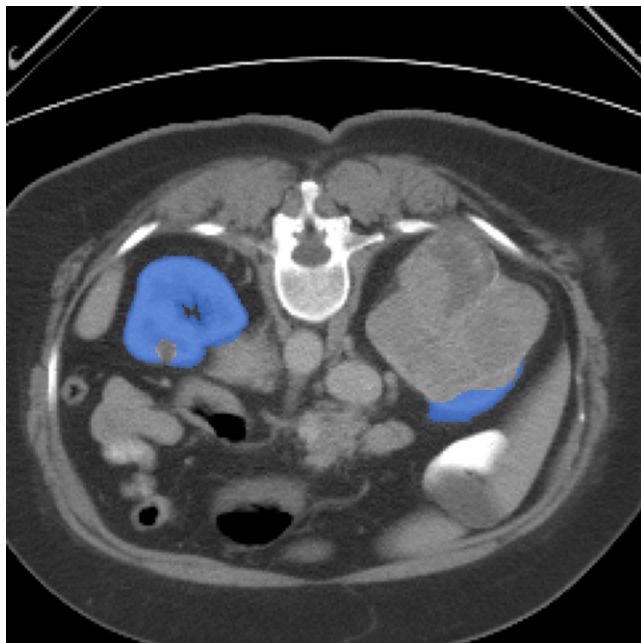

Pred Tumor (Dice=0.929)



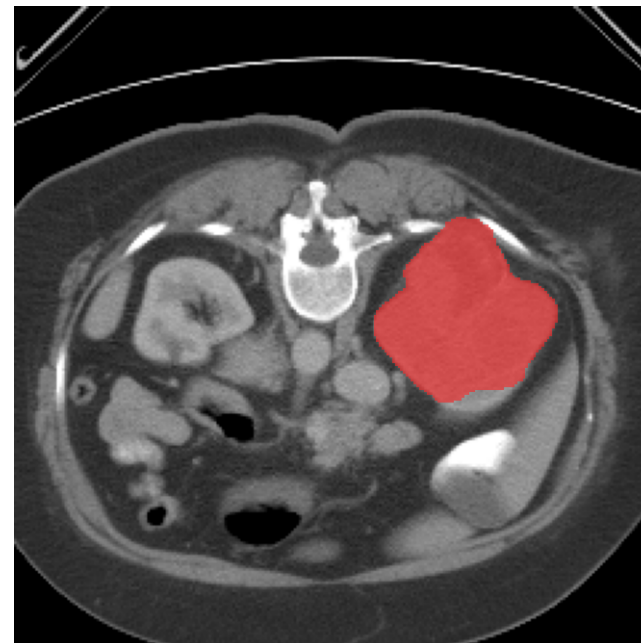

Pred Cyst (Dice=0.855)

