case_00095 - Tumor view (axial z=191)

GT (all)



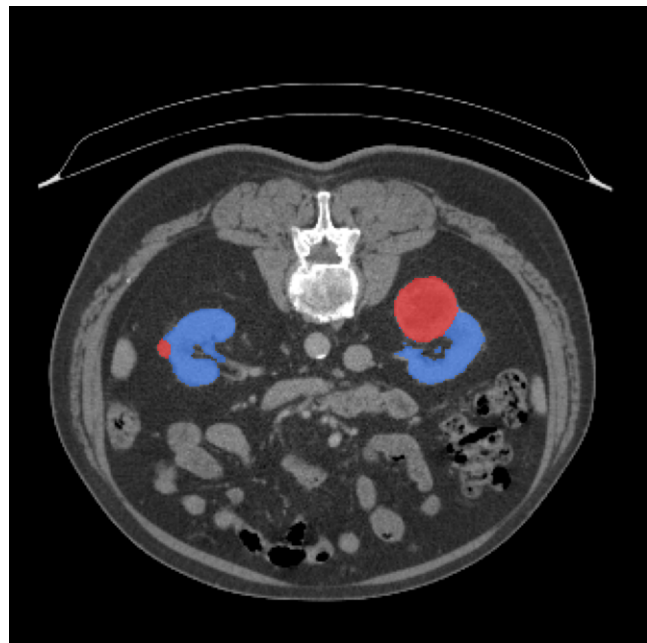

GT Kidney



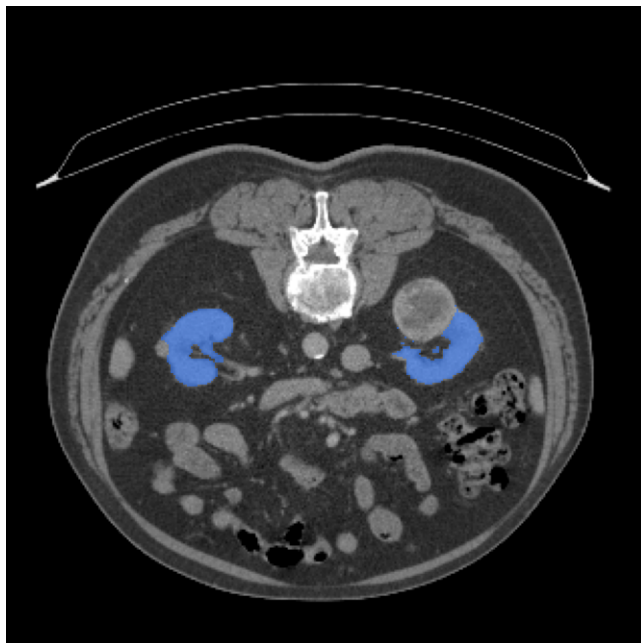

GT Tumor



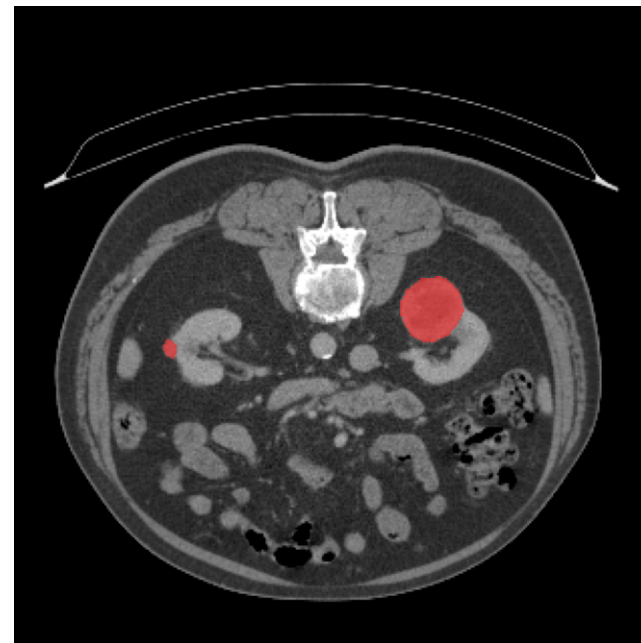

GT Cyst



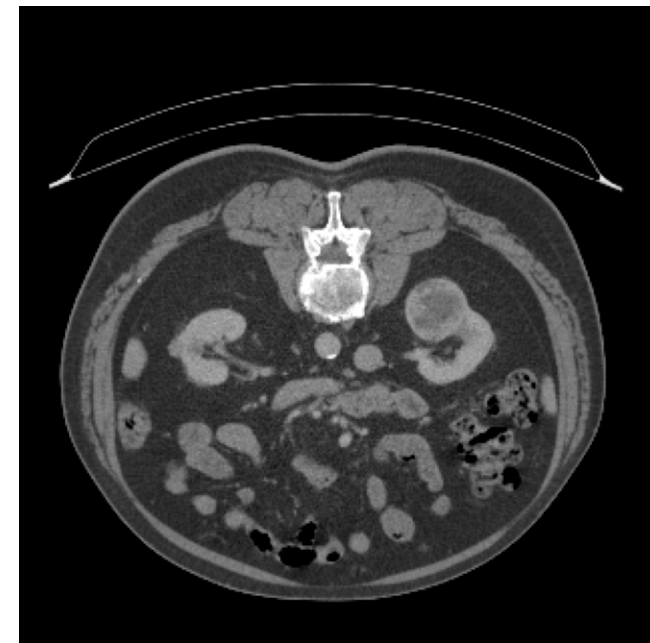

Pred (all)



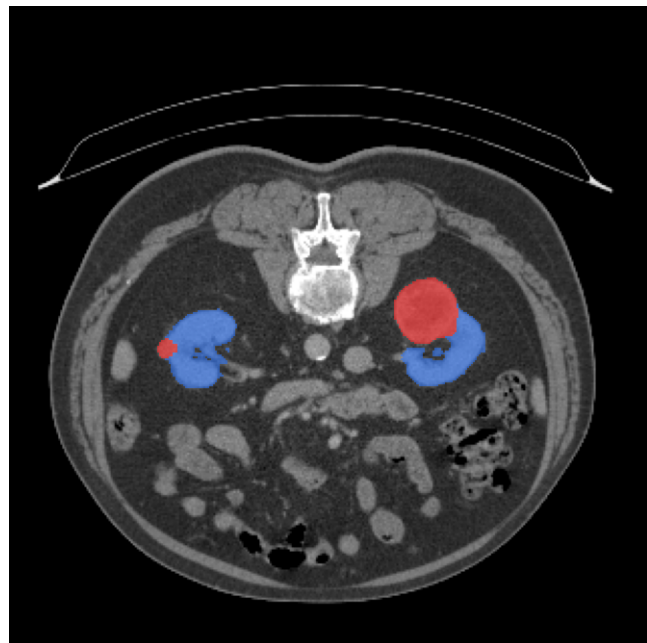

Pred Kidney (Dice=0.926)



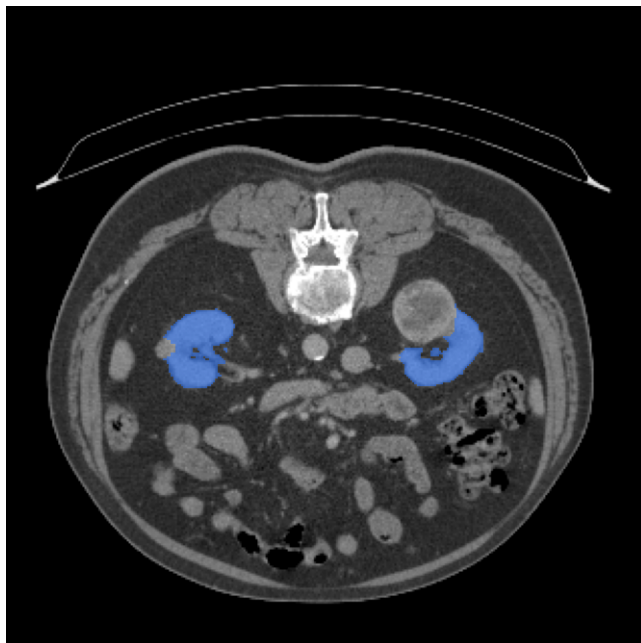

Pred Tumor (Dice=0.930)



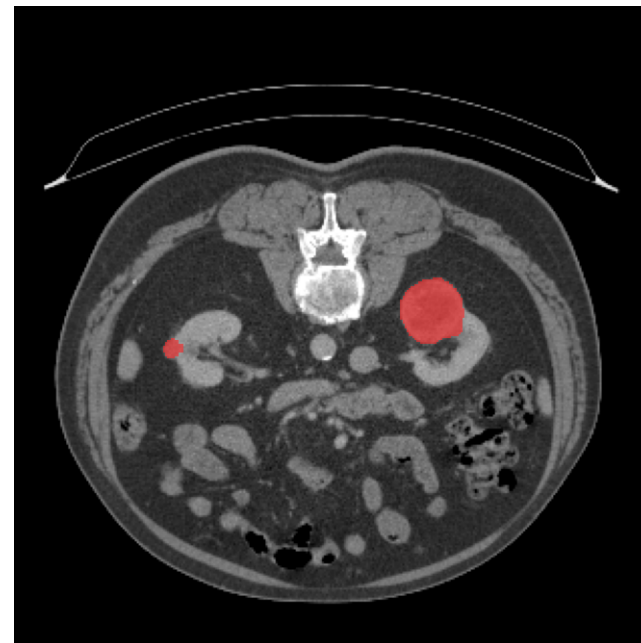

Pred Cyst (Dice=0.754)

