case_00006 (axial z=215)

GT (all)



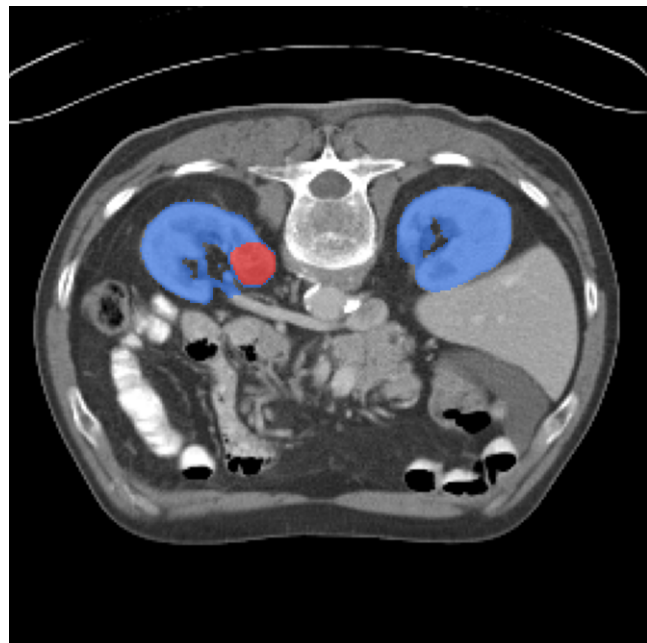

GT Kidney



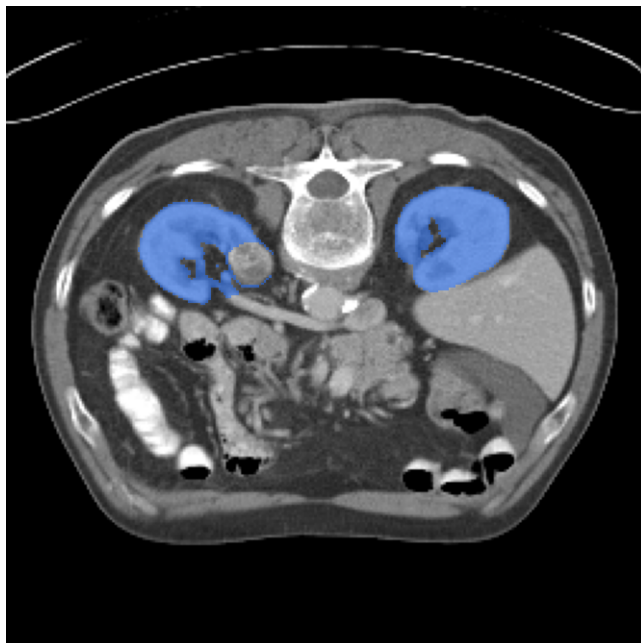

GT Tumor



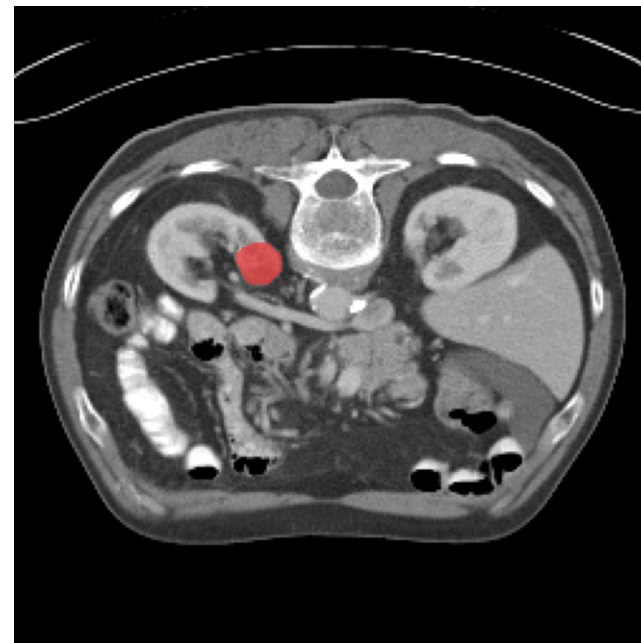

GT Cyst



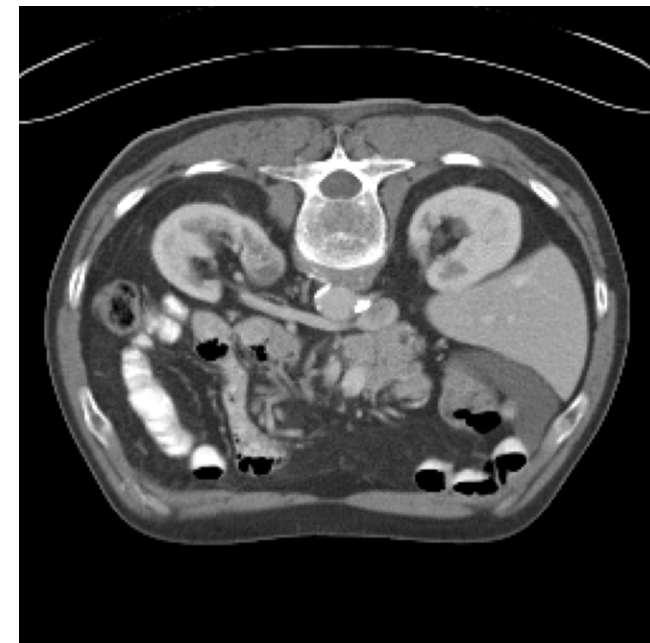

Pred (all)



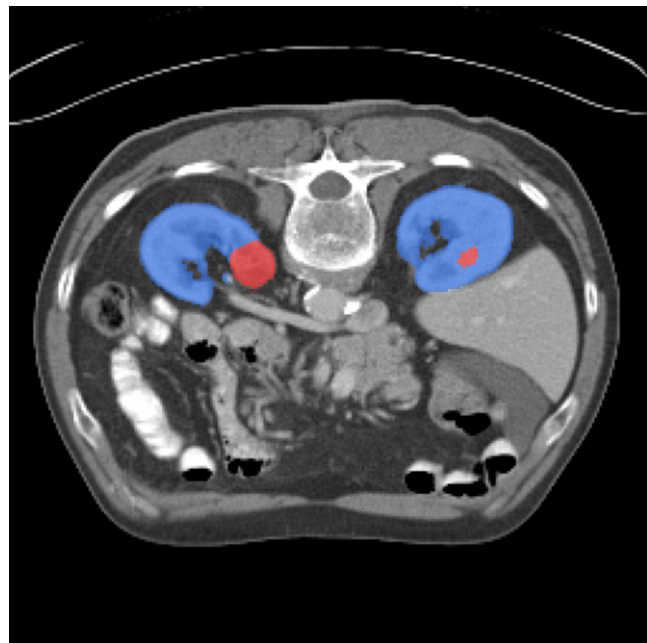

Pred Kidney (Dice=0.940)



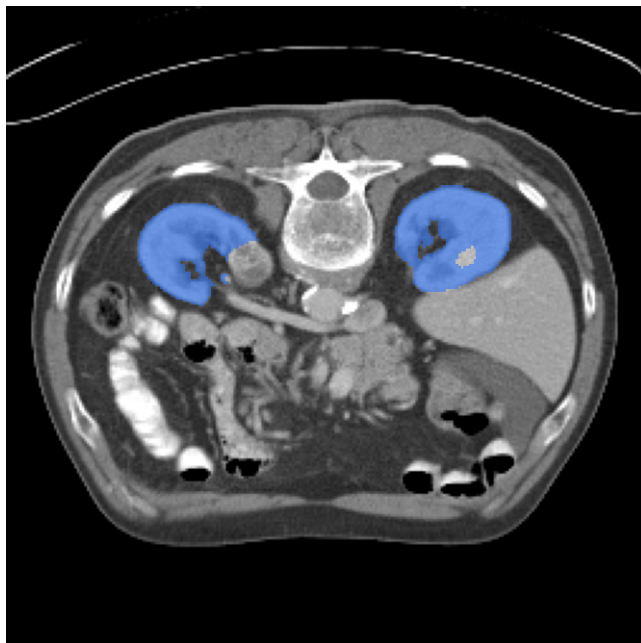

Pred Tumor (Dice=0.718)



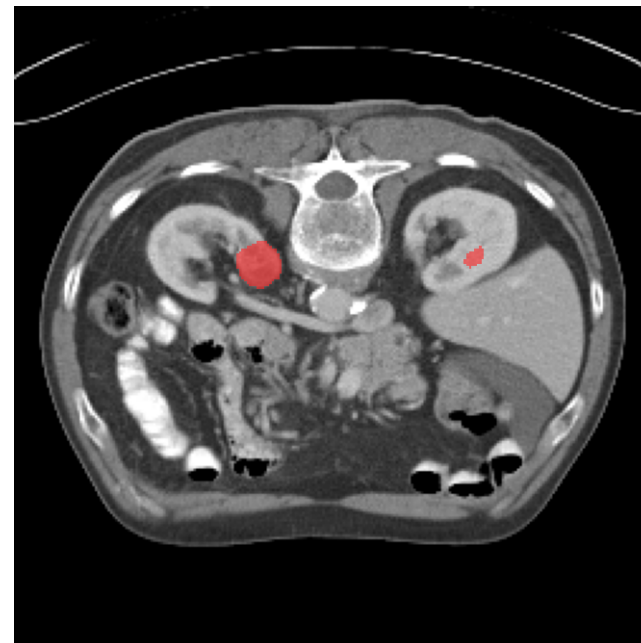

Pred Cyst (Dice=0.664)

