case_00002 - Cyst view (axial z=129)

GT (all)



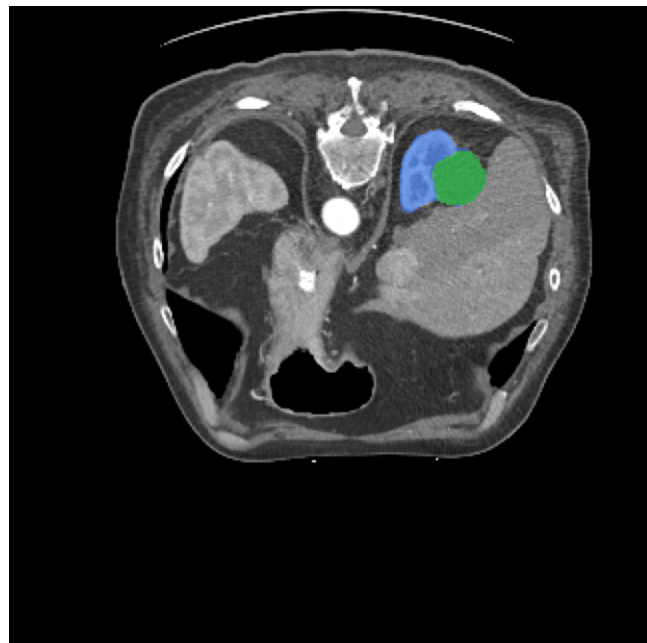

GT Kidney



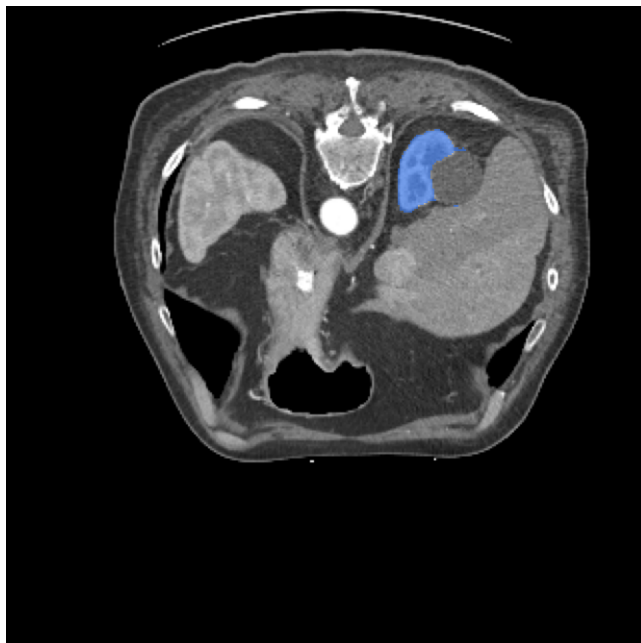

GT Tumor



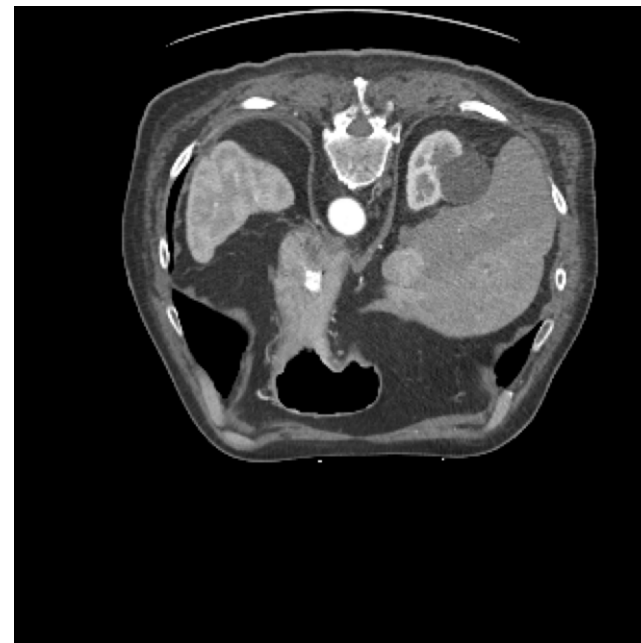

GT Cyst



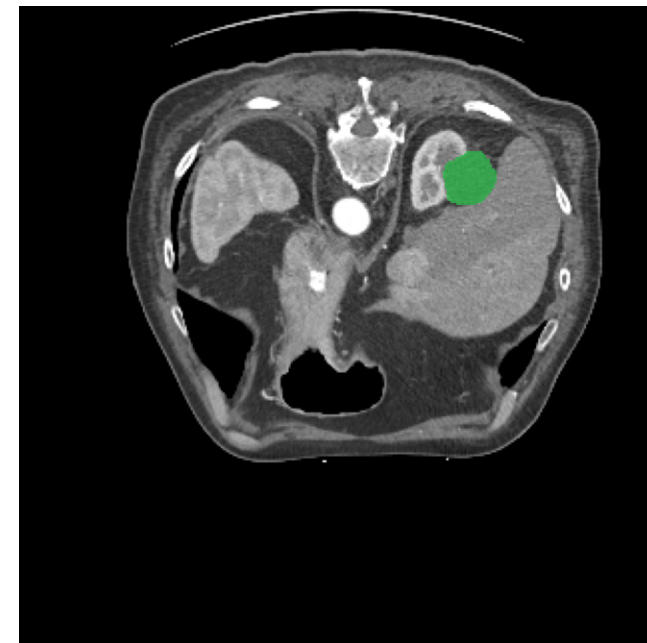

Pred (all)



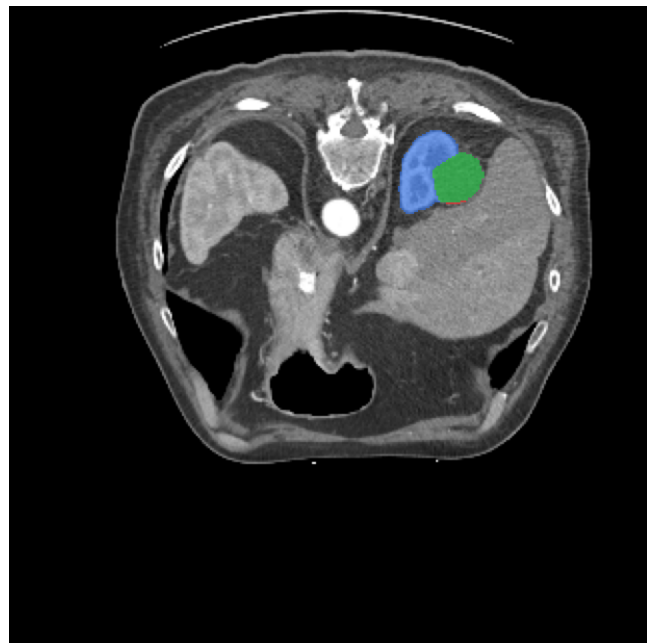

Pred Kidney (Dice=0.945)



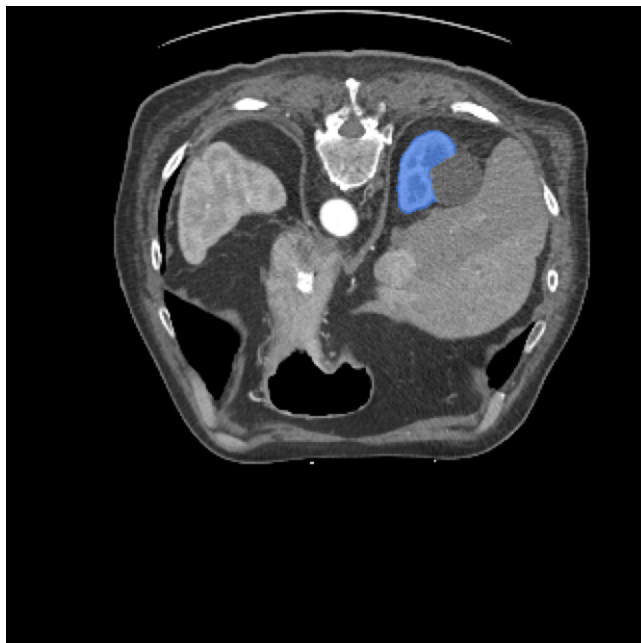

Pred Tumor (Dice=0.897)



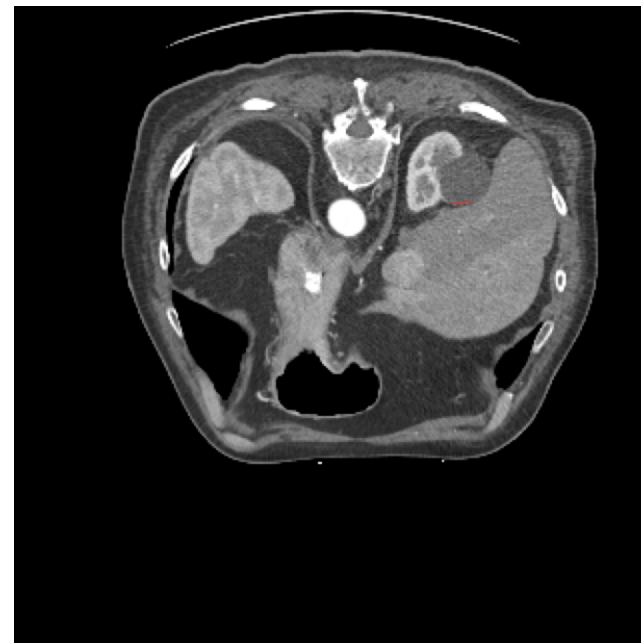

Pred Cyst (Dice=0.907)

