case_00069 - Cyst view (axial z=189)

GT (all)



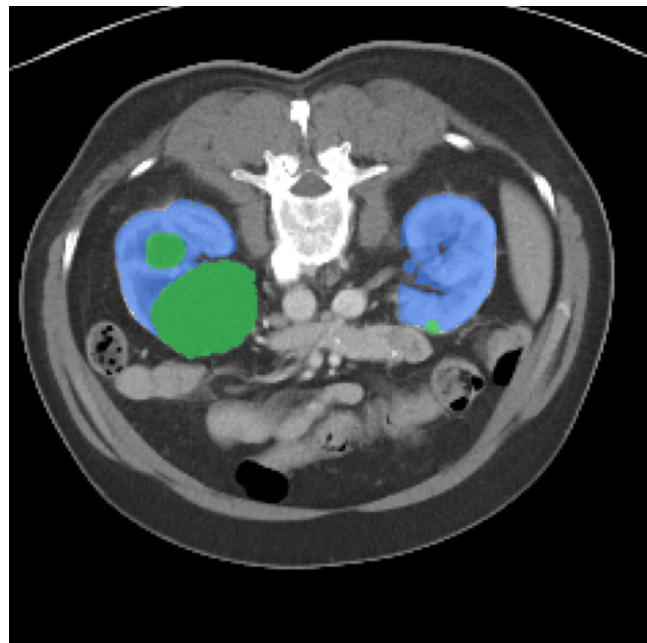

GT Kidney



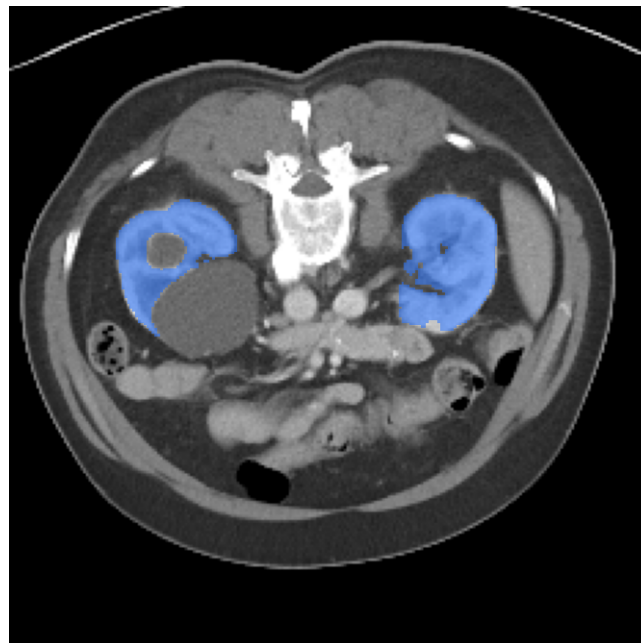

GT Tumor



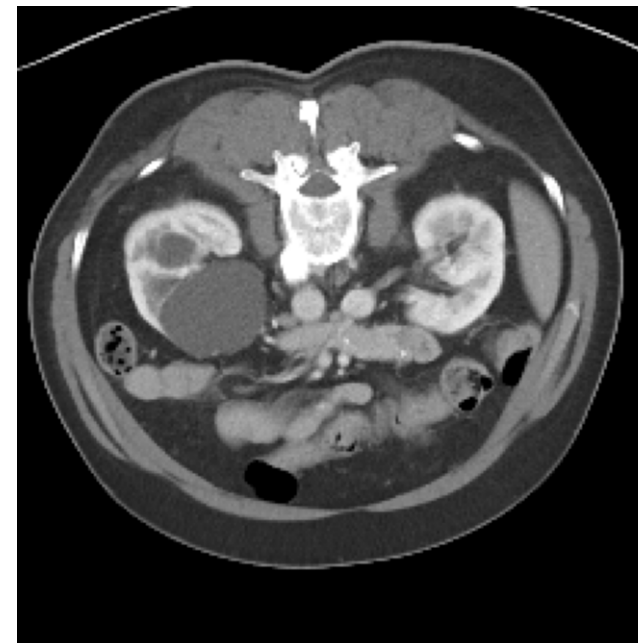

GT Cyst



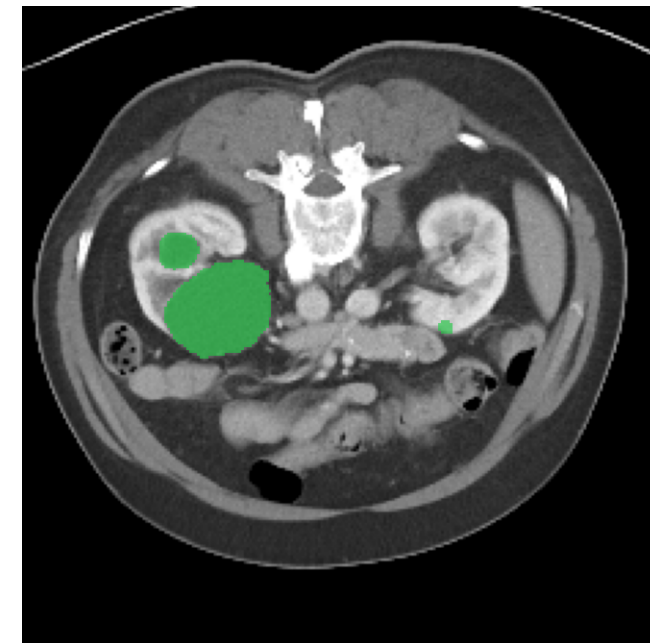

Pred (all)



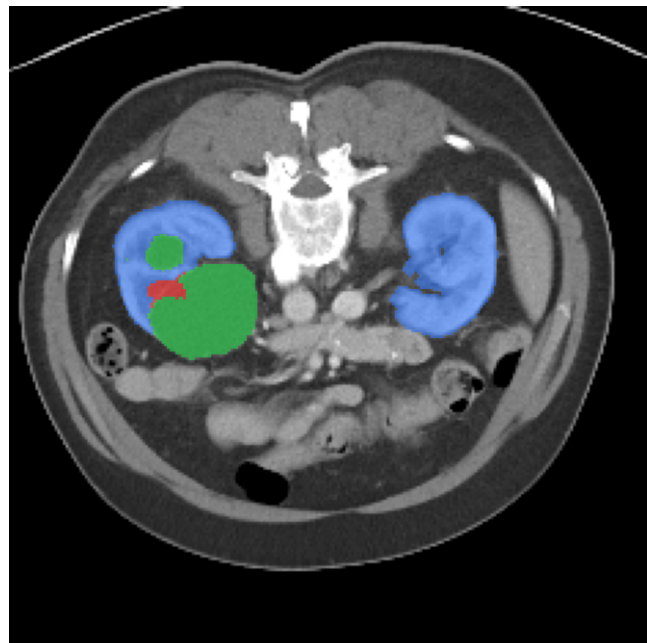

Pred Kidney (Dice=0.890)



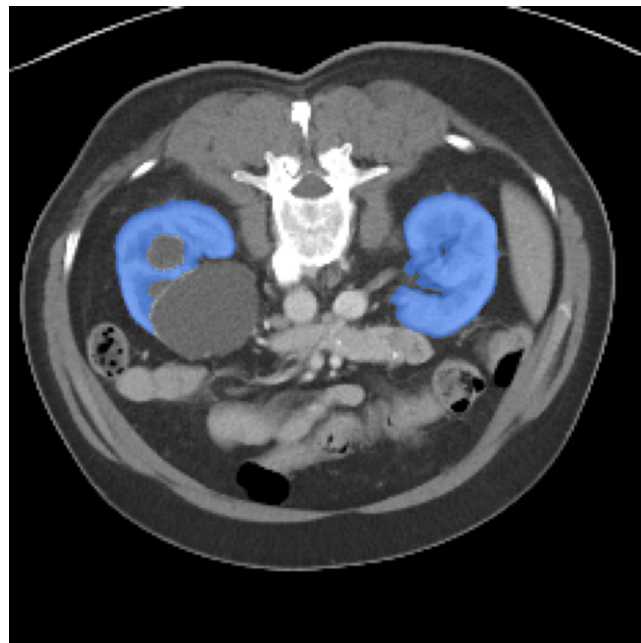

Pred Tumor (Dice=0.631)



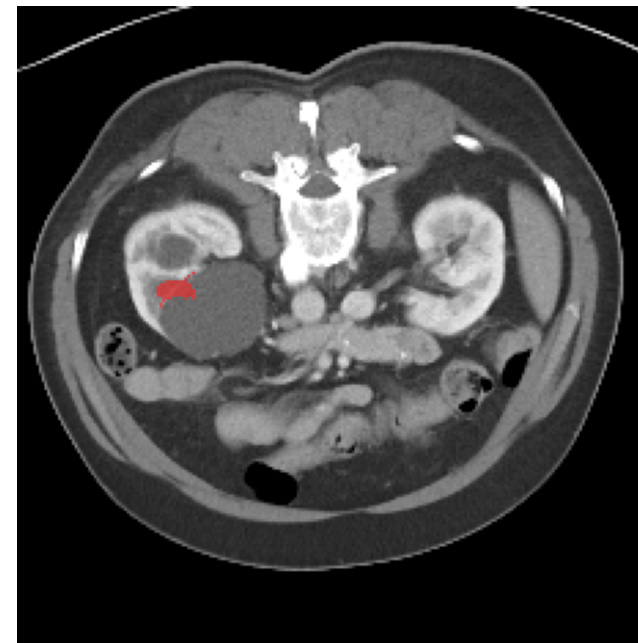

Pred Cyst (Dice=0.854)

