case_00074 - Cyst view (axial z=172)

GT (all)



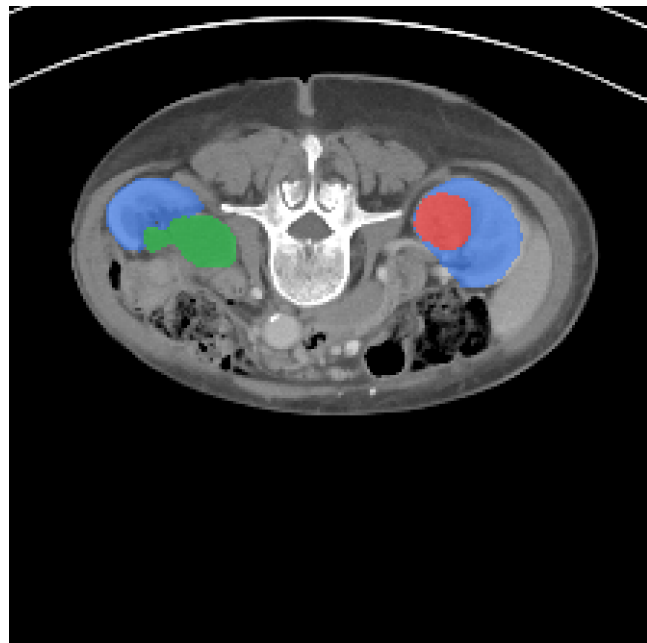

GT Kidney



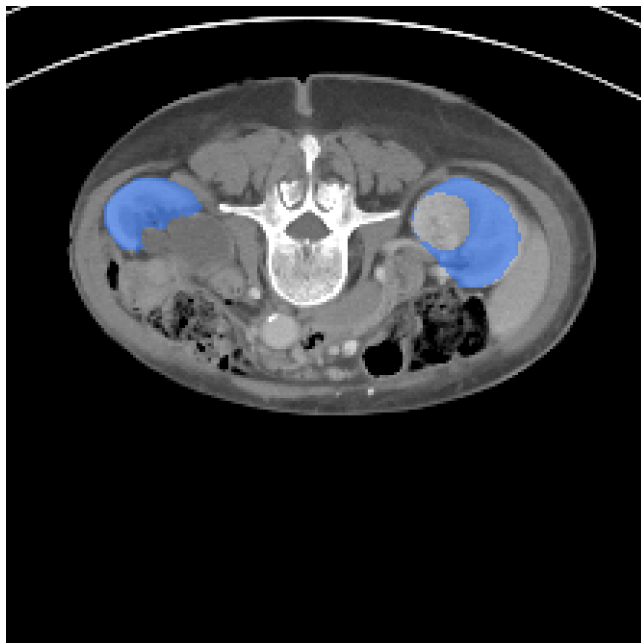

GT Tumor



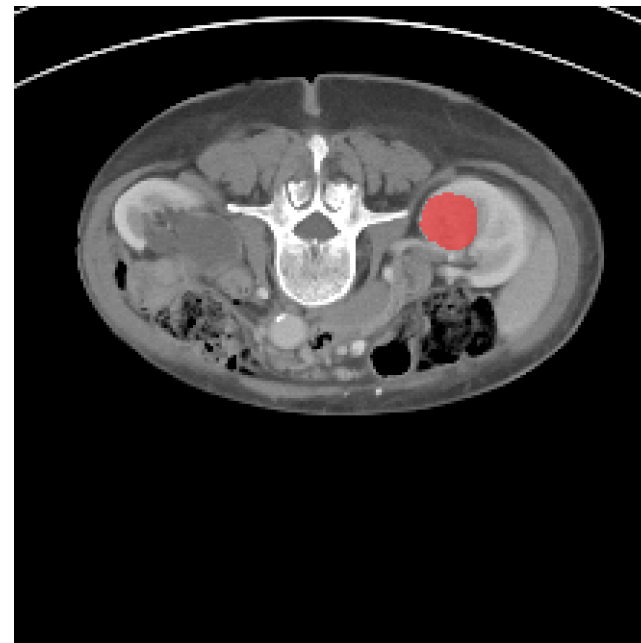

GT Cyst



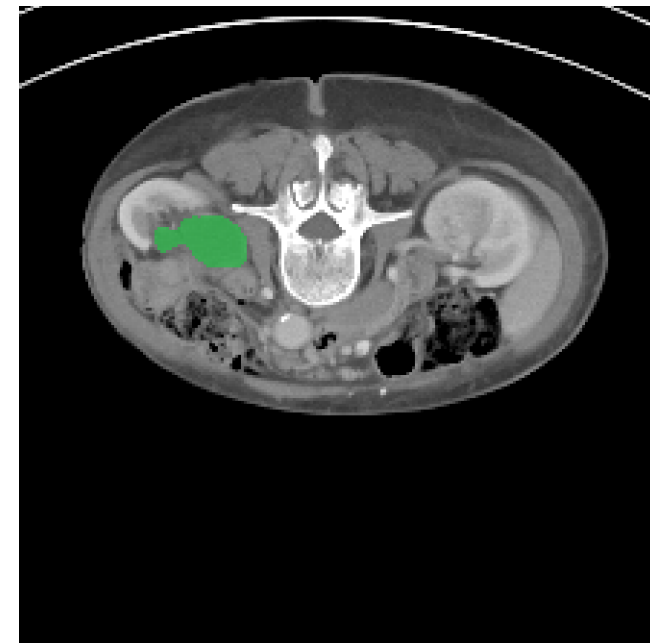

Pred (all)



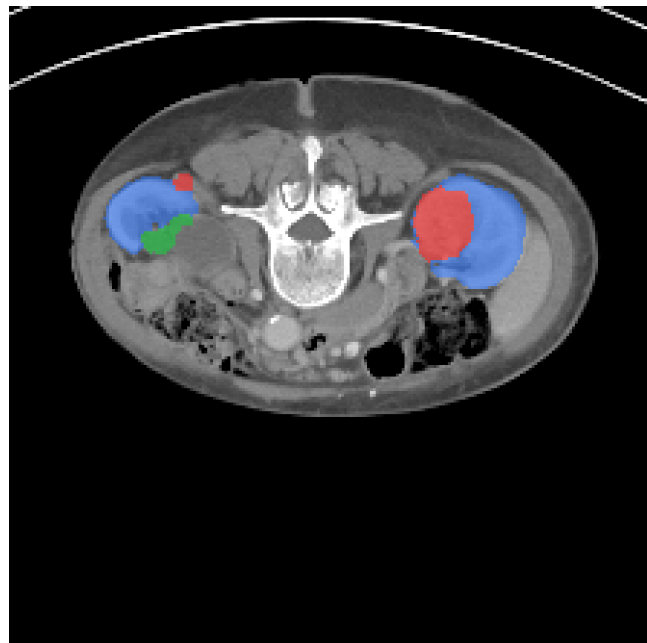

Pred Kidney (Dice=0.909)



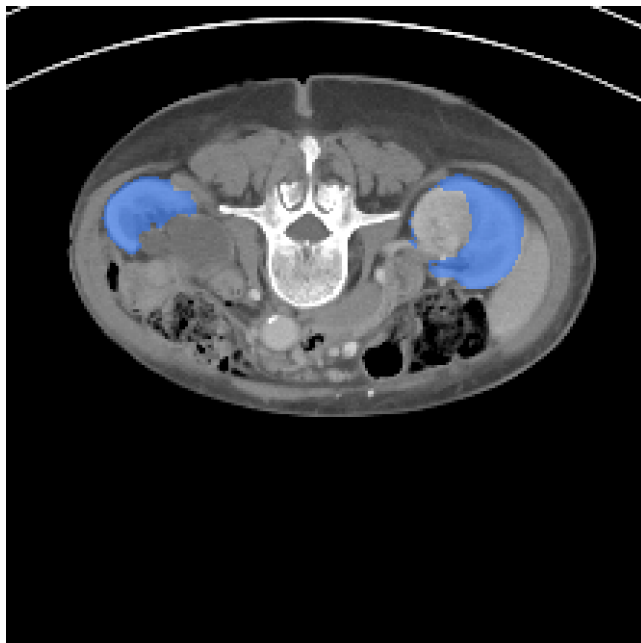

Pred Tumor (Dice=0.738)



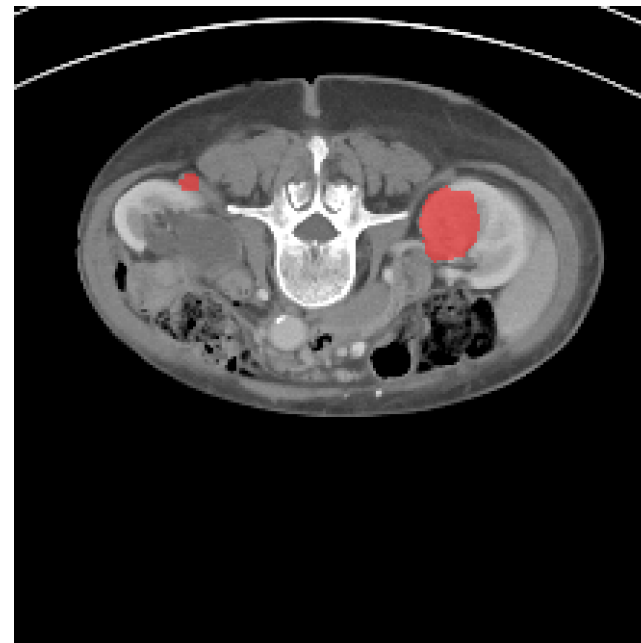

Pred Cyst (Dice=0.340)

