case_00084 - Cyst view (axial z=212)

GT (all)



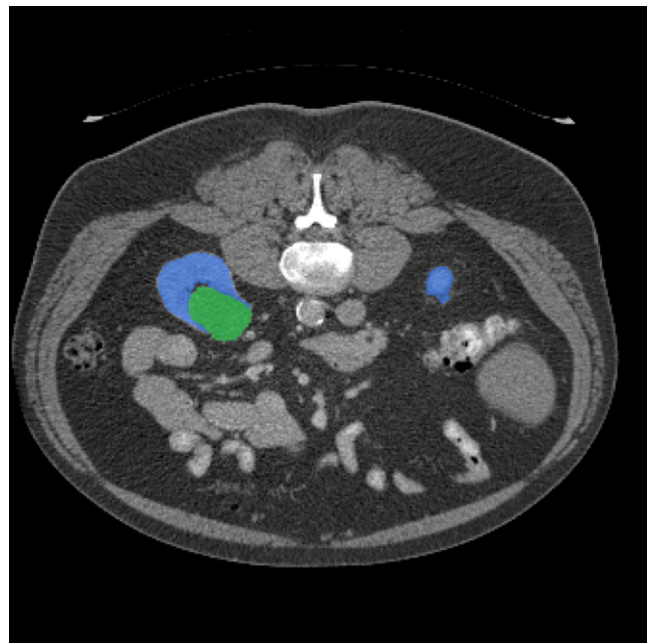

GT Kidney



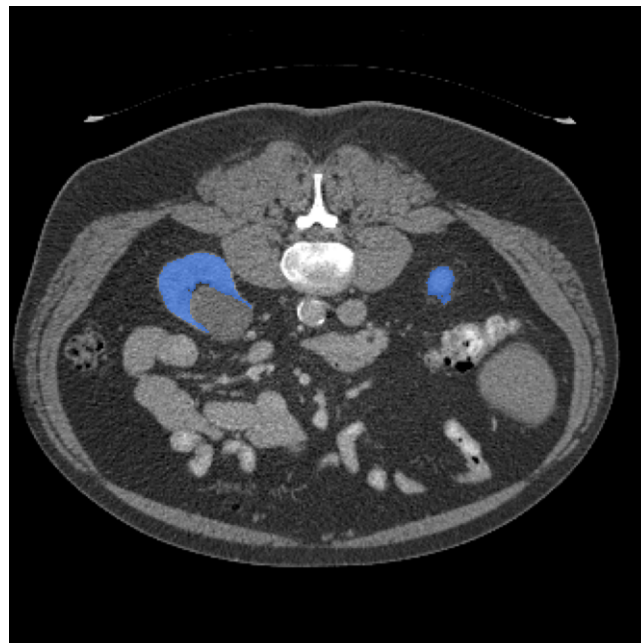

GT Tumor



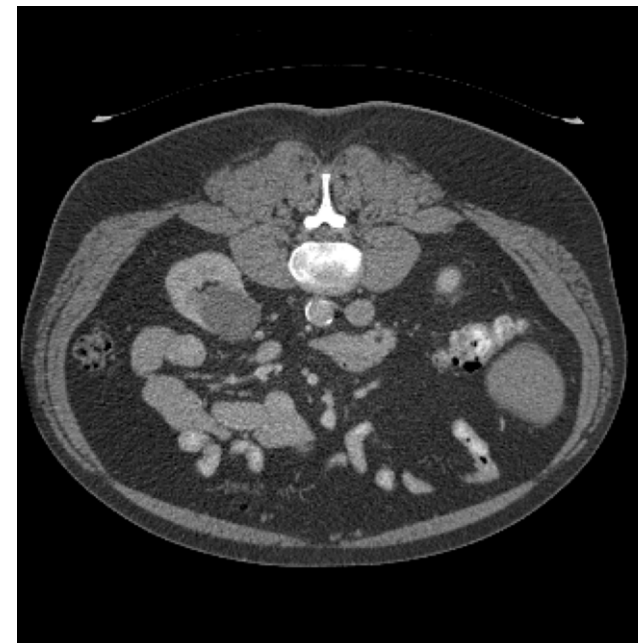

GT Cyst



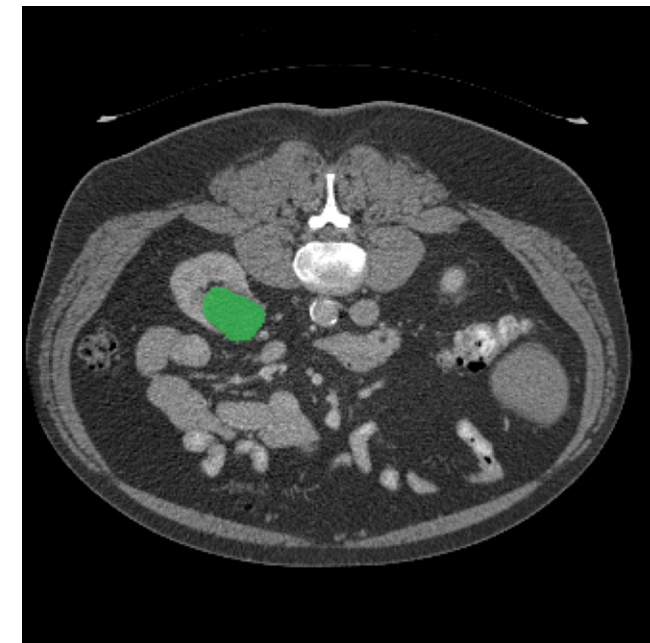

Pred (all)



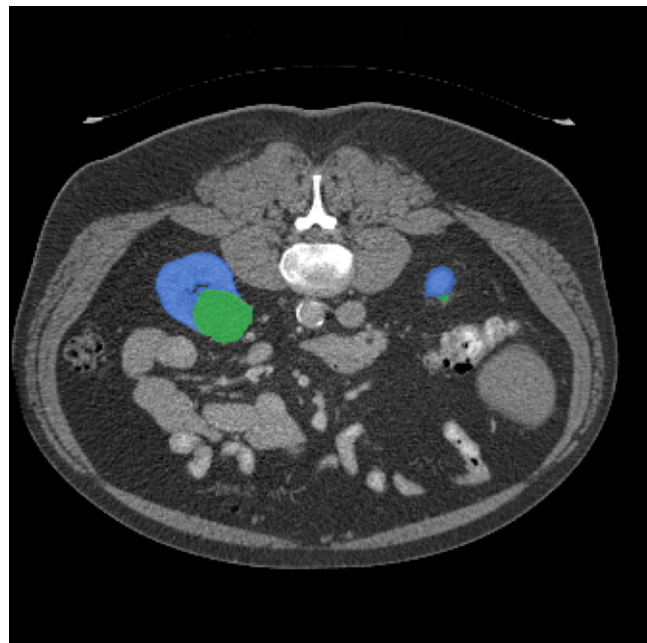

Pred Kidney (Dice=0.916)



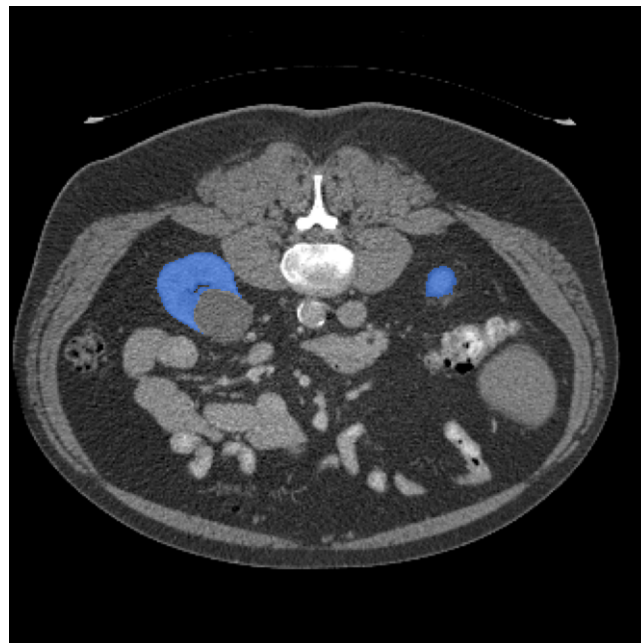

Pred Tumor (Dice=0.899)



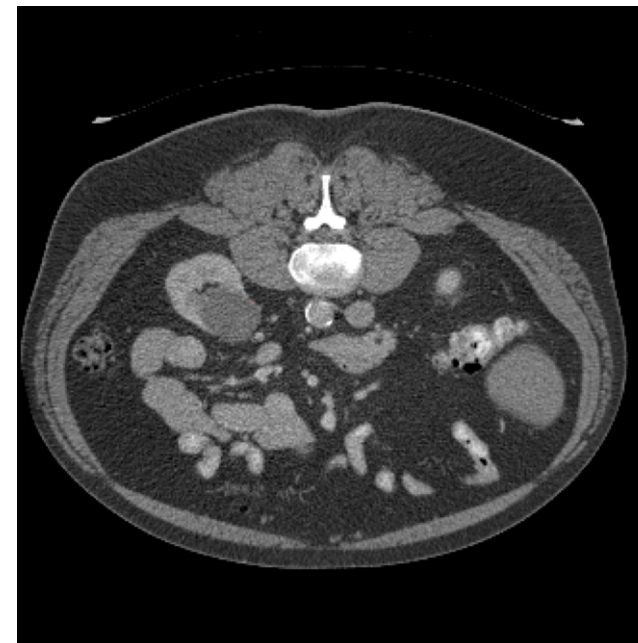

Pred Cyst (Dice=0.813)

