case_00001 - Kidney view (axial z=108)

GT (all)



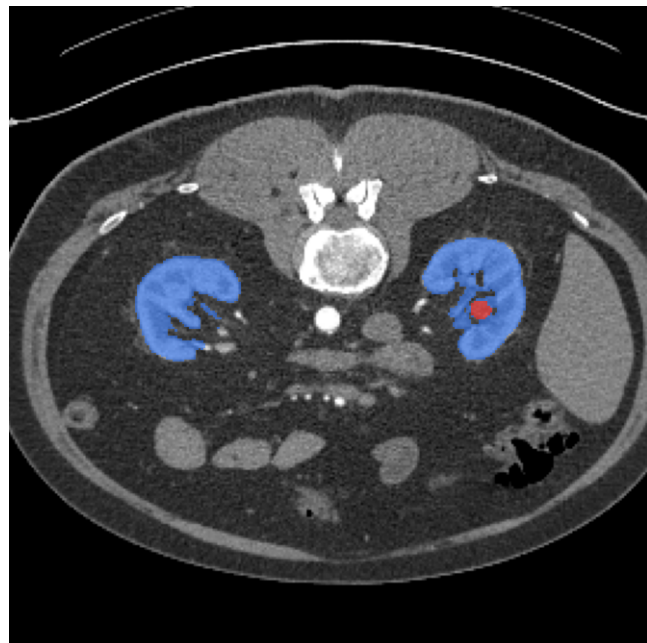

GT Kidney



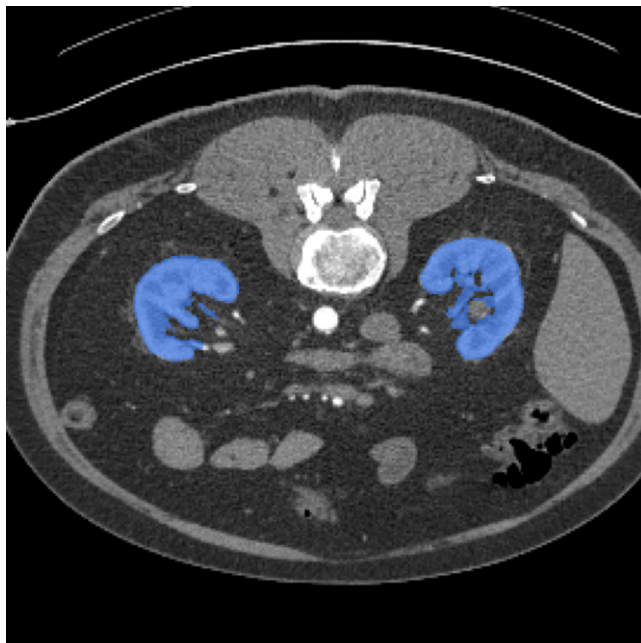

GT Tumor



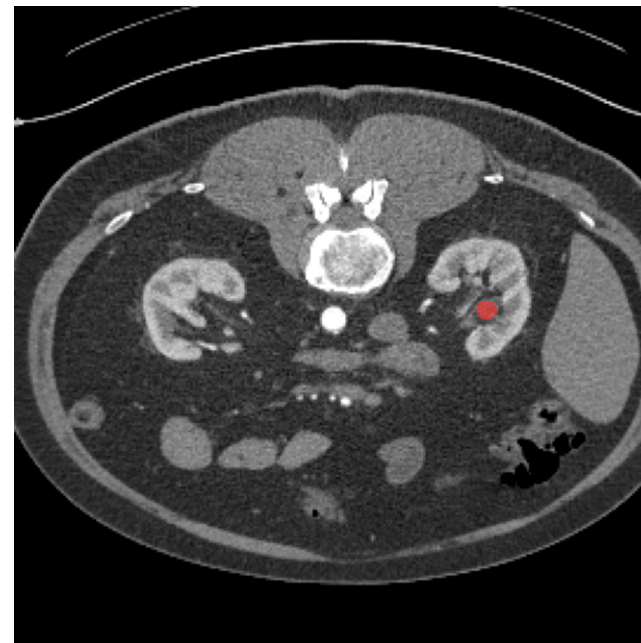

GT Cyst



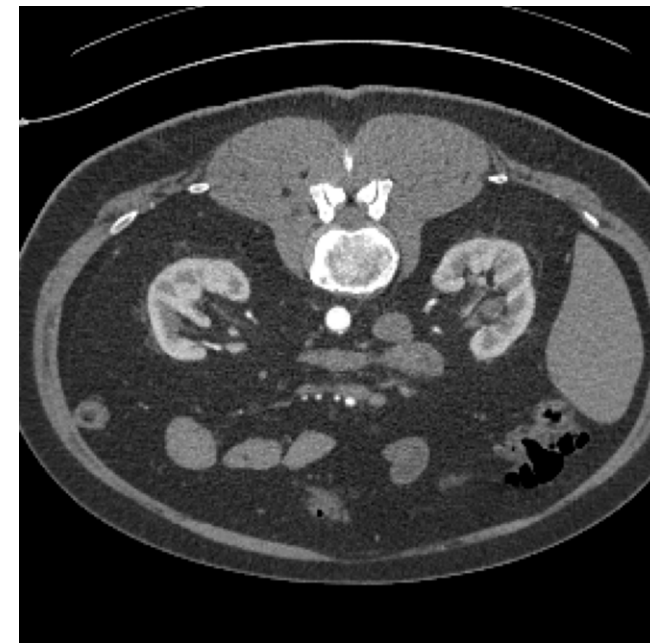

Pred (all)



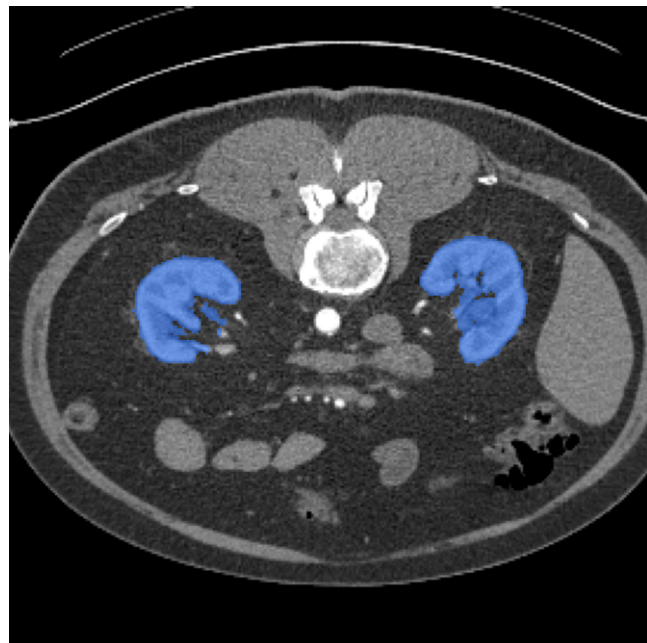

Pred Kidney (Dice=0.923)



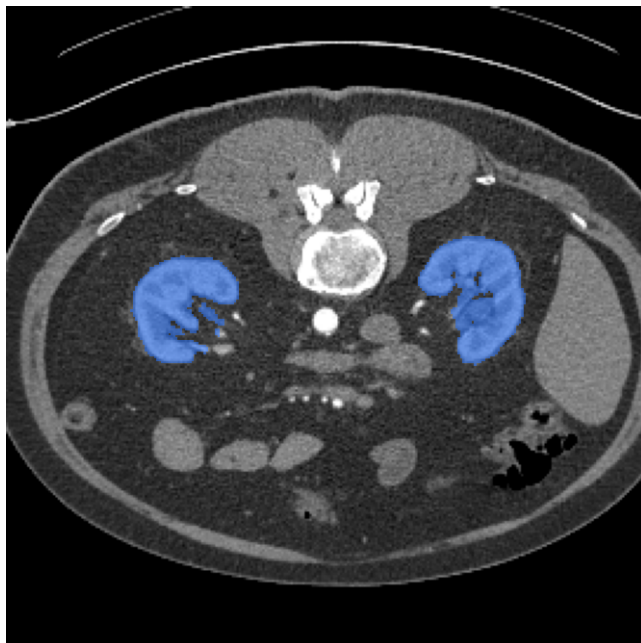

Pred Tumor (Dice=0.434)



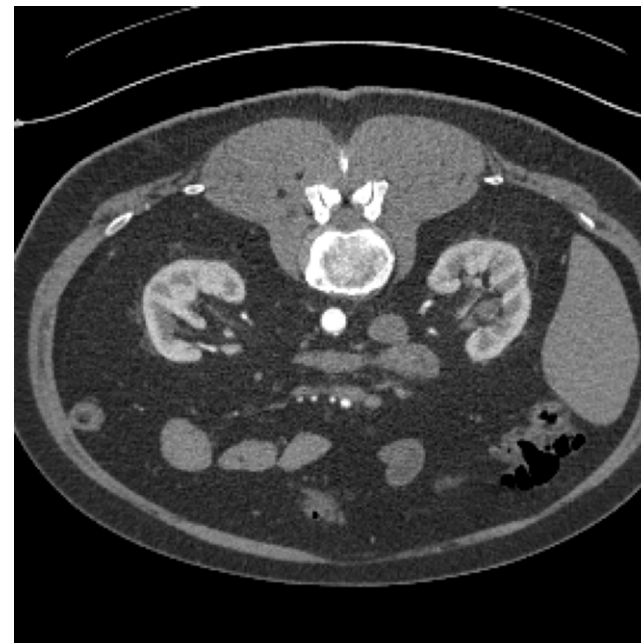

Pred Cyst (Dice=0.000)

