case_00068 - Kidney view (axial z=132)

GT (all)



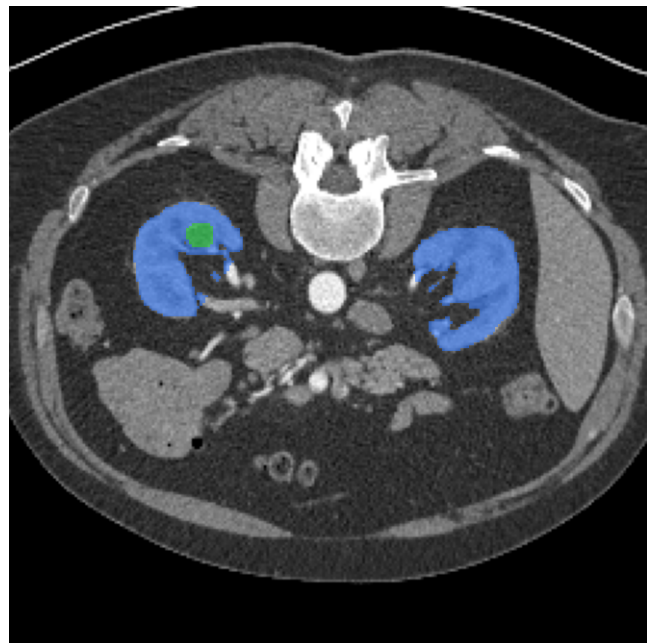

GT Kidney



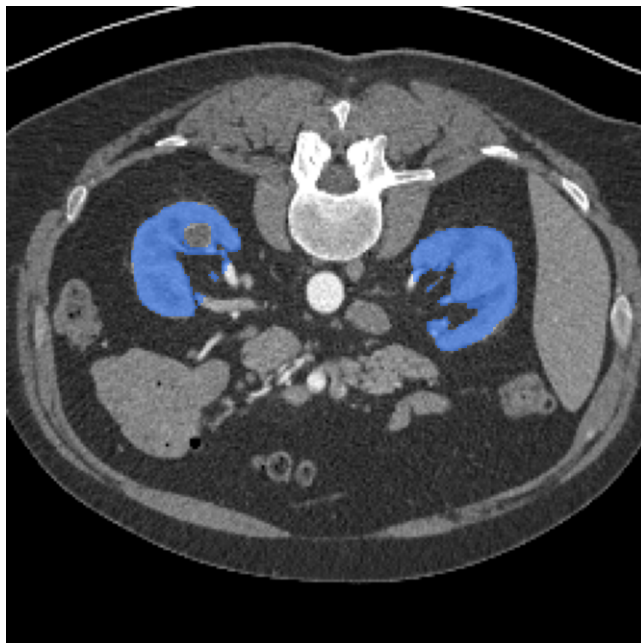

GT Tumor



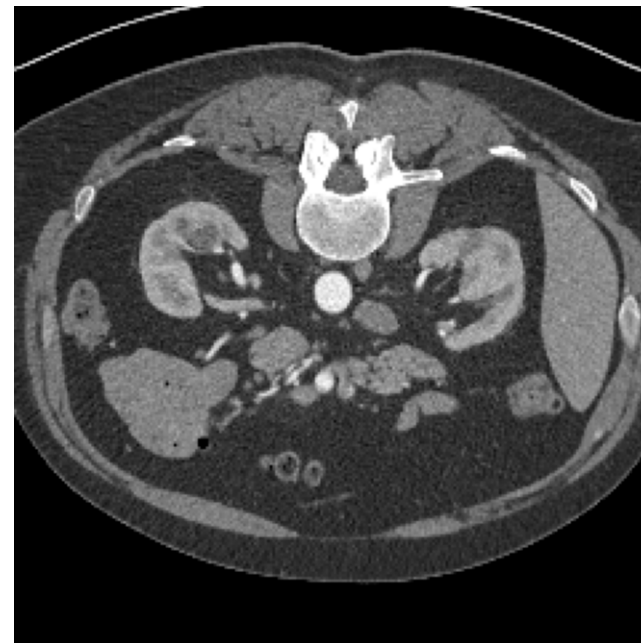

GT Cyst



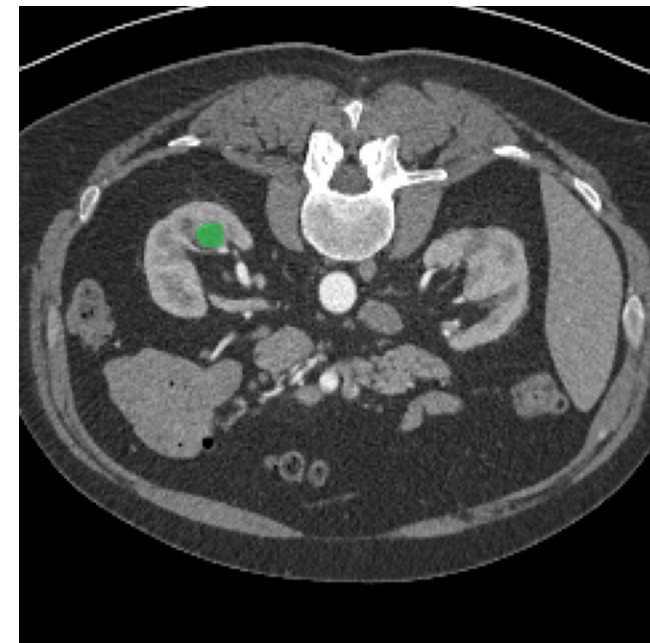

Pred (all)



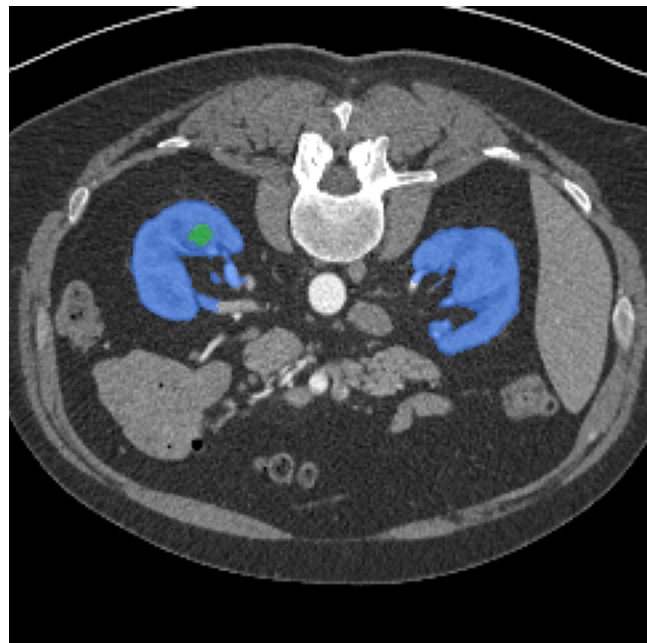

Pred Kidney (Dice=0.901)



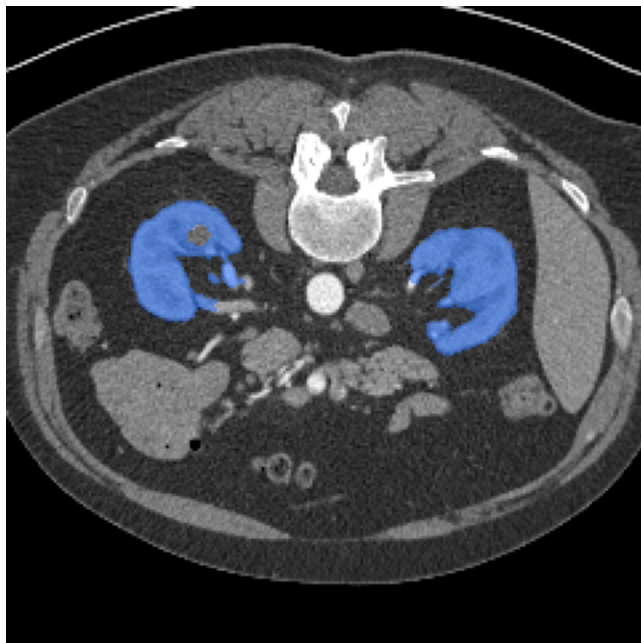

Pred Tumor (Dice=0.868)



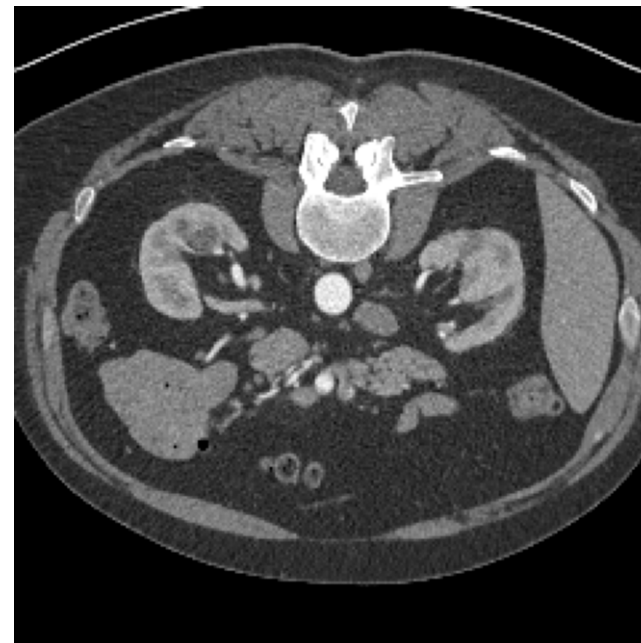

Pred Cyst (Dice=0.873)

