case_00056 - Tumor view (axial z=192)

GT (all)



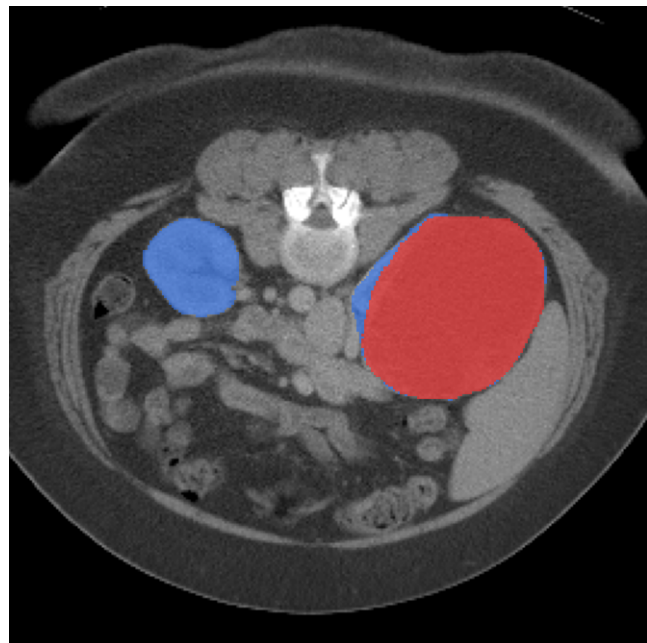

GT Kidney



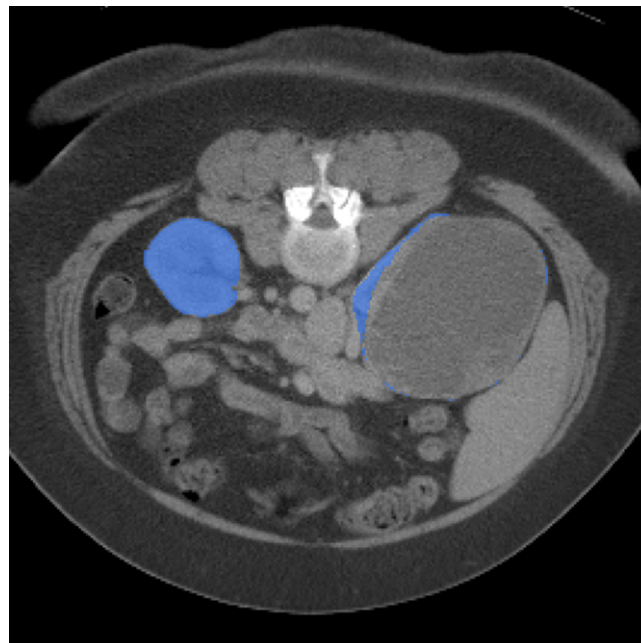

GT Tumor



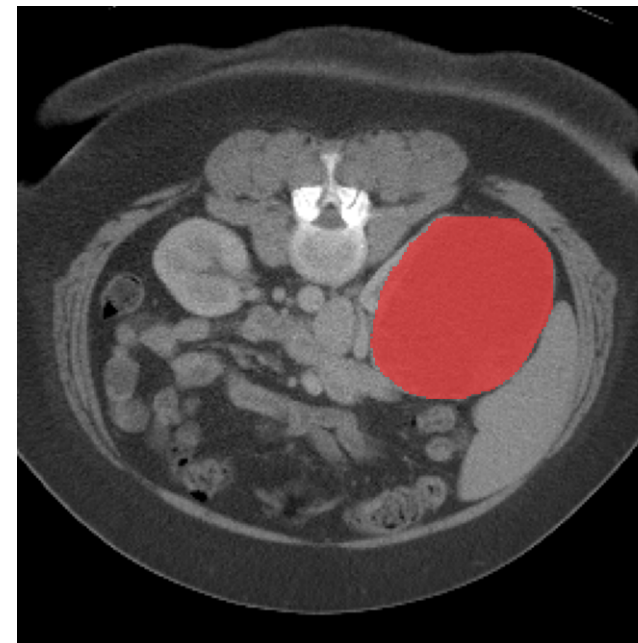

GT Cyst



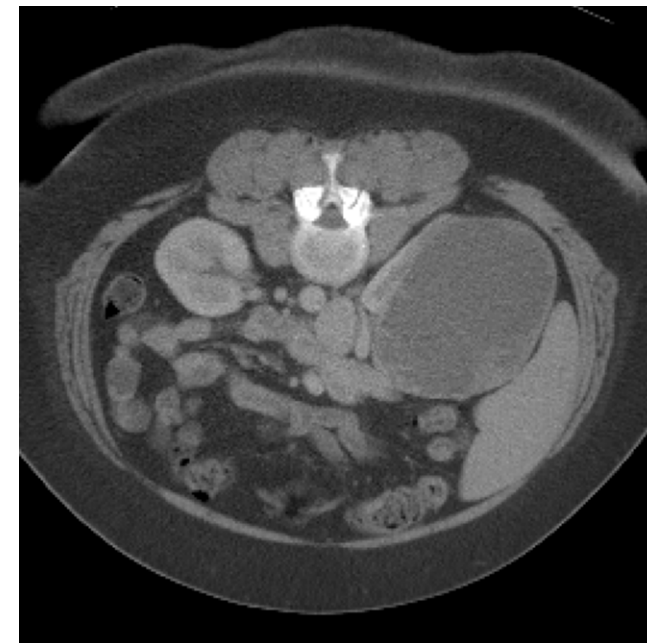

Pred (all)



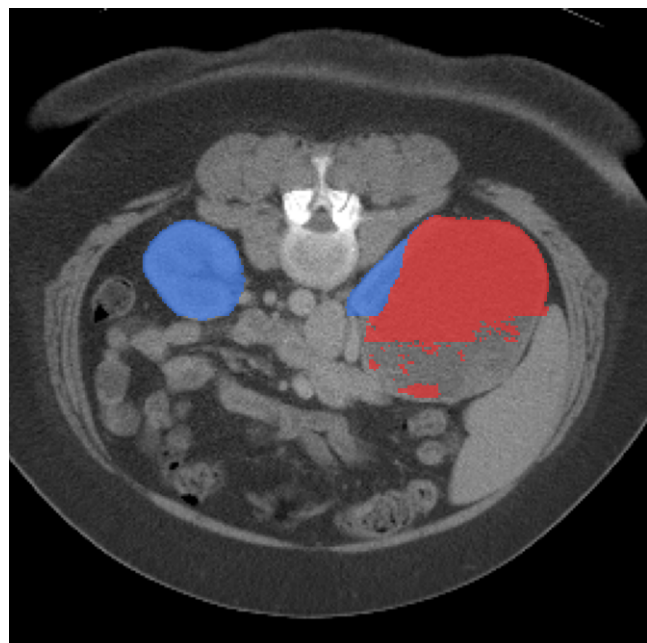

Pred Kidney (Dice=0.892)



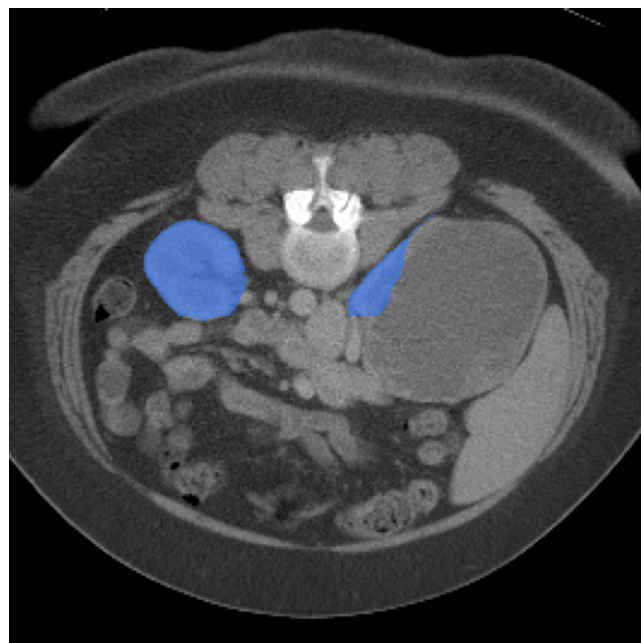

Pred Tumor (Dice=0.840)



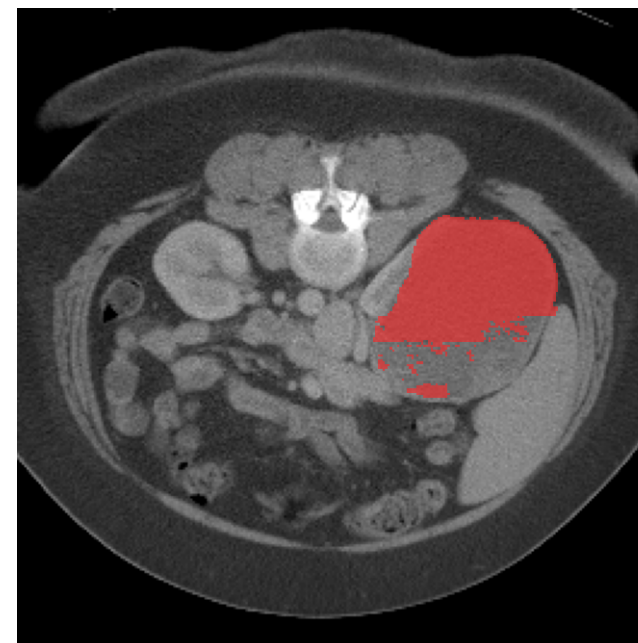

Pred Cyst (Dice=nan)

