case_00088 - Tumor view (axial z=95)

GT (all)



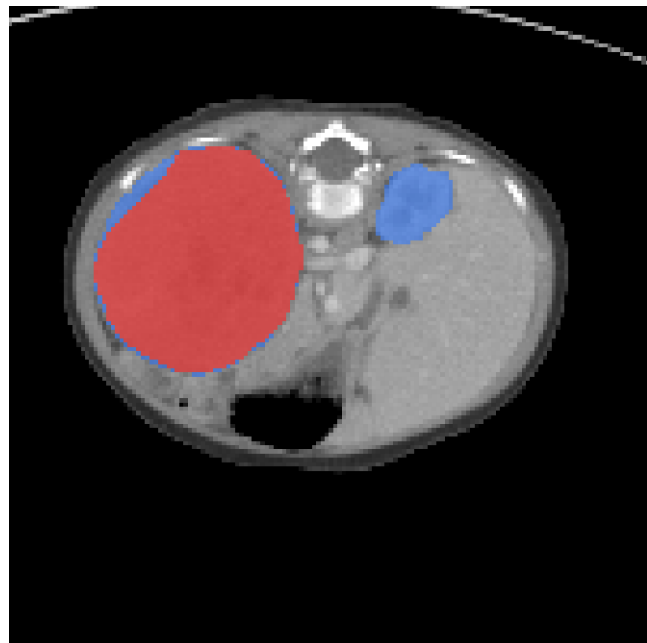

GT Kidney



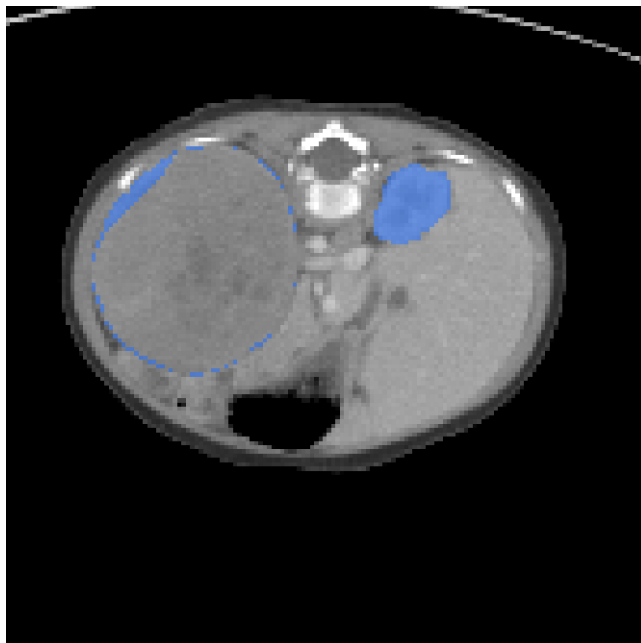

GT Tumor



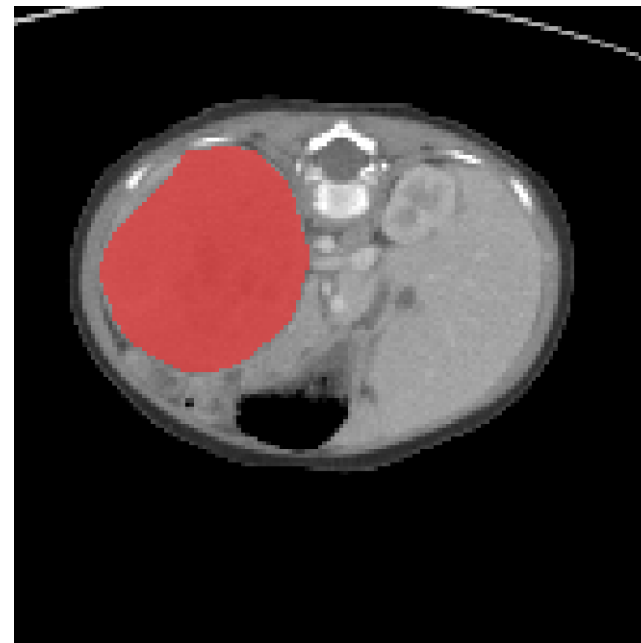

GT Cyst



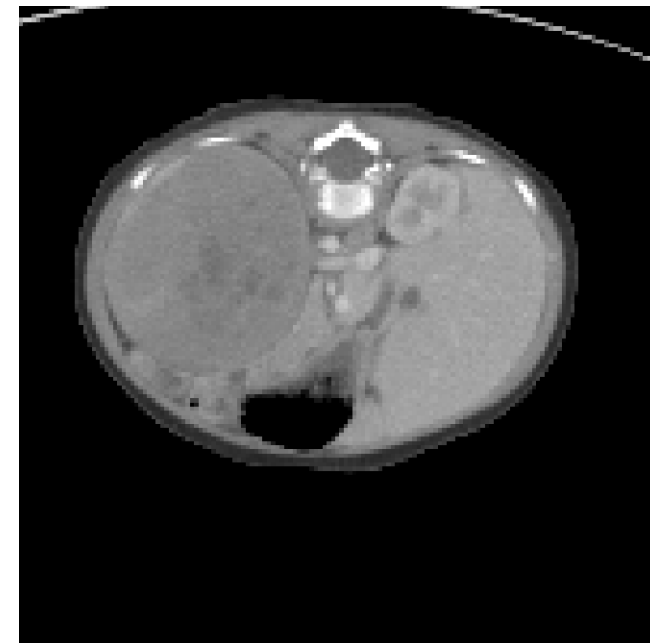

Pred (all)



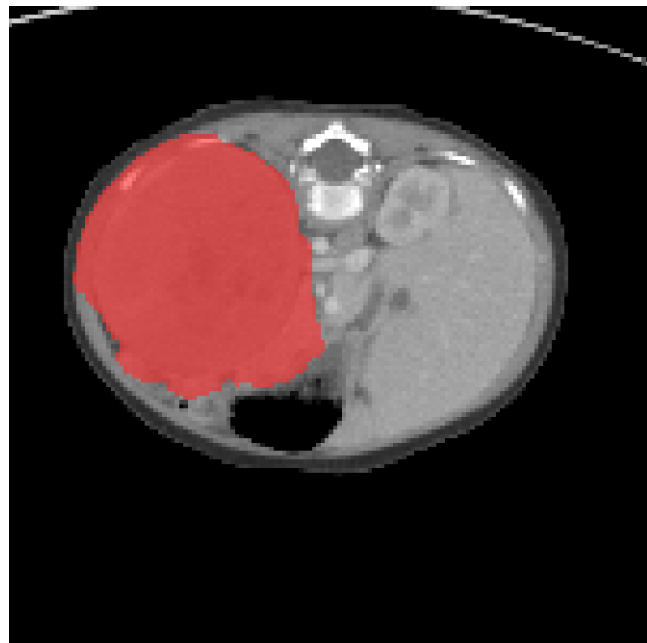

Pred Kidney (Dice=0.610)



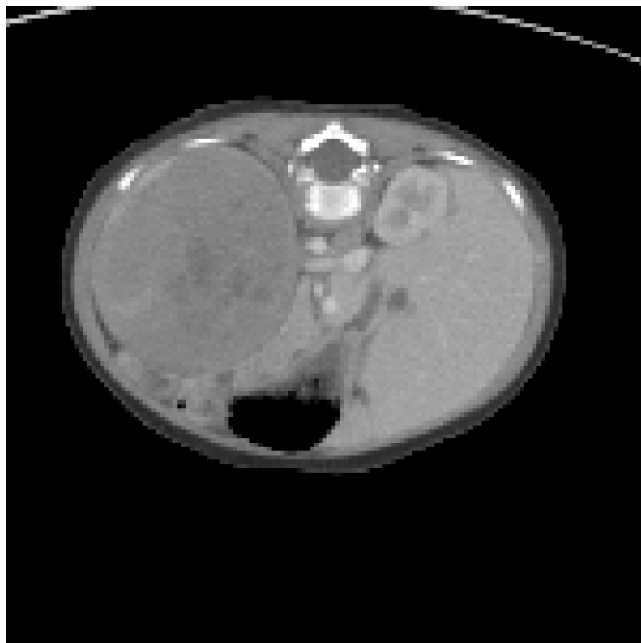

Pred Tumor (Dice=0.771)



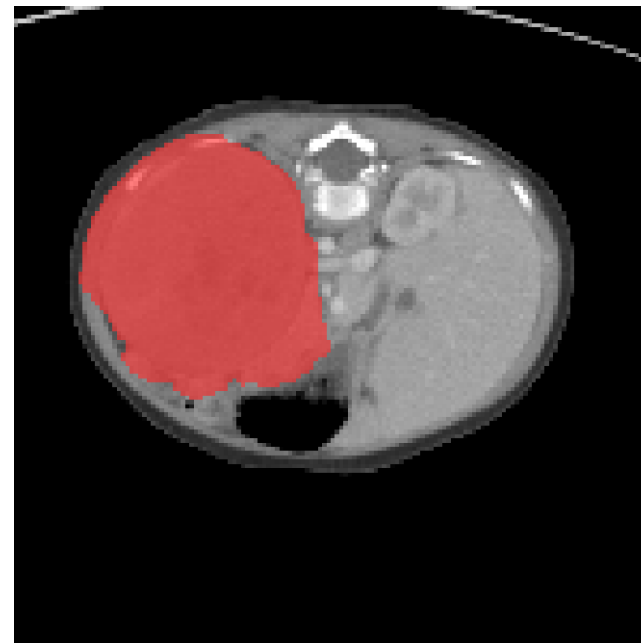

Pred Cyst (Dice=0.000)

