

RADIOLOGY REPORT

Patient Information

Patient: John Doe, Age: 54, Gender: Male

Exam: Chest CT

Date: 2025-09-23

Clinical Indication

Dolor sit amet, consectetur adipiscing elit. Suspected pulmonary pathology.

Findings

Lorem ipsum dolor sit amet, consectetur adipiscing elit. Sed do eiusmod tempor incididunt ut labore et dolore magna aliqua. Ut enim ad minim veniam, quis nostrud exercitation ullamco laboris nisi.

Impression

No acute cardiopulmonary abnormality. Recommend follow-up imaging in 6 months.



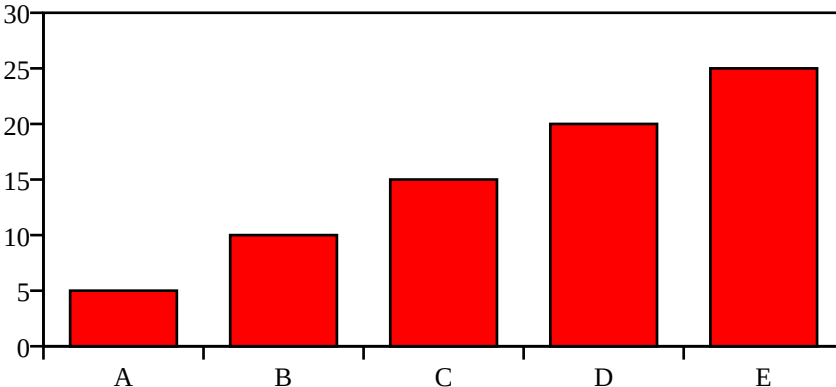

Attached Imaging:

