*M. musculus* astrocytes from cerebellum

Expression-Conservation Correlation

Differentially Expressed Genes



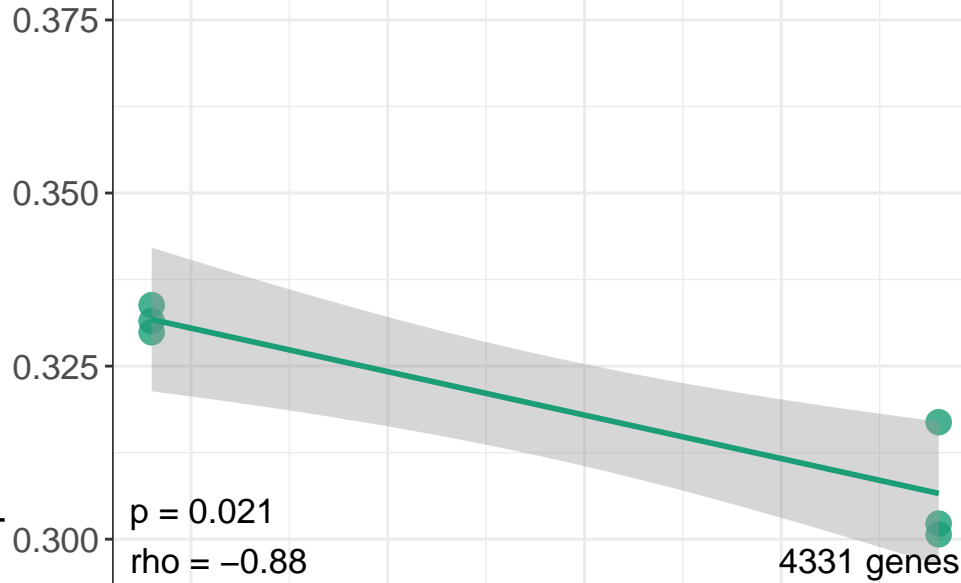

All Genes



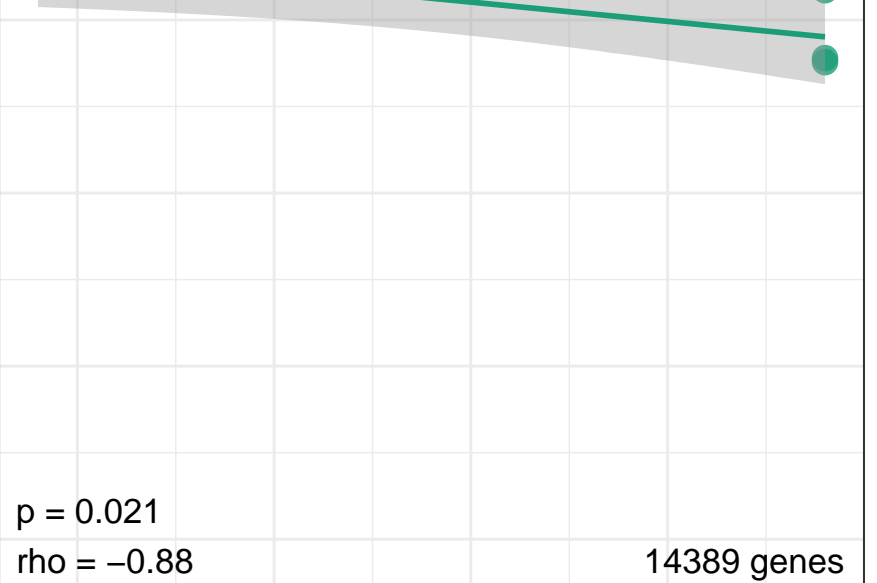

Age (months)