Spine & Posture Analysis Report

Generated: 2026-06-30 14:35

Side View — Spinal Curvature (Arms Forward)



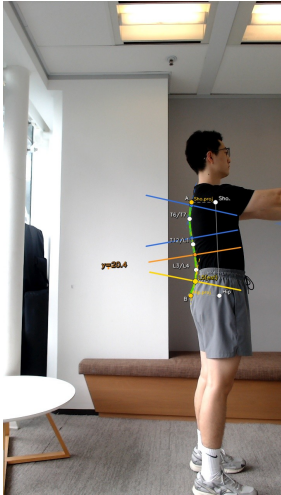

Cobb-style angle measurement

Thoracic Kyphosis	22.6°	Normal Thoracic Kyphosis
Lumbar Lordosis	20.4°	Normal Lumbar Lordosis
Facing Direction	Right	

Side View — Neck Posture (Natural Stand)



Cervical lordosis — ear · C7 · vertical angle

Cervical Flexion Angle	37.2°	Healthy (20–40°)
Neck Inclination	17.8°	

Front View — Postural Symmetry



Bilateral level differences

Head Tilt	3.7° (Right High)
Shoulder Level	2 px / 0.5 cm
Pelvic Level	2 px / 0.5 cm
Knee Level	3 px / 0.5 cm

Summary

Thoracic Kyphosis	22.6°	Normal Thoracic Kyphosis
Lumbar Lordosis	20.4°	Normal Lumbar Lordosis
Cervical Flexion	37.2°	Healthy (20–40°)
Head Tilt	3.7° (Right High)	
Shoulder Level	2 px / 0.5 cm	
Pelvic Level	2 px / 0.5 cm	
Knee Level	3 px / 0.5 cm	



Estimation tool only — not a medical diagnostic device. Results depend on image quality, clothing, and posture at capture time. Consult a qualified healthcare professional for clinical assessment.

Dresio - 2026-06-30 14:35