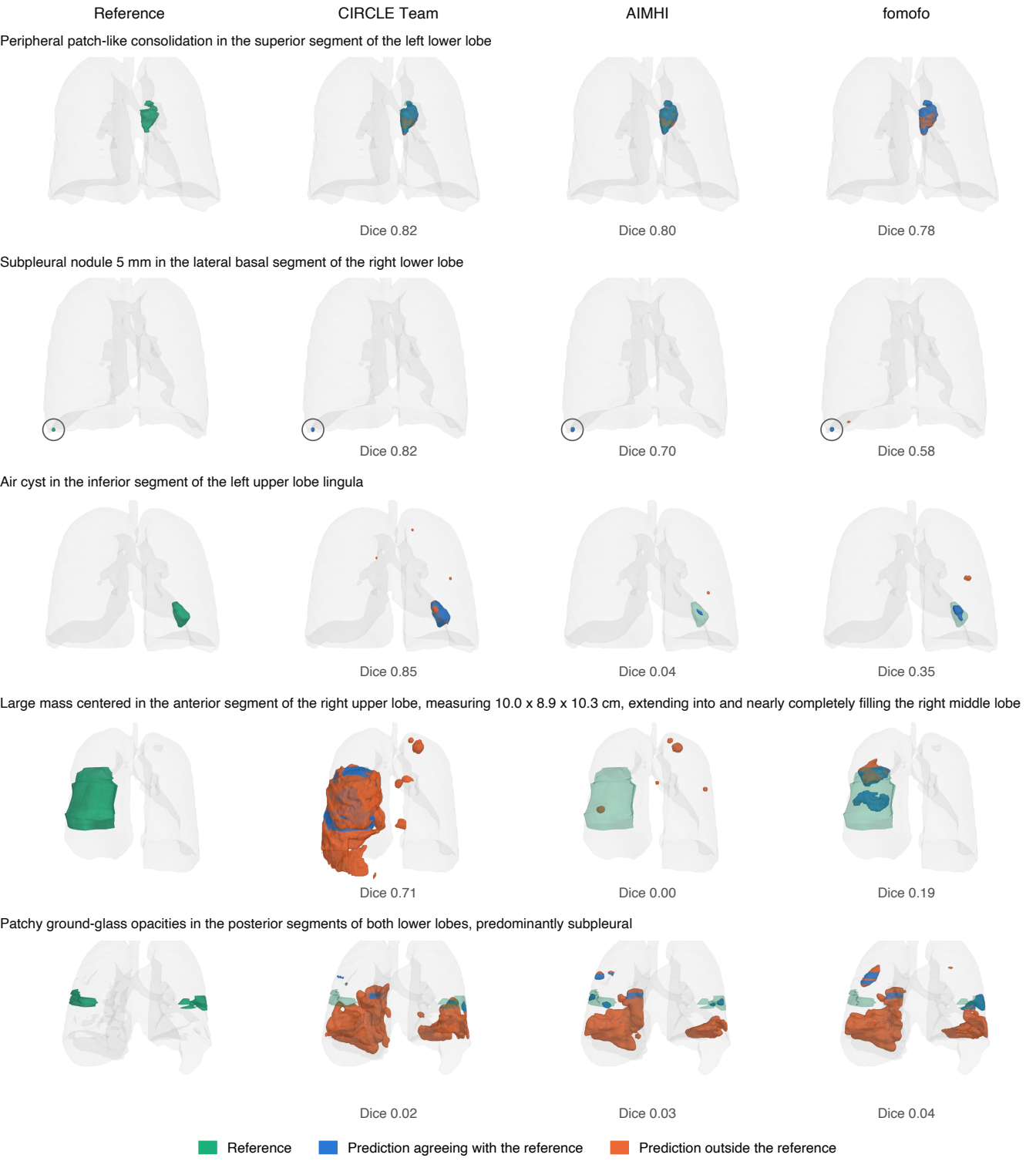

Reference
CIRCLE Team
AIMHI
fomofo
Peripheral patch-like consolidation in the superior segment of the left lower lobe
Dice 0.82
Dice 0.80
Dice 0.78
Subpleural nodule 5 mm in the lateral basal segment of the right lower lobe
Dice 0.82
Dice 0.70
Dice 0.58
Air cyst in the inferior segment of the left upper lobe lingula
Dice 0.85
Dice 0.04
Dice 0.35
Large mass centered in the anterior segment of the right upper lobe, measuring 10.0 x 8.9 x 10.3 cm, extending into and nearly completely filling the right middle lobe
Dice 0.71
Dice 0.00
Dice 0.19
Patchy ground-glass opacities in the posterior segments of both lower lobes, predominantly subpleural
Dice 0.02
Dice 0.03
Dice 0.04
Reference
Prediction agreeing with the reference
Prediction outside the reference